

Lung Disease Detection Report

Patient Name: None

Age: None

Gender: None

Contact Number: None

Date: 2025-04-21 11:19:28

Detection Result: Positive

Confidence Level: 100%

Detailed Findings:

- Infiltrates detected in upper lobes
- Fibrotic changes present
- Cavity formation observed
- Possible signs of active tuberculosis

Original Image:



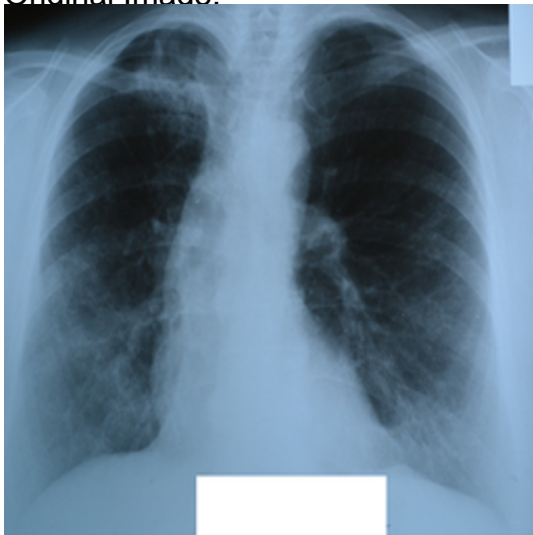

Annotated Image:

