

=====

Patient Name : Miss. Vaishnavi Botre
Ref By : Indravati Hospital and Research Centre
Done By : Dr. Suresh Sirvi

Age : 22yrs/F
Date : 09 /09/2024

=====

ULTRASOUND OF ABDOMEN AND PELVIS

LIVER: Is normal in size (12.0cms). The contours are smooth. The parenchyma shows homogeneous echotexture. The intra-hepatic portal and venous system appears normal. There is no focal mass lesion seen. Portal vein is normal and measures about 9.7 mm in diameter.

GALL BLADDER: Is normal in size and echotexture. There is no evidence of echoreflective calculus in gall bladder. There is no abnormal biliary tree dilation noted. The portal vein & C. B. D. appear normal.

SPLEEN: Is normal in size (8.0cms). The contours are smooth. The splenic vein and portal vein are normal in calibre.

PANCREAS: Is normal in size & echotexture. The contours are smooth. There is no focal mass lesion seen.

KIDNEYS: Both the kidneys appears normal in size, shape, position and contours. There is no evidence of any echo-reflective calculus noted in left kidney. There is no hydronephrosis or hydro-ureter seen in left kidney. Both the kidneys shows normal echotexture with maintained cortico-medullary differentiation.

The Rt. Kidney - 9.8 x 4.6cms. There is evidence of right renal pelvic-ureteric junction obstructed calculus measuring about 15.6 mm is noted.

The Lt. Kidney - 10.0 x 4.2 cms.

There is no ascites or para-aortic lymphadenopathy.

The aorta and the I. V. C. appear normal. The urinary bladder is normal.

The cervix appears normal.

The uterus is retroverted, measures 6.3 x 3.1 x 3.0cms. The contours are smooth. The mid-line endometrial echo measures 8.5mm.

Left ovary appears bulky in size with normal shape and echotexture. Right ovary is well appreciated appear normal.

The ROV - 2.5 x 1.4 x 2.6 cms. There is no cystic or solid adnexal mass lesion seen. There is no fluid in the pouch of Douglas.

The LOV - 3.9 x 3.5 x 3.3 cms. There is evidence of 3.4 x 3.2 cm sized well-defined anechoic cystic lesion noted in the left ovary. - suggestive of simple cyst.



IMPRESSION:

- Right pelvi-ureteric junction obstructed calculus causing mild hydronephrosis and hydro-ureter as described above.
- Bulky left ovary with simple cysts as described above.

SUGGESTIVE: Clinical correlation.

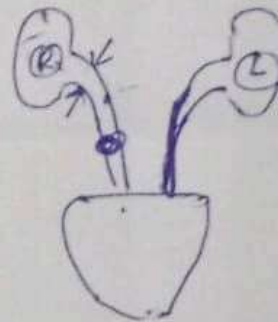

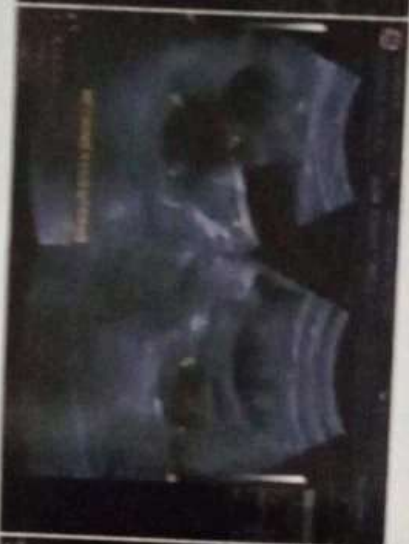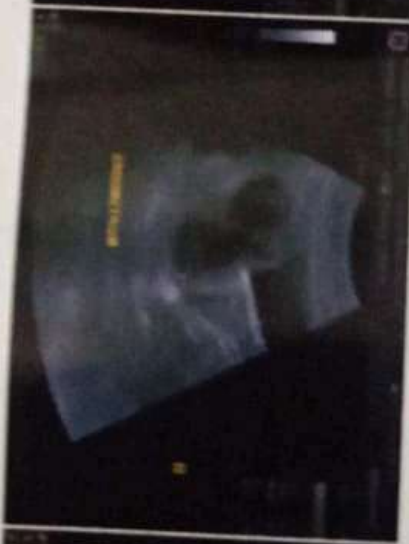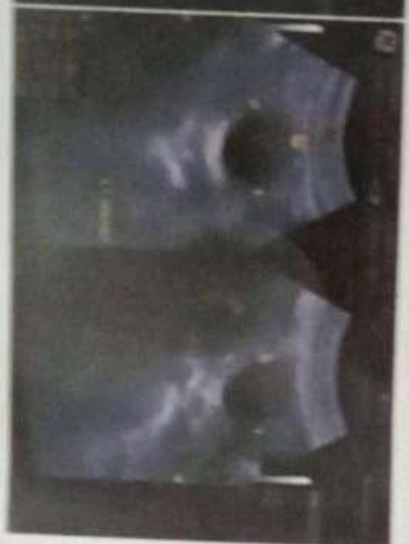

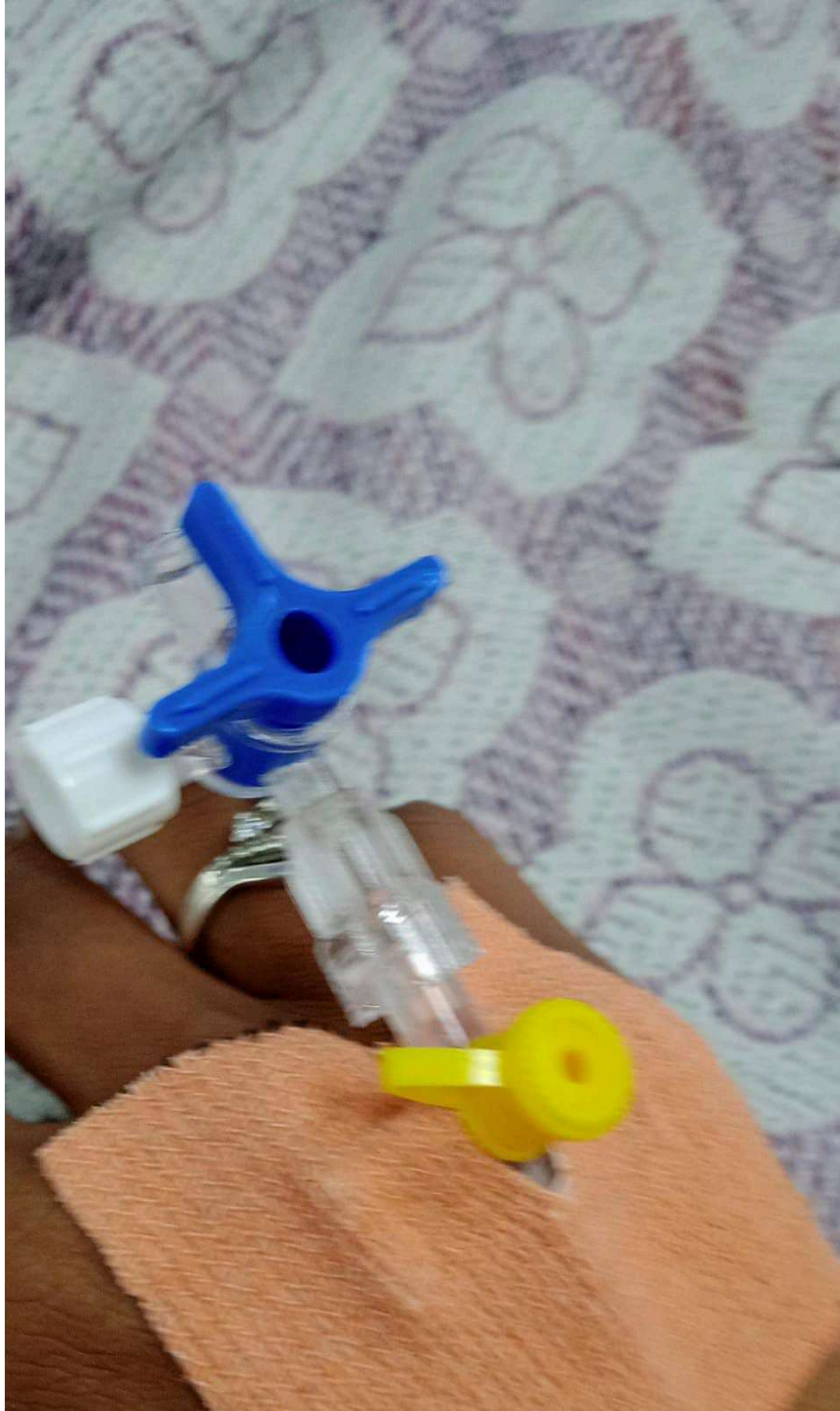



I.HID: 20240078238

Rajmata Jijau Hospital Airoli
NAVI MUMBAI MUNICIPAL CORPORATION

CONSULTING ROOM NO: 5, TOKEN NO: 188
Clinic Casualty
Days: MON, TUE, WED, THU, FRI, SAT

OUT PATIENT RECORD

Name: VAISHNAVI SUNIL BOTRE

Department: Casualty

Dept No.: 20240720027107

Date of Registration: 08-09-2024 12:18:29 PM

Unit: Casualty

Age: 22Y

Billing Type: ONE NON NMMC (Outside Service)

Mobile No:

Address: H-217 SEC-3 AIROLI, NAVI MUMBAI, Mumbai City, MAHARASHTRA,

INDIA

Patient Type: NON MLC

Fee: 20.00

Sex: Female

DOB: 01/01/2002

Email:

Occupation: OTHER

Prepared by: Ms. Anshwarya Shinde

ACIO Very Strong

Fein

Noel tonight was

UN3

2

- CBC

- Urin Rm

- USCA (A+B)

14/09/2024

2100

=

ALB

- T. Amynt 05 vort 7dp

T. Pan 40, 40, vort 7dp

- Pan 050 vort 7dp

Coph sup 100 mg

T. Buscopan sos if Abd pain

Day can (11)
For Buscopan 100 mg
Sul

18) Dr
USC Pharmacology & Pathology

4/6/2018

4. RT Uteric

Ar

(22)

4. Dynap by + 4. For long

+ 4. Ap only in 10NS

© 500mll/h.

4. Therapy from work

by Cited (1)

SMI is 1st grade 1-1-1

- Tal Cylogram - (2)

1-0-1

- For Engel





UHID: 20240078743

Rajmata Jijau Hospital Airoli
NAVI MUMBAI MUNICIPAL CORPORATION

CONSULTING ROOM NO 13, TOKEN NO : 252
Clinic General OPD
Days: MON, TUE, WED, THU, FRI, SAT

OUT PATIENT RECORD

Name : VAISHNAVI SUNIL BOTRE

Department : General OPD

Dept No. : 2024/080/0021751

Date of Registration : 09-09-2024 01:11:26 PM

Unit : General OPD

Age : 22Y

Billing Type : GNL NON NMMC (Outside Nmmc)

Mobile No : *****252

Address : SEC-3 AIROLI, 7722094252, NAVI MUMBAI, Mumbai-City, MAHARASHTRA, INDIA

Patient Type : NON MLC

Fee : 20.00

Sex : Female

D.O : SUNIL

Email :

Occupation : OTHER

Prepared by : Ms. Aishwarya Shirsat

(18) - Dr.
Usha Acharya & others
for 4

click surgeon

Rt testis calc' for

(22) - 4i Doppler by + 4i cyclopan by
+ 4i for test in 10ms
@ 500ml/L.

DAY CARE - 4i manual test in 10ms

- Ref to high alt for
CTKUA T. Urology opns

Refert to FRC
Urology

ST Refrence

आयुष्य वैद्यकीय अधिकारी
राजमाता जिजाऊ रुग्णालय, ऐरोली
नवी मुंबई महानगरपालिका

Adv
Drink 3000 water Daily

1 tab cyclopan
Syp. Citral 1-1-1 (505)



UHH 301017100

Nav Mumbai Municipal Corporation Hospital
 4th Flr, General Hospital, Sector 10 B
 Vashi, Nav Mumbai, Maharashtra

CONSULTING ROOM NO. 6, TOKEN NO. 136
 Clinic: Surgery
 Date: MON, 20/07/2010

OUTPATIENT RECORD

Name: VAISHNAVI PATHI
 Department: SURGERY
 Regd No: 1014073001576
 Date of Birth: 08/08/1990 (20/07/2010 17:47:00)
 Sex: Female
 Age: 19
 Patient Type: GEN. & NON-SPEC. (Outside Patient)
 Service No: 1014073001576
 Address: SEC 10, CHETAN MOH NO. 732/20/4253, THANE, MAHARASHTRA, INDIA
 Patient Type: NON-MIL

Regd No: 1014073001576
 Date of Birth: 08/08/1990
 Sex: Female
 Age: 19
 Patient Type: GEN. & NON-SPEC. (Outside Patient)
 Service No: 1014073001576
 Address: SEC 10, CHETAN MOH NO. 732/20/4253, THANE, MAHARASHTRA, INDIA
 Patient Type: NON-MIL

SLB Sx Unit I

pt b/b relative to casualty
 c/clo abdo pain, vomiting
 x/clo kidney calculus measuring 15.6 mm
 in rt kidney

Adv:

Refer to higher
 centre i/v/o
 unavailability of
 as urologist

Rx:

- Inj. Diclo IM stat
- Inj. Cyclo IM stat
- Inj. Pan 40 IM stat
- Inj. Emset 4 IM stat

