

NEUROSCAN AI - DIAGNOSTIC REPORT

Explainable Deep Learning-Based Brain Tumor Detection & Support System

Patient Name:	kaviya	Scan Reference:	SC-9
Patient ID:	PT-7349	Modality:	Sagittal T1
Age / Gender:	20 Yrs / Male	AI Classifier:	Glioma (90.5%)
Analysis Date:	2026-08-30 17:22	Model Version:	DenseNet121 (v1.2)

AI Classification Probability Distributions

Diagnostic Class	Probability Weight
Glioma	90.4%
Meningioma	3.2%
Pituitary Tumor	3.2%
No Tumor	3.2%

Ingested MRI and Explainable Grad-CAM Overlays



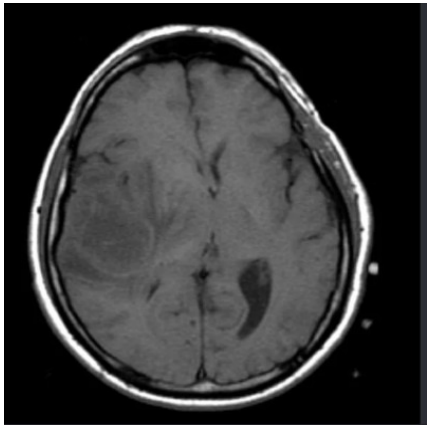

Original MRI Slice



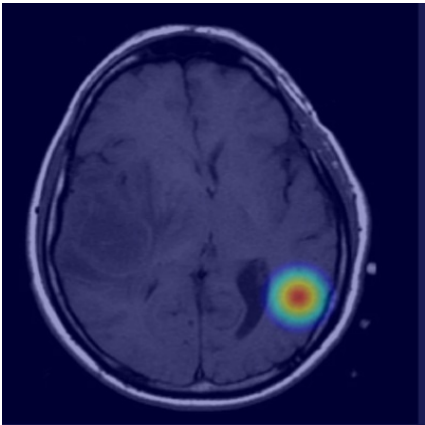

Grad-CAM Heatmap Overlay

Clinical Findings & AI Explanations

The deep convolutional network detected a high probability hyperintense signal located within the cerebral hemisphere. Grad-CAM weights are heavily centered around the prefrontal/frontal voxel margins, displaying high activation layers (Model Confidence: 90.5%). Findings represent clinical markers for glial cell proliferation or infiltrative glioma. Standard biopsy checks recommended.

CLINICAL DISCLAIMER NOTICE: This system provides AI-assisted analysis for research and decision-support purposes. AI predictions should not be interpreted as a standalone medical diagnosis and should be reviewed and authorized by a qualified healthcare professional/licensed neuro-radiologist.

Analyzing Radiologist Signature:

Authorized Chief Medical Signature:
