

Diabetic Retinopathy Detection Report

AI-Assisted Retinal Analysis System
Generated: May 29, 2026 at 02:18 UTC

Patient Information

Patient Name	vigya
Age	45 years
Gender	Male
Record ID	#0004
Examination Date	May 29, 2026

Retinal Fundus Image



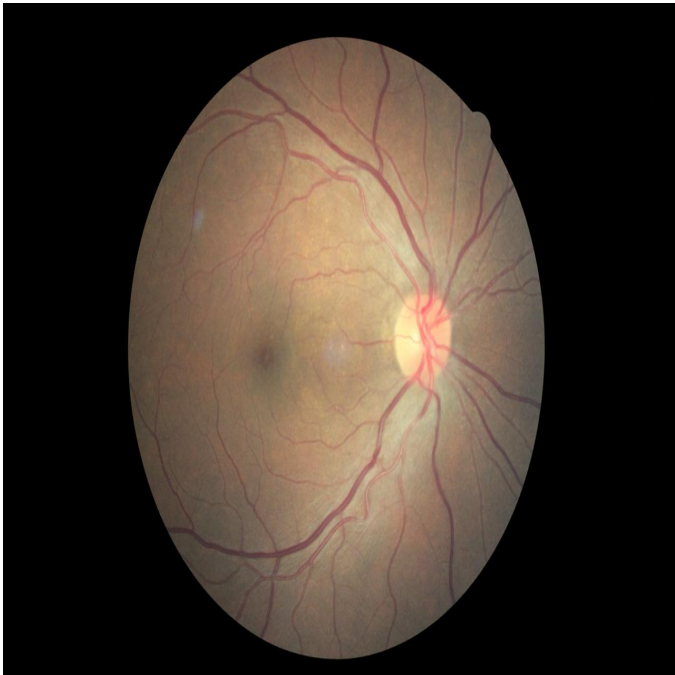

Diagnosis Result

Mild DR

Model Confidence: 51.9%

Class Probabilities

Diagnosis Class	Probability
No DR	6.44%
Mild DR	51.86%
Moderate DR	11.76%
Severe DR	29.37%

Proliferative DR	0.57%
------------------	-------

Clinical Recommendation

Early signs of diabetic retinopathy detected. Follow-up examination in 6-12 months recommended.
Maintain strict blood sugar and blood pressure control.

DISCLAIMER: This report is generated by an AI-assisted diagnostic tool and is intended to support, not replace, clinical judgment. All findings should be reviewed and confirmed by a qualified medical professional before any clinical decisions are made.