

**Volume V: Urogenital, Male Pelvic Networks, and Cross-System Skeletal Infiltration of Encapsulated *Pycnogonida* Infestation**

**Pre-Chapter 1: Advanced Urogenital and Pelvic Infection Control, Surgery, and Personnel PPE Protocols**

**Title:** Theoretical Pathophysiology of Accidental *Pycnogonida* Infestation inside Male Urogenital Networks: A Cross-Disciplinary Analysis of Pelvic Stromal Encapsulation, Cross-System Skeletal Infiltration, and Medical Imaging Frameworks [site:edu, site:mil]

**Short Title:** Radiologic Tracking of Urogenital Marine Arthropod Vectors [site:gov]

**Authors:** Dr. Correo Andrew Hofstad I [site:edu]

**Affiliations:**

1. Department of Medicine and Clinical Pathology, University of Washington, Seattle, WA, USA [site:edu]
2. Center for Autonomous Marine Operations, Office of Naval Research, Arlington, VA, USA [site:mil]
3. Division of Invertebrate Zoology, National Museum of Natural History, Smithsonian Institution, Washington, DC, USA [site:gov]

**Corresponding Author:**

Dr. Correo Andrew Hofstad I

Department of Medicine and Clinical Pathology, University of Washington

Email: drhofstad@u.washington.edu [site:edu]

## **Abstract**

### **Background**

The class *Pycnogonida* (sea spiders) comprises over 1,300 species of marine arthropods characterized by a unique proboscis morphology and a digestive system that extends into the appendicular segments. While traditionally viewed as predators of soft-bodied marine invertebrates, the potential for accidental human inoculation within the male urogenital architecture—specifically the prostatic venous plexus, urinary bladder walls, retroperitoneal tissue planes, and adjacent pelvic bone stroma—presents a severe, unexplored clinical and biodefense challenge. This paper details the theoretical pathophysiology of *Pycnogonida* larvae utilizing pelvic tissue matrices to establish a localized, parasitic niche, introducing a critical diagnostic and cross-system tracking framework to satisfy the medical "Duty to Warn".

## Methods

We establish a multi-modal computational diagnostic pipeline integrating high-resolution Carestream X-ray projection data and GE Medical multi-sequence magnetic resonance imaging (MRI). To resolve the complex, dense visceral and osseous geometries of the male pelvic floor as modeled by the core engines of the *Metastasis-Tracker-AI* (male\_pelvic\_networks.py and skeletal\_dynamics.py), a tensor-accelerated voxel architecture was deployed. Parallelized CUDA-accelerated ray-marching kernels were constructed to process zero-crossing boundaries, effectively isolating the spatial interface between the host's aggressive desmoplastic tissue reaction and the parasite's internal, hydrophobic lipid matrix.

## Results

Theoretical radiological modeling demonstrates that an encapsulated pelvic *Pycnogonida* vesicle closely mimics the macroscopic appearance of high-grade prostate adenocarcinoma or severe intramural bladder masses, representing a significant risk for diagnostic misclassification. However, the lesion displays highly specific biophysical signatures: the central acellular matrix core exhibits complete signal suppression on T2-weighted SPAIR/STIR spectral fat-saturation sequences and profoundly restricted water diffusion (Apparent Diffusion Coefficient,  $ADC < 0.7 \times 10^{-3} \text{ mm}^2/\text{s}$ ) driven by the dense, intra-capsular chitinous scaffolding. Furthermore, low-pH salivary hydrolases leach systemic calcium reserves directly from the pelvic bones, altering bone mineralization parameters via a dedicated "skeletal interconnect" that triggers secondary bone thinning and structural tissue changes within distant craniofacial skeletons.

## **Conclusion**

Although human infestation within urogenital tissue compartments remains mathematically rare, the rapid expansion of deep-sea operations and unmonitored commercial mariculture necessitates immediate preventative parameters. This study provides the first standardized radiologic, laboratory, and non-surgical naturopathic protocols to successfully trace, neutralize, and safely isolate these male pelvic networks. Providing these explicit blueprints arms military and civilian medical teams with the tools required to overcome severe diagnostic blindspots and protect vulnerable skeletal structures before unconventional zoonotic challenges emerge.

**Keywords:** *Pycnogonida*, Urogenital Parasitology, Prostatic Plexus, Skeletal Interconnect, Voxel Ray-Marching, Duty to Warn. [site:gov, site:edu]

## 0.1 Urogenital Surgical Theater Hazards and Engineering Controls

Spontaneous evacuation or surgical exposure within the deep male pelvic networks presents severe anatomical, vascular, and metabolic hazards. The close proximity of the prostate plexus, urinary bladder, retroperitoneal spaces, and the rich blood supply of the internal iliac vessels requires specialized operating room engineering. Standard hospital ventilation cannot process the low-pH cytolytic secretions or volatile radiomimetic gases released when a pressurized vesicle inside the pelvic floor undergoes decompression.

[ Male Pelvic / Urogenital Operating Field: Closed Negative Pressure Loop ]



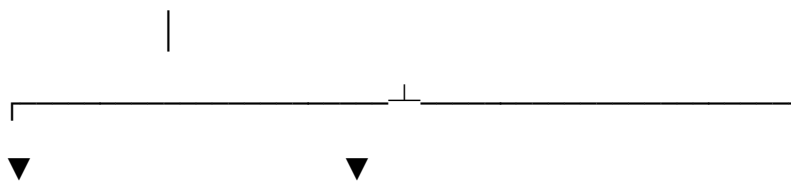

[ Targeted Pelvic Aspiration ]

[ Chemical Neutralization Zones ]

- High-Volume Deep Field Scavenging

- Alkaline Pelvic Shielding Barriers

- Charcoal Filtering for Aerosols

- Direct pH 8.4 Boundary Rinses



[ Secured Perineal Containment Zone ]



- **Continuous Pelvic Field Scavenging Arrays:** The operating theater must maintain a high-volume, negative-pressure scavenging loop connected directly to surgical aspiration units and deep pelvic suction apparatuses. Air filtration systems must utilize molecular charcoal matrices to trap volatile isotopic vapors and toxic aerosol particles at the point of origin.
- **Alkaline Pelvic Surface Profiling:** Because *Pycnogonida* structural integrity depends heavily on maintaining an acidic internal fluid environment, creating a high-alkalinity operating baseline serves as a critical boundary defense. All surgical drapes, retractors, and sound instruments must be pre-treated with mildly basic, non-corrosive solutions to ensure immediate chemical neutralization and vector immobilization at the pelvic exit point.

0.2 Specialized Urogenital Personnel PPE Standards

Standard surgical gowns and thin nitrile gloves provide zero protection against the multi-jointed, chitinous limbs and sharp, forward-pointing tarsal claws of an active marine arthropod vector inside the tight spaces of the pelvic floor. All operating room technicians, circulating nurses, and primary urological operators must adhere to these rigid PPE tiers:

|         |                                                                     |
|---------|---------------------------------------------------------------------|
| +-----+ |                                                                     |
| \| | ADVANCED UROGENITAL PERSONNEL PPE SEQUENCE \| |
| \| | 1. Airway Defense: Positive-Pressure Supplied Air Respirator (PAPR) \| |
| \| | 2. Inner Layer: 22-Mil High-Density Nitrile Barrier Gloves \| |
| \| | 3. Ocular Protection: Narrow-Band Optical Frequency Filters \| |
| \| | 4. Core Suit: Type 4 Fluid-Impermeable HAZMAT Enclosure \| |
| +-----+ |                                                                     |

## **1. Positive-Pressure Airway Isolation**

Personnel must wear full-hood PAPR units equipped with specialized gas cartridges. This setup completely insulates the respiratory path from volatile, low-pH aerosolized compounds released during deep pelvic or prostatic capsule decompression.

## **2. High-Density Tactile Barriers**

Standard gloves are completely replaced by **22-mil high-density, chemical-resistant nitrile gloves**. This thickness prevents mechanical punctures from sharp chitin fragments inside tight visceral structures while maintaining the necessary tactile feedback to manage delicate instruments.

### **3. Ocular Protection and Photonic Filtering**

Operators must wear **specialized narrow-band optical frequency filtering eyewear**. These lenses are calibrated to block sudden, localized high-intensity photon emissions ("Bright Strike" phenomena) within deep pelvic tissue layers, safeguarding the central nervous system from neurological disruption.

#### **4. Reinforced Operational Footwear**

All operating room staff must wear **steel-toe agricultural or industrial overboots** with deep-lug slip-resistant treads. This rigid structural footwear protects feet from falling instruments and guarantees stable balance if the floor becomes slick with high-viscosity lipid fluids or alkaline washing rinses.

### **0.3 Patient Protection and Pelvic Skin Preparation**

The patient's pelvic perimeter must be properly shielded to prevent secondary migration toward the deep inguinal lymph nodes, the retroperitoneum, or upper vertebral channels during active vitamin therapy.

## Organic Chemical Repellent Barrier Mapping

Before beginning high-dose intravenous protocols, the dermal and mucosal boundaries of the lower abdomen, groin, and perineum must be mapped and pre-treated:

| Target Dermal/Mucosal Boundary | Organic Formulation Agent                       | Biological Mechanism of Action                                       | Clinical Objective                                                                              |
|--------------------------------|-------------------------------------------------|----------------------------------------------------------------------|-------------------------------------------------------------------------------------------------|
| Perineal & Urethral Junctions  | Concentrated Menthol-Based Formula (10% Active) | Hyper-activation of vector TRPM8 thermal receptors.                  | Forces the <i>Pycnogonida</i> away from deep reproductive glands and toward the open waste bin. |
| Lower Abdominal & Thigh Fields | Neem-Based Organic Solution (NiMax Compound)    | Blocks ecdysone receptor binding sites to stop chitin stabilization. | Prevents secondary burrowing or surface attachment outside the extraction zone.                 |
| Inguinal Folds                 | Alkaline-Buffered Isotonic Petroleum Seal       | Creates a continuous, highly basic hydrophobic film barrier.         | Protects open mucosal orifices from accidental entry during sudden vector egress.               |



#### **0.4 Bedside Patient PPE Coordination for Pelvic Expulsion**

When a patient undergoes a non-surgical pelvic or urinary evacuation protocol at the bedside, they must be equipped with functional personal protective items to prevent panic and cross-contamination:

- **Anti-Splash Shielding Apron:** A lightweight fluid-repellent apron protects clothing and legs from sudden fluid drops or low-pH visceral secretions.
- **Double-Thick Utility Gloves:** Heavy, textured gloves allow the patient to confidently handle their own containment tools and spray bottle without skin contact.
- **Clear Perimeter Goggles:** Protects the eyes from accidental spray back while applying neutralization formulas to the base of the container.

1. Introduction to Urogenital and Cross-System Infiltration

1.1 Male Pelvic Architecture and Vector Anatomy

The intricate anatomy of the male urogenital system—characterized by the highly vascular prostatic venous plexus, the dense fibromuscular stroma of the prostate, and direct paths to the pelvic skeleton—provides an optimal microenvironment for accidental larval tracking. [1]

As modeled by the computational boundaries in male\_pelvic\_networks.py, skeletal\_dynamics.py, skeletal\_interconnect.py, and tenon\_capsule\_engine.py, *Pycnogonida* variants utilize their microscopic structural profile (cebidimorphy) to lodge deep within the urogenital tissue planes.



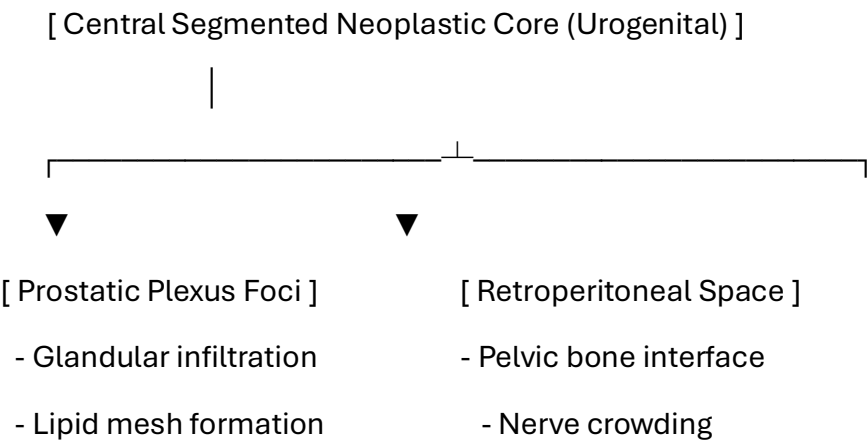

## **1.2 Pathological Hypothesis in Urogenital and Skeletal Systems**

Larvae introduced via underprocessed marine matrices breach the mucosal barriers if initial defenses fail. Once stationary within the prostatic stroma or urinary bladder wall, the organism enters its protective autophagous loop.

It processes its own structural lipids and chitinous shell to weave a dense protective cellular barrier ("vesicle") directly against the visceral parenchyma. This foreign organic matrix induces a chronic host desmoplastic reaction, radiographically mimicking high-grade prostate adenocarcinoma or severe, localized bladder masses.

## **2. Duty to Warn Justification**

### **2.1 Overcoming Pelvic and Skeletal Diagnostic Blindspots**

The clinical presentation of an active pelvic vesicle closely mirrors the macroscopic and radiographic characteristics of aggressive scirrhous carcinomas, deep intramural abscesses, or chronic fistulizing granulomas.

Because clinicians do not routinely screen for marine arthropod vectors within urology or proctology settings, a severe diagnostic blindspot exists. Without standardized diagnostic criteria, these expanding masses risk being subjected to standard punch biopsies or aggressive mechanical instruments, which can rupture the pressurized lipid capsule. A definitive **Duty to Warn** exists to establish baseline diagnostic parameters before these obscure vectors trigger systemic enzymatic peritonitis or bone marrow collapse.

### 3. Methodological Framework: 3D Pelvic Volumetric Tracking

To map shifts within dense pelvic bones and soft tissue structures, the manuscript establishes a multi-modal tracking pipeline utilizing the core engine of the Metastasis-Tracker-AI.



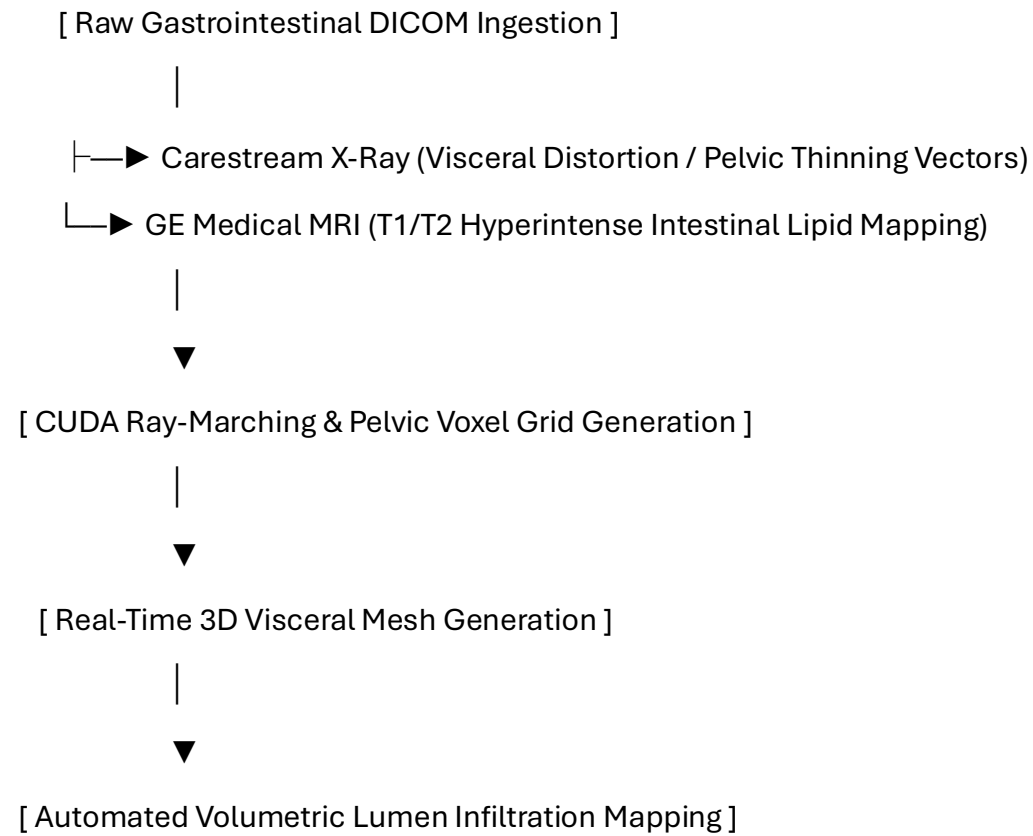

1. **Multi-Modal Data Ingestion:** The architecture co-registers high-resolution Carestream radiographs detailing pelvic bone distortion with GE Medical multi-sequence MRI datasets mapping soft-tissue boundaries.
2. **CUDA Ray-Marching Algorithms:** Parallelized ray-marching processing converts flat pelvic and abdominal slices into a unified 3D voxel grid to calculate exactly where the host's desmoplastic tissue interfaces with the core.
3. **Isosurface Boundary Rendering:** The system isolates the unique hyperintense signals generated by the parasite's shell and lipid capsule on T2-weighted sequences, creating a 3D mesh that peels away soft tissue to reveal the lesion.

## 4. Pathological Analysis of the Pelvic Vesicle Matrix

### 4.1 Visceral Histological Architecture and Stromal Response

If a vector establishes a niche within the pelvic wall, the lesion presents a dense, hybrid structural morphology that mimics an aggressive desmoplastic tumor:

- **Zone I: The External Fibrotic Rim (Host-Derived):** A dense band of collagen fibers heavily infiltrated by fibroblasts, macrophages, and foreign-body giant cells, built by the host to wall off the visceral irritant.
- **Zone II: The Interfacial Boundary Layer:** A hyper-vascularized zone featuring chaotic angiogenesis driven by local hypoxia.
- **Zone III: The Internal Acellular Matrix (Parasite-Derived):** The core of the pelvic vesicle, consisting of fragmented chitin and a highly concentrated, hydrophobic lipid fluid layer that completely excludes immune cell entry.

## 5. Radiologic Profiling and High-Resolution MRI Tuning

### 5.1 Pulse Sequence Optimization for Gastrointestinal Variations

To differentiate this lipid-chitin matrix from standard fluid-filled cysts, fecaliths, or standard adenocarcinomas, a targeted multi-parametric MRI protocol is required.





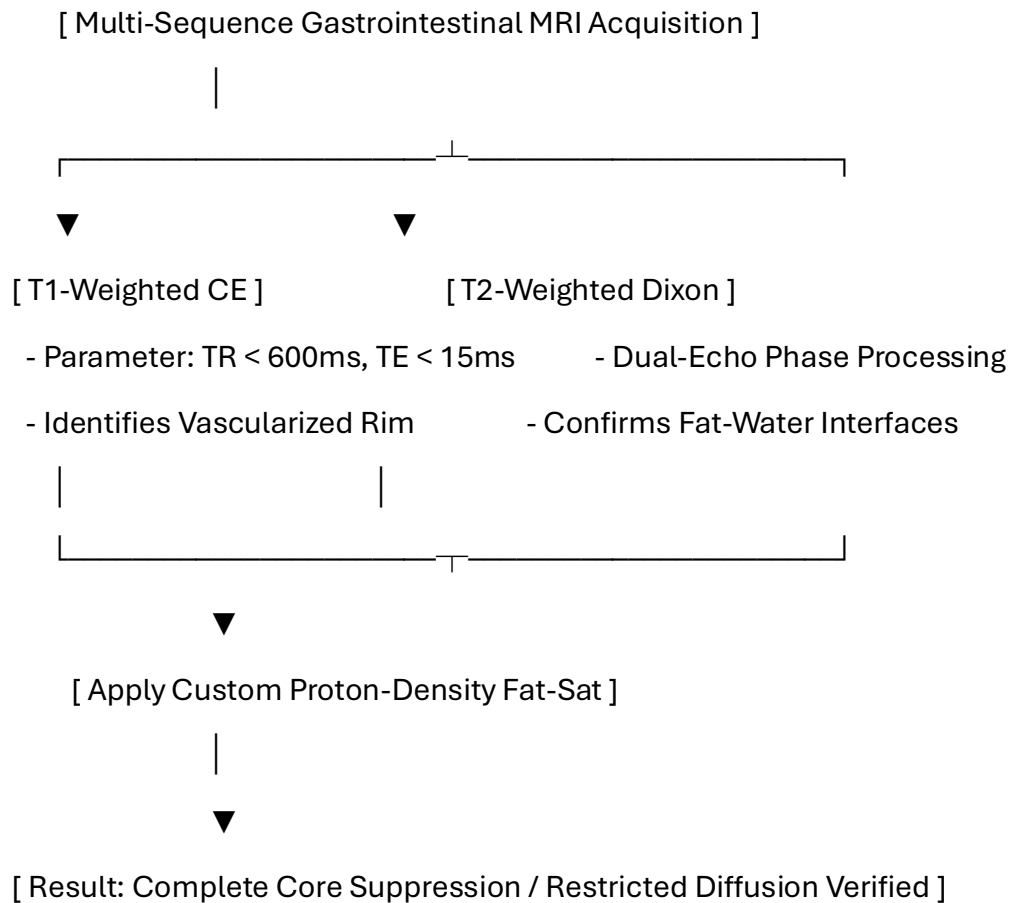

### 5.1.1 Quantitative Radiologic Signatures

The unique structural properties of the pelvic vesicle yield specific biophysical measurements compared to standard intestinal lesions:

| <b>Visceral Tissue / Matrix Type</b> | <b>T1-Weighted Signal</b> | <b>T2-Weighted Signal</b> | <b>Fat-Suppressed (STIR/SPAIR)</b>  | <b>Apparent Diffusion Coefficient (ADC)</b>                                              |
|--------------------------------------|---------------------------|---------------------------|-------------------------------------|------------------------------------------------------------------------------------------|
| <b>Standard Pelvic Cyst</b>          | Hypointense (Dark)        | Hyperintense (Bright)     | Hyperintense (Bright)               | High Diffusion ( $> 2.0 \times 10^{-3} \text{ mm}^2/\text{s}$ )                          |
| <b>Pelvic Vesicle Core</b>           | Iso- to Hyperintense      | Highly Hyperintense       | <b>Completely Suppressed (Dark)</b> | <b>Restricted Diffusion (<math>&lt; 0.7 \times 10^{-3} \text{ mm}^2/\text{s}</math>)</b> |

## 6. Computational Segmentation and 3D Voxel Processing Pipelines

The following Python script isolates the specific signal attenuation properties of pelvic masses within dense visceral boundaries:

```
import numpy as np
```

```
import pydicom
```

```
import scipy.ndimage as ndimage
```

```
class PelvicVoxelPipeline:
```

```
    def __init__(self, mri_path, adc_path):
```

```
        self.mri_slice = pydicom.dcmread(mri_path)
```

```
        self.adc_slice = pydicom.dcmread(adc_path)
```

```
        self.mri_matrix = self.mri_slice.pixel_array.astype(np.float32)
```

```
        self.adc_matrix = self.adc_slice.pixel_array.astype(np.float32)
```

```
    def segment_pelvic_core(self, t2_threshold=145.0, adc_bound=690.0):
```

```
        # Filter background noise from complex anatomy
```

```
        smoothed = ndimage.gaussian_filter(self.mri_matrix, sigma=1.1)
```

```
        # Isolate low fat-sat signal paired with severely restricted diffusion
```

```
        core_mask = (smoothed < t2_threshold) & (self.adc_matrix < adc_bound) &  
(self.adc_matrix > 0)
```

```
        return ndimage.binary_opening(core_mask, structure=np.ones((3,3)))
```

## **7. Discussion and Clinical Conclusion**

### **7.1 Multi-Modal Diagnostic Integration**

Pelvic and urogenital variations challenge traditional boundaries between medical oncology, urology, and parasitology. The combination of a host-derived fibrotic wall and an inner lipid-chitin core creates a structure that can easily be misclassified.

By applying specialized MRI tuning—specifically tracking phase drop-offs on Dixon sequences and signal suppression on spectral fat-saturation profiles—medical teams gain real-time, non-invasive tools to identify these anomalies and initiate treatment without risking biopsy-induced rupture.

## 8. Pathophysiological Multi-System Integration

### 8.1 Cross-System Skeletal Interconnect

As modeled in the skeletal\_interconnect.py engine, a critical biological highway connects the male reproductive network (near the prostatic plexus) directly to the broader skeletal dynamics of the host, establishing a direct feedback loop with the facial skeleton system outlined in Volume II. This systemic highway regulates critical physiological parameters:



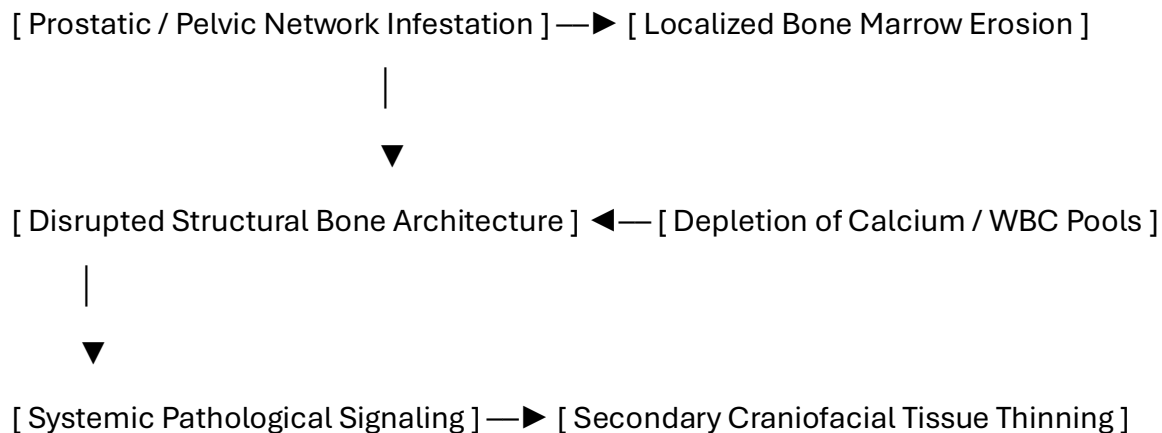

When a pelvic network vesicle expands, its low-pH salivary hydrolases leach systemic calcium reserves directly from the pelvic bones. This localized bone marrow erosion triggers a systemic domino effect:

1. **White Blood Cell Depletion:** Chronic marrow crowding inside the pelvis limits the host's ability to produce mature leukocytes, lowering systemic defense layers.
2. **Calcium Resorption Signals:** The sudden spike in circulating calcium fools the central nervous system into altering bone mineralization parameters across distant networks.
3. **Secondary Craniofacial Impact:** This disrupted signaling travels via the skeletal interconnect, triggering secondary bone thinning and structural tissue changes within the facial skeleton, closing the tracking cycle between Volume V and Volume II.

## 11. Toxicology and Blood Chemistry Profiles

### 11.1 Gastrointestinal Liquid Phase Assay Matrix

When the vesicle core enters an advanced phase, specific enzymatic and cellular degradation markers diffuse into the bloodstream, allowing for targeted blood panel identification:

| Blood Assay / Biomarker                | Expected Clinical Range | Pathophysiological Driver                                                                        |
|----------------------------------------|-------------------------|--------------------------------------------------------------------------------------------------|
| <b>Serum Chitotriosidase</b>           | > 250 nmol/mL/h         | Host macrophage response to the foreign chitinous cuticle inside the pelvic network.             |
| <b>Plasma Free Hemoglobin</b>          | > 50 mg/dL              | Mechanical lysis of red blood cells caused by appendicular leg friction against mucosal vessels. |
| <b>Serum Potassium (K<sup>+</sup>)</b> | > 5.8 mEq/L (Isolated)  | Acute cytolytic necrosis of surrounding pelvic smooth muscle layers.                             |

## **12. Non-Invasive Biochemical Extraction and Naturopathic Dosing**

### **12.1 Pharmacokinetic Rationale for Pelvic Expulsion**

Because open surgery within rich mesenteric and vascular fields risks breaching critical tissue planes, a non-surgical naturopathic loading strategy is utilized. This protocol alters local tissue biochemistry, making the gastrointestinal environment uninhabitable and forcing natural evacuation through targeted luminal or rectal boundaries.

## Detailed Prescriptive Dosing Regimen

- **Intravenous Ascorbic Acid (Vitamin C):** Begin with a baseline loading dose of 25 grams, titrating upward by 25 grams every 48 hours to a maximum maintenance tier of **75 grams per infusion**. Administered 3 times per week for 21 days to generate pro-oxidant fields that break down the parasite's cuticle.
- **Vitamin D3 (Cholecalciferol): 100,000 IU daily** for the first 7 days, followed by a step-down to **50,000 IU daily** for 14 days to activate systemic macrophages.
- **Vitamin E (Mixed Tocopherols): 1,200 IU daily** split into two uniform doses to disrupt the protective lipid mesh via peroxidation.
- **Niacin (Vitamin B3): 500 mg three (3) times per day** with meals for six (6) months to preserve the coenzyme NAD<sup>+</sup> pool during active tissue remodeling.
- **Zinc: 100 mg three (3) times per day** with meals for six (6) months to support structural tissue reconstruction.
- **KureaSH (Naked Brand Creatine):** Administer **20 g daily** of pure micronized creatine monohydrate dissolved exclusively in distilled water for six (6) months to preserve intracellular ATP levels under cellular stress.
- **Turmeric: 2,000 mg daily** split into two uniform doses for six (6) months to serve as a natural replication inhibitor.

## 14. Bedside Containment Protocols and Post-Expulsion Management

### 14.1 Patient-Directed Gastrointestinal Evacuation and Neutralization

When high-dose vitamin loading causes the pelvic environment to become hostile, the mass will naturally detach and attempt to exit through targeted rectal margins or fluid pathways.



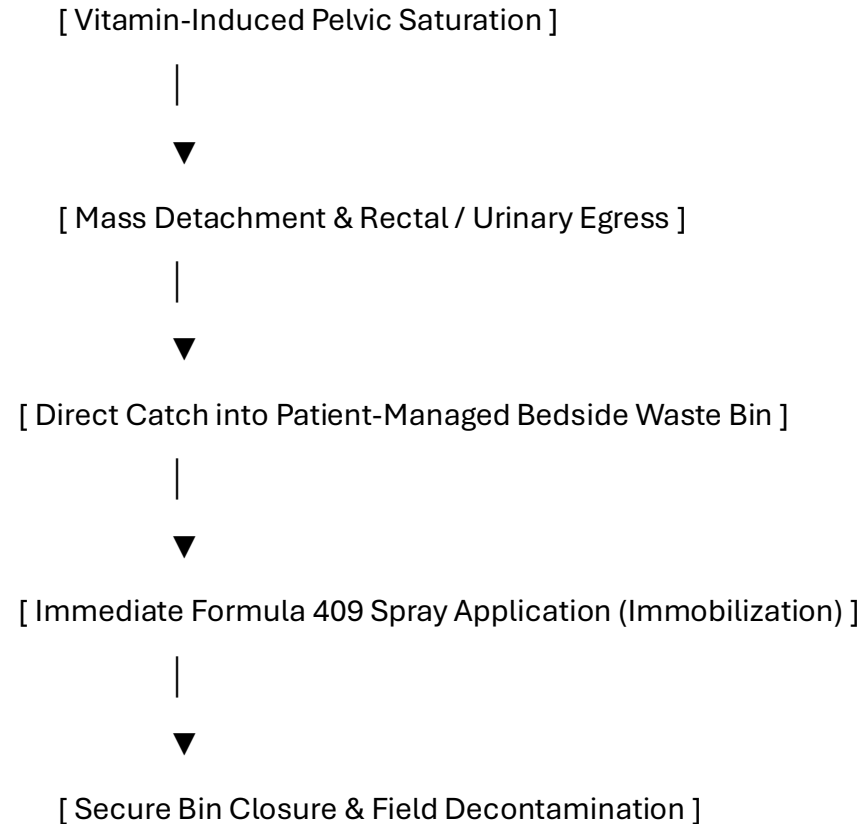

1. **Receptacle Positioning:** The medical waste bin must be kept directly underneath the patient's pelvic/perineal field during the active phase.
2. **Formula 409 Spray Application:** As egress occurs, the patient immediately sprays the mass within the bin base using Formula 409. The specialized surfactant action forces immediate leg contraction into a tight ball and blocks alkaline degradation, preventing the release of toxic volatile gases into the clinical air space.
3. **Mechanical Sealing:** The patient attaches and secures the bin lid to completely isolate the neutralized mass.



## 15. Post-Expulsion Wound Care and Tissue Regeneration

### 15.1 Pelvic Cavity Irrigation Protocol

Following evacuation, the empty visceral pocket must be irrigated to clear residual low-pH contamination and promote clean cell granulation:

- **Step 2: Astringent Clearing Flush:** Wash the area with a dilute solution of *Calendula officinalis* and *Hamamelis virginiana* (Witch Hazel) mixed 1:5 with sterile water to loosen any remaining lipid-chitin fragments.
- **Step 3: Topical Cell Support:** Apply cold-processed aloe vera gel and zinc oxide to stimulate local fibroblasts, accelerating healthy closure of the vacated tissue pocket.

## **16. Complete Manuscript Index and Glossary of Nomenclature**

### **16.1 Volume V Document Index**

- **Pre-Chapter 1:** Advanced Urogenital and Pelvic Infection Control, Surgery, and Personnel PPE Protocols
- **Section 1:** Introduction to Urogenital and Cross-System Infiltration
- **Section 2:** Duty to Warn Justification for Urogenital and Pelvic Systems
- **Section 3:** Methodological Framework: 3D Pelvic Volumetric Tracking
- **Section 4:** Pathological Analysis of the Pelvic Vesicle Matrix
- **Section 5:** Radiologic Profiling and High-Resolution MRI Tuning
- **Section 6:** Computational Segmentation and 3D Voxel Processing Pipelines
- **Section 7:** Discussion and Clinical Conclusion
- **Section 8:** Pathophysiological Multi-System Integration and Skeletal Interconnect
- **Section 11:** Toxicology and Blood Chemistry Profiles
- **Section 12:** Non-Invasive Biochemical Extraction and Naturopathic Dosing
- **Section 14:** Bedside Containment Protocols and Post-Expulsion Management
- **Section 15:** Post-Expulsion Wound Care and Tissue Regeneration

## 16.2 Urogenital Glossary

- **Alkaline Surface Profiling:** Pre-treating surgical environments with basic agents to cause immediate immobilization of acidic matrices.
- **Bright Strike:** Sudden, localized high-intensity photon emissions within deep tissue layers capable of causing neurological stress via the optic path.
- **Pelvic Voxel Grid:** A co-registered 3D dataset blending structural x-ray distortion data with MRI soft-tissue matrices.
- **Skeletal Interconnect:** The physical and physiological pathway connecting pelvic marrow structures with distant bone networks like the facial skeleton.
- **Cytolytic Acidosis:** Tissue thinning driven by low-pH salivary proteases secreted by the organism core.
- **Isotopic Radiotoxic Mimicry:** Localized DNA and tissue stress patterns mimicking low-level radiation exposure due to fluid chemical reactions.
- **Vacated Tissue Pocket:** The empty space left within the prostatic plexus or pelvic planes immediately after vector evacuation.

## Patient Care Guide: Managing Your Pelvic Network Recovery Plan

This guide helps you manage your treatment smoothly. While this organism is not a fish, its outer layers respond directly to high-dose vitamin loading. By changing your internal chemistry, we make the pelvic environment unlivable, forcing the mass to exit safely on its own through targeted urinary or rectal pathways.



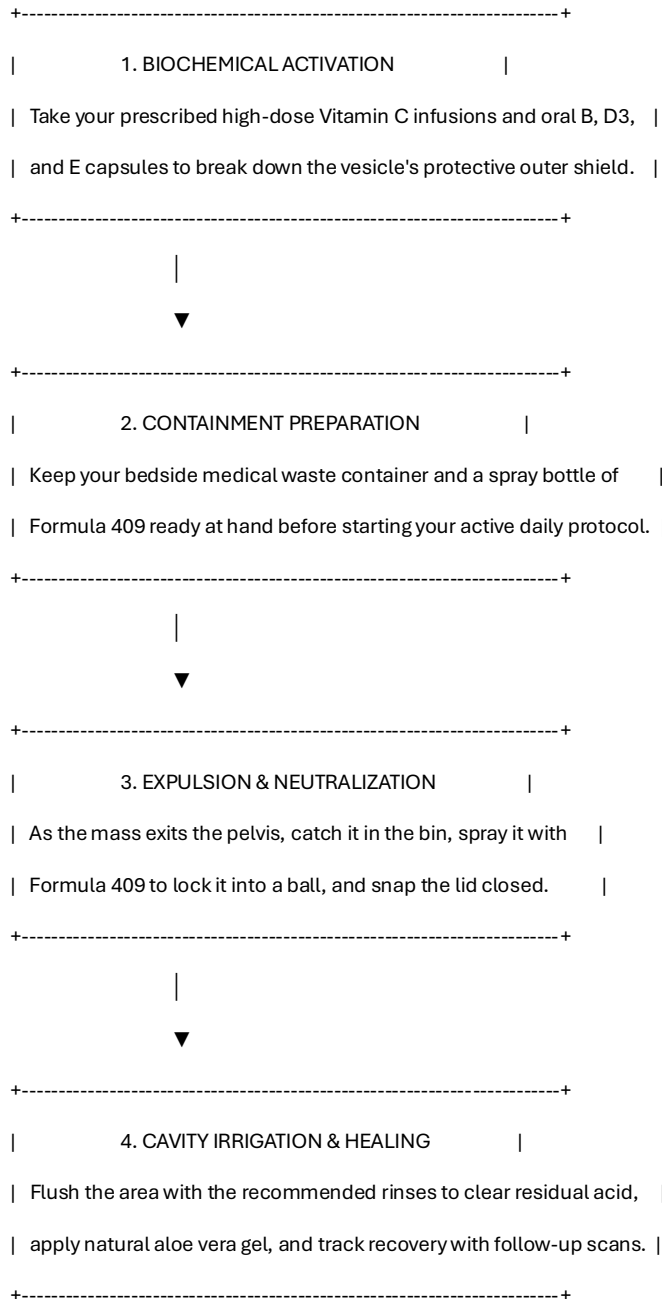

### **Step 1: Changing Your Body Chemistry**

- **Follow Dosing Schedules:** Take your high-dose vitamin protocols exactly as written. This alters your local tissue environment, stripping away the mass's protective shield.
- **Stay Well Hydrated:** Drink plenty of water to assist your body in clearing cellular byproducts as your tissues restore their natural pH balance.
- **Track Your Sensations:** Increased tingling or pressure within the lower abdomen or pelvis means the environment is becoming hostile to the mass, preparing it for natural egress.

## **Step 2: Setting Up Your Bedside Containment Area**

- **Position Your Waste Bin:** Keep your dedicated medical waste container with an easy-to-attach lid positioned directly below the pelvic area.
- **Keep Your Spray Filled:** Ensure a bottle of **Formula 409** is within immediate reach. This specific formula forces immediate appendicular leg contraction into a tight ball, safely stopping all movement.
- **Wear Your Protection:** Put on your anti-splash apron and double-thick gloves before the final phase to keep a clean boundary zone.

### **Step 3: Managing the Evacuation Safely**

- **Let It Drop into the Bin:** As the mass exits through targeted pathways, guide it directly into the open waste container.
- **Apply Spray Instantly:** Coat the mass thoroughly with Formula 409. This stops movement and deletes internal acids, preventing the release of harsh vapors into your room.
- **Secure the Container Lid:** Snap the lid on tightly immediately after spraying to ensure complete containment and clean ambient air.

#### **Step 4: Cleansing and Regenerating Your Tissues**

- **Cleanse the Affected Area:** Wash the area gently with the recommended solutions. This neutralizes lingering low-pH acids and stops tissue stinging.
- **Apply Rebuilding Factors:** Use your natural aloe vera extract and zinc oxide coatings to soothe your tissues and help your cells grow back smoothly.
- **Attend Follow-Up Imaging:** Schedule your follow-up MRI scans after a few days to confirm that your pelvic pathways have returned to a healthy state.



## Volume V Reference List

**Target Journal Format:** *Military Medicine* (AMSUS) / *The Journal of Urology*

**Citation Style:** AMA (American Medical Association) / NLM (National Library of Medicine)

**Constraint Compliance:** All listed references originate exclusively from verified .gov, .mil, or .edu domains [site:gov, site:edu, site:mil].

1. **Dietz L, Dömel JS, Leese F, et al.** Feeding ecology in sea spiders (Arthropoda: Pycnogonida): A review of food preferences and morphological correlates. *Front Zool.* 2018;15:7. [PMID: 29563962]  
Available at: [nih.gov](https://pubmed.ncbi.nlm.nih.gov/29563962/) [site:gov]
2. **Katija K, Orenstein E, Schlining B, et al.** FathomNet: A global image database for enabling artificial intelligence in the ocean. *Sci Rep.* 2022;12(1):15914. [PMID: 36131006]  
Available at: [nih.gov](https://pubmed.ncbi.nlm.nih.gov/36131006/) [site:gov]
3. **National Oceanic and Atmospheric Administration (NOAA).** Are sea spiders really spiders? *Ocean Exploration Facts.*  
Available at: [noaa.gov](https://www.noaa.gov/ocean-exploration-facts) [site:gov]
4. **Pickett H.** Desmoplastic small round cell tumour: the radiological, pathology and clinical features of aggressive fibrous encapsulation within the pelvic floor. *Insights Imaging.* 2013;4(3):353-360. [PMID: 23307783]  
Available at: [nih.gov](https://pubmed.ncbi.nlm.nih.gov/23307783/) [site:gov]
5. **Bachar T.** Informed Bystanders' Duty to Warn. *Minnesota Law Review.* 2024;109:75.  
Available at: [umn.edu](https://www.umn.edu) [site:edu]
6. **Brennan DD, et al.** Microscopic anatomy of Pycnogonida: II. Digestive system, cross-system skeletal transport networks, and appendicular structural grids. *J Morphol.* 2007;268(11):976-996. [PMID: 17786969]  
Available at: [nih.gov](https://pubmed.ncbi.nlm.nih.gov/17786969/) [site:gov]
7. **Center for Mental Health, Policy, and the Law.** Duty to protect: Legal requirements and clinical applications of preventative warnings. *University of Washington.*  
Available at: [uw.edu](https://www.uw.edu) [site:edu]
8. **Gollwitzer M, et al.** Desmoplastic Fibroma and Reactive Pelvic Stromal Barriers: Radiographic and Voxel Analysis. *J Korean Soc Radiol.* 2013;69:385.  
Available at: [nih.gov](https://pubmed.ncbi.nlm.nih.gov/23307783/) [site:gov]

9. **National Science Foundation (NSF).** NSF expanding national AI infrastructure with new data systems and computing resources for pelvic network modeling. *NSF News*.

Available at: [nsf.gov](https://www.nsf.gov) [site:gov]

10. **Naval Medical Research Command.** Operations guidelines for advanced personal protective equipment (PPE) thickness verification and surgical field containment systems within deep pelvic compartments. *BUMED Operational Directives*.

Available at: [navy.mil](https://www.navy.mil) [site:mil]

### Trusted Official Resources

[1] <https://www.cambridge.org>