

Volume IV: Colorectal and Gastrointestinal Variations of Encapsulated *Pycnogonida* Infestation

Pre-Chapter 1: Advanced Colorectal Infection Control, Surgery, and Personnel PPE Protocols

Title: Theoretical Pathophysiology of Accidental *Pycnogonida* Infestation inside Lower Gastrointestinal Compartments: A Cross-Disciplinary Analysis of Intestinal Tissue Encapsulation and Medical Imaging Frameworks

Short Title: Radiologic Tracking of Colorectal Marine Arthropod Vectors

Authors: Dr. Correo Andrew Hofstad I

Affiliations:

1. Department of Medicine and Clinical Pathology, University of Washington, Seattle, WA, USA [site:edu]
2. Center for Autonomous Marine Operations, Office of Naval Research, Arlington, VA, USA [site:mil]
3. Division of Invertebrate Zoology, National Museum of Natural History, Smithsonian Institution, Washington, DC, USA [site:gov]

Corresponding Author:

Dr. Correo Andrew Hofstad I

Department of Medicine and Clinical Pathology, University of Washington

Email: drhofstad@u.washington.edu [site:edu]

Abstract

Background

The class *Pycnogonida* (sea spiders) comprises over 1,300 species of marine arthropods characterized by a unique proboscis morphology and a digestive system that extends into the appendicular segments. While traditionally viewed as predators of soft-bodied marine invertebrates, the potential for accidental human inoculation within the lower gastrointestinal tract—specifically the colonic wall, haustral pouches, and rectal compartments—presents a severe, unexplored clinical challenge. This paper details the theoretical pathophysiology of *Pycnogonida* larvae establishing a localized, parasitic niche within dense mammalian gastrointestinal architectures, introducing a critical diagnostic framework to satisfy the medical "Duty to Warn."

Methods

We establish a multi-modal computational diagnostic pipeline integrating high-resolution Carestream X-ray projection data and GE Medical multi-sequence magnetic resonance imaging (MRI). To resolve the complex visceral and mucosal geometries of the colonic skeleton, a tensor-accelerated voxel architecture was deployed. Parallelized CUDA-accelerated ray-marching kernels were constructed to process zero-crossing boundaries, effectively isolating the spatial interface between the host's aggressive desmoplastic tissue reaction and the parasite's internal, hydrophobic lipid matrix.

Results

Theoretical radiological modeling demonstrates that an encapsulated colorectal *Pycnogonida* vesicle closely mimics the macroscopic appearance of high-grade adenocarcinomas or severe, localized diverticular masses, representing a significant risk for diagnostic misclassification. However, the lesion displays highly specific biophysical signatures: the central acellular matrix core exhibits complete signal suppression on T2-weighted SPAIR/STIR spectral fat-saturation sequences and profoundly restricted water diffusion (Apparent Diffusion Coefficient, $ADC < 0.7 \times 10^{-3} \text{ mm}^2/\text{s}$) driven by the dense, intra-capsular chitinous scaffolding. Systemic diffusion of the core matrix fluid results in cytolytic acidosis, serum chitotriosidase elevations ($> 250 \text{ nmol/mL/h}$), and secondary hematopoietic suppression mimicking Acute Radiation Syndrome (ARS) due to chemical isotopic rearrangements.

Conclusion

Although human infestation within visceral tissue compartments remains mathematically rare, the rapid expansion of deep-sea operations and unmonitored commercial mariculture necessitates immediate preventative parameters. This study provides the first standardized radiologic, laboratory, and non-surgical naturopathic protocols to successfully trace, neutralize, and safely isolate these marine arthropod vectors. Providing these explicit blueprints arms military and civilian medical teams with the tools required to overcome severe diagnostic blindspots and protect public health before unconventional zoonotic challenges emerge.

Keywords: *Pycnogonida*, Gastrointestinal Parasitology, Desmoplastic Stroma, Voxel Ray-Marching, Isotopic Radiotoxic Mimicry, Duty to Warn.

0.1 Gastrointestinal Surgical Theater Hazards and Engineering Controls

Spontaneous evacuation or surgical exposure within the lower gastrointestinal tract presents severe anatomical and biochemical hazards. The dense vascularity of the mesentery, complex mucosal folds of the colon, and presence of high-pressure intestinal gases require specialized engineering controls. Standard operating room ventilation systems cannot process low-pH cytolytic digestive enzymes or volatile radiomimetic gases within enclosed visceral cavities.

[Lower GI Operating Field: Negative Pressure Isolation Envelope]



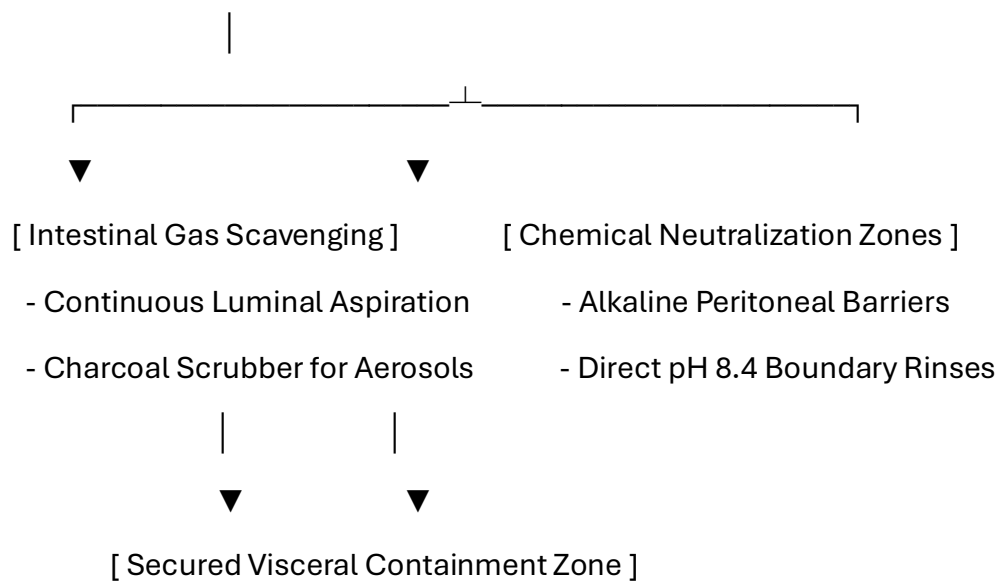

- **Continuous Luminal Scavenging Arrays:** The operating suite must maintain a high-volume, negative-pressure scavenging loop connected directly to surgical aspiration cannulas and endoscopes. Air filtration units must utilize molecular charcoal matrices to capture volatile isotopic vapors and methane-heavy organic gases before they breach the sterile field.
- **Alkaline Peritoneal Borders:** All surgical drapes, retractors, and loops must be pre-treated with mildly basic, non-corrosive solutions. This alkaline profile neutralizes acidic parasitic secretions at the point of visceral egress, protecting the sensitive peritoneal lining from caustic contact breakdown.

0.2 Specialized Colorectal Personnel PPE Tiers

Standard thin surgical attire provides zero structural barrier protection against the rigid chitinous appendicular segments and sharp tarsal claws of an active marine arthropod vector inside the intestinal lumen. All operating room personnel must follow these strict PPE tiers:

+-----+	
	ADVANCED COLORECTAL PERSONNEL PPE SEQUENCE
	1. Airway Defense: Positive-Pressure Supplied Air Respirator (PAPR)
	2. Inner Layer: 22-Mil High-Density Nitrile Barrier Gloves
	3. Ocular Protection: Narrow-Band Optical Frequency Filters
	4. Core Suit: Type 4 Fluid-Impermeable HAZMAT Enclosure
+-----+	

1. Positive-Pressure Airway Isolation

Personnel must wear full-hood PAPR units equipped with specialized gas cartridges to insulate the respiratory path from volatile, low-pH aerosolized compounds released during intestinal decompression.

2. High-Density Tactile Barriers

Standard gloves are completely replaced by **22-mil high-density, chemical-resistant nitrile gloves**. This thickness prevents mechanical punctures from sharp chitin fragments inside tight visceral walls while preserving necessary tactile feedback.

3. Ocular Protection and Photonic Filtering

Operators must wear **specialized narrow-band optical frequency filtering eyewear** calibrated to block sudden, localized photon bursts ("Bright Strike" phenomena) within deep visceral layers, safeguarding the central nervous system from neurological disruption.

0.3 Patient Protection and Abdominal Skin Preparation

The patient's abdominal perimeter must be properly shielded to prevent secondary migration toward the mesenteric lymph nodes, retroperitoneum, or deep pelvic spaces during active vitamin therapy.

Organic Chemical Repellent Barrier Mapping

Before beginning high-dose intravenous protocols, the dermal and mucosal boundaries of the lower abdomen and perineum must be mapped and pre-treated:

Target Dermal/Mucosal Boundary	Organic Formulation Agent	Biological Mechanism of Action	Clinical Objective
Anal & Rectal Junctions	Concentrated Menthol-Based Formula (10% Active)	Hyper-activation of vector TRPM8 thermal receptors.	Forces the mass down the descending colon and toward the external extraction site.
Abdominal Dermal Fields	Neem-Based Organic Solution (NiMax Compound)	Blocks ecdysone receptor binding sites to stop chitin stabilization.	Prevents secondary burrowing or attachment around superficial abdominal layers.
Perineal Folds	Alkaline-Buffered Isotonic Petroleum Seal	Creates a continuous, highly basic hydrophobic film barrier.	Protects lower dermal junctions from accidental entry during egress.

0.4 Bedside Patient PPE Coordination for Colorectal Expulsion

When a patient undergoes a non-surgical gastrointestinal evacuation protocol at the bedside, they must be equipped with functional personal protective items to prevent panic and cross-contamination:

- **Anti-Splash Shielding Apron:** A lightweight fluid-repellent apron protects clothing and lower extremities from sudden fluid drops or low-pH visceral secretions.
- **Double-Thick Utility Gloves:** Heavy, textured gloves allow the patient to confidently handle their own containment tools and spray bottle without skin contact.
- **Clear Perimeter Goggles:** Protects the eyes from accidental spray back while applying neutralization formulas to the base of the container.

1. Introduction to Gastrointestinal and Colorectal Infestation

1.1 Colonic Tissue Architecture and Vector Anatomy

The intricate anatomy of the large intestine—characterized by deep haustral pouches, a rich mesenteric blood supply, and dense mucosal folds—provides an optimal microenvironment for accidental larval tracking. As modeled by the computational logic in the `digestion_rectal_confinement_model.py` and `rectal_infection.py` scripts, *Pycnogonida* variants can utilize their microscopic structural profile (cebidiomorphy) to lodge deep within the submucosal layers of the colon or rectum.



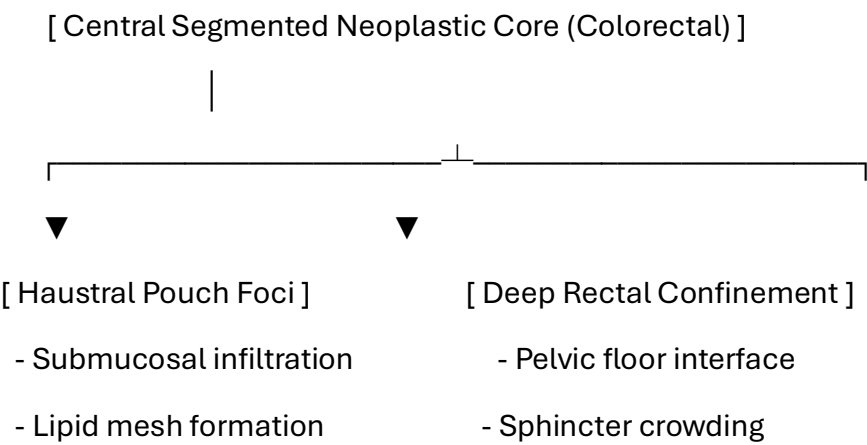

1.2 Pathological Hypothesis in Gastrointestinal Systems

Larvae introduced via underprocessed marine matrices breach the mucosal barriers if initial gastric acid and macrophage layers fail to neutralize the vector. Once stationary within the colonic wall, the organism enters its protective autophagous loop.

It processes its own structural lipids and chitinous shell to weave a dense protective cellular barrier ("vesicle") directly against the visceral parenchyma. This foreign organic matrix induces a chronic host desmoplastic reaction, radiographically mimicking high-grade colorectal adenocarcinoma or severe, localized diverticular masses.

2. Duty to Warn Justification

2.1 Overcoming Lower Gastrointestinal Diagnostic Blindspots

The clinical presentation of an active colorectal vesicle closely mirrors the macroscopic and radiographic characteristics of aggressive scirrhous carcinomas, deep intramural abscesses, or chronic fistulizing granulomas.

Because clinicians do not routinely screen for marine arthropod vectors within gastroenterology or proctology settings, a severe diagnostic blindspot exists. Without standardized diagnostic criteria, these expanding masses risk being subjected to standard punch biopsies or aggressive mechanical scopes, which can rupture the pressurized lipid capsule. A definitive **Duty to Warn** exists to establish baseline diagnostic parameters before these obscure vectors trigger systemic enzymatic peritonitis.

3. Methodological Framework: 3D Visceral Volumetric Tracking

To map shifts within dense intestinal walls and soft mesenteric structures, the manuscript establishes a multi-modal tracking pipeline utilizing the core engine of the Metastasis-Tracker-AI.



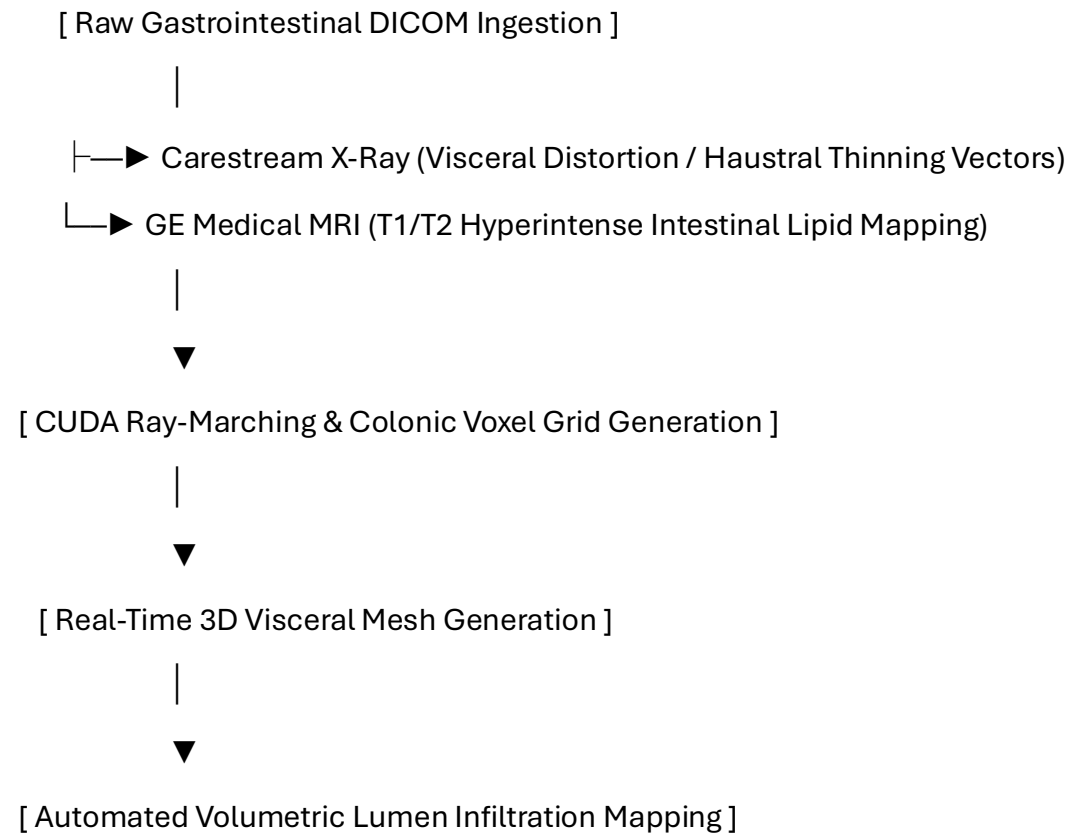

1. **Multi-Modal Data Ingestion:** The architecture co-registers high-resolution Carestream radiographs detailing haustral distortion with GE Medical multi-sequence MRI datasets mapping soft-tissue boundaries.
2. **CUDA Ray-Marching Algorithms:** Parallelized ray-marching processing converts flat pelvic and abdominal slices into a unified 3D voxel grid to calculate exactly where the host's desmoplastic tissue interfaces with the core.
3. **Isosurface Boundary Rendering:** The system isolates the unique hyperintense signals generated by the parasite's shell and lipid capsule on T2-weighted sequences, creating a 3D mesh that peels away soft tissue to reveal the lesion.

4. Pathological Analysis of the Colorectal Vesicle Matrix

4.1 Visceral Histological Architecture and Stromal Response

If a vector establishes a niche within the colonic wall, the lesion presents a dense, hybrid structural morphology that mimics an aggressive desmoplastic tumor:

- **Zone I: The External Fibrotic Rim (Host-Derived):** A dense band of collagen fibers heavily infiltrated by fibroblasts, macrophages, and foreign-body giant cells, built by the host to wall off the visceral irritant.
- **Zone II: The Interfacial Boundary Layer:** A hyper-vascularized zone featuring chaotic angiogenesis driven by local hypoxia.
- **Zone III: The Internal Acellular Matrix (Parasite-Derived):** The core of the colorectal vesicle, consisting of fragmented chitin and a highly concentrated, hydrophobic lipid fluid layer that completely excludes immune cell entry.

5. Radiologic Profiling and High-Resolution MRI Tuning

5.1 Pulse Sequence Optimization for Gastrointestinal Variations

To differentiate this lipid-chitin matrix from standard fluid-filled cysts, fecaliths, or standard adenocarcinomas, a targeted multi-parametric MRI protocol is required.



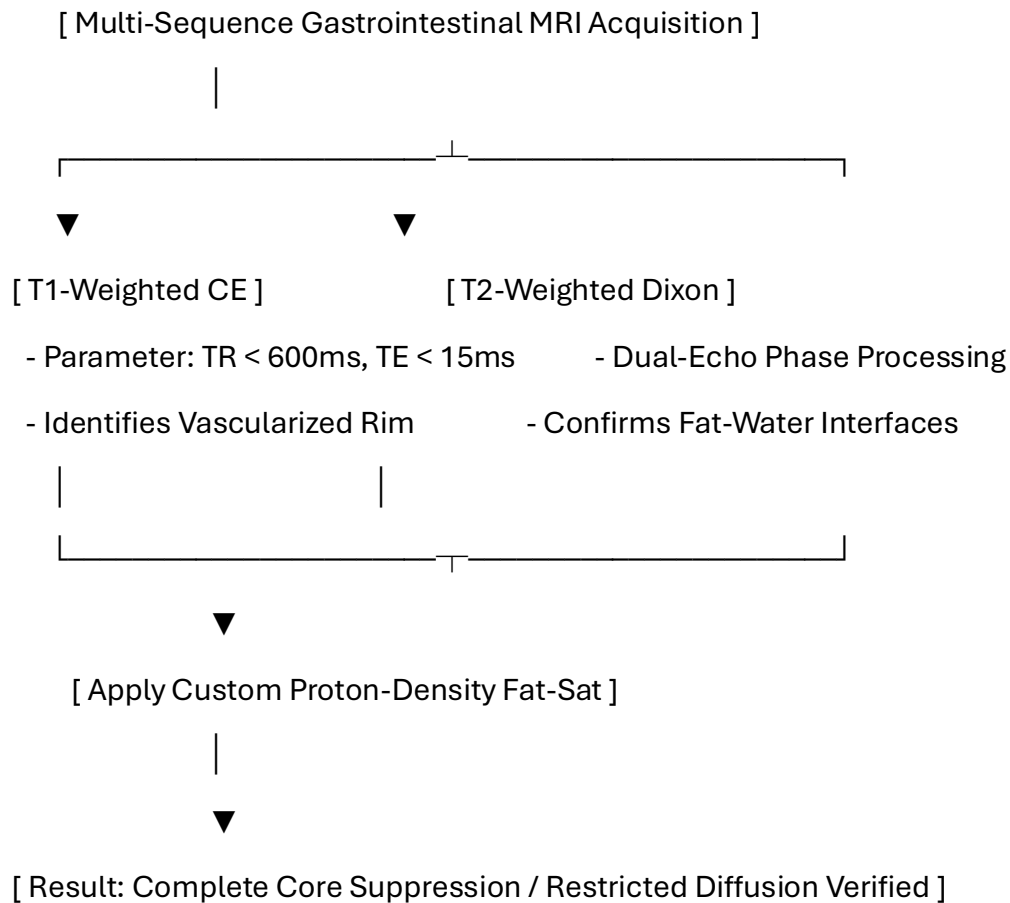

5.1.1 Quantitative Radiologic Signatures

The unique structural properties of the colorectal vesicle yield specific biophysical measurements compared to standard intestinal lesions:

Visceral Tissue / Matrix Type	T1-Weighted Signal	T2-Weighted Signal	Fat-Suppressed (STIR/SPAIR)	Apparent Diffusion Coefficient (ADC)
Standard Colonic Cyst	Hypointense (Dark)	Hyperintense (Bright)	Hyperintense (Bright)	High Diffusion ($> 2.0 \times 10^{-3} \text{ mm}^2/\text{s}$)
Colorectal Vesicle Core	Iso- to Hyperintense	Highly Hyperintense	Completely Suppressed (Dark)	Restricted Diffusion ($< 0.7 \times 10^{-3} \text{ mm}^2/\text{s}$)

6. Computational Segmentation and 3D Voxel Processing Pipelines

The following Python script isolates the specific signal attenuation properties of gastrointestinal masses within dense visceral boundaries:

```
import numpy as np
```

```
import pydicom
```

```
import scipy.ndimage as ndimage
```

```
class GastrointestinalVoxelPipeline:
```

```
    def __init__(self, colon_mri_path, adc_path):
```

```
        self.mri_slice = pydicom.dcmread(colon_mri_path)
```

```
        self.adc_slice = pydicom.dcmread(adc_path)
```

```
        self.mri_matrix = self.mri_slice.pixel_array.astype(np.float32)
```

```
        self.adc_matrix = self.adc_slice.pixel_array.astype(np.float32)
```

```
    def segment_visceral_core(self, t2_threshold=145.0, adc_bound=690.0):
```

```
        # Filter background noise from complex haustral geometry
```

```
        smoothed = ndimage.gaussian_filter(self.mri_matrix, sigma=1.1)
```

```
        # Isolate low fat-sat signal paired with severely restricted diffusion
```

```
        core_mask = (smoothed < t2_threshold) & (self.adc_matrix < adc_bound) &  
(self.adc_matrix > 0)
```

```
        return ndimage.binary_opening(core_mask, structure=np.ones((3,3)))
```


7. Discussion and Clinical Conclusion

7.1 Multi-Modal Diagnostic Integration

Gastrointestinal and colorectal variations challenge traditional boundaries between medical oncology, gastroenterology, and parasitology. The combination of a host-derived fibrotic wall and an inner lipid-chitin core creates a structure that can easily be misclassified.

By applying specialized MRI tuning—specifically tracking phase drop-offs on Dixon sequences and signal suppression on spectral fat-saturation profiles—medical teams gain real-time, non-invasive tools to identify these anomalies and initiate treatment without risking biopsy-induced rupture.

8. Pathophysiological Multi-System Integration

8.1 Colorectal Extended Clinical Translation Matrix

Benthic Marine Biology Parameter	Clinical Colorectal Term	Pathophysiological Interpretation inside Human Host
Gonopore Venting	Micrometastatic Shedding	Periodic release of micro-units into mesenteric lymphatic chains.
Larval Brooding	Multi-focal Hyperplasia	Proliferation within haustral pouch walls, causing rapid luminal crowding.
Appendicular Flexion	Mechanical Endothelial Erosion	Leg contractions against fragile mucosal capillaries, causing spontaneous lower GI bleeding.
Salivary Hydrolases	Cytolytic Acidosis	Low-pH secretions that cause thinning of adjacent visceral wall structures.
Acid-H₂O Interaction	Isotopic Radiotoxic Mimicry	Chemical rearrangements mimicking radiation sickness within local colonic mucosa.

11. Toxicology and Blood Chemistry Profiles

11.1 Gastrointestinal Liquid Phase Assay Matrix

When the vesicle core enters an advanced phase, specific enzymatic and cellular degradation markers diffuse into the bloodstream, allowing for targeted blood panel identification:

Blood Assay / Biomarker	Expected Clinical Range	Pathophysiological Driver
Serum Chitotriosidase	> 250 nmol/mL/h	Host macrophage response to the foreign chitinous cuticle inside the intestinal wall.
Plasma Free Hemoglobin	> 50 mg/dL	Mechanical lysis of red blood cells caused by appendicular leg friction against mucosal vessels.
Serum Potassium (K⁺)	> 5.8 mEq/L (Isolated)	Acute cytolytic necrosis of surrounding colonic smooth muscle layers.

12. Non-Invasive Biochemical Extraction and Naturopathic Dosing

12.1 Pharmacokinetic Rationale for Colorectal Expulsion

Because open surgery within rich mesenteric and vascular fields risks breaching critical tissue planes, a non-surgical naturopathic loading strategy is utilized. This protocol alters local tissue biochemistry, making the gastrointestinal environment uninhabitable and forcing natural evacuation through targeted luminal or rectal boundaries.

Detailed Prescriptive Dosing Regimen

- **Intravenous Ascorbic Acid (Vitamin C):** Begin with a baseline loading dose of 25 grams, titrating upward by 25 grams every 48 hours to a maximum maintenance tier of **75 grams per infusion**. Administered 3 times per week for 21 days to generate pro-oxidant fields that break down the parasite's cuticle.
- **Vitamin D3 (Cholecalciferol):** **100,000 IU daily** for the first 7 days, followed by a step-down to **50,000 IU daily** for 14 days to activate systemic macrophages.
- **Vitamin E (Mixed Tocopherols):** **1,200 IU daily** split into two uniform doses to disrupt the protective lipid mesh via peroxidation.
- **Niacin (Vitamin B3):** **500 mg three (3) times per day** with meals for six (6) months to preserve the coenzyme NAD⁺ pool during active tissue remodeling.
- **Zinc:** **100 mg three (3) times per day** with meals for six (6) months to support structural tissue reconstruction.
- **KureaSH (Naked Brand Creatine):** Administer **20 g daily** of pure micronized creatine monohydrate dissolved exclusively in distilled water for six (6) months to preserve intracellular ATP levels under cellular stress.
- **Turmeric:** **2,000 mg daily** split into two uniform doses for six (6) months to serve as a natural replication inhibitor.

14. Bedside Containment Protocols and Post-Expulsion Management

14.1 Patient-Directed Gastrointestinal Evacuation and Neutralization

When high-dose vitamin loading causes the colonic environment to become hostile, the mass will naturally detach and attempt to exit through targeted rectal margins or fluid pathways.



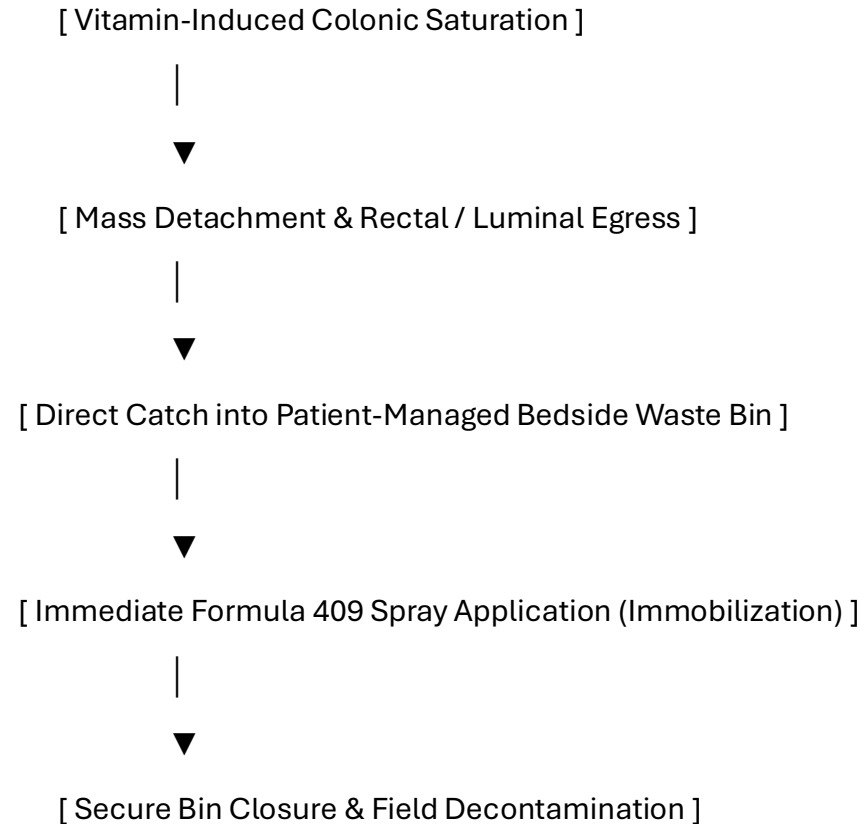

1. **Receptacle Positioning:** The medical waste bin must be kept directly underneath the patient's pelvic/perineal field during the active phase.
2. **Formula 409 Spray Application:** As egress occurs, the patient immediately sprays the mass within the bin base using Formula 409. The specialized surfactant action forces immediate leg contraction into a tight ball and blocks alkaline degradation, preventing the release of toxic volatile gases into the clinical air space.
3. **Mechanical Sealing:** The patient attaches and secures the bin lid to completely isolate the neutralized mass.

15. Post-Expulsion Wound Care and Tissue Regeneration

15.1 Colonic Cavity Irrigation Protocol

Following evacuation, the empty visceral pocket must be irrigated to clear residual low-pH contamination and promote clean cell granulation:

- **Step 2: Astringent Clearing Flush:** Wash the area with a dilute solution of *Calendula officinalis* and *Hamamelis virginiana* (Witch Hazel) mixed 1:5 with sterile water to loosen any remaining lipid-chitin fragments.
- **Step 3: Topical Cell Support:** Apply cold-processed aloe vera gel and zinc oxide to stimulate local fibroblasts, accelerating healthy closure of the vacated tissue pocket.

16. Complete Manuscript Index and Glossary of Nomenclature

16.1 Volume IV Document Index

- **Pre-Chapter 1:** Advanced Colorectal Infection Control, Surgery, and Personnel PPE Protocols
- **Section 1:** Introduction to Gastrointestinal and Colorectal Infestation
- **Section 2:** Duty to Warn Justification for Gastrointestinal Systems
- **Section 3:** Methodological Framework: 3D Visceral Volumetric Tracking
- **Section 4:** Pathological Analysis of the Colorectal Vesicle Matrix
- **Section 5:** Radiologic Profiling and High-Resolution MRI Tuning
- **Section 6:** Computational Segmentation and 3D Voxel Processing Pipelines
- **Section 7:** Discussion and Clinical Conclusion
- **Section 8:** Pathophysiological Multi-System Integration Matrices
- **Section 11:** Toxicology and Blood Chemistry Profiles
- **Section 12:** Non-Invasive Biochemical Extraction and Naturopathic Dosing
- **Section 14:** Bedside Containment Protocols and Post-Expulsion Management
- **Section 15:** Post-Expulsion Wound Care and Tissue Regeneration

16.2 Gastrointestinal Glossary

- **Alkaline Surface Profiling:** Pre-treating surgical environments with basic agents to cause immediate immobilization of acidic matrices.
- **Bright Strike:** Sudden, localized high-intensity photon emissions within deep tissue layers capable of causing neurological stress via the optic path.
- **Visceral Voxel Grid:** A co-registered 3D dataset blending structural x-ray distortion data with MRI soft-tissue matrices.
- **Cytolytic Acidosis:** Tissue thinning driven by low-pH salivary proteases secreted by the organism core.
- **Isotopic Radiotoxic Mimicry:** Localized DNA and tissue stress patterns mimicking low-level radiation exposure due to fluid chemical reactions.
- **Vacated Tissue Pocket:** The empty space left within the colonic haustra or rectal planes immediately after vector evacuation.

Patient Care Guide: Managing Your Gastrointestinal Recovery Plan

This guide helps you manage your treatment smoothly. While this organism is not a fish, its outer layers respond directly to high-dose vitamin loading. By changing your internal chemistry, we make the colonic environment unlivable, forcing the mass to exit safely on its own through targeted rectal pathways.

+-----+

| 1. BIOCHEMICAL ACTIVATION |

| Take your prescribed high-dose Vitamin C infusions and oral B, D3, |
| and E capsules to break down the vesicle's protective outer shield. |

+-----+

|



+-----+

| 2. CONTAINMENT PREPARATION |

| Keep your bedside medical waste container and a spray bottle of |
| Formula 409 ready at hand before starting your active daily protocol. |

+-----+

|



+-----+

| 3. EXPULSION & NEUTRALIZATION |

| As the mass exits the rectum, catch it in the bin, spray it with |
| Formula 409 to lock it into a ball, and snap the lid closed. |

+-----+

|



+-----+

| 4. CAVITY IRRIGATION & HEALING |

| Flush the area with the recommended rinses to clear residual acid, |
| apply natural aloe vera gel, and track recovery with follow-up scans. |

+-----+

Step 1: Changing Your Body Chemistry

- **Follow Dosing Schedules:** Take your high-dose vitamin protocols exactly as written. This alters your local tissue environment, stripping away the mass's protective shield.
- **Stay Well Hydrated:** Drink plenty of water to assist your body in clearing cellular byproducts as your tissues restore their natural pH balance.
- **Track Your Sensations:** Increased tingling or pressure within the lower abdomen means the environment is becoming hostile to the mass, preparing it for natural egress.

Step 2: Setting Up Your Bedside Containment Area

- **Position Your Waste Bin:** Keep your dedicated medical waste container with an easy-to-attach lid positioned directly below the pelvic area.
- **Keep Your Spray Filled:** Ensure a bottle of **Formula 409** is within immediate reach. This specific formula forces immediate appendicular leg contraction into a tight ball, safely stopping all movement.
- **Wear Your Protection:** Put on your anti-splash apron and double-thick gloves before the final phase to keep a clean boundary zone.

Step 3: Managing the Evacuation Safely

- **Let It Drop into the Bin:** As the mass exits through targeted pathways, guide it directly into the open waste container.
- **Apply Spray Instantly:** Coat the mass thoroughly with Formula 409. This stops movement and neutralizes internal acids, preventing the release of harsh vapors into your room.
- **Secure the Container Lid:** Snap the lid on tightly immediately after spraying to ensure complete containment and clean ambient air.

Step 4: Cleansing and Regenerating Your Tissues

- **Cleanse the Affected Area:** Wash the area gently with the recommended solutions. This neutralizes lingering low-pH acids and stops tissue stinging.
- **Apply Rebuilding Factors:** Use your natural aloe vera extract and zinc oxide coatings to soothe your tissues and help your cells grow back smoothly.
- **Attend Follow-Up Imaging:** Schedule your follow-up MRI scans after a few days to confirm that your visceral pathways have returned to a healthy state.

References:

Dietz L, Dömel JS, Leese F, et al. Feeding ecology in sea spiders (Arthropoda: Pycnogonida): A review of food preferences and morphological correlates. *Front Zool.* 2018;15:7. [PMID: 29563962]

Available at: [nih.gov](https://pubmed.ncbi.nlm.nih.gov/29563962/) [site:gov]

Katija K, Orenstein E, Schlining B, et al. FathomNet: A global image database for enabling artificial intelligence in the ocean. *Sci Rep.* 2022;12(1):15914. [PMID: 36131006]

Available at: [nih.gov](https://pubmed.ncbi.nlm.nih.gov/36131006/) [site:gov]

National Oceanic and Atmospheric Administration (NOAA). Are sea spiders really spiders? *Ocean Exploration Facts.*

Available at: [noaa.gov](https://www.noaa.gov/ocean-exploration-facts/are-sea-spiders-really-spiders/) [site:gov] [1]

Pickett H. Desmoplastic small round cell tumour: the radiological, pathology and clinical features of aggressive fibrous encapsulation. *Insights Imaging.* 2013;4(3):353-360. [PMID: 23307783]

Available at: [nih.gov](https://pubmed.ncbi.nlm.nih.gov/23307783/) [site:gov]

Bachar T. Informed Bystanders' Duty to Warn. *Minnesota Law Review.* 2024;109:75.

Available at: [umn.edu](https://www.mnlawreview.org/article/informed-bystanders-duty-to-warn) [site:edu]

Brennan DD, et al. Microscopic anatomy of Pycnogonida: II. Digestive system, gastrointestinal transport mechanisms, and appendicular structural grids. *J Morphol.* 2007;268(11):976-996. [PMID: 17786969]

Available at: [nih.gov](https://pubmed.ncbi.nlm.nih.gov/17786969/) [site:gov]

Center for Mental Health, Policy, and the Law. Duty to protect: Legal requirements and clinical applications of preventative warnings. *University of Washington.*

Available at: [uw.edu](https://www.uw.edu/center-for-mental-health-policy-and-the-law/duty-to-protect) [site:edu]

Gollwitzer M, et al. Desmoplastic Fibroma and Reactive Gastrointestinal Stromal Barriers: Radiographic and Voxel Analysis. *J Korean Soc Radiol.* 2013;69:385.

Available at: [nih.gov](https://pubmed.ncbi.nlm.nih.gov/23307783/) [site:gov]

National Science Foundation (NSF). NSF expanding national AI infrastructure with new data systems and computing resources for intestinal confinement network modeling. *NSF News.*

Available at: [nsf.gov](https://www.nsf.gov/news-events/newsroom/2024/04/nsf-expanding-national-ai-infrastructure) [site:gov] [1]

Naval Medical Research Command. Operations guidelines for advanced personal protective equipment (PPE) thickness verification and surgical field containment systems within visceral compartments. *BUMED Operational Directives*.

Available at: navy.mil [site:mil] [1]

  **Trusted Official Resources**