



Bhagwan Mahaveer Cancer Hospital & Research Centre

(Managed By K.G. Kothari Memorial Trust)
Jawahar Lal Nehru Marg, Jaipur 302017, Rajasthan
Toll Free 1800 121 1711 | T: +91 141 2700107, 2717777 | F: +91 141 2702021
E: info@bmchrc.org | www.bmchrc.org



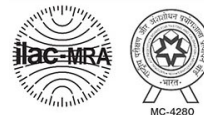

Investigation Report

Patient	Mr.SUNIL JAYASWAL	IP/Bill NO	2627221330
Registration No	H000055572	Order Date	12/08/2026 03:33 pm
Age/Gender	60 Years / Male	Sample ID	26081200462
Referred By	Dr. Shashikant Saini	Samp. Collection Dt	12/08/2026 05:49 pm
Sample Type	Tissue	Samp. Receive Date	12/08/2026 05:51 pm
Path No			
Result Date	18/08/2026 03:41 pm		

HISTOPATHOLOGY

Small Biopsy

Nature of Material Received : Small Biopsy from rectum

Clinical Details : ? Carcinoma rectum

Path No.: 30009-26

GROSS: Received multiple grey brown soft tissue pieces together measures 1.0x0.8x0.5 cm.

Block keys: I- Entire

Grossed by: Dr. Sharaddha

MICROSCOPIC EXAMINATION:

Sections examined bits of rectal mucosa. Subepithelium is small to round nuclei, 1-2 nucleoli. Occasional cells show area multinucleation in between the tumor cells are inflammatory infiltrated comprising of neutrophils, lymphocytes, 1-2 mitotic figures. Area of necrosis also appreciated. There is no origin of tumor tissue from subepithelium.

IMPRESSION: Poorly Differentiated Neoplasm infiltrating the subepithelial tissue.

Advise: Clinical correlation to look for lymphadenopathy.

IHC

Typed by: Kamlesh Banshiwal

Transcriptional errors checked by: Dr. Akshita

*** End of Report ***

Dr.Shashi Bansal

HOD and Sr. Consultant Pathologist (RMC-34029)

Transcription Error Checked By : ()

**** Please Correlate Clinically ****

Entered By : KAMLESH12961

Page 1 of 1

Reports are opinion only. Not valid for Medico legal purpose.
"The report relates only to the sample submitted"
In case of Clinicopathological discrepancy contact signing authority.
Slide & block (post reporting) will be issued, 24 hrs after receiving requisition from treating doctor (working day).
One slide will be retained in lab for future record.
Note :- Specimen would be preserved 3 months from the day of receipt, and if needed, may be collected within that period., Except for amputation (one month)
Slides & block would be preserved for 10 years from the day of receipt & may be collected during the period.