

Colorectal Histology examples (one per class)

tumour epithelium

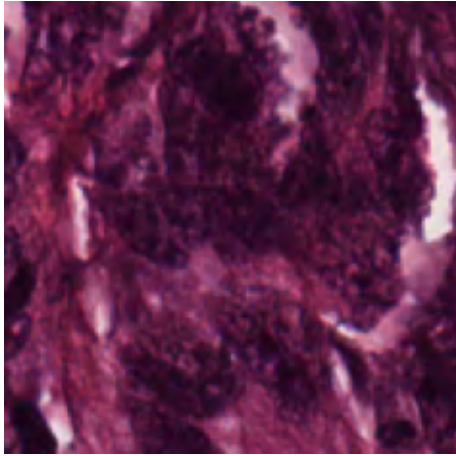

simple stroma

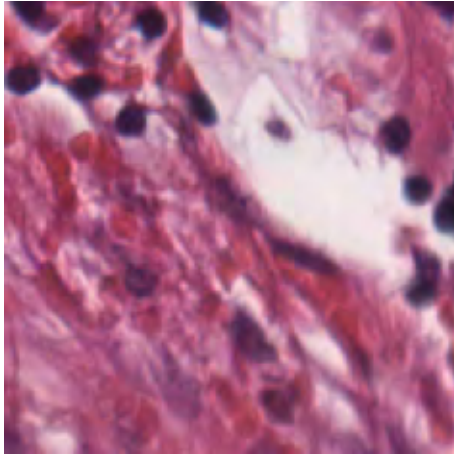

complex stroma

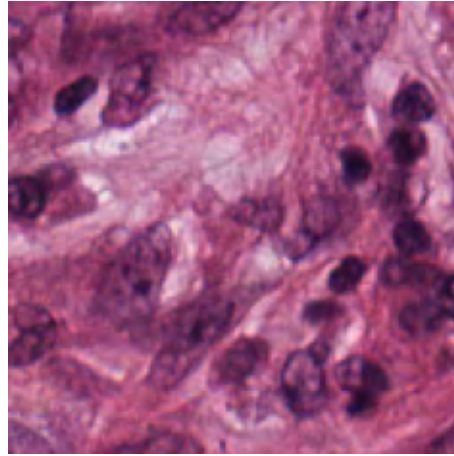

immune cell conglomerates

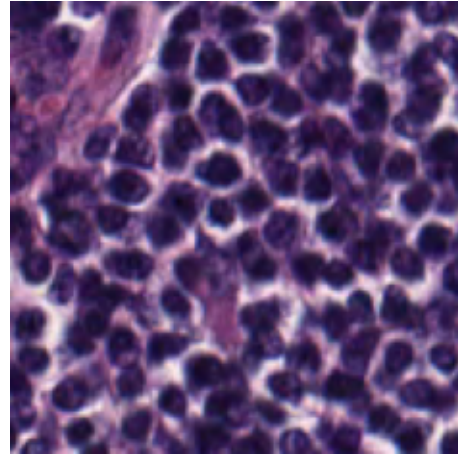

debris and mucus

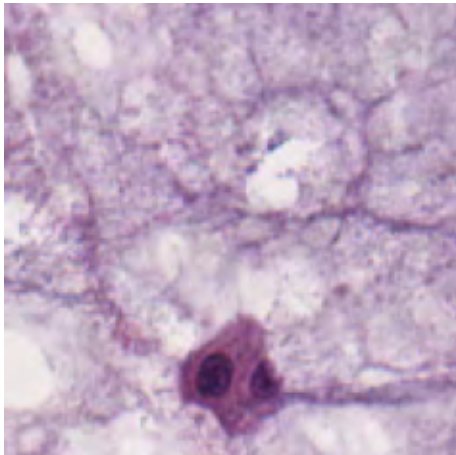

mucosal glands

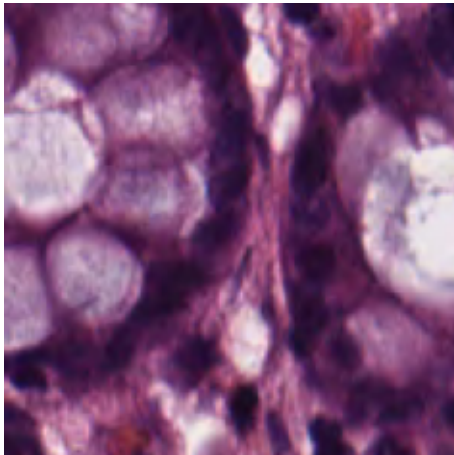

adipose tissue

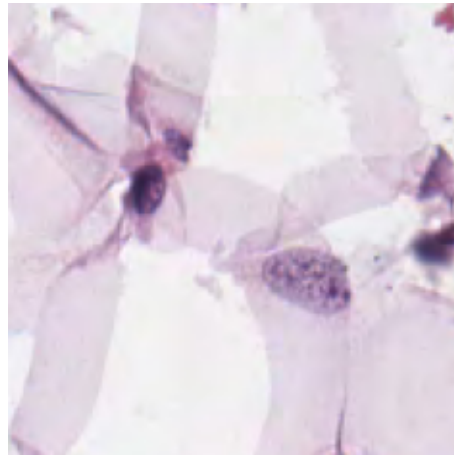

background

