Colorectal Histology examples (one per class)

tumour epithelium



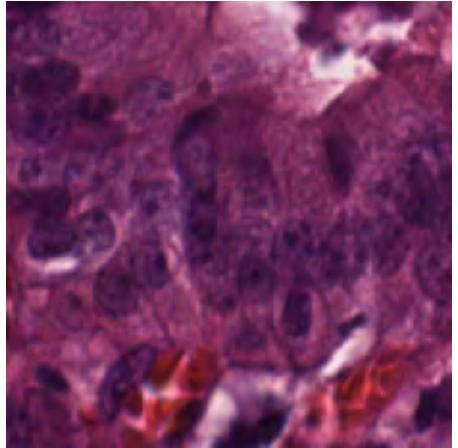

simple stroma



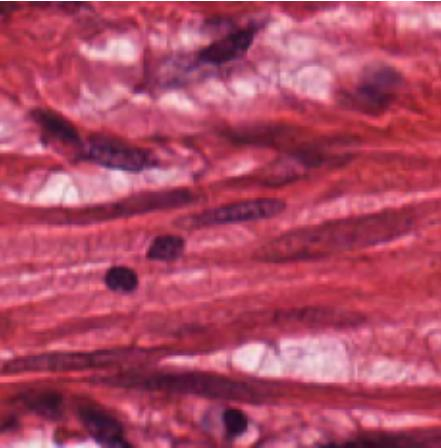

complex stroma



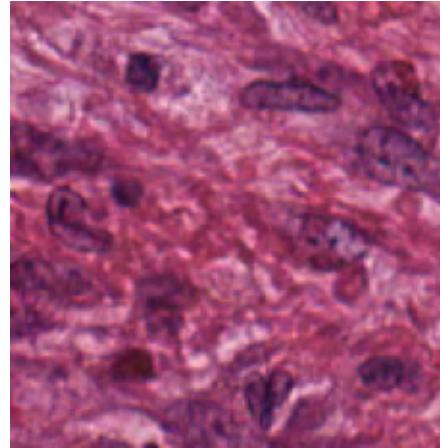

immune cell conglomerates



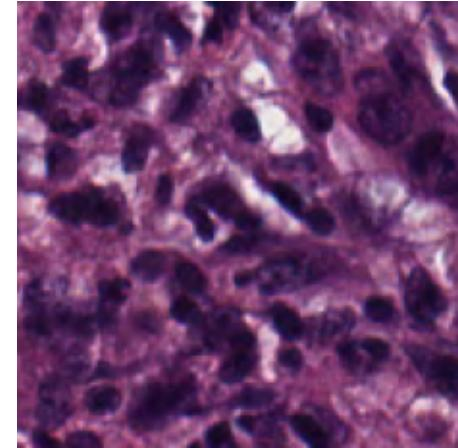

debris and mucus



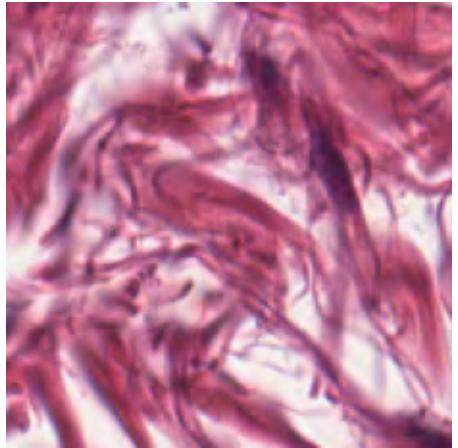

mucosal glands



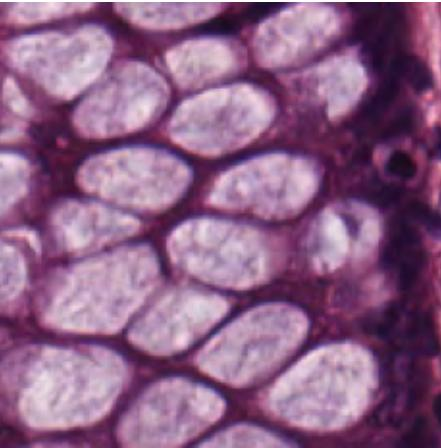

adipose tissue



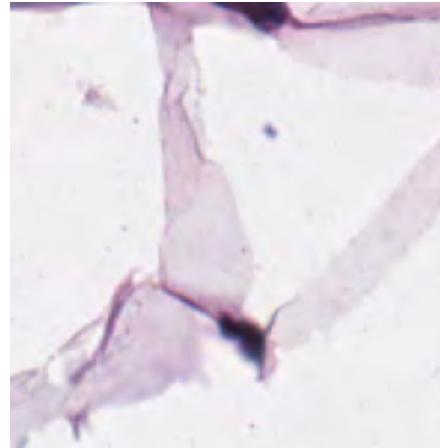

background

