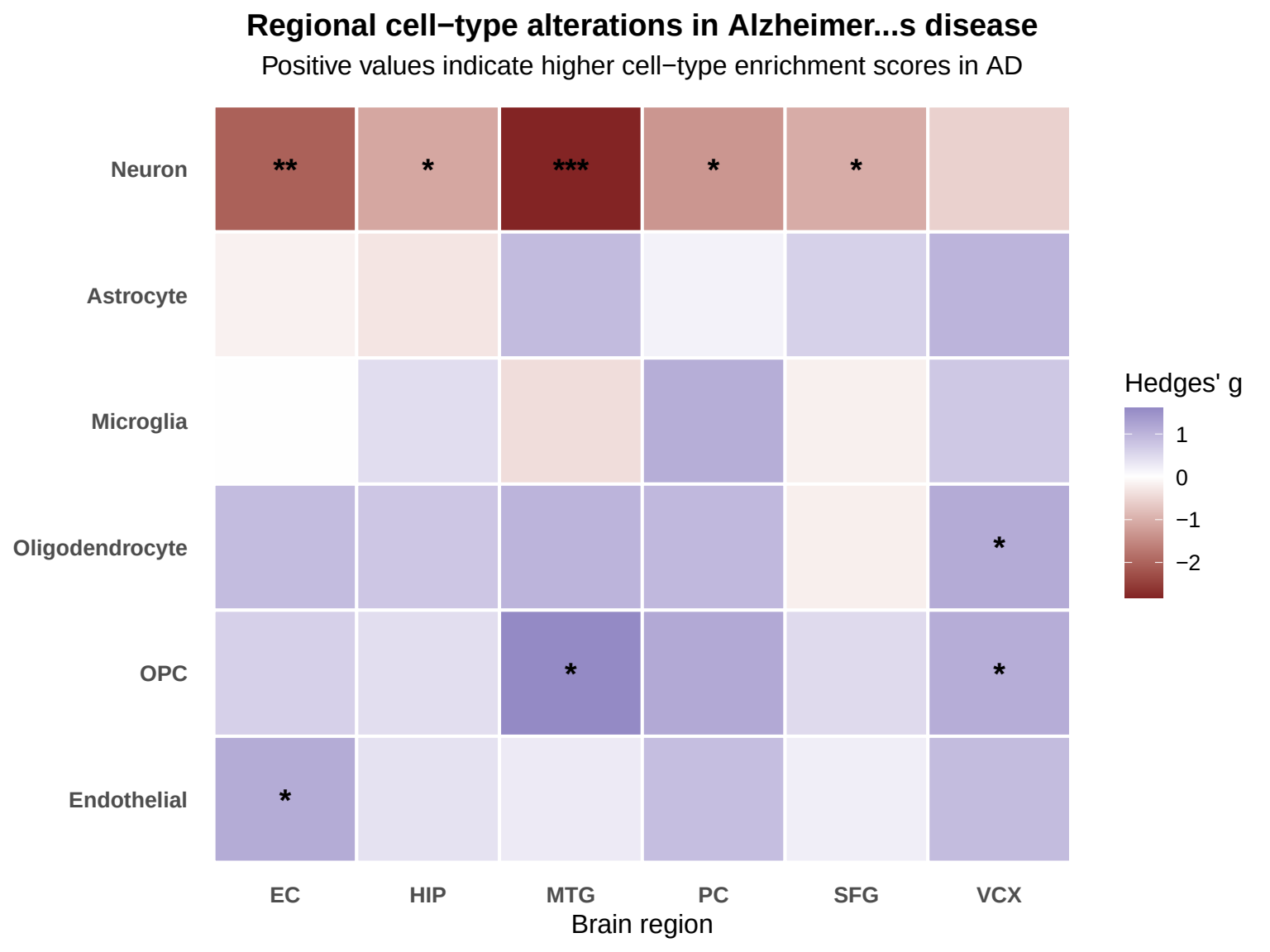
Regional cell−type alterations in Alzheimer...s disease
Positive values indicate higher cell−type enrichment scores in AD
Neuron
Astrocyte
Microglia
Oligodendrocyte
OPC
Endothelial
**
*
***
*
*
*
*
*
*
EC
HIP
MTG
PC
SFG
VCX
Brain region
Hedges' g
1
0
−1
−2