

Original Chest X-Ray

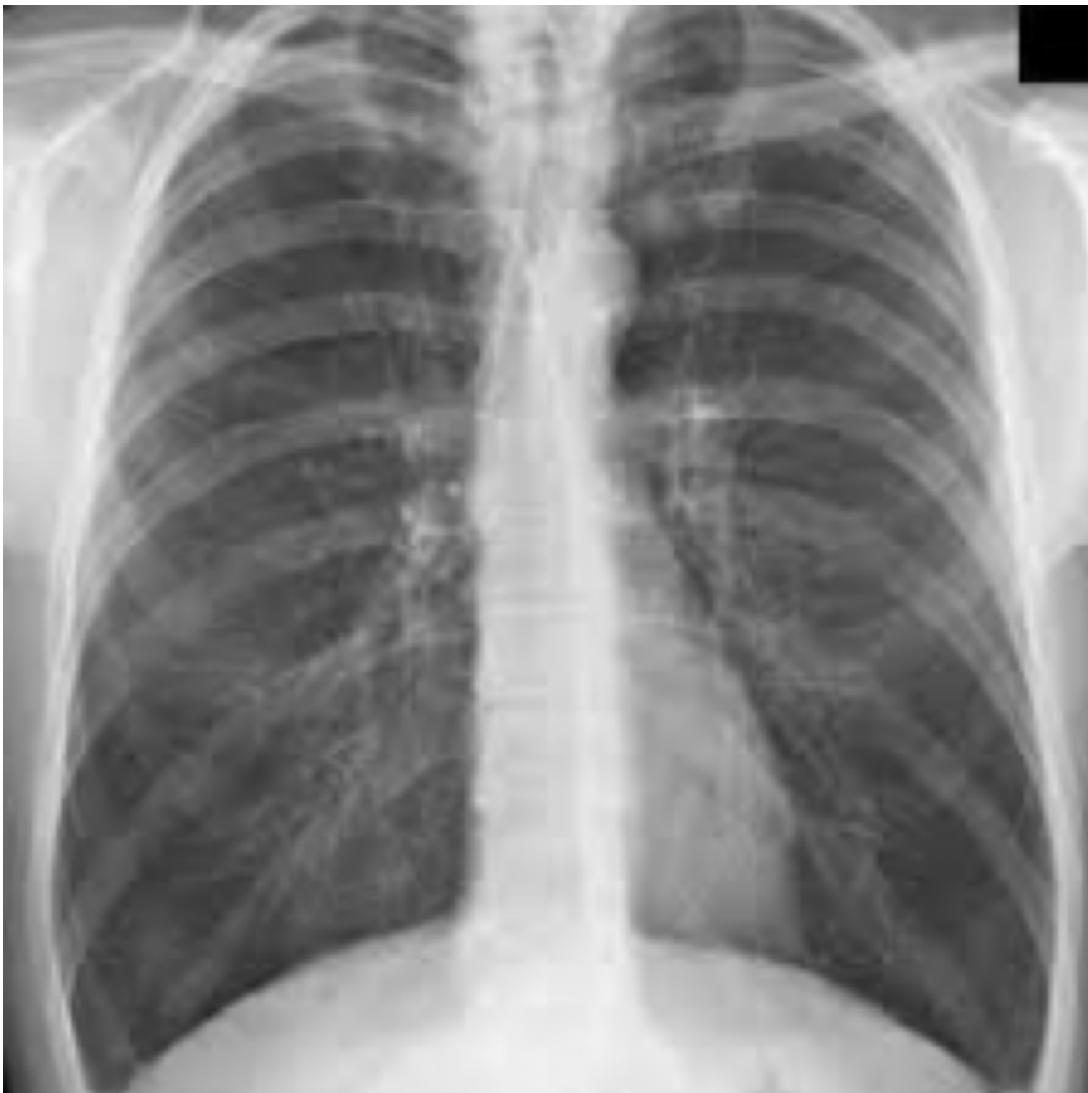

Grad-CAM: Pneumothorax

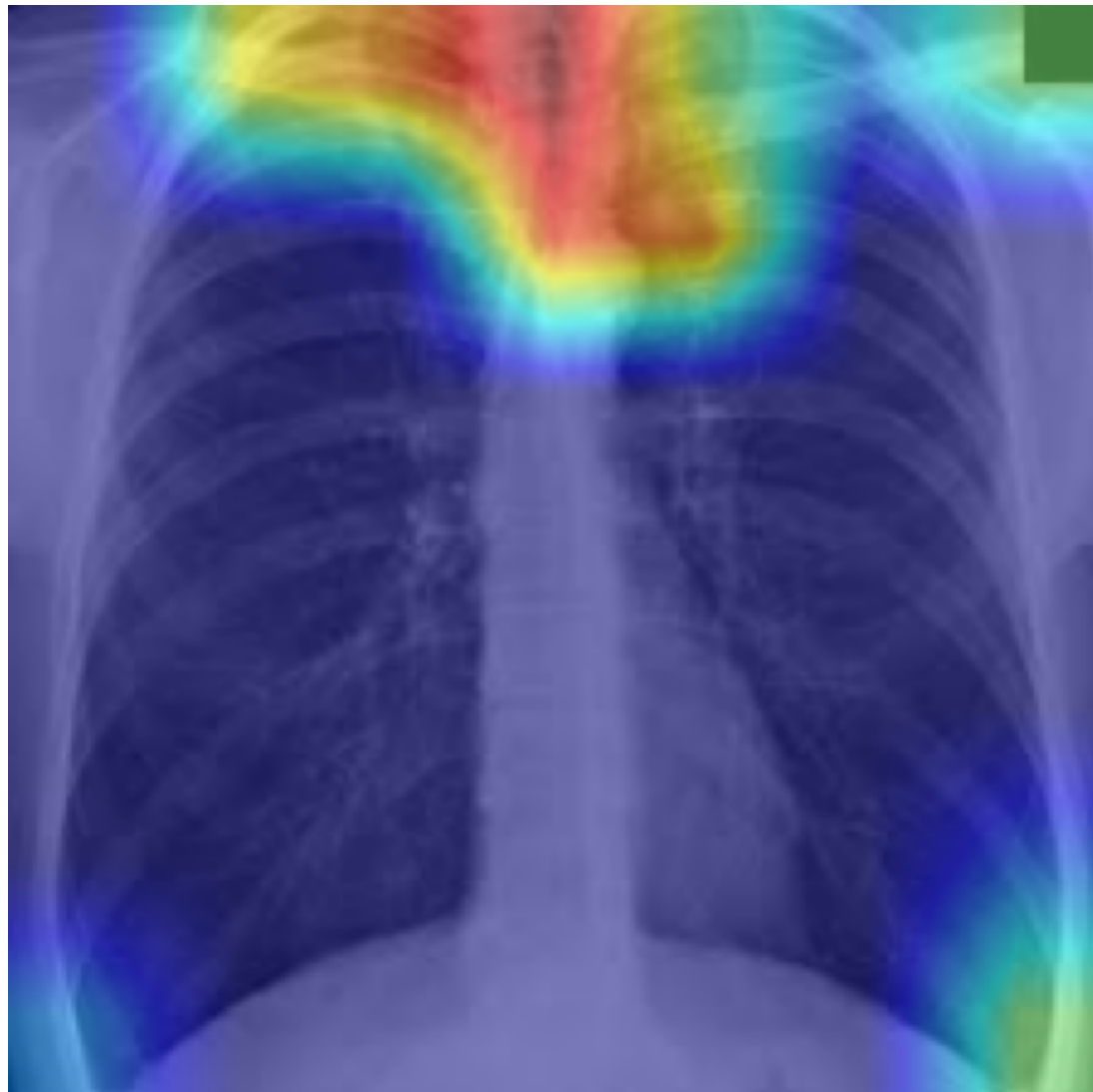

□ Top 3 Diagnostic Findings:

- Pneumothorax: 0.50
- Emphysema: 0.50
- Fibrosis: 0.40

□ Final Diagnosis: COPD