



DR0



microaneurysm



retinal hemorrhage

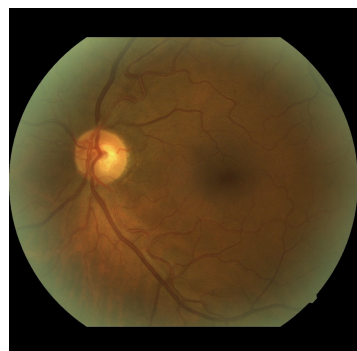

DR1



microaneurysm

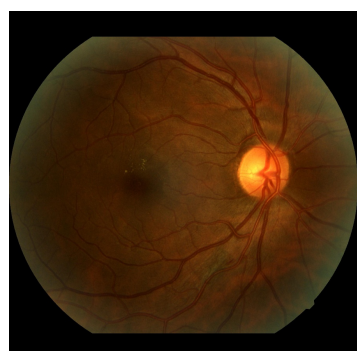

DR2



microaneurysm



retinal hemorrhage



hard exudate

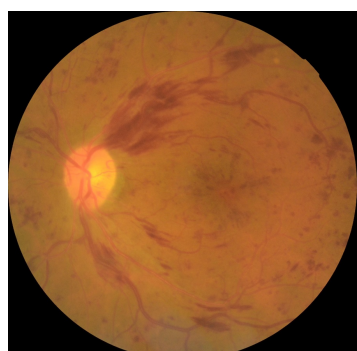

DR3



microaneurysm



retinal hemorrhage

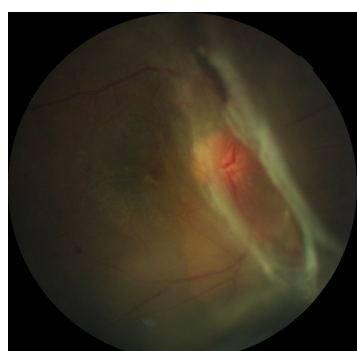

DR4



microaneurysm



retinal hemorrhage



neovascularization



vitreous hemorrhage



fibrous proliferation