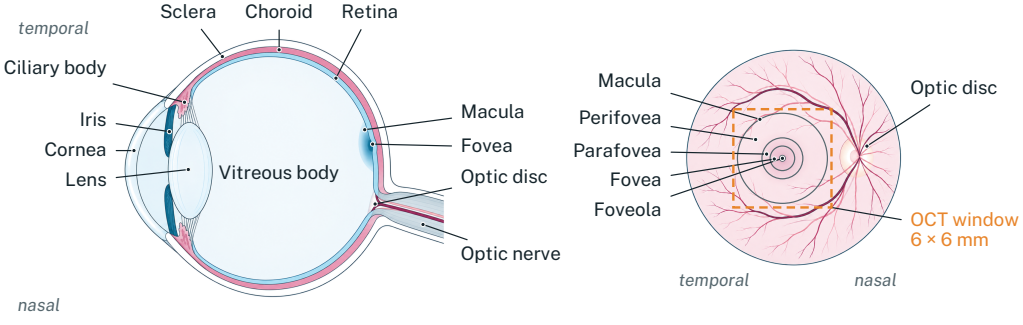

temporal
Sclera
Choroid
Retina
Ciliary body
Iris
Cornea
Lens
Vitreous body
Macula
Fovea
Optic disc
Optic nerve
nasal
Macula
Perifovea
Parafovea
Fovea
Foveola
Optic disc
OCT window
6 × 6 mm
temporal
nasal