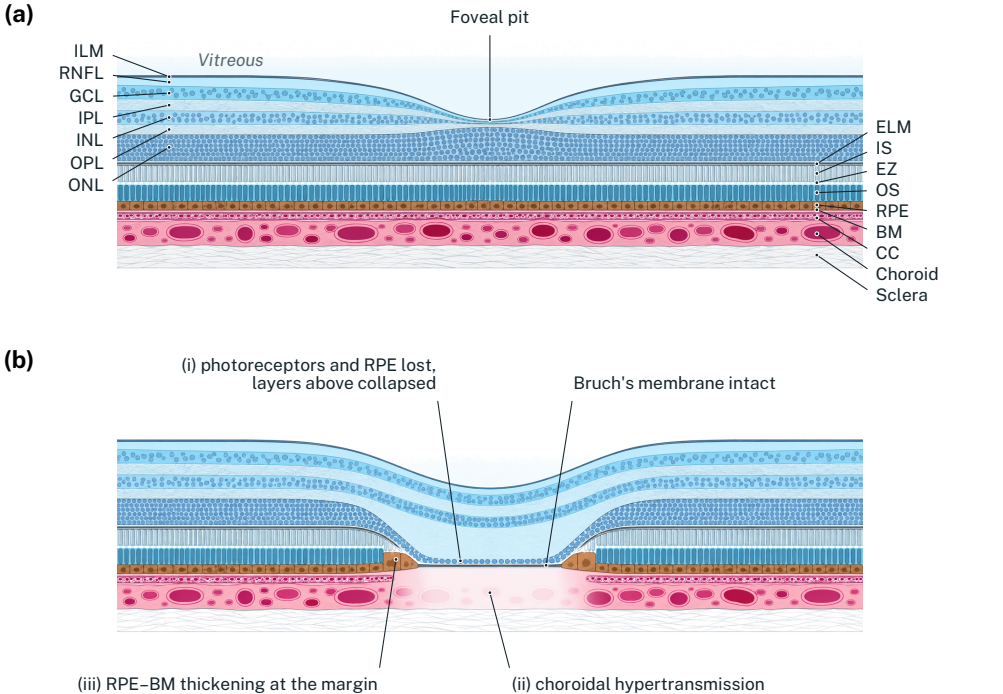

(a)
Foveal pit
ILM
RNFL
GCL
IPL
INL
OPL
ONL
Vitreous
ELM
IS
EZ
OS
RPE
BM
CC
Choroid
Sclera
(b)
(i) photoreceptors and RPE lost, layers above collapsed
Bruch's membrane intact
(iii) RPE–BM thickening at the margin
(ii) choroidal hypertransmission