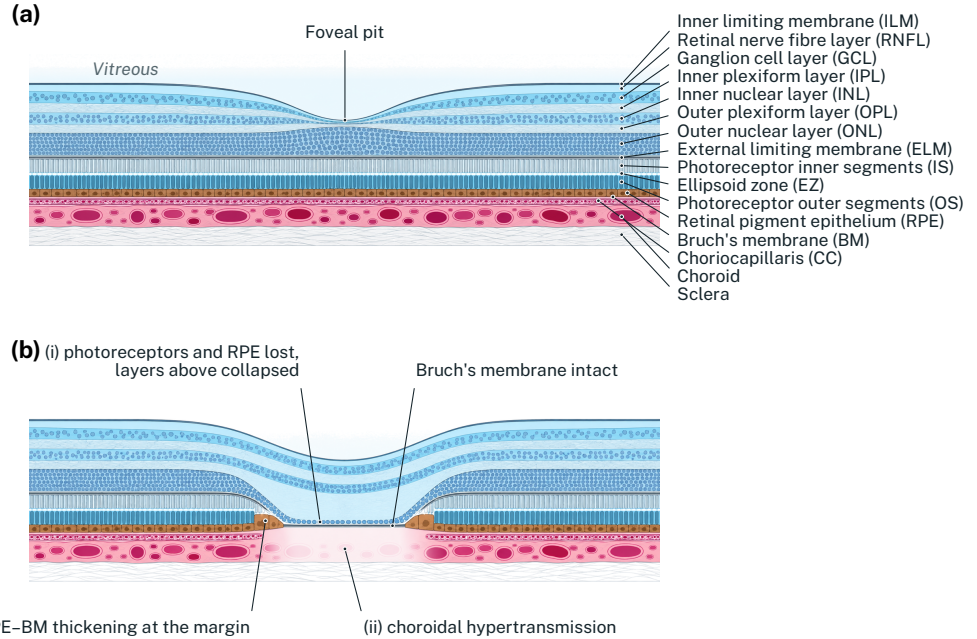

(a)
Foveal pit
Vitreous
Inner limiting membrane (ILM)
Retinal nerve fibre layer (RNFL)
Ganglion cell layer (GCL)
Inner plexiform layer (IPL)
Inner nuclear layer (INL)
Outer plexiform layer (OPL)
Outer nuclear layer (ONL)
External limiting membrane (ELM)
Photoreceptor inner segments (IS)
Ellipsoid zone (EZ)
Photoreceptor outer segments (OS)
Retinal pigment epithelium (RPE)
Bruch's membrane (BM)
Choriocapillaris (CC)
Choroid
Sclera
(b) (i) photoreceptors and RPE lost, layers above collapsed
Bruch's membrane intact
(iii) RPE–BM thickening at the margin
(ii) choroidal hypertransmission