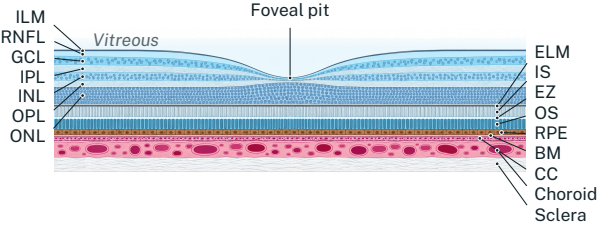
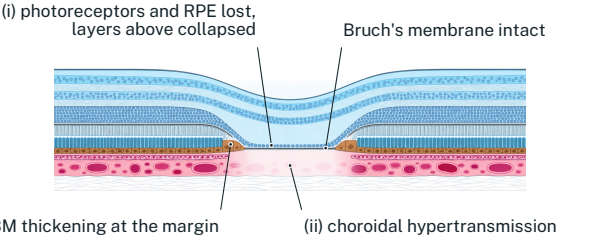
(a)



(b)



Layers, from the vitreous down

ILM	Inner limiting membrane
RNFL	Retinal nerve fibre layer
GCL	Ganglion cell layer
IPL	Inner plexiform layer
INL	Inner nuclear layer
OPL	Outer plexiform layer
ONL	Outer nuclear layer
ELM	External limiting membrane
IS	Photoreceptor inner segments
EZ	Ellipsoid zone
OS	Photoreceptor outer segments
RPE	Retinal pigment epithelium
BM	Bruch's membrane
CC	Choriocapillaris