

Patient Information Form

Record of a patient's medical details

Patient Name

Kasun	Tharaka
-------	---------

Patient ID Number

NL00001

Patient MRI Scan

C:\fakepath\MRI (57).jpg



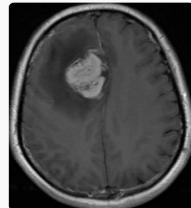

Patient Age

13 - 18 (Teen)

Patient Gender

Male Female

Patient Tumor Type

Glioma Meningioma Pituitary No Tumor

Patient Medical History

Hypertension, Type 2 Diabetes

Patient Previous Treatments

Metformin 500mg – Twice daily (for diabetes) Amlodipine 5mg – Once daily (for hypertension)

I accept the Terms and Conditions.

Generate Your Treatment

Record of a patient's medical details

Generate Your Treatment Plan

Recommended Treatment Plan

For a teen with Meningioma, surgical resection is the primary treatment. Observation with MRI every 6 months may be advised for small, asymptomatic tumors. Special consideration: Monitor bone growth and recovery post-surgery.

Generate PDF