Beyin MR: aynı test görüntüsünde gerçek etiket ve tahminler (modeller tohum 0; her sınıftan rastgele 2 test görüntüsü, seçim modellerin sonucuna bakmadan)

Gerçek: Meningiom



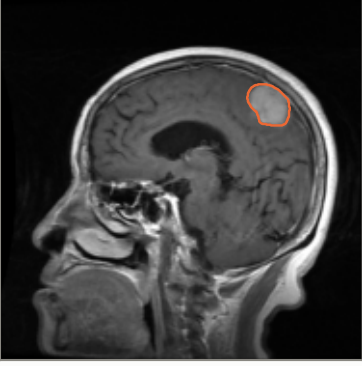

Gerçek: Meningiom



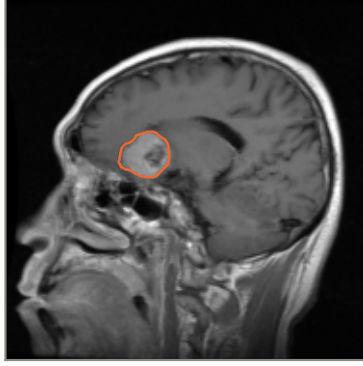

Gerçek: Gliom



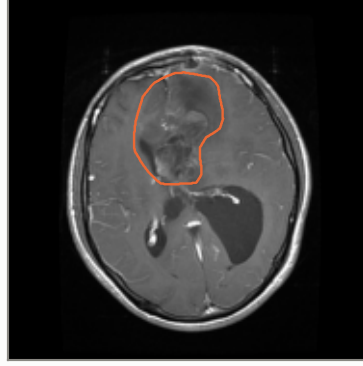

Gerçek: Gliom



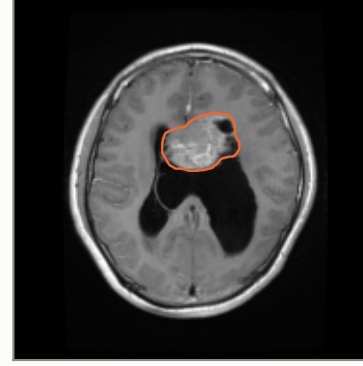

Gerçek: Hipofiz tümörü

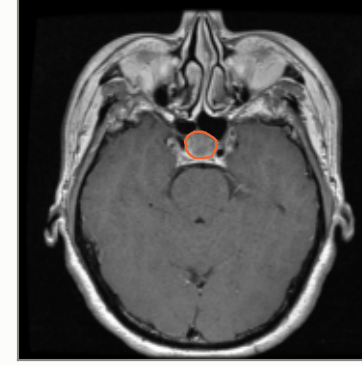

Gerçek: Hipofiz tümörü

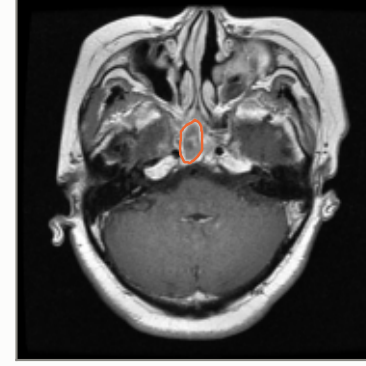

Özgün görüntü
(turuncu: ROI)

Meningiom (%100)
doğru



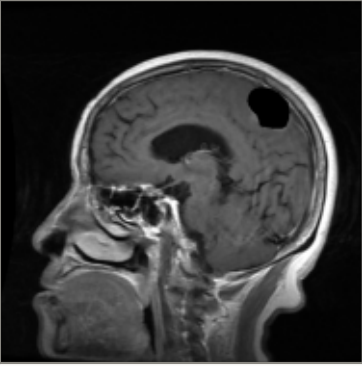

Meningiom (%86)
doğru



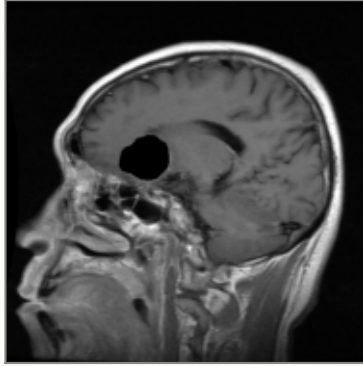

Gliom (%100)
doğru



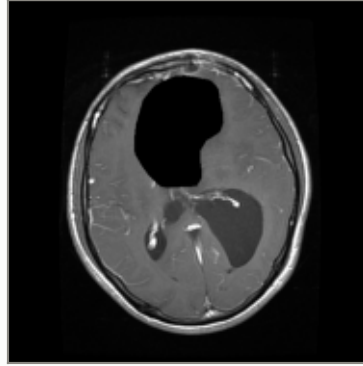

Gliom (%87)
doğru



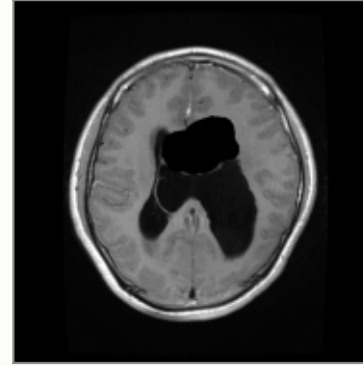

Hipofiz tümörü (%100)
doğru

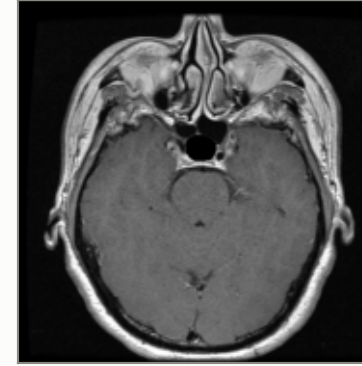

Hipofiz tümörü (%100)
doğru

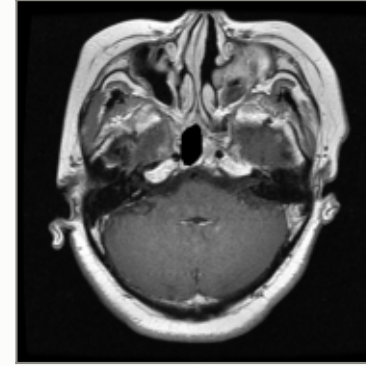

Sunucunun gördüğü
(Π _ROI) ve
saldırganın tahmini

Meningiom (%67)
doğru



Meningiom (%58)
doğru



Gliom (%97)
doğru



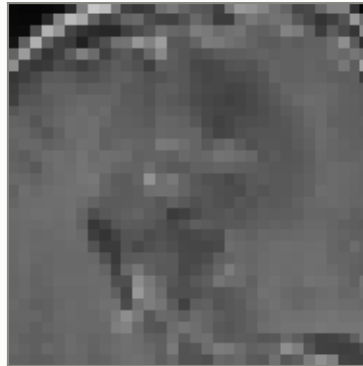

Meningiom (%56)
YANLIŞ



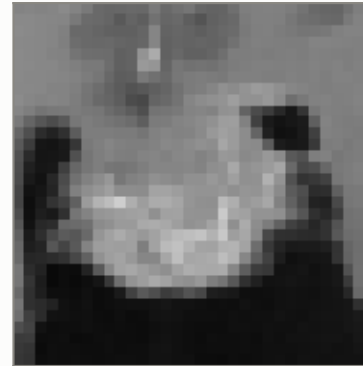

Hipofiz tümörü (%99)
doğru



Hipofiz tümörü (%97)
doğru



FoveaHE'nin şifrelediği
odak (32x32) ve
Model D tahmini