Grad-CAM Comparison: 4-Class CNN vs MedViT V2

Original MRI

Glioma



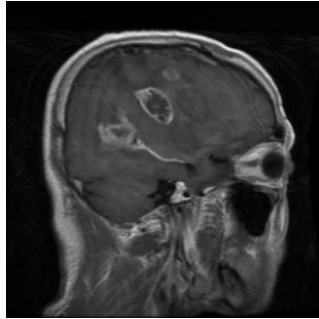

Meningioma



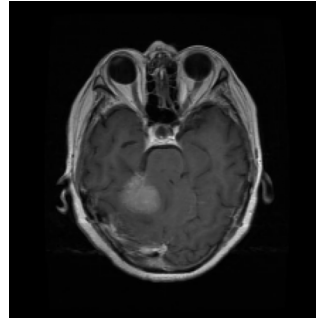

No Tumor



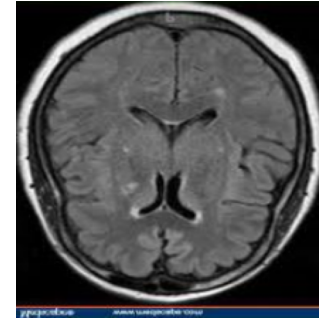

Pituitary



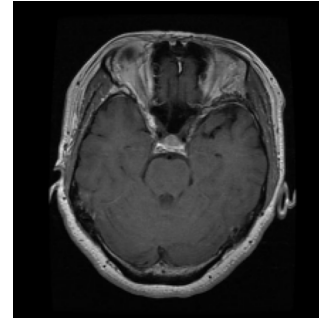

4-Class CNN
(Grad-CAM)



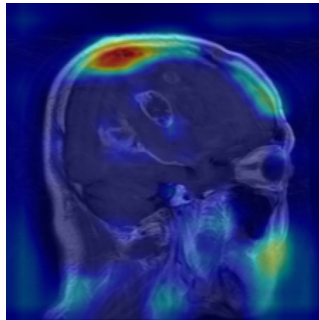

conf = 0.999



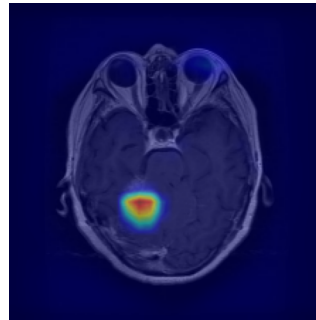

conf = 0.998

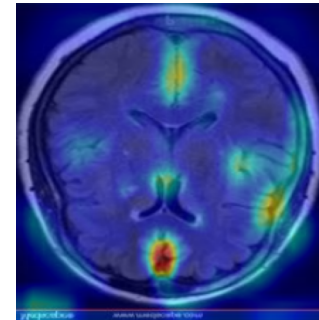

conf = 1.000

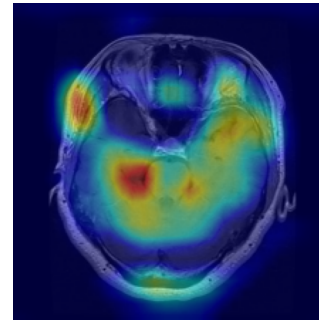

conf = 1.000

MedViT V2
(Grad-CAM)



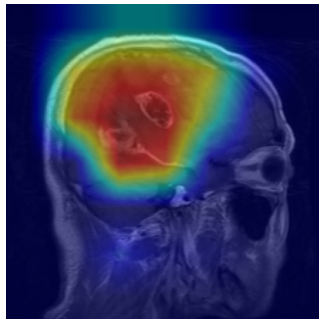

conf = 0.992



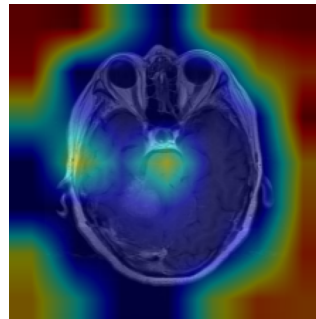

conf = 0.993



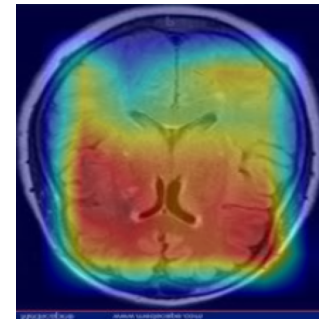

conf = 0.994



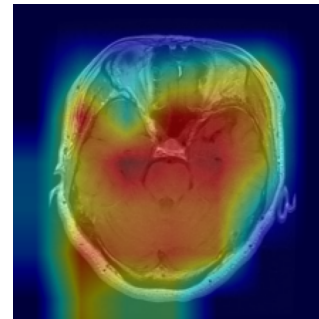

conf = 0.998