muniraj k (56, Male)

Patient ID: 89634

Diabetes
13 years**Hypertension**
N/A**Cataract:** Right eye
N/A**Left eye**
N/A**Retinal Screening Report**

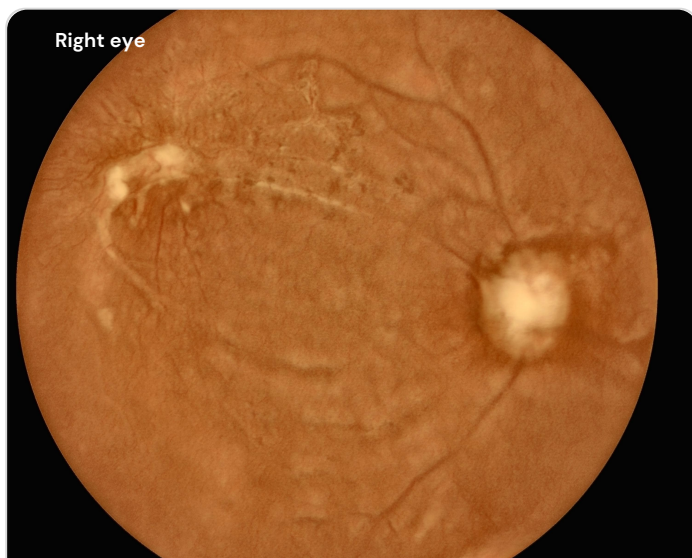

- **Diabetic Retinopathy: Grade 4: proliferative diabetic Retinopathy**
- **Diabetic Macular Edema: Centre involving clinically significant DME**



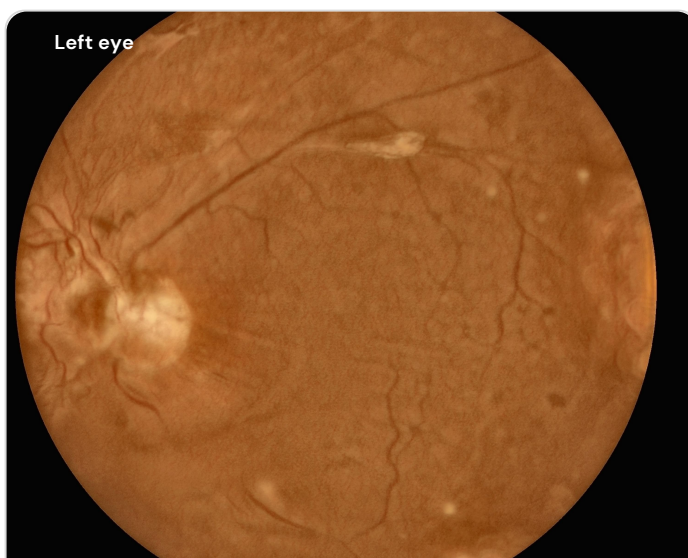

- **Diabetic Retinopathy: Grade 4: proliferative diabetic Retinopathy**
- **Diabetic Macular Edema: Centre involving clinically significant DME**

Recommendations: Refer to Ophthalmologist**Additional comments:**

Both Eyes – Lasered PDR noted.

Reported by:

Dr Lavanya K C