

Original

Context

Patient Profile



A previously healthy 40-year-old man presented **1** with a 3-month history of a right breast mass slowly enlarging with associated pain. **2** The patient denied history of local trauma, and his family history was negative regarding breast or ovarian cancers. **3** The patient had no history of liver disease, hormonal therapy, or radiation to the chest wall. **4** The physical examination disclosed an obese man with no signs of hypogonadism, liver failure. **5** There was a 3.4-cm hard, irregular, mobile nodule in the retroareolar area of the right breast, tethered to the overlying skin but not fixed to the underlying muscle. **6** There were no other masses on the chest.

Query



What is the diagnosis?

- A. Gynecomastia
- B. Lipoma
- C. Carcinoma
- D. Epidermal inclusion cyst

Correct Answer:
C. Carcinoma

Round 1: Annotations

Physician

Majority-Vote Labels

53 Trainees + 7 Physicians



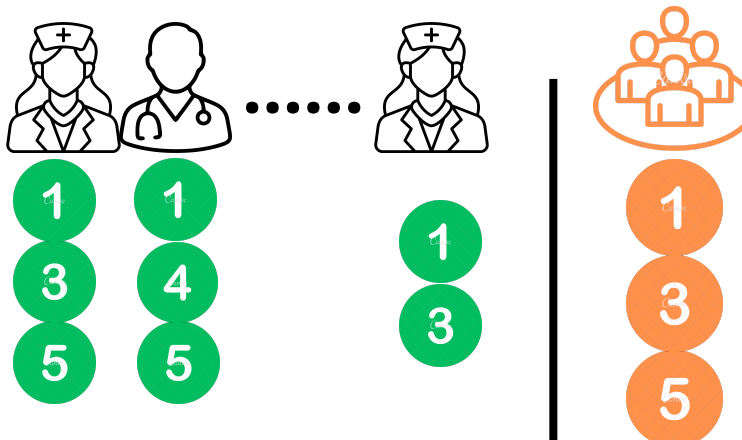

Open-Source LLMs

ContextCite Labels

3 Models



Closed-Source LLMs

Self-Report Labels

6 Models



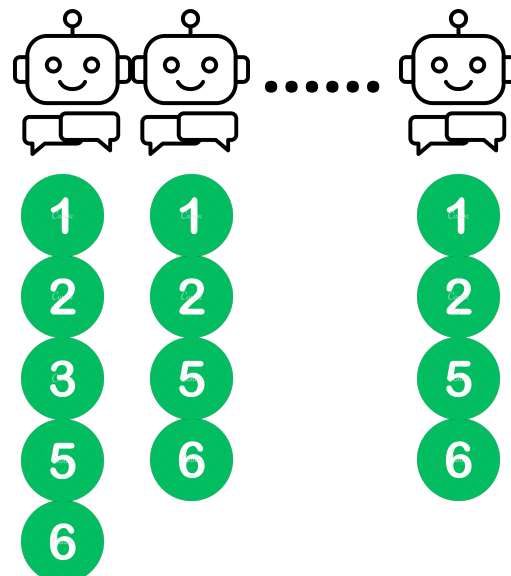

Round 2: Re-Gradings

Low/Irr
Sentence
Filtering

8 Trainees

