Human myocardial infarction Visium cell-type composition



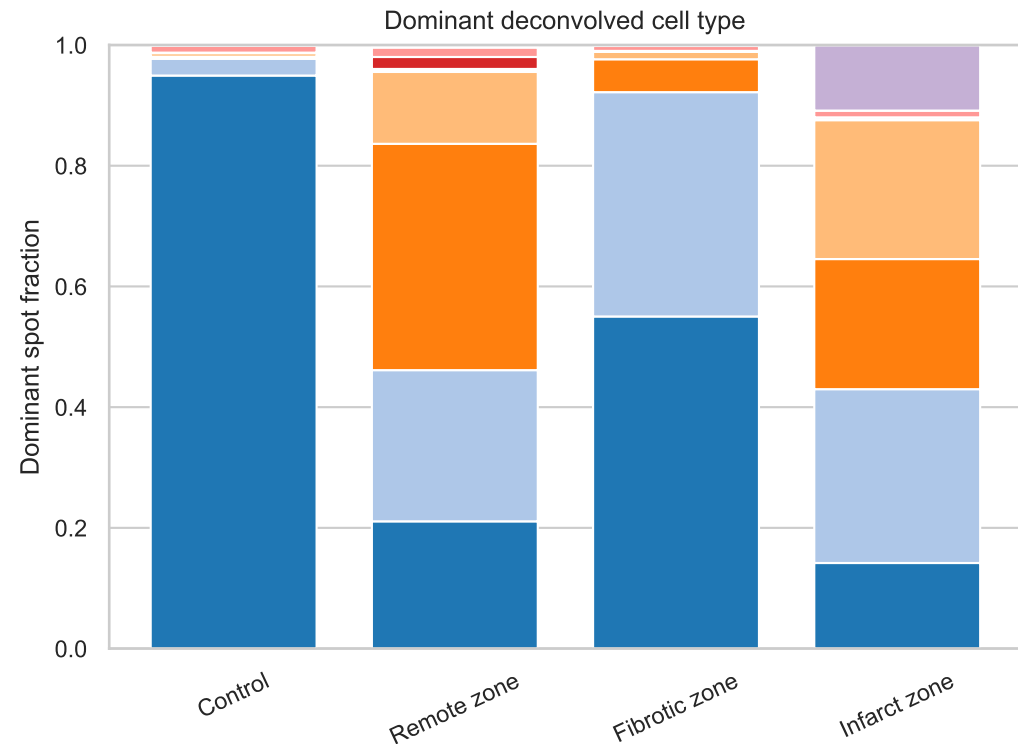

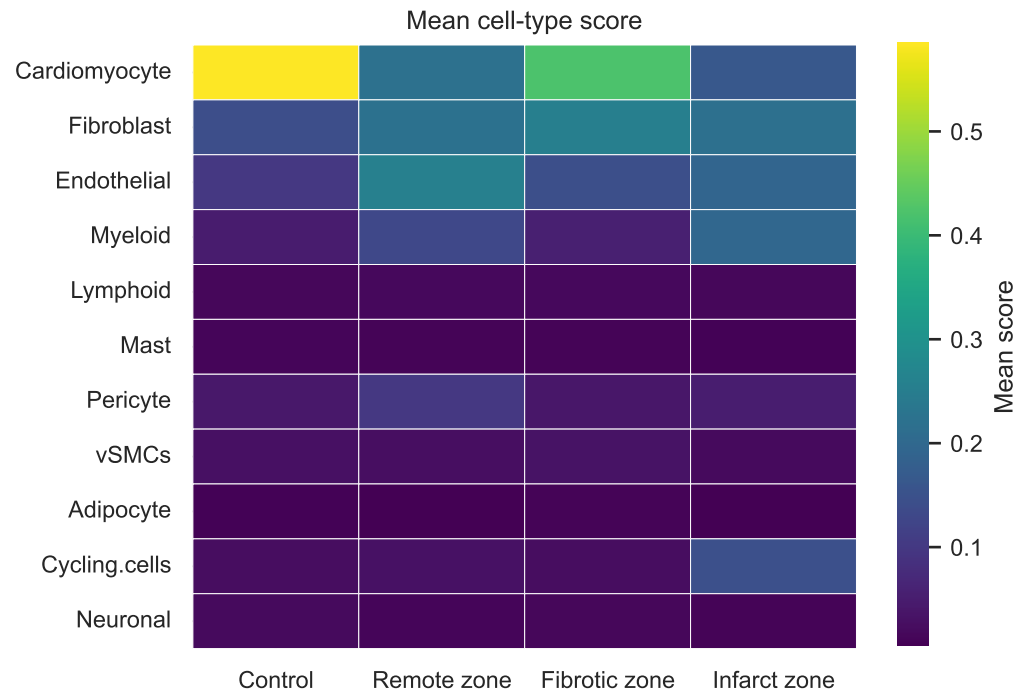

■ Cardiomyocyte ■ Endothelial ■ Lymphoid ■ Pericyte ■ Adipocyte ■ Neuronal
■ Fibroblast ■ Myeloid ■ Mast ■ vSMCs ■ Cycling.cells