Facial Health Observation Report — Clinical Review

Patient ID: 001 | Generated: 21 August 2026, 13:06 | System: Mira AI Facial Analysis v1.0 | *FOR CLINICAL USE — CONTAINS RAW METRIC DATA*

Facial Analysis Visualization



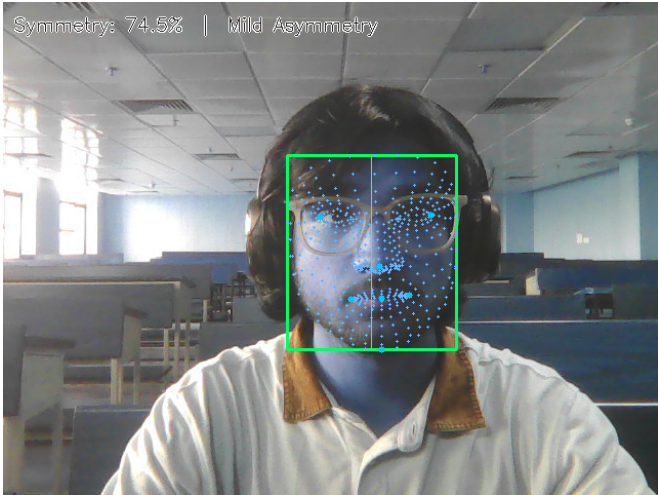

Annotated mesh with Phase 2 region overlays.

1. Face Geometry

Metric	Value	Normal Range	Severity
Symmetry Score	74.5 / 100	≥ 75	Mild
Head Tilt	-1.1°	$\pm 3^\circ$	—
Face Aspect Ratio (H/W)	1.145	1.2–1.6	Mild
Swelling Score	0.0 / 100	< 20	—
Cheek / Eye-Span Ratio	1.519	≤ 1.60	—

Clinical Observations:

- Observation: Mild facial asymmetry detected (Mild Asymmetry, score 74/100). Further observation may be warranted.
- Head alignment appears level.
- Observation: Face appears relatively wide for its height.
- No swelling indicators detected based on facial proportions.

2. Eyes

Left Eye

Metric	Value	Normal Range	Severity
Dark Circle Score	11.3 / 100	< 35	None
Redness Score	0.0 / 100	< 30	None
Puffiness Score	94.5 / 100	< 35	Notable
Openness Ratio	99.8 / 100	≥ 20	—

- [NONE] No significant dark circles observed under left eye.
- [NONE] No visible redness in left eye.

- **[NOTABLE]** [score: 94.5] Observation: Notable puffiness around left eye.

Right Eye

Metric	Value	Normal Range	Severity
Dark Circle Score	0.0 / 100	< 35	None
Redness Score	0.0 / 100	< 30	None
Puffiness Score	0.0 / 100	< 35	None
Openness Ratio	95.3 / 100	>= 20	—

- **[NONE]** No significant dark circles observed under right eye.
- **[NONE]** No visible redness in right eye.

3. Skin

Forehead

Metric	Value	Normal Range	Severity
Acne Score	0.0 / 100	< 20	None
Redness Score	76.0 / 100	< 25	Notable
Texture Irregularity	7.8 / 100	< 30	None

- **[NONE]** No significant skin spots detected on forehead.
- **[NOTABLE]** [score: 76.0] Observation: Notable skin redness on forehead.

Left Cheek

Metric	Value	Normal Range	Severity
Acne Score	0.0 / 100	< 20	None
Redness Score	0.0 / 100	< 25	None
Texture Irregularity	8.5 / 100	< 30	None

- **[NONE]** No significant skin spots detected on left cheek.

Right Cheek

Metric	Value	Normal Range	Severity
Acne Score	0.0 / 100	< 20	None
Redness Score	0.0 / 100	< 25	None
Texture Irregularity	48.5 / 100	< 30	Mild

- **[NONE]** No significant skin spots detected on right cheek.
- **[MILD]** [score: 48.5] Observation: Mild skin texture irregularity on right cheek.

Nose

Metric	Value	Normal Range	Severity
Acne Score	10.0 / 100	< 20	None
Redness Score	0.0 / 100	< 25	None
Texture Irregularity	19.2 / 100	< 35	None

- **[NONE]** No significant skin spots detected on nose.

4. Lips

Metric	Value	Normal Range	Severity
Dryness Score	100.0 / 100	< 30	Notable

Color Inconsistency	68.0 / 100	< 25	Moderate
Pallor Score	45.2 / 100	< 35	Mild

- **[NOTABLE]** [score: 100.0] Possible indicator: Notable lip dryness observed.
- **[MILD]** [score: 32.0] Observation: Mild unevenness in lip color distribution.
- **[MILD]** [score: 45.2] Visible sign: Mild lip pallor (reduced color saturation) observed. Possible indicator of reduced circulation in lip area.

5. Mouth Geometry

Metric	Value	Normal Range	Severity
Mouth Aspect Ratio (normalized)	100.0 / 100	50–100 (resting closed)	—
Corner Asymmetry Score	34.3 / 100	< 15	Mild
Curvature Score (signed)	9.0	± 10 (neutral)	—

- **[MILD]** [score: 34.3] Slight difference in mouth corner height noted between left and right.
- **[NONE]** Mouth appears in a neutral resting position.

6. Overall Assessment

Assessment Label: Notable Observations Present **Observation Density Score:** 100%

- 3 notable observation(s) detected requiring attention.
- 4 mild observation(s) noted.
- Note: This report contains visual observations only and does not constitute a medical diagnosis. Please consult a qualified healthcare professional for any health concerns.

DISCLAIMER: This report is generated by an automated computer vision system (Mira AI Facial Analysis). It contains visual and geometric observations only and does NOT constitute a medical diagnosis, clinical assessment, or treatment recommendation. All findings must be interpreted by a qualified healthcare professional in the context of the patient's clinical history. Scores are derived from a single photographic frame and may be affected by lighting, pose, and image quality.