Facial Health Observation Report — Clinical Review

Patient ID: 001 | Generated: 09 September 2026, 13:57 | System: Mira AI Facial Analysis v1.0 | *FOR CLINICAL USE*
— CONTAINS RAW METRIC DATA

Facial Analysis Visualization



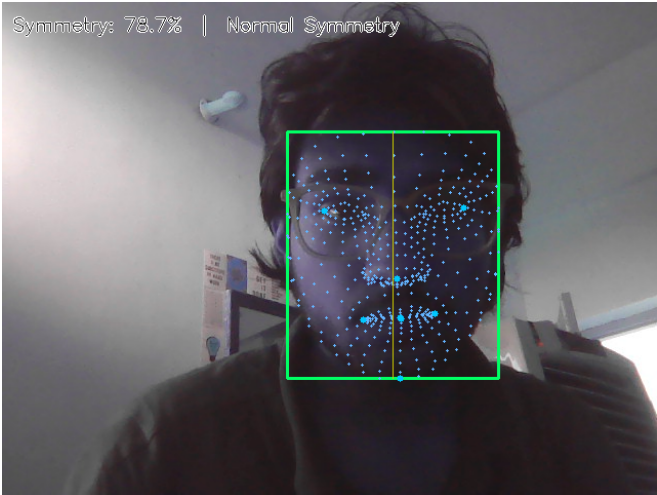

Annotated mesh with Phase 2 region overlays.

1. Face Geometry

Metric	Value	Normal Range	Severity
Symmetry Score	78.7 / 100	≥ 75	—
Head Tilt	-1.3°	$\pm 3^\circ$	—
Face Aspect Ratio (H/W)	1.165	1.2–1.6	Mild
Swelling Score	0.0 / 100	< 20	—
Cheek / Eye-Span Ratio	1.515	≤ 1.60	—

Clinical Observations:

- Observation: Slight facial asymmetry noted (Normal Symmetry, score 79/100). Minor variations are common and typically insignificant.
- Head alignment appears level.
- Observation: Face appears relatively wide for its height.
- No swelling indicators detected based on facial proportions.

2. Eyes

Left Eye

Metric	Value	Normal Range	Severity
Dark Circle Score	10.5 / 100	< 35	None
Redness Score	0.0 / 100	< 30	None
Puffiness Score	96.2 / 100	< 35	Notable
Openness Ratio	89.0 / 100	≥ 20	—

- [NONE] No significant dark circles observed under left eye.
- [NONE] No visible redness in left eye.

- [NOTABLE] [score: 96.2] Observation: Notable puffiness around left eye.

Right Eye

Metric	Value	Normal Range	Severity
Dark Circle Score	0.0 / 100	< 35	None
Redness Score	0.0 / 100	< 30	None
Puffiness Score	0.0 / 100	< 35	None
Openness Ratio	99.9 / 100	>= 20	—

- [NONE] No significant dark circles observed under right eye.
- [NONE] No visible redness in right eye.
- Slight difference in eye openness noted (left 89/100, right 100/100).

3. Skin

Forehead

Metric	Value	Normal Range	Severity
Acne Score (■ low light — acne/texture suppressed)	0.0 / 100	< 20	None
Redness Score	61.3 / 100	< 25	Moderate
Texture Irregularity	0.0 / 100	< 30	None

- [NONE] Lighting on forehead was too low to reliably assess texture or spot detail in this region; those readings are not included here.
- [MODERATE] [score: 61.3] Observation: Moderate skin redness on forehead.

Left Cheek

Metric	Value	Normal Range	Severity
Acne Score (■ low light — acne/texture suppressed)	0.0 / 100	< 20	None
Redness Score	0.0 / 100	< 25	None
Texture Irregularity	0.0 / 100	< 30	None

- [NONE] Lighting on left cheek was too low to reliably assess texture or spot detail in this region; those readings are not included here.

Right Cheek

Metric	Value	Normal Range	Severity
Acne Score	0.0 / 100	< 20	None
Redness Score	0.0 / 100	< 25	None
Texture Irregularity	20.2 / 100	< 30	None

- [NONE] No significant skin spots detected on right cheek.

Nose

Metric	Value	Normal Range	Severity
Acne Score	0.0 / 100	< 20	None
Redness Score	12.8 / 100	< 25	None
Texture Irregularity	3.9 / 100	< 35	None

- [NONE] No significant skin spots detected on nose.

4. Lips

Metric	Value	Normal Range	Severity
Dryness Score (■ low light — dryness suppressed)	0.0 / 100	< 30	None
Color Inconsistency	90.4 / 100	< 25	Notable
Pallor Score	22.0 / 100	< 35	None

- [NONE] Lighting on the lips was too low to reliably assess dryness; that reading is not included here.

5. Mouth Geometry

Metric	Value	Normal Range	Severity
Mouth Aspect Ratio (normalized)	100.0 / 100	50–100 (resting closed)	—
Corner Asymmetry Score	42.3 / 100	< 15	Moderate
Curvature Score (signed)	10.9	± 10 (neutral)	Mild

- [MODERATE] [score: 42.3] Observation: Moderate difference in mouth corner height between left and right. May reflect natural asymmetry or positional artifact.
- [NONE] [score: 10.9] Mouth corners appear raised (smile-like curvature, score 11).

6. Overall Assessment

Assessment Label: Notable Observations Present **Observation Density Score:** 83%

- 1 notable observation(s) detected requiring attention.
- 2 moderate observation(s) identified.
- Note: This report contains visual observations only and does not constitute a medical diagnosis. Please consult a qualified healthcare professional for any health concerns.

DISCLAIMER: This report is generated by an automated computer vision system (Mira AI Facial Analysis). It contains visual and geometric observations only and does NOT constitute a medical diagnosis, clinical assessment, or treatment recommendation. All findings must be interpreted by a qualified healthcare professional in the context of the patient's clinical history. Scores are derived from a single photographic frame and may be affected by lighting, pose, and image quality.