Facial Health Observation Report — Clinical Review

Patient ID: 001 | Generated: 25 September 2026, 18:30 | System: Mira AI Facial Analysis v1.0 | *FOR CLINICAL USE*
— CONTAINS RAW METRIC DATA

Facial Analysis Visualization



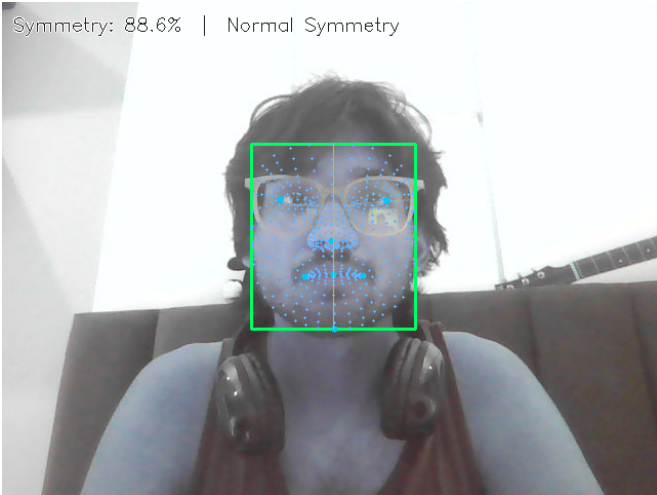

Annotated mesh with Phase 2 region overlays.

1. Face Geometry

Metric	Value	Normal Range	Severity
Symmetry Score	88.6 / 100	≥ 75	—
Head Tilt	0.6°	$\pm 3^\circ$	—
Face Aspect Ratio (H/W)	1.125	1.2–1.6	Mild
Swelling Score	0.0 / 100	< 20	—
Cheek / Eye-Span Ratio	1.538	≤ 1.60	—

Clinical Observations:

- Observation: Slight facial asymmetry noted (Normal Symmetry, score 89/100). Minor variations are common and typically insignificant.
- Head alignment appears level.
- Observation: Face appears relatively wide for its height.
- No swelling indicators detected based on facial proportions.

2. Eyes

Left Eye

Metric	Value	Normal Range	Severity
Dark Circle Score	0.0 / 100	< 35	None
Redness Score	0.0 / 100	< 30	None
Puffiness Score	0.0 / 100	< 35	None
Openness Ratio	81.3 / 100	≥ 20	—

- [NONE] No significant dark circles observed under left eye.
- [NONE] No visible redness in left eye.

Right Eye

Metric	Value	Normal Range	Severity
Dark Circle Score	0.0 / 100	< 35	None
Redness Score	0.0 / 100	< 30	None
Puffiness Score	0.0 / 100	< 35	None
Openness Ratio	95.5 / 100	>= 20	—

- **[NONE]** No significant dark circles observed under right eye.
- **[NONE]** No visible redness in right eye.
- Slight difference in eye openness noted (left 81/100, right 96/100).

3. Skin

Forehead

Metric	Value	Normal Range	Severity
Acne Score	0.0 / 100	< 20	None
Redness Score	29.0 / 100	< 25	Mild
Texture Irregularity	11.0 / 100	< 30	None

- **[NONE]** No significant skin spots detected on forehead.
- **[MILD]** [score: 29.0] Observation: Mild skin redness on forehead.

Left Cheek

Metric	Value	Normal Range	Severity
Acne Score	0.0 / 100	< 20	None
Redness Score	0.0 / 100	< 25	None
Texture Irregularity	61.5 / 100	< 30	Moderate

- **[NONE]** No significant skin spots detected on left cheek.
- **[MODERATE]** [score: 61.5] Observation: Moderate skin texture irregularity on left cheek.

Right Cheek

Metric	Value	Normal Range	Severity
Acne Score	0.0 / 100	< 20	None
Redness Score	2.4 / 100	< 25	None
Texture Irregularity	80.5 / 100	< 30	Notable

- **[NONE]** No significant skin spots detected on right cheek.
- **[NOTABLE]** [score: 80.5] Observation: Notable skin texture irregularity on right cheek.

Nose

Metric	Value	Normal Range	Severity
Acne Score	20.0 / 100	< 20	Mild
Redness Score	5.4 / 100	< 25	None
Texture Irregularity	35.0 / 100	< 35	None

- **[MILD]** [score: 20.0] Possible indicator: Mild skin irregularities / blemishes on nose (2 area(s) detected).

4. Lips

Metric	Value	Normal Range	Severity
Dryness Score	100.0 / 100	< 30	Notable

Color Inconsistency	88.5 / 100	< 25	Notable
Pallor Score	66.1 / 100	< 35	Moderate

- **[NOTABLE]** [score: 100.0] Possible indicator: Notable lip dryness observed.
- **[MODERATE]** [score: 66.1] Visible sign: Moderate lip pallor (reduced color saturation) observed. Possible indicator of reduced circulation in lip area.

5. Mouth Geometry

Metric	Value	Normal Range	Severity
Mouth Aspect Ratio (normalized)	100.0 / 100	50–100 (resting closed)	—
Corner Asymmetry Score	18.1 / 100	< 15	Mild
Curvature Score (signed)	-13.1	± 10 (neutral)	Mild

- **[MILD]** [score: 18.1] Slight difference in mouth corner height noted between left and right.
- **[NONE]** [score: -13.1] Mouth corners appear lowered relative to resting position (score -13).

6. Overall Assessment

Assessment Label: Notable Observations Present **Observation Density Score:** 100%

- 2 notable observation(s) detected requiring attention.
- 2 moderate observation(s) identified.
- 3 mild observation(s) noted.
- Note: This report contains visual observations only and does not constitute a medical diagnosis. Please consult a qualified healthcare professional for any health concerns.

DISCLAIMER: This report is generated by an automated computer vision system (Mira AI Facial Analysis). It contains visual and geometric observations only and does NOT constitute a medical diagnosis, clinical assessment, or treatment recommendation. All findings must be interpreted by a qualified healthcare professional in the context of the patient's clinical history. Scores are derived from a single photographic frame and may be affected by lighting, pose, and image quality.