Facial Health Observation Report — Clinical Review

Patient ID: 001 | Generated: 27 September 2026, 02:27 | System: Mira AI Facial Analysis v1.0 | *FOR CLINICAL USE*
— CONTAINS RAW METRIC DATA

Facial Analysis Visualization



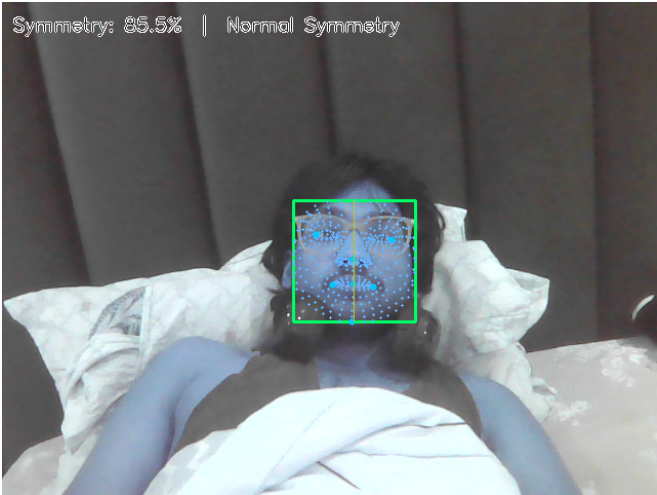

Annotated mesh with Phase 2 region overlays.

1. Face Geometry

Metric	Value	Normal Range	Severity
Symmetry Score	85.5 / 100	≥ 75	—
Head Tilt	3.9°	$\pm 3^\circ$	Mild
Face Aspect Ratio (H/W)	0.992	1.2–1.6	Mild
Swelling Score	2.4 / 100	< 20	—
Cheek / Eye-Span Ratio	1.607	≤ 1.60	—

Clinical Observations:

- Observation: Slight facial asymmetry noted (Normal Symmetry, score 86/100). Minor variations are common and typically insignificant.
- Slight head tilt observed (3.9°). May be positional.
- Observation: Face appears relatively wide for its height.
- No swelling indicators detected based on facial proportions.

2. Eyes

Left Eye

Metric	Value	Normal Range	Severity
Dark Circle Score	0.1 / 100	< 35	None
Redness Score	0.0 / 100	< 30	None
Puffiness Score	0.0 / 100	< 35	None
Openness Ratio	61.1 / 100	≥ 20	—

- [NONE] No significant dark circles observed under left eye.
- [NONE] No visible redness in left eye.

Right Eye

Metric	Value	Normal Range	Severity
Dark Circle Score	16.6 / 100	< 35	None
Redness Score	0.0 / 100	< 30	None
Puffiness Score	0.0 / 100	< 35	None
Openness Ratio	85.3 / 100	>= 20	—

- **[NONE]** No significant dark circles observed under right eye.
- **[NONE]** No visible redness in right eye.
- Observation: Noticeable difference in eye openness between left (61/100) and right (85/100). May indicate asymmetric muscle tone or positional artifact.

3. Skin

Forehead

Metric	Value	Normal Range	Severity
Acne Score	0.0 / 100	< 20	None
Redness Score	64.2 / 100	< 25	Moderate
Texture Irregularity	96.4 / 100	< 30	Notable

- **[NONE]** No significant skin spots detected on forehead.
- **[NOTABLE]** [score: 96.4] Observation: Notable skin texture irregularity on forehead.
- **[MODERATE]** [score: 64.2] Observation: Moderate skin redness on forehead.

Left Cheek

Metric	Value	Normal Range	Severity
Acne Score	10.0 / 100	< 20	None
Redness Score	0.0 / 100	< 25	None
Texture Irregularity	50.7 / 100	< 30	Mild

- **[NONE]** No significant skin spots detected on left cheek.
- **[MILD]** [score: 50.7] Observation: Mild skin texture irregularity on left cheek.

Right Cheek

Metric	Value	Normal Range	Severity
Acne Score	0.0 / 100	< 20	None
Redness Score	2.4 / 100	< 25	None
Texture Irregularity	75.8 / 100	< 30	Notable

- **[NONE]** No significant skin spots detected on right cheek.
- **[NOTABLE]** [score: 75.8] Observation: Notable skin texture irregularity on right cheek.

Nose

Metric	Value	Normal Range	Severity
Acne Score	10.0 / 100	< 20	None
Redness Score	3.5 / 100	< 25	None
Texture Irregularity	71.4 / 100	< 35	Moderate

- **[NONE]** No significant skin spots detected on nose.
- **[MODERATE]** [score: 71.4] Observation: Moderate skin texture irregularity on nose.

4. Lips

Metric	Value	Normal Range	Severity
Dryness Score	100.0 / 100	< 30	Notable
Color Inconsistency	80.3 / 100	< 25	Notable
Pallor Score	32.2 / 100	< 35	None

● **[NOTABLE]** [score: 100.0] Possible indicator: Notable lip dryness observed.

5. Mouth Geometry

Metric	Value	Normal Range	Severity
Mouth Aspect Ratio (normalized)	100.0 / 100	50–100 (resting closed)	—
Corner Asymmetry Score	11.7 / 100	< 15	—
Curvature Score (signed)	-24.9	± 10 (neutral)	Mild

- **[NONE]** Mouth corners appear level with no notable height difference.
- **[NONE]** [score: -24.9] Mouth corners appear lowered relative to resting position (score -25).

6. Overall Assessment

Assessment Label: Notable Observations Present **Observation Score:** 86%

- 3 notable observation(s) detected requiring attention.
- 2 moderate observation(s) identified.
- 1 mild observation(s) noted.
- Note: This report contains visual observations only and does not constitute a medical diagnosis. Please consult a qualified healthcare professional for any health concerns.

DISCLAIMER: This report is generated by an automated computer vision system (Mira AI Facial Analysis). It contains visual and geometric observations only and does NOT constitute a medical diagnosis, clinical assessment, or treatment recommendation. All findings must be interpreted by a qualified healthcare professional in the context of the patient's clinical history. Scores are derived from a single photographic frame and may be affected by lighting, pose, and image quality.