Facial Health Observation Report — Clinical Review

Patient ID: 001 | Generated: 27 September 2026, 20:44 | System: Mira AI Facial Analysis v1.0 | *FOR CLINICAL USE*
— CONTAINS RAW METRIC DATA

Facial Analysis Visualization



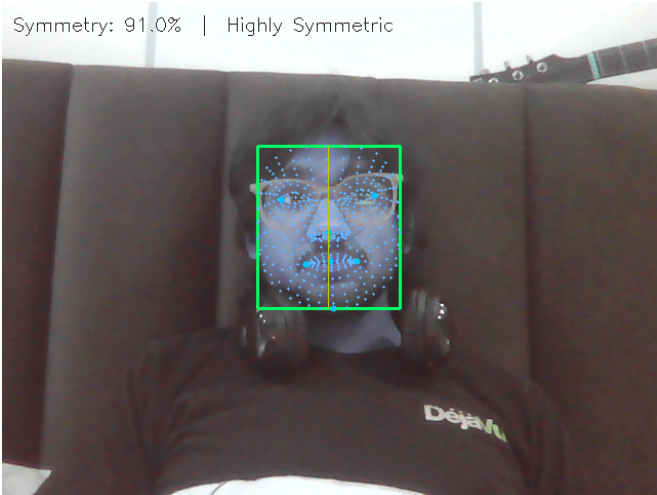

Annotated mesh with Phase 2 region overlays.

1. Face Geometry

Metric	Value	Normal Range	Severity
Symmetry Score	91.0 / 100	≥ 75	—
Head Tilt	-2.5°	$\pm 3^\circ$	—
Face Aspect Ratio (H/W)	1.137	1.2–1.6	Mild
Swelling Score	0.0 / 100	< 20	—
Cheek / Eye-Span Ratio	1.516	≤ 1.60	—

Clinical Observations:

- Face symmetry appears normal (Highly Symmetric, score 91/100).
- Head alignment appears level.
- Observation: Face appears relatively wide for its height.
- No swelling indicators detected based on facial proportions.

2. Eyes

Left Eye

Metric	Value	Normal Range	Severity
Dark Circle Score	0.0 / 100	< 35	None
Redness Score	0.0 / 100	< 30	None
Puffiness Score	0.0 / 100	< 35	None
Openness Ratio	97.5 / 100	≥ 20	—

- [NONE] No significant dark circles observed under left eye.
- [NONE] No visible redness in left eye.

Right Eye

Metric	Value	Normal Range	Severity
Dark Circle Score	0.0 / 100	< 35	None
Redness Score	0.0 / 100	< 30	None
Puffiness Score	0.0 / 100	< 35	None
Openness Ratio	94.7 / 100	>= 20	—

● **[NONE]** No significant dark circles observed under right eye.

● **[NONE]** No visible redness in right eye.

3. Skin

Forehead

Metric	Value	Normal Range	Severity
Acne Score	0.0 / 100	< 20	None
Redness Score	49.2 / 100	< 25	Mild
Texture Irregularity	75.0 / 100	< 30	Notable

● **[NONE]** No significant skin spots detected on forehead.

● **[NOTABLE]** [score: 75.0] Observation: Notable skin texture irregularity on forehead.

● **[MILD]** [score: 49.2] Observation: Mild skin redness on forehead.

Left Cheek

Metric	Value	Normal Range	Severity
Acne Score	0.0 / 100	< 20	None
Redness Score	0.0 / 100	< 25	None
Texture Irregularity	45.6 / 100	< 30	Mild

● **[NONE]** No significant skin spots detected on left cheek.

● **[MILD]** [score: 45.6] Observation: Mild skin texture irregularity on left cheek.

Right Cheek

Metric	Value	Normal Range	Severity
Acne Score	0.0 / 100	< 20	None
Redness Score	0.6 / 100	< 25	None
Texture Irregularity	67.3 / 100	< 30	Moderate

● **[NONE]** No significant skin spots detected on right cheek.

● **[MODERATE]** [score: 67.3] Observation: Moderate skin texture irregularity on right cheek.

Nose

Metric	Value	Normal Range	Severity
Acne Score	0.0 / 100	< 20	None
Redness Score	1.0 / 100	< 25	None
Texture Irregularity	47.4 / 100	< 35	Mild

● **[NONE]** No significant skin spots detected on nose.

● **[MILD]** [score: 47.4] Observation: Mild skin texture irregularity on nose.

4. Lips

Metric	Value	Normal Range	Severity
--------	-------	--------------	----------

Dryness Score	79.2 / 100	< 30	Notable
Color Inconsistency	83.7 / 100	< 25	Notable
Pallor Score	46.7 / 100	< 35	Mild

● **[NOTABLE]** [score: 79.2] Possible indicator: Notable lip dryness observed.

● **[MILD]** [score: 46.7] Visible sign: Mild lip pallor (reduced color saturation) observed. Possible indicator of reduced circulation in lip area.

5. Mouth Geometry

Metric	Value	Normal Range	Severity
Mouth Aspect Ratio (normalized)	100.0 / 100	50–100 (resting closed)	—
Corner Asymmetry Score	11.1 / 100	< 15	—
Curvature Score (signed)	-15.3	± 10 (neutral)	Mild

● **[NONE]** Mouth corners appear level with no notable height difference.

● **[NONE]** [score: -15.3] Mouth corners appear lowered relative to resting position (score -15).

6. Overall Assessment

Assessment Label: Notable Observations Present **Observation Score:** 84%

- 2 notable observation(s) detected requiring attention.
- 1 moderate observation(s) identified.
- 4 mild observation(s) noted.
- Note: This report contains visual observations only and does not constitute a medical diagnosis. Please consult a qualified healthcare professional for any health concerns.

DISCLAIMER: This report is generated by an automated computer vision system (Mira AI Facial Analysis). It contains visual and geometric observations only and does NOT constitute a medical diagnosis, clinical assessment, or treatment recommendation. All findings must be interpreted by a qualified healthcare professional in the context of the patient's clinical history. Scores are derived from a single photographic frame and may be affected by lighting, pose, and image quality.