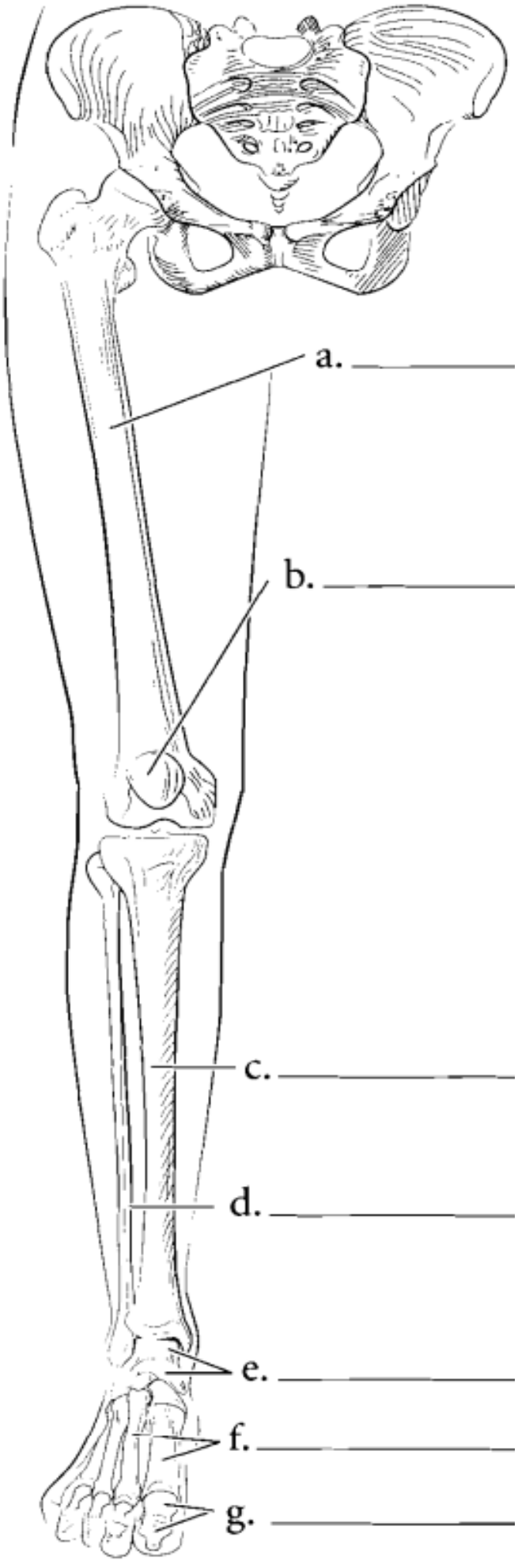
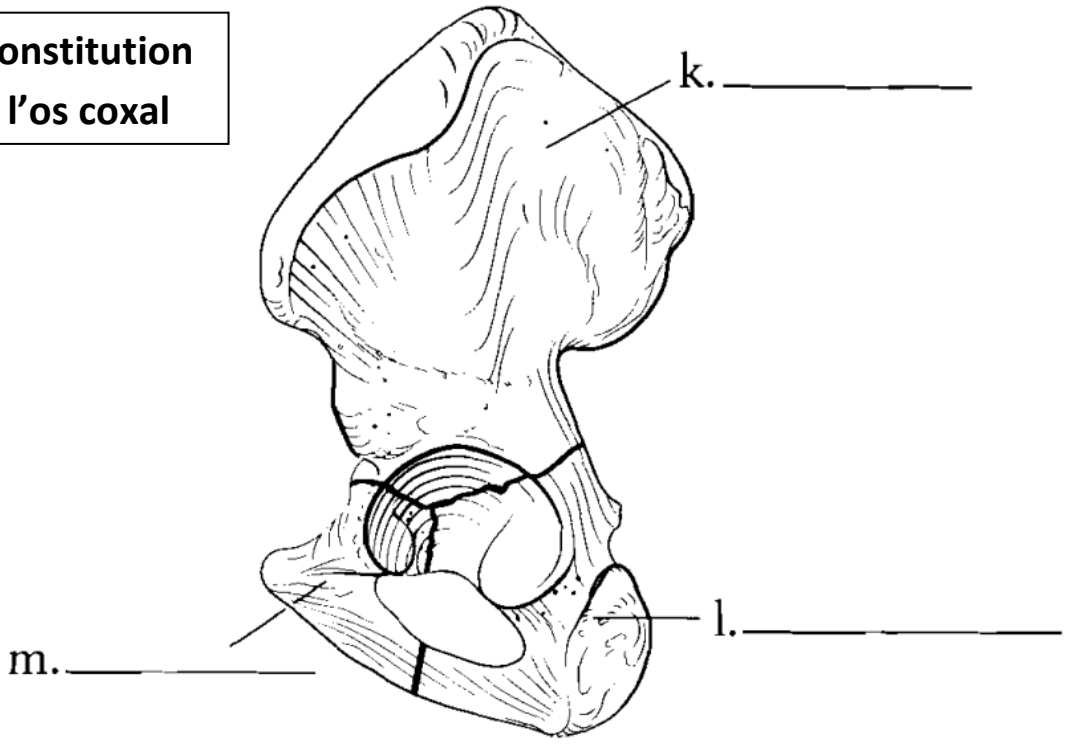
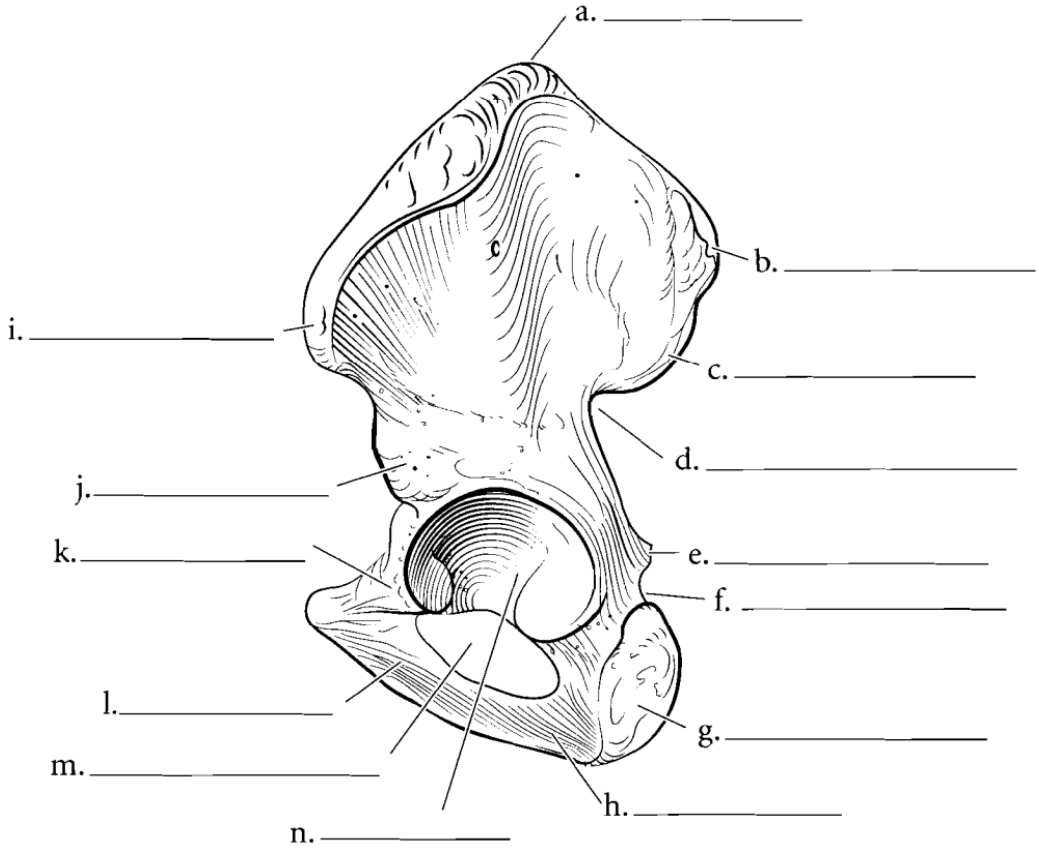
Les os du membre pelvien

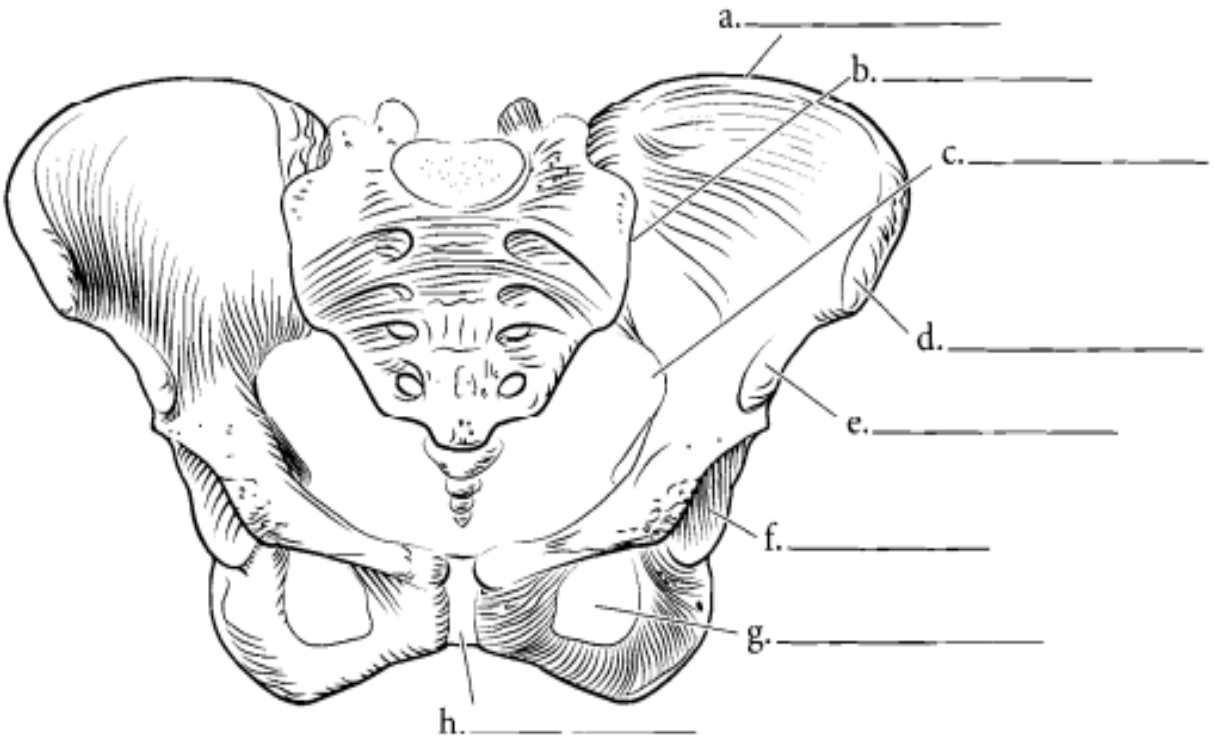


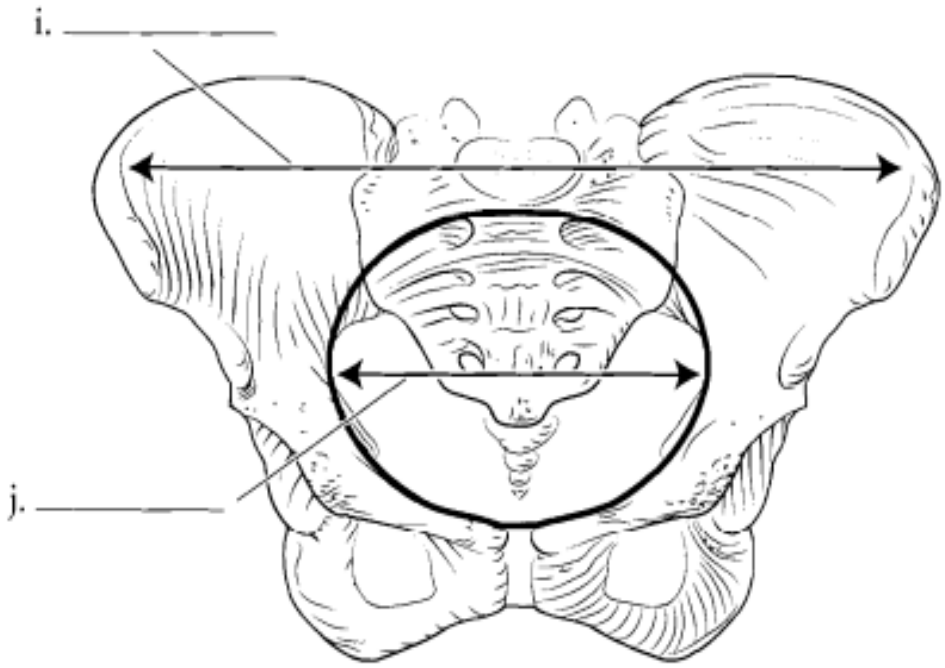
La constitution de l'os coxal



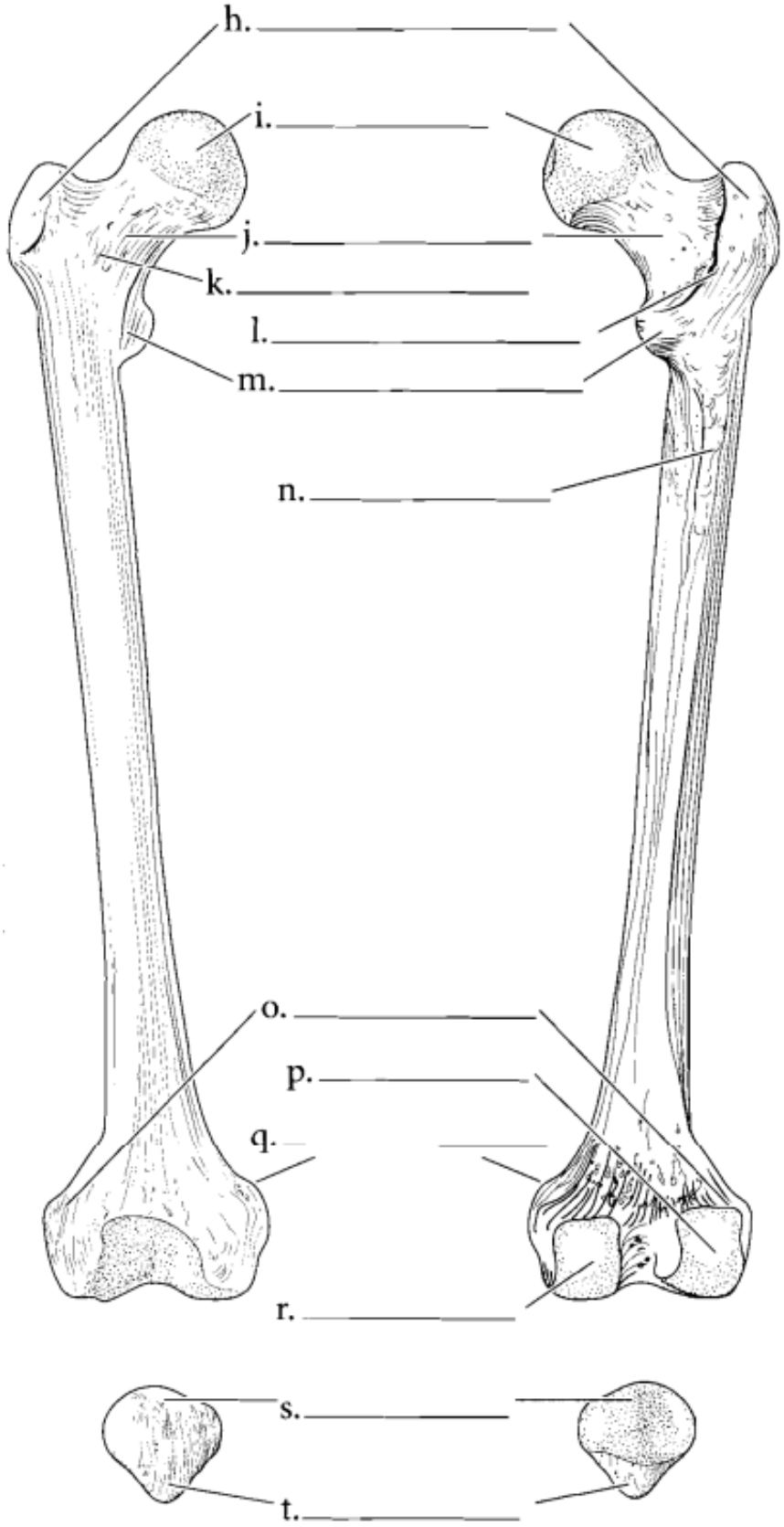


L'os coxal (face latérale)



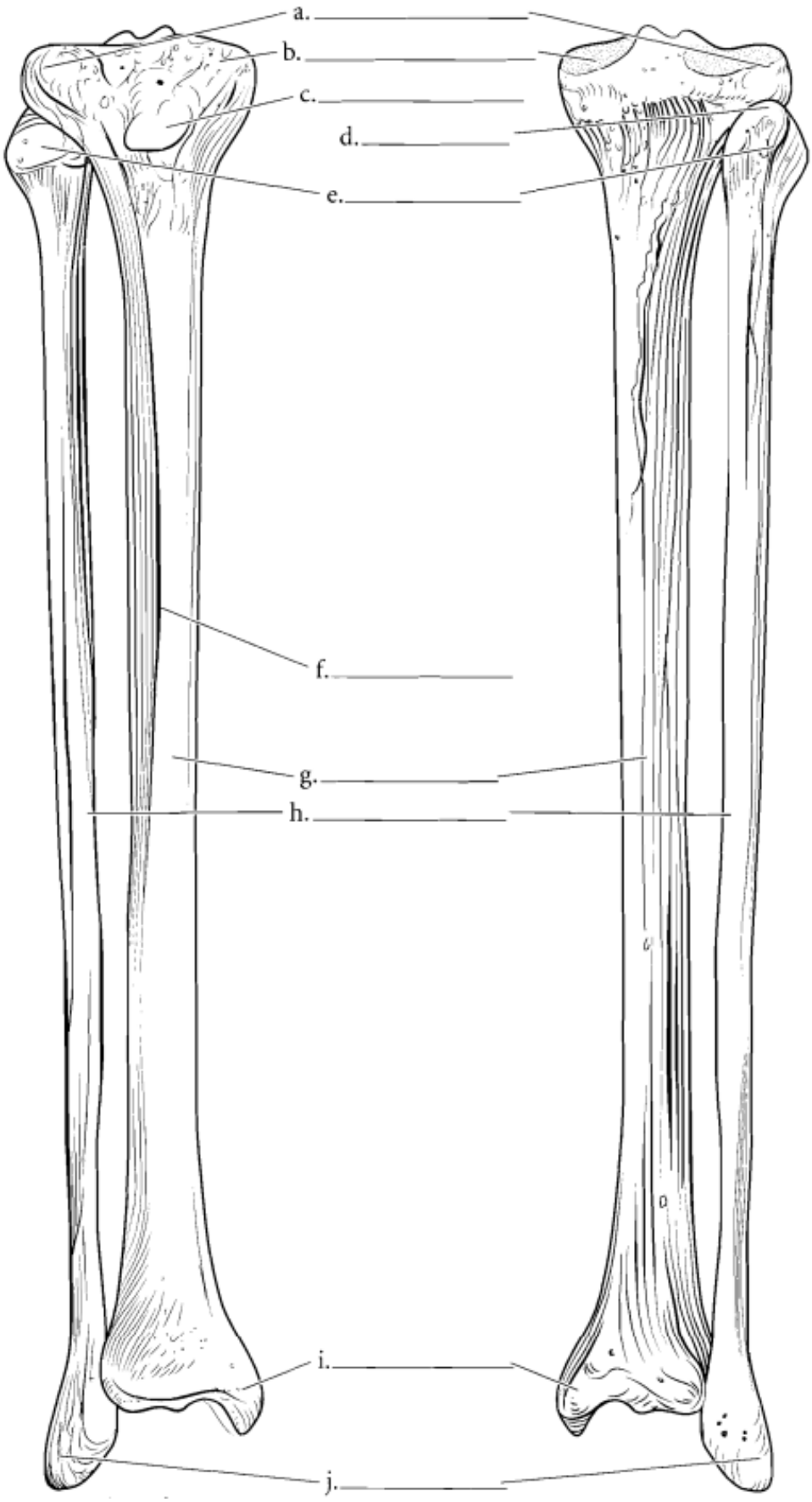


Le bassin osseux



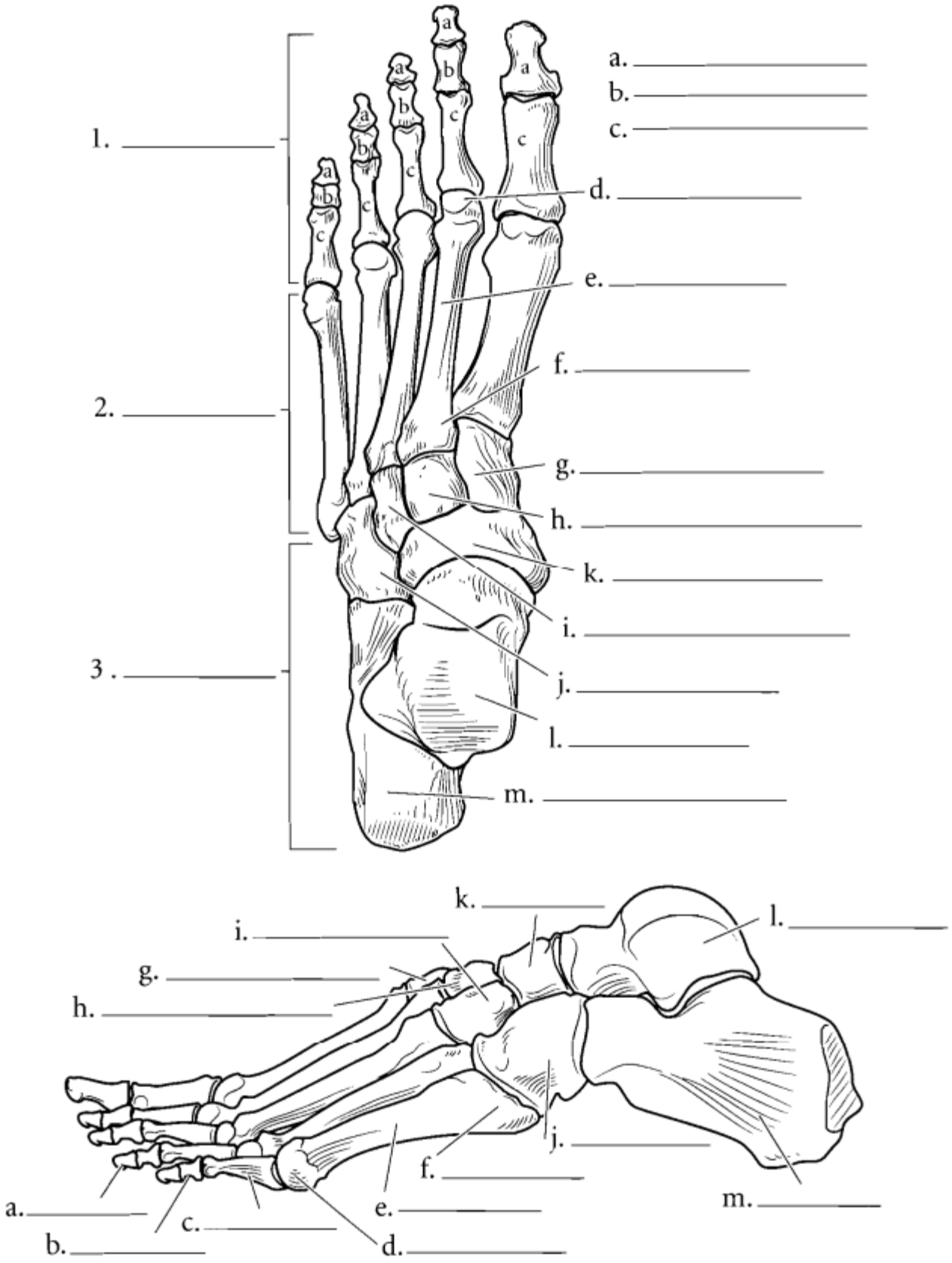
Le fémur, la patella (vue antérieure)

Le fémur, la patella (vue postérieure)



Le squelette de la jambe

(tibia et fibula)



Le squelette du pied