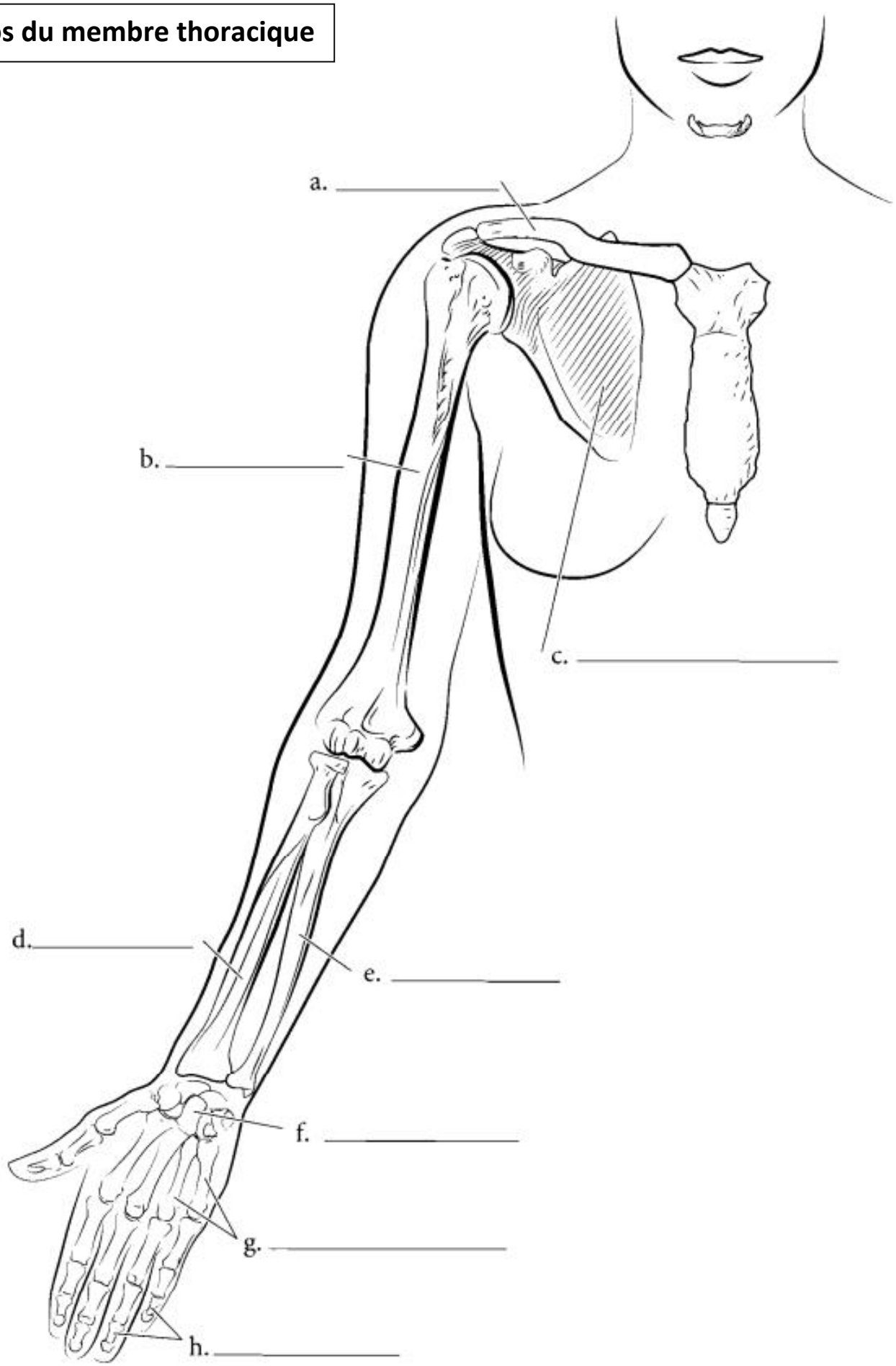
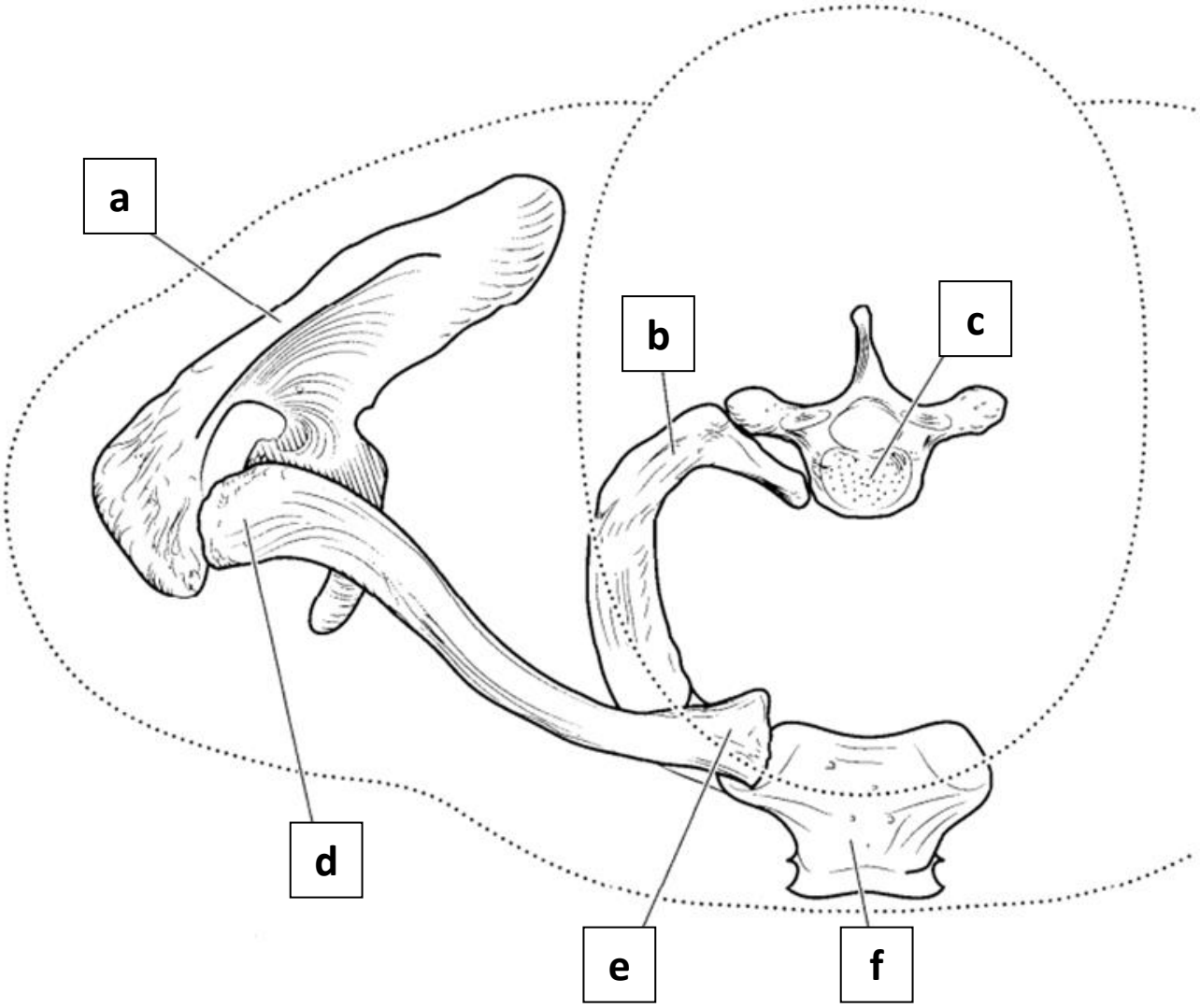
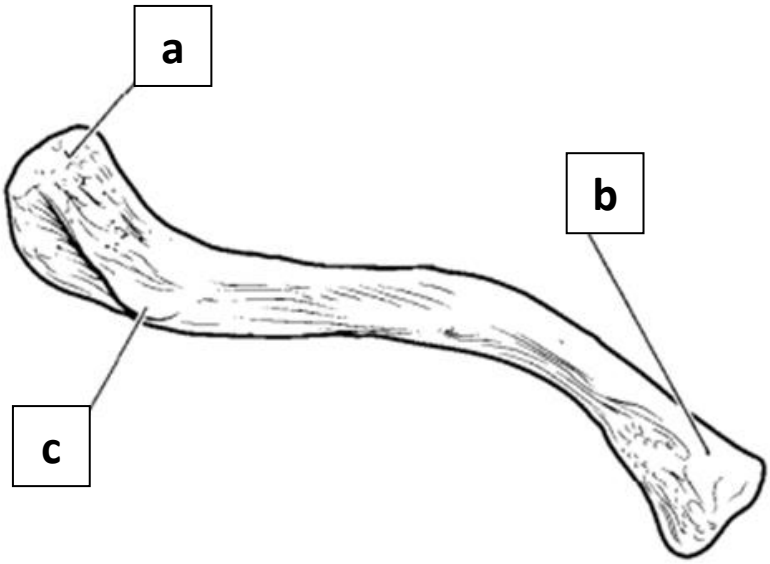
Les os du membre thoracique



La ceinture scapulaire (vue du haut)

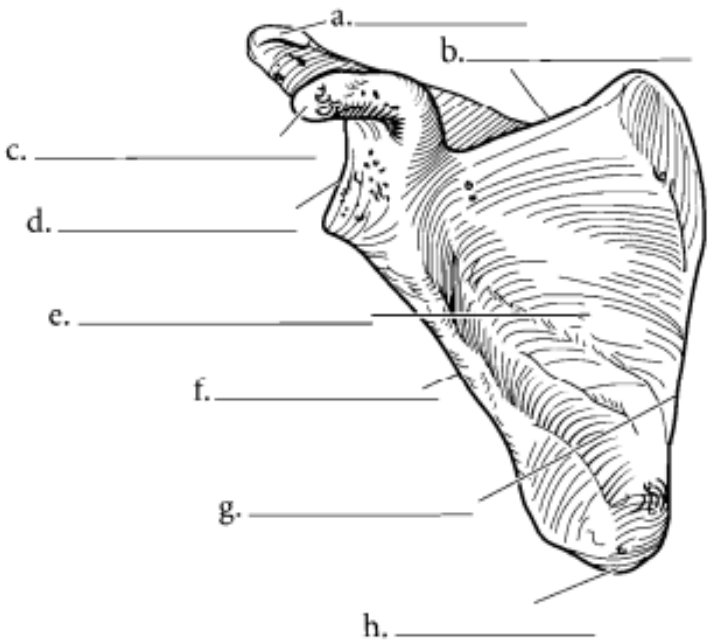


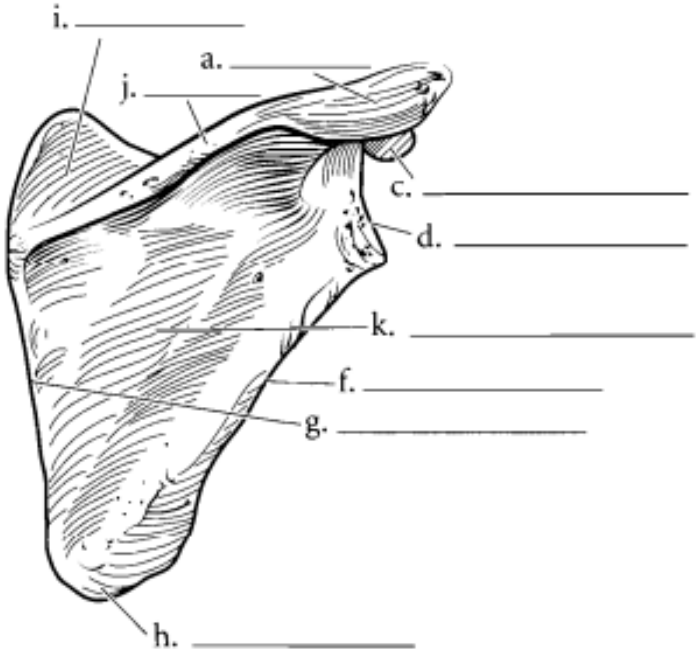
La clavicule (vue inférieure)



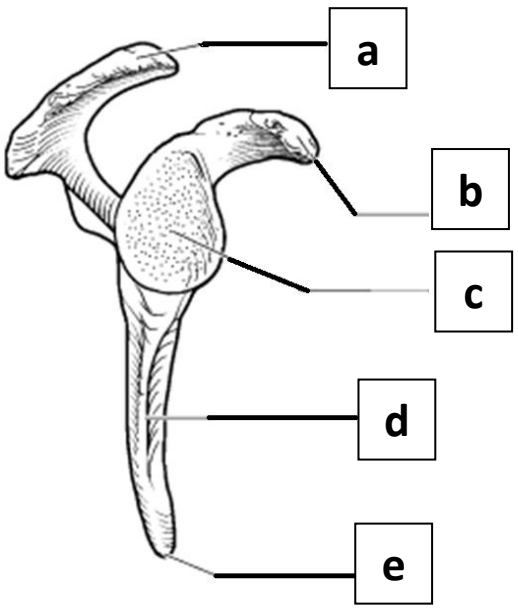
La scapula

Vue antérieure

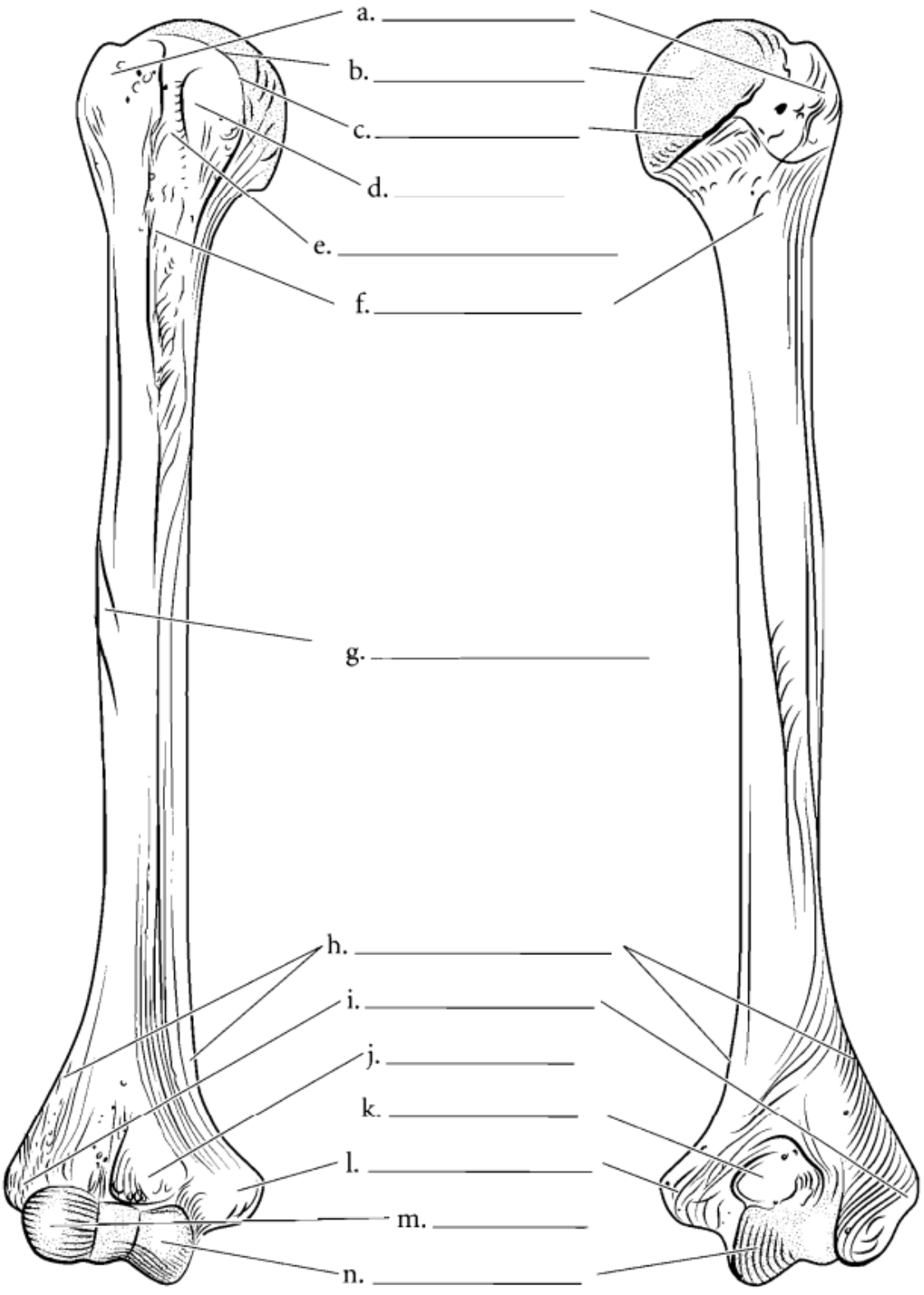




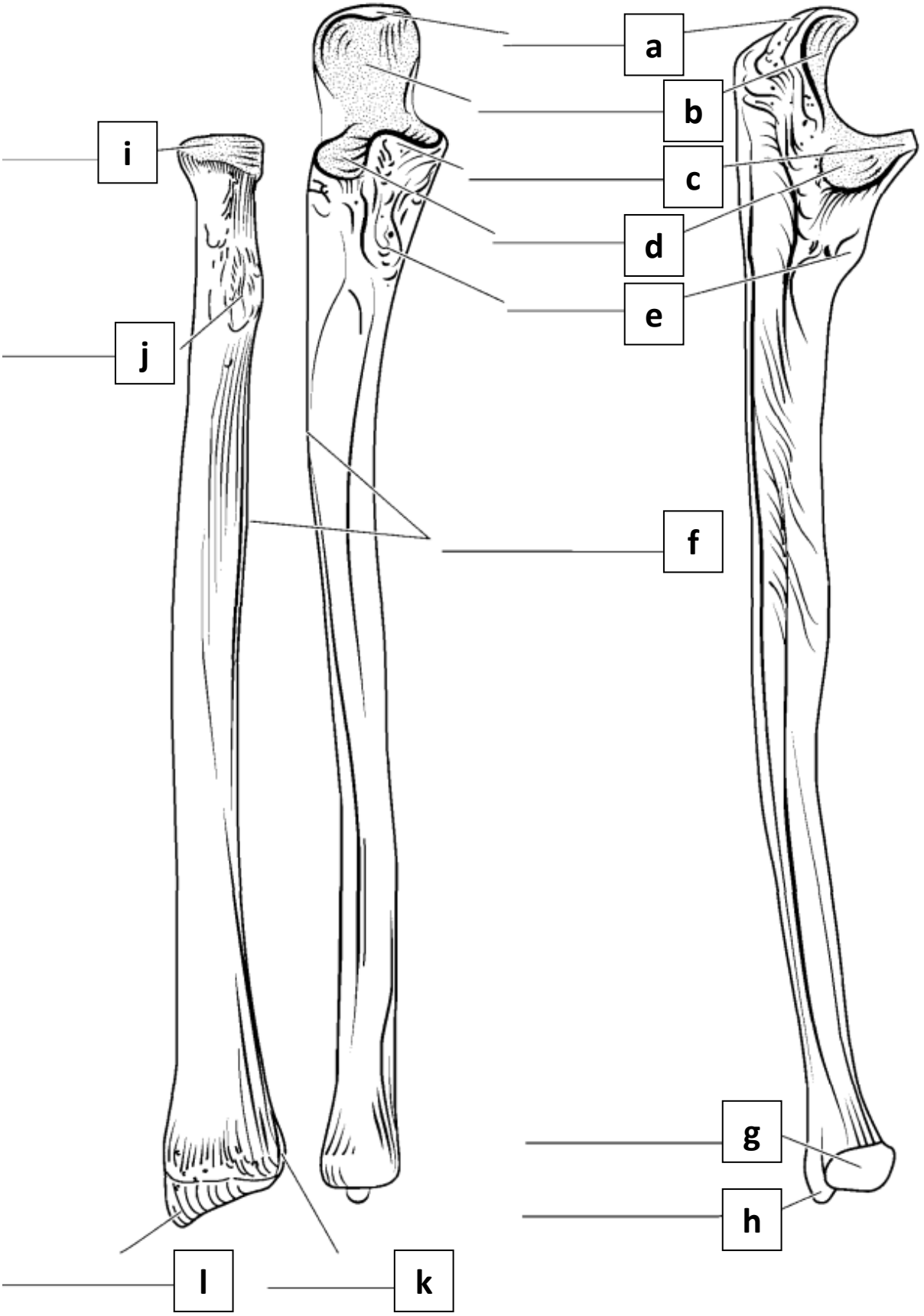
Vue postérieure



Vue latérale

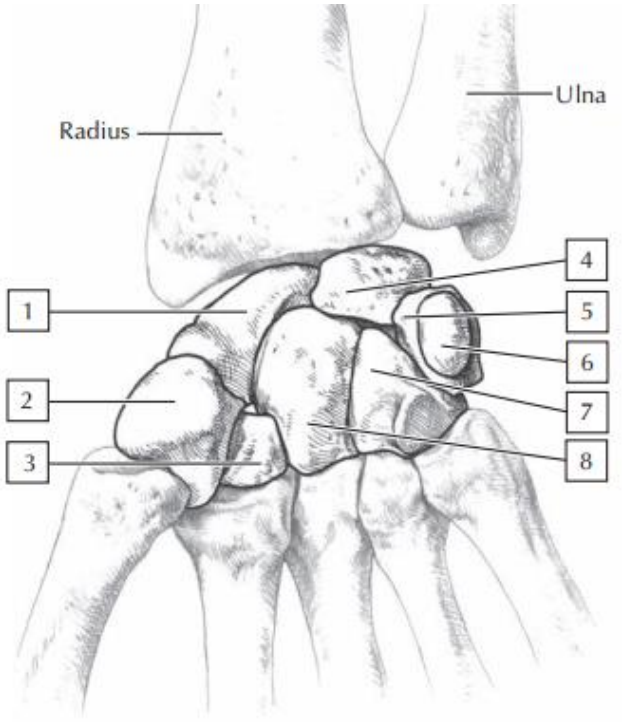


L’humérus (vues antérieure et postérieure)

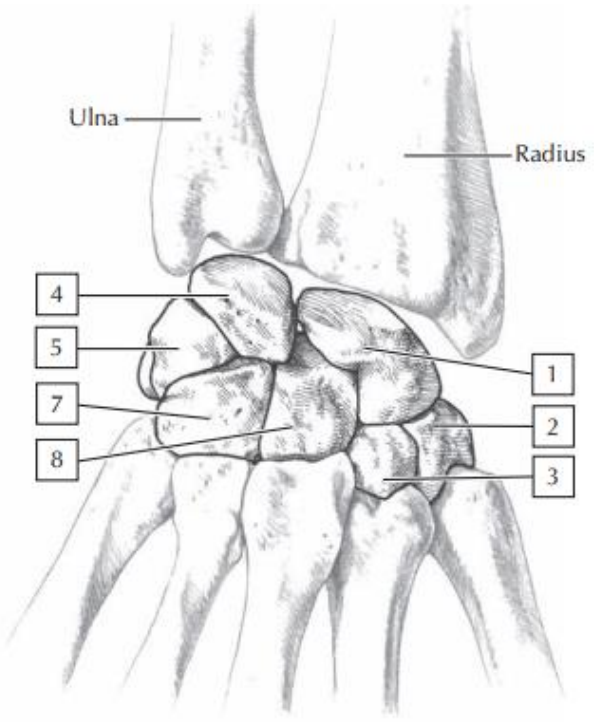


Les os de l'avant-bras (radius et ulna)

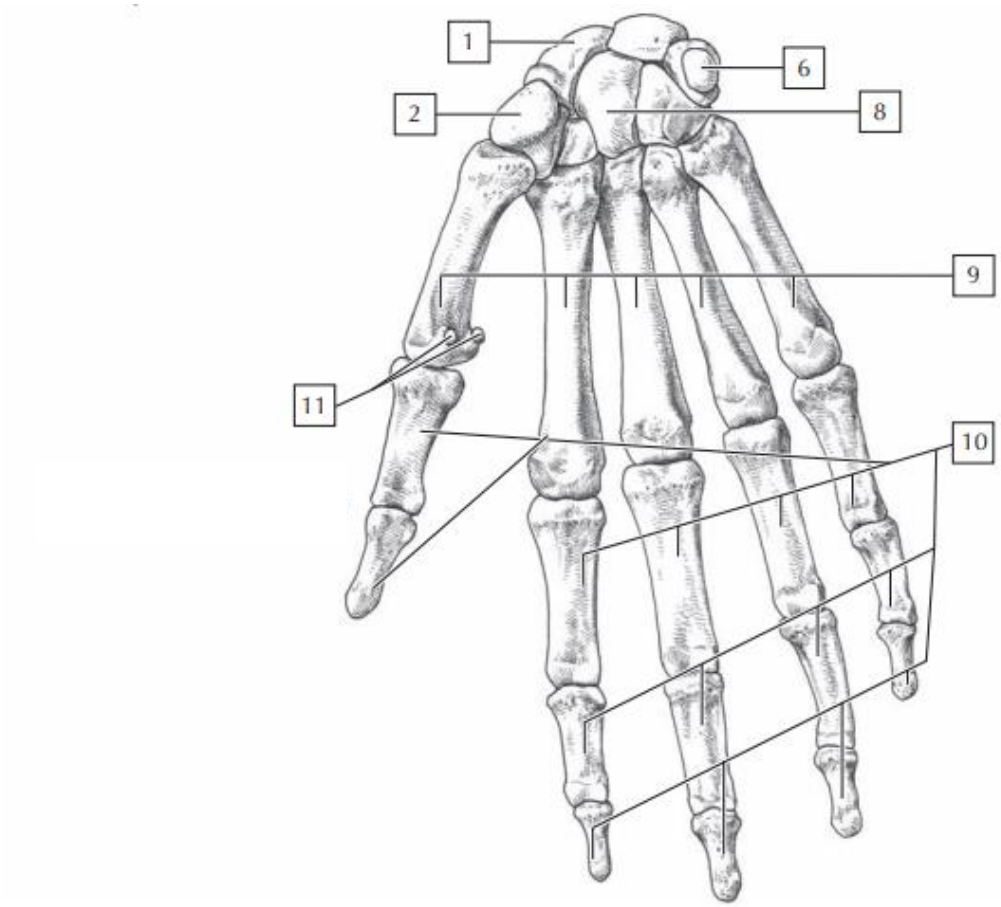
L'ulna (vue latérale)



Les os du carpe (vue palmaire)



Les os du carpe (vue dorsale)



Le squelette de la main