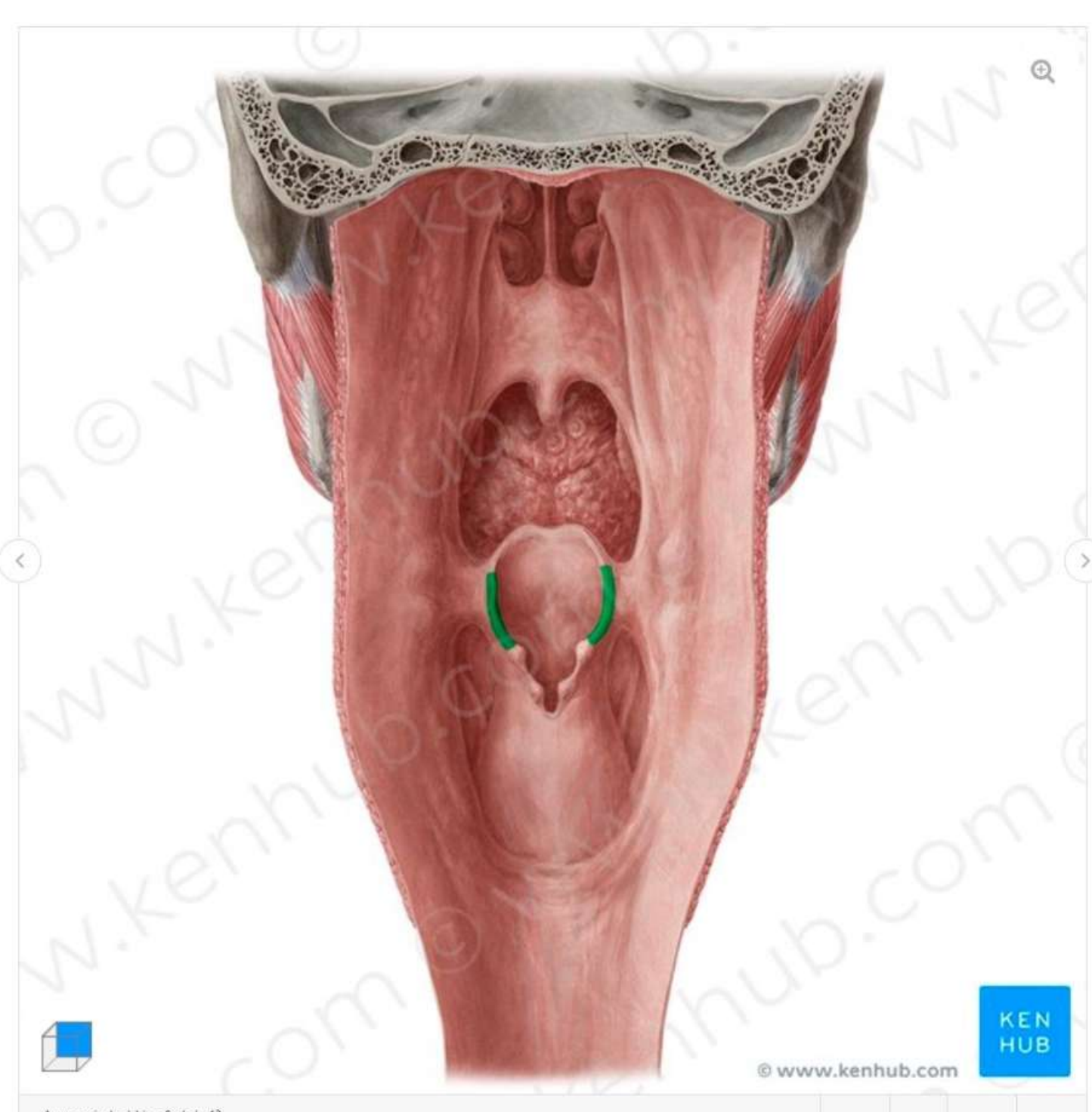
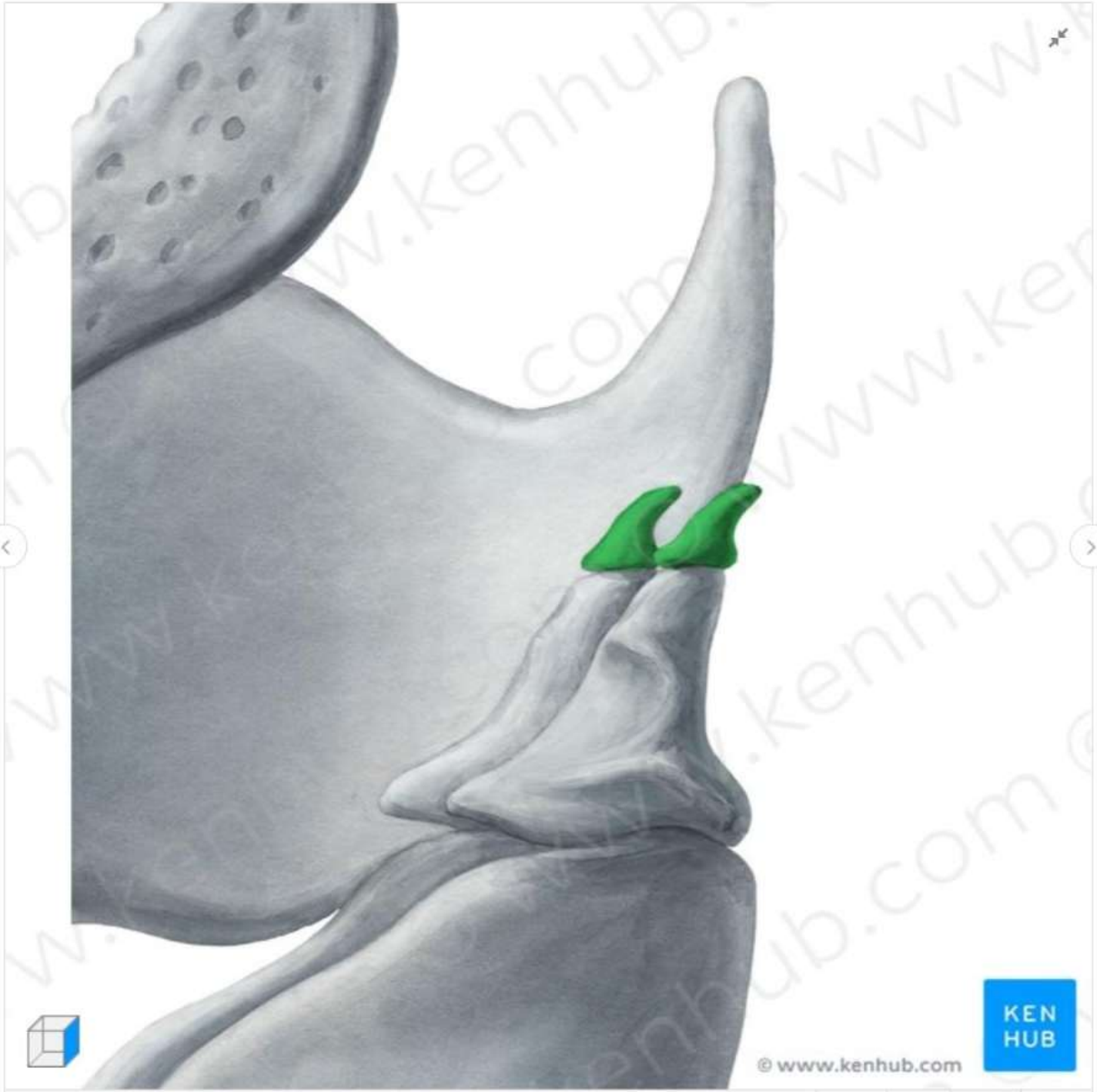

© www.kenhub.com


© www.kenhub.com
KEN HUB


© www.kenhub.com
KEN HUB



© www.kenhub.com


KEN
HUB
www.kenhub.com


© www.kenhub.com
KEN HUB



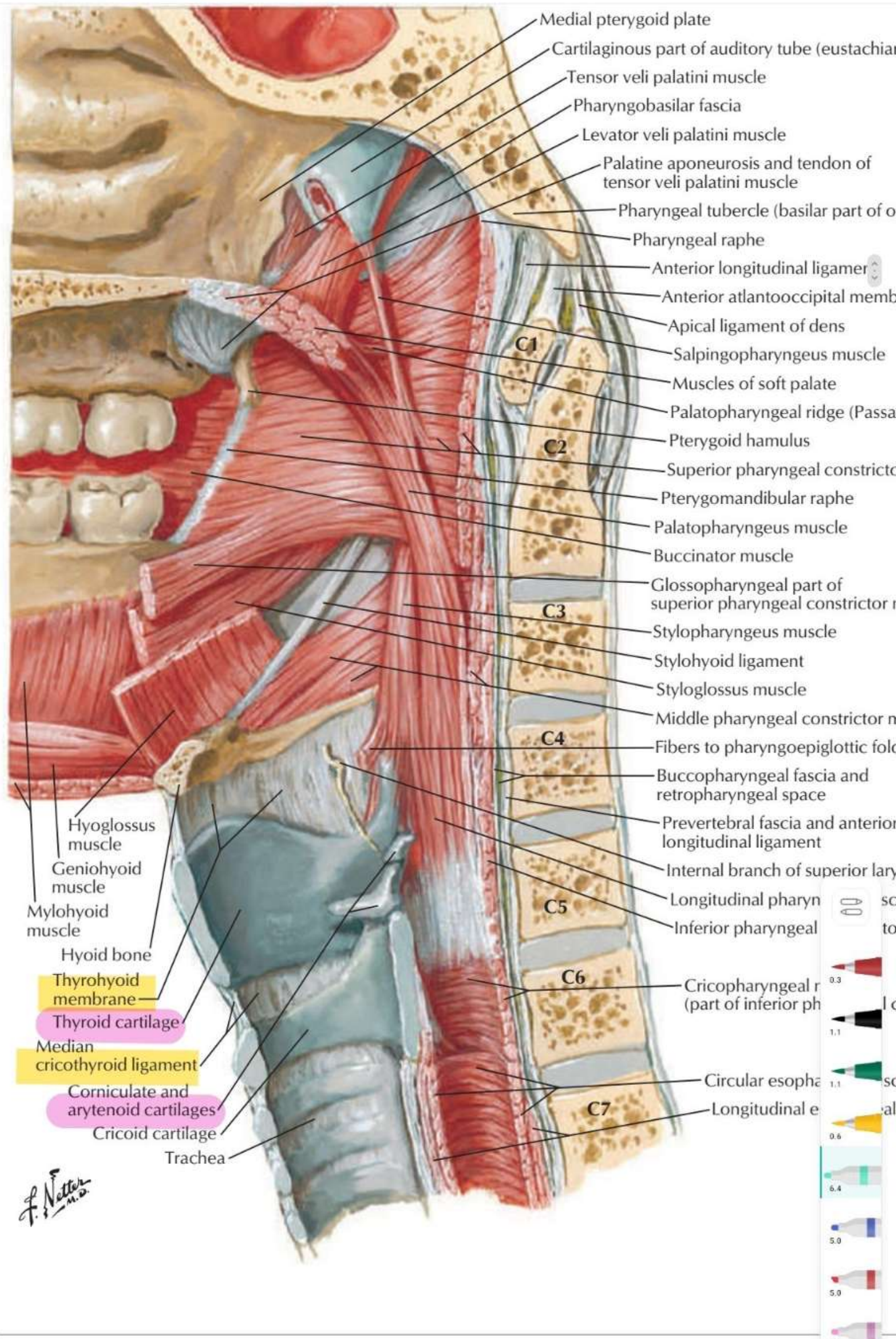
© www.kenhub.com

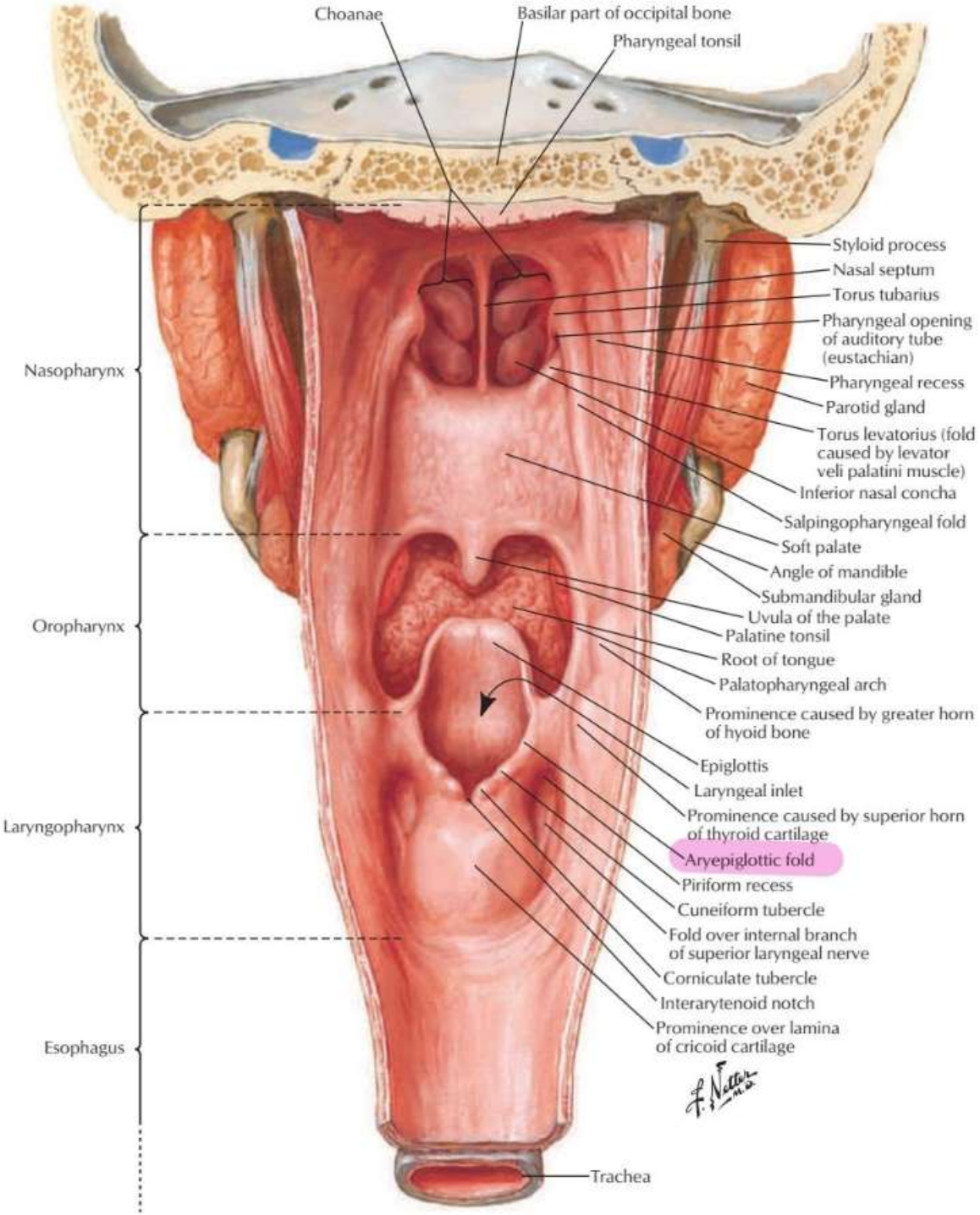


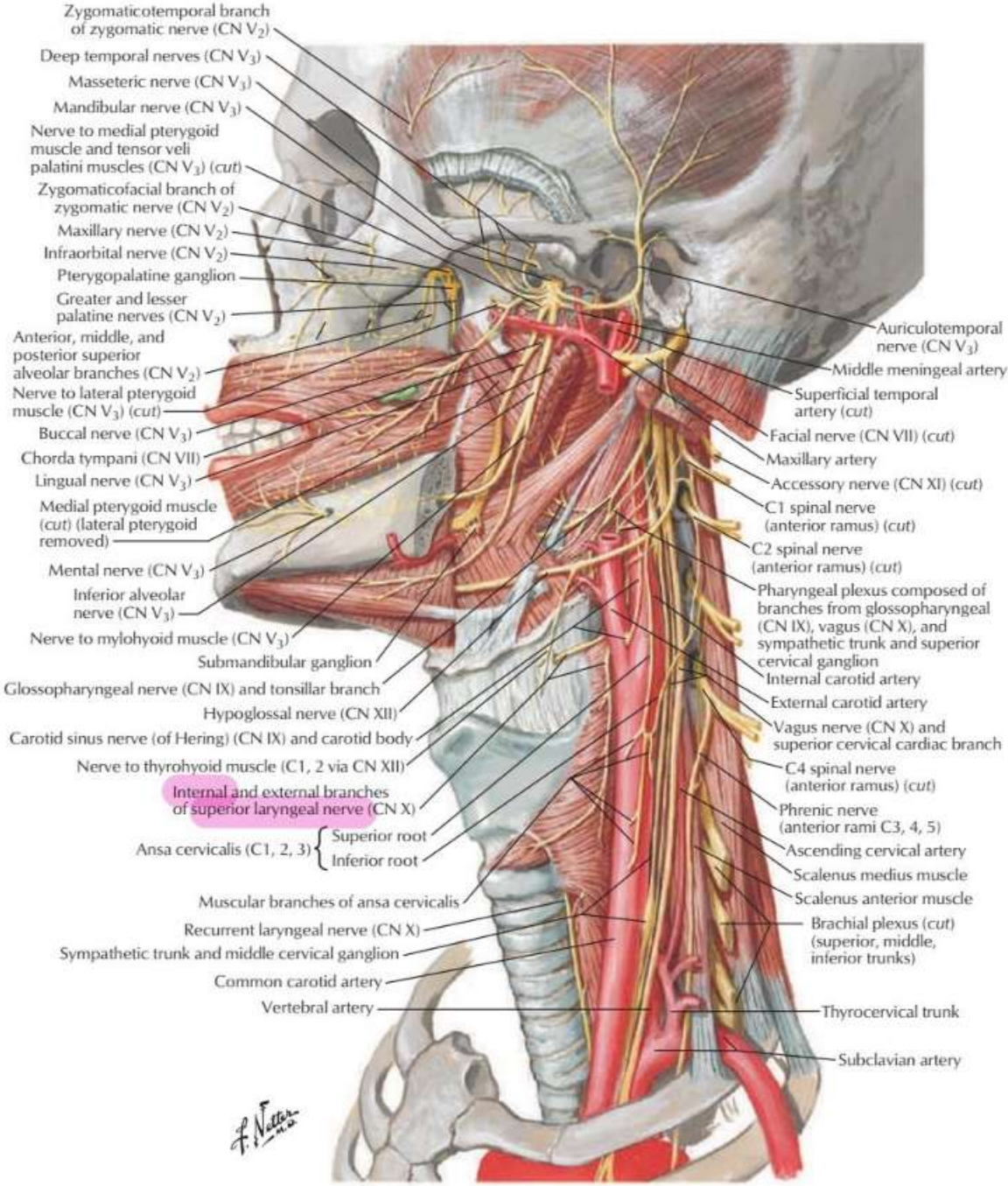
© www.kenhub.com



© www.kenhub.com


Medial pterygoid plate
Cartilaginous part of auditory tube (eustachian
Tensor veli palatini muscle
Pharyngobasilar fascia
Levator veli palatini muscle
Palatine aponeurosis and tendon of tensor veli palatini muscle
Pharyngeal tubercle (basilar part of o
Pharyngeal raphe
Anterior longitudinal ligamer
Anterior atlantooccipital memb
Apical ligament of dens
C1
Salpingopharyngeus muscle
Muscles of soft palate
Palatopharyngeal ridge (Passa
C2
Pterygoid hamulus
Superior pharyngeal constricto
Pterygomandibular raphe
Palatopharyngeus muscle
Buccinator muscle
Glossopharyngeal part of superior pharyngeal constrictor
C3
Stylopharyngeus muscle
Stylohyoid ligament
Styloglossus muscle
Middle pharyngeal constrictor
C4
Fibers to pharyngoepiglottic fold
Buccopharyngeal fascia and retropharyngeal space
Prevertebral fascia and anterior longitudinal ligament
Internal branch of superior lary
Longitudinal pharyn
C5
Inferior pharyngeal
Hyoglossus muscle
Geniohyoid muscle
Mylohyoid muscle
Hyoid bone
Thyrohyoid membrane
Thyroid cartilage
Median cricothyroid ligament
Corniculate and arytenoid cartilages
Cricoid cartilage
Trachea
C6
Cricopharyngeal
(part of inferior ph
Circular esopha
C7
Longitudinal e

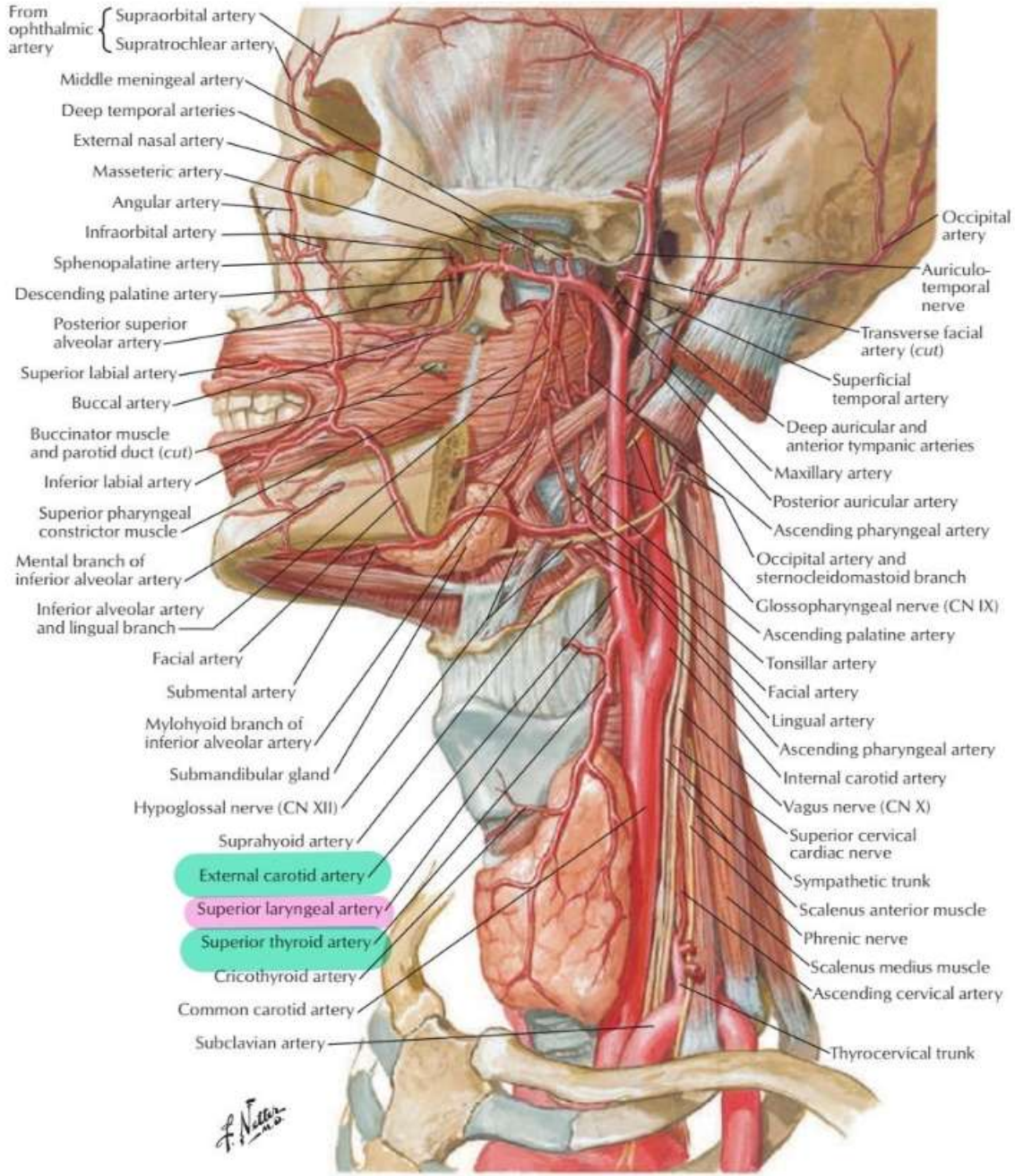

Choanae
Basilar part of occipital bone
Pharyngeal tonsil
Styloid process
Nasal septum
Torus tubarius
Pharyngeal opening of auditory tube (eustachian)
Pharyngeal recess
Parotid gland
Torus levatorius (fold caused by levator veli palatini muscle)
Inferior nasal concha
Salpingopharyngeal fold
Soft palate
Angle of mandible
Submandibular gland
Uvula of the palate
Palatine tonsil
Root of tongue
Palatopharyngeal arch
Prominence caused by greater horn of hyoid bone
Epiglottis
Laryngeal inlet
Prominence caused by superior horn of thyroid cartilage
Aryepiglottic fold
Piriform recess
Cuneiform tubercle
Fold over internal branch of superior laryngeal nerve
Corniculate tubercle
Interarytenoid notch
Prominence over lamina of cricoid cartilage
Trachea
Nasopharynx
Oropharynx
Laryngopharynx
Esophagus


Zygomaticotemporal branch of zygomatic nerve (CN V2)
Deep temporal nerves (CN V3)
Masseteric nerve (CN V3)
Mandibular nerve (CN V3)
Nerve to medial pterygoid muscle and tensor veli palatini muscles (CN V3) (cut)
Zygomaticofacial branch of zygomatic nerve (CN V2)
Maxillary nerve (CN V2)
Infraorbital nerve (CN V2)
Pterygopalatine ganglion
Greater and lesser palatine nerves (CN V2)
Anterior, middle, and posterior superior alveolar branches (CN V2)
Nerve to lateral pterygoid muscle (CN V3) (cut)
Buccal nerve (CN V3)
Chorda tympani (CN VII)
Lingual nerve (CN V3)
Medial pterygoid muscle (cut) (lateral pterygoid removed)
Mental nerve (CN V3)
Inferior alveolar nerve (CN V3)
Nerve to mylohyoid muscle (CN V3)
Submandibular ganglion
Glossopharyngeal nerve (CN IX) and tonsillar branch
Hypoglossal nerve (CN XII)
Carotid sinus nerve (of Hering) (CN IX) and carotid body
Nerve to thyrohyoid muscle (C1, 2 via CN XII)
Internal and external branches of superior laryngeal nerve (CN X)
Ansa cervicalis (C1, 2, 3)
Superior root
Inferior root
Muscular branches of ansa cervicalis
Recurrent laryngeal nerve (CN X)
Sympathetic trunk and middle cervical ganglion
Common carotid artery
Vertebral artery
Auriculotemporal nerve (CN V3)
Middle meningeal artery
Superficial temporal artery (cut)
Facial nerve (CN VII) (cut)
Maxillary artery
Accessory nerve (CN XI) (cut)
C1 spinal nerve (anterior ramus) (cut)
C2 spinal nerve (anterior ramus) (cut)
Pharyngeal plexus composed of branches from glossopharyngeal (CN IX), vagus (CN X), and sympathetic trunk and superior cervical ganglion
Internal carotid artery
External carotid artery
Vagus nerve (CN X) and superior cervical cardiac branch
C4 spinal nerve (anterior ramus) (cut)
Phrenic nerve (anterior rami C3, 4, 5)
Ascending cervical artery
Scalenus medius muscle
Scalenus anterior muscle
Brachial plexus (cut) (superior, middle, inferior trunks)
Thyrocervical trunk
Subclavian artery

thebookstree.com

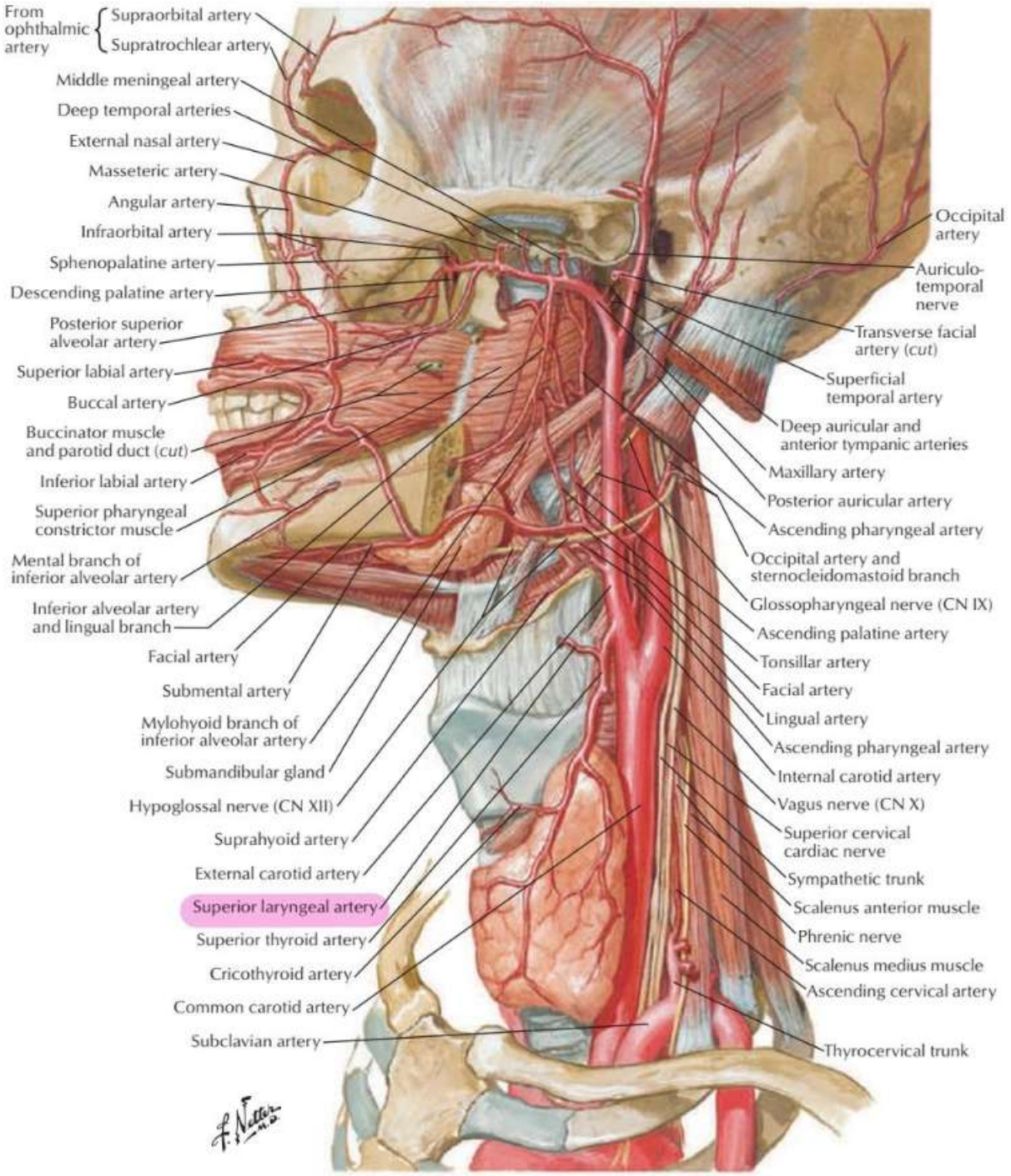
Arteries of Oral and Pharyngeal Regions

See also Plates 41, 57



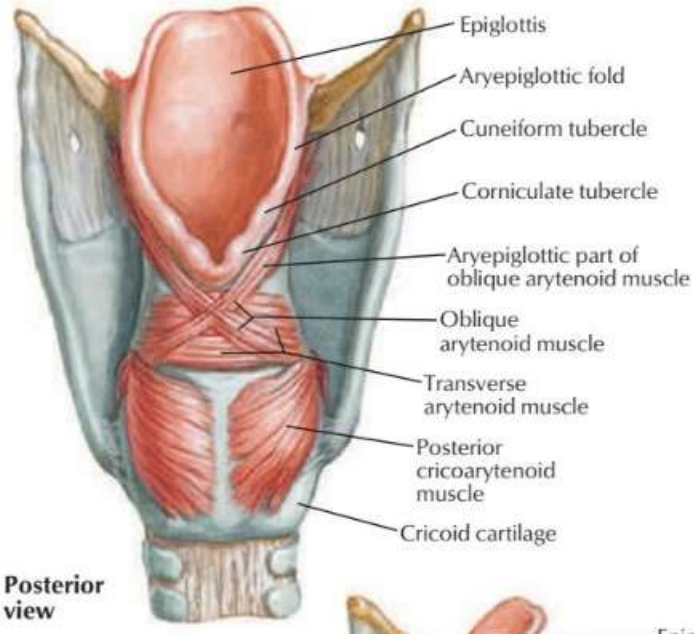
Arteries of Oral and Pharyngeal Regions

See also Plates 41, 57

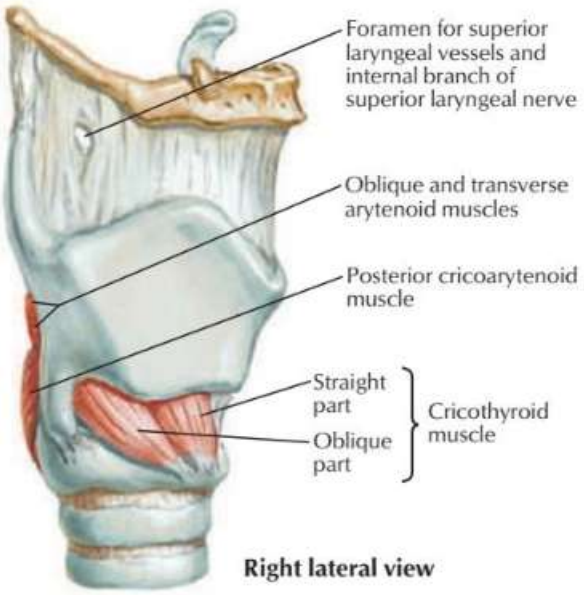


Intrinsic Muscles of Larynx

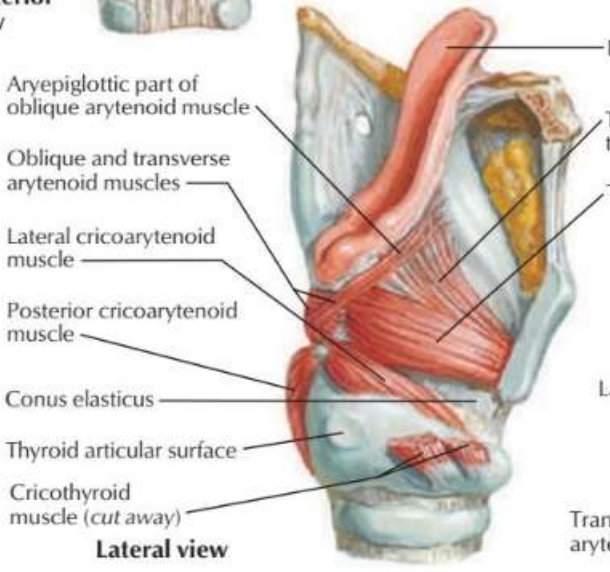
See also Plates 90, 92, 93



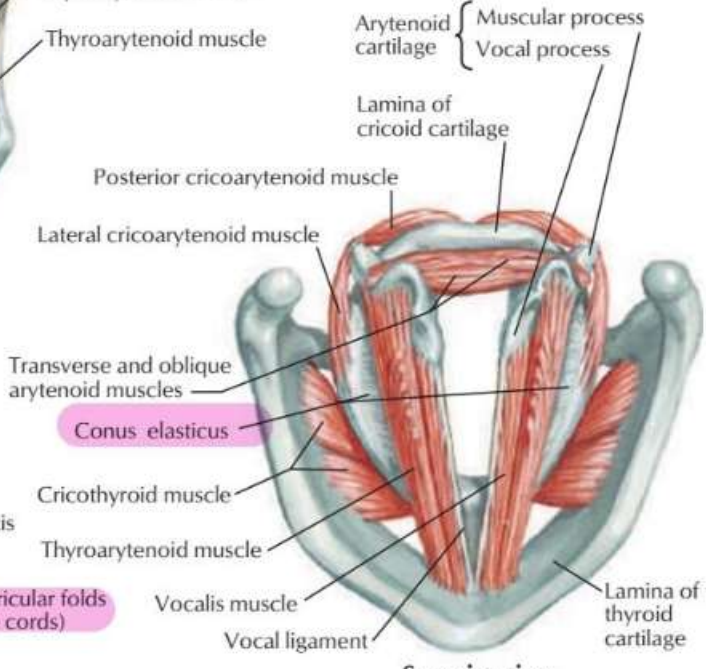
Posterior view



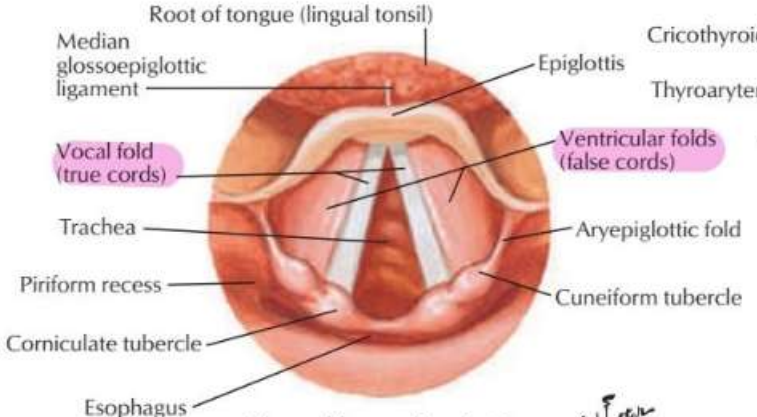
Right lateral view



Lateral view



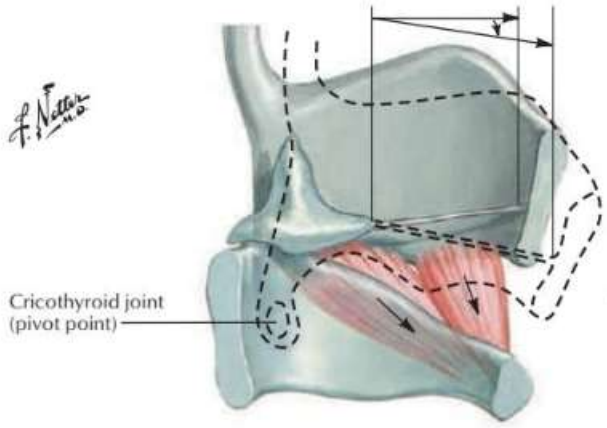
Superior view



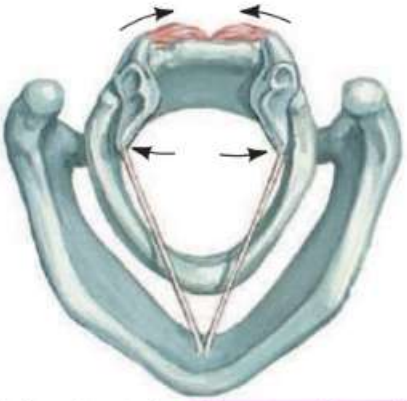
Normal larynx: inspiration

Action of Intrinsic Muscles of Larynx

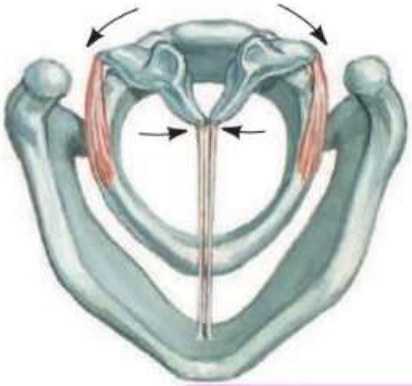
See also Plates 90, 91, 92



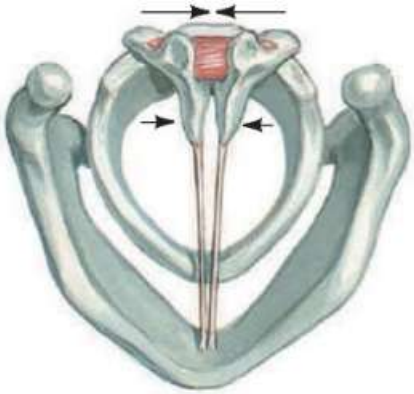
Action of cricothyroid muscles
Lengthening (increasing tension) of vocal ligaments



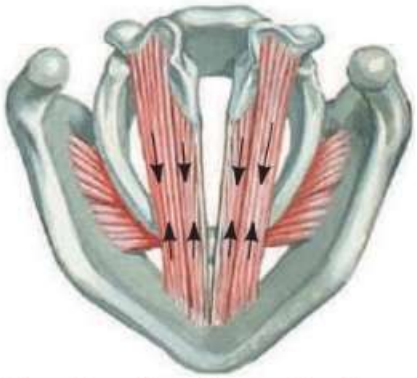
Action of posterior cricoarytenoid muscles
Abduction of vocal ligaments



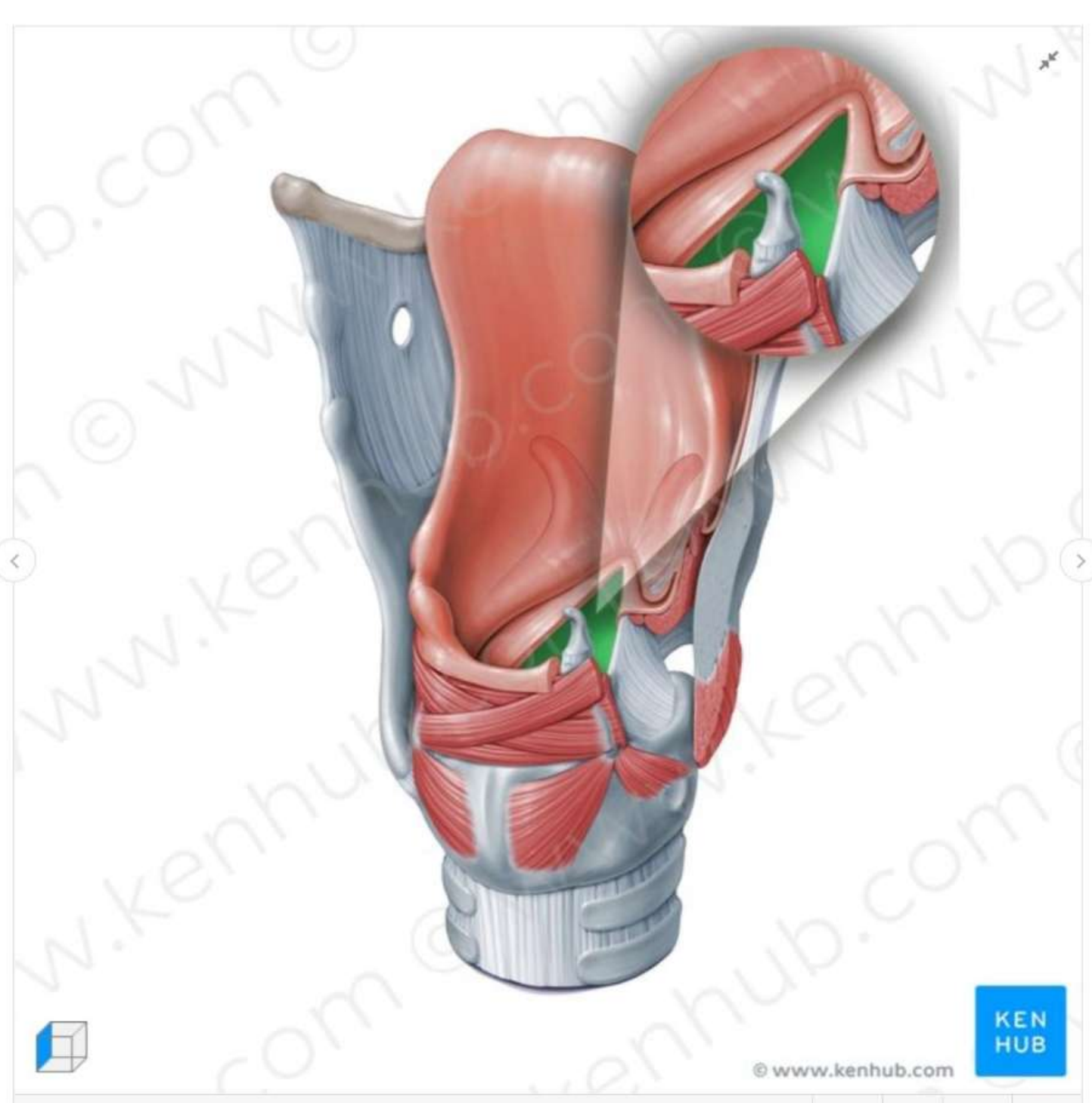
Action of lateral cricoarytenoid muscles
Adduction of vocal ligaments

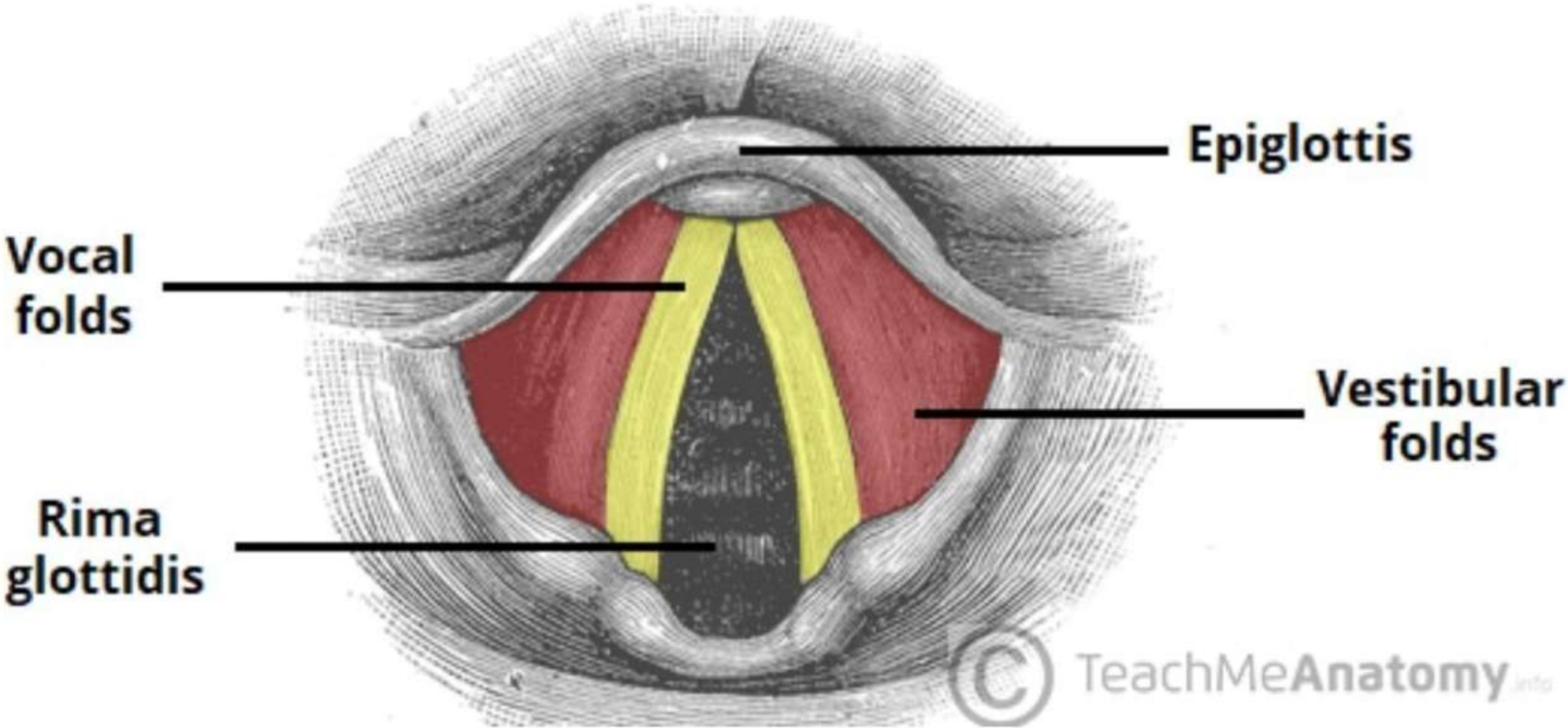


Action of transverse and oblique arytenoid muscles
Adduction of vocal ligaments



Action of vocalis and thyroarytenoid muscles
Shortening (relaxation) of vocal ligaments


© www.kenhub.com
KEN HUB


Epiglottis
Vocal folds
Vestibular folds
Rima glottidis
TeachMeAnatomy