

Diabetic Retinopathy Detection Report

Patient Information	
Name:	Abhishek Kumar
Email:	abhi123@gmail.com
Phone:	Not provided
Report Generated:	June 14, 2025 at 01:27 PM
Report ID:	95600826

Diagnostic Results

Test Parameter	Result	Confidence
Diabetic Retinopathy Classification	Severe DR	78.2%
Test Date	June 09, 2025	
Image File	exudates1.jpeg	

Analyzed Retinal Image

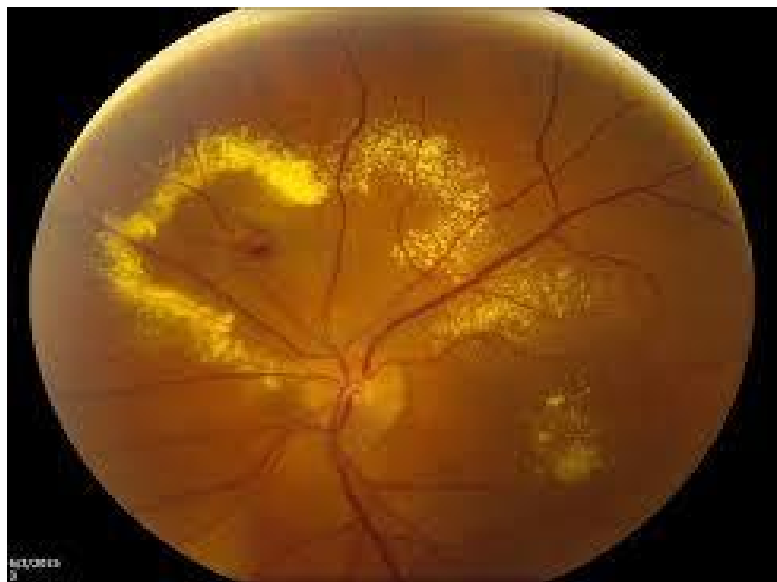

Image: exudates1.jpeg
Upload Date: June 09, 2025 at 03:18 PM

Clinical Interpretation

Severe non-proliferative diabetic retinopathy detected. Many blood vessels are blocked, depriving retinal areas of blood supply. The AI model has 78.2% confidence in this classification.

Recommendations

- Urgent consultation with a retinal specialist required
- Frequent monitoring and possible intervention needed
- Aggressive diabetes management essential
- Discuss laser treatment or other interventions

Share this Report

Scan the QR code below to view this report online:



This report was generated by AI-powered Diabetic Retinopathy Detection System
For medical advice, please consult with a qualified healthcare professional