

Diabetic Retinopathy Detection Report

| Patient Information | |
|---------------------|---------------------------|
| Name: | Abhishek Kumar |
| Email: | abhi123@gmail.com |
| Phone: | Not provided |
| Report Generated: | June 14, 2025 at 01:26 PM |
| Report ID: | d5eb5cd1 |

Diagnostic Results

| Test Parameter | Result | Confidence |
|-------------------------------------|----------------|------------|
| Diabetic Retinopathy Classification | Severe DR | 78.2% |
| Test Date | June 09, 2025 | |
| Image File | exudates1.jpeg | |

Analyzed Retinal Image

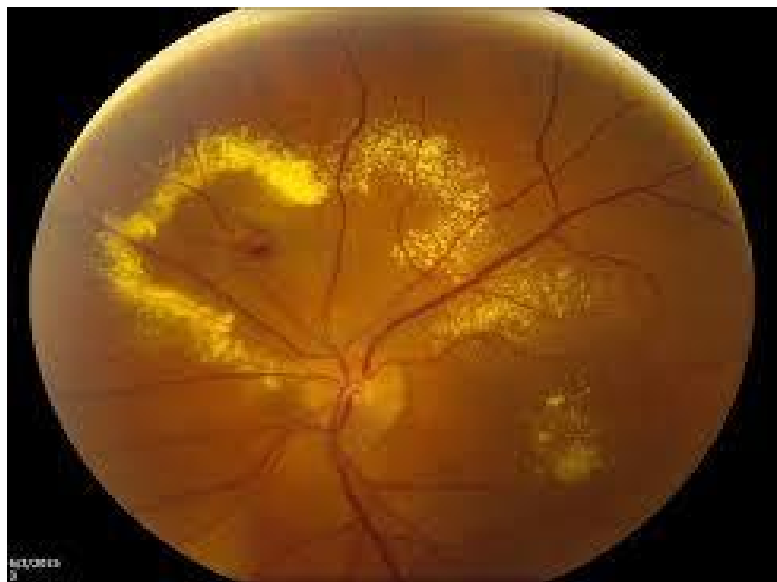

Image: exudates1.jpeg
Upload Date: June 09, 2025 at 03:18 PM

Clinical Interpretation

Severe non-proliferative diabetic retinopathy detected. Many blood vessels are blocked, depriving retinal areas of blood supply. The AI model has 78.2% confidence in this classification.

Recommendations

- Urgent consultation with a retinal specialist required
- Frequent monitoring and possible intervention needed
- Aggressive diabetes management essential
- Discuss laser treatment or other interventions

Share this Report

Scan the QR code below to view this report online:



This report was generated by AI-powered Diabetic Retinopathy Detection System
For medical advice, please consult with a qualified healthcare professional