MEDVISION AI

AI-Assisted Medical Imaging Analysis Report

Modality: CT | Task: Non-Contrast Head CT Hemorrhage Detection

Report ID:
762b5097-b348-4dc2-a48c-42932bfb5153
Generated: 2026-10-11 08:45:43 UTC
Status: Official AI Inference Summary

1. PREDICTION SUMMARY

PREDICTED CLASS

[SAFE] - BRAIN IS SAFE / NO HEMORRHAGE DETECTED | NORMAL CONFIDENCE: 88.44%

CONFIDENCE SCORE

11.6%

ANALYSIS TASK

Non-Contrast Head CT Hemorrhage Detection

INFERENCE PIPELINE / MODEL

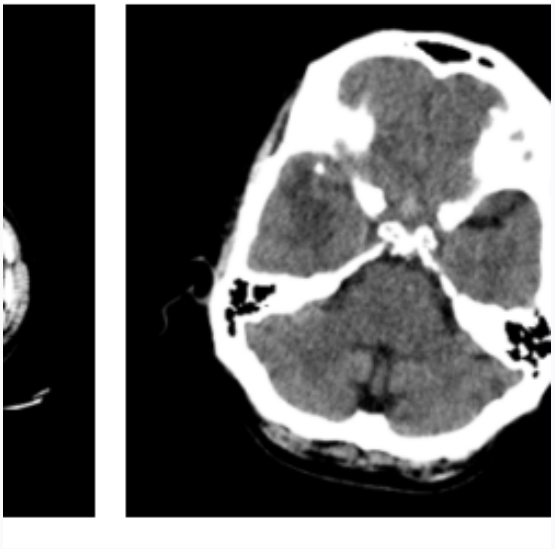
RSNA Intracranial Hemorrhage Specialist (SE-ResNeXt-101) (PyTorch 2.x)

MODEL OUTPUT INTERPRETATION

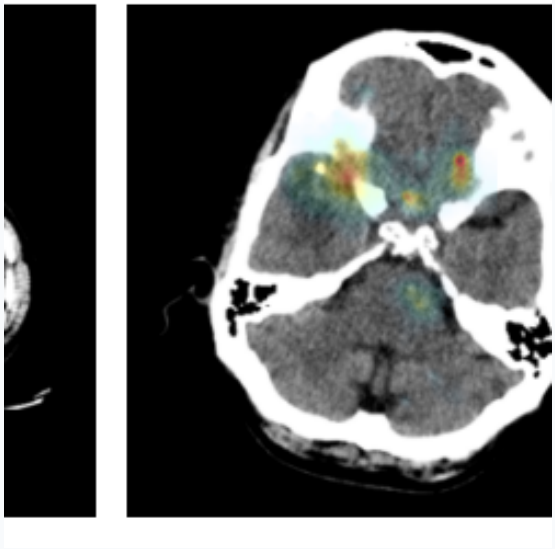
The CT classifier evaluated the input image and identified no dominant radiographic patterns of acute focal pathology with a model probability score of 11.6%, categorizing the scan as [SAFE] - BRAIN IS SAFE / NO HEMORRHAGE DETECTED | NORMAL CONFIDENCE: 88.44%.

2. SCAN COMPARISON — SIDE BY SIDE

ORIGINAL INPUT SCAN
Original image uploaded by user



GRAD-CAM VISUALIZATION
Grad-CAM activation overlay (model attention)



3. LIMITATIONS AND DISCLAIMER

CLINICAL RESEARCH DISCLAIMER: This report is generated by an AI research prototype for educational and demonstration purposes. The model output is not a standalone medical diagnosis and must not be used as the sole basis for clinical decisions. Grad-CAM highlights image regions relevant to the model's output; it does not prove the presence or absence of disease. Results require interpretation by a qualified healthcare professional.

4. REPORT METADATA

REPORT ID	762b5097-b348-4dc2-a48c-42932bfb5153	IMAGING MODALITY	CT	ANALYSIS TASK	Non-Contrast Head CT Hemorrhage Detection
GENERATION TIME	2026-10-11 08:45:43 UTC	AI ARCHITECTURE	PyTorch 2.x (RSNA Intracranial Hemorrhage Specialist (SE-ResNeXt-101))	IMAGE GEOMETRY	256x256 px