

Name: Lucas Horinouchi Date of birth: Apr 18, 1998

Sinus rhythm

This ECG does not show signs of atrial fibrillation.

Average heart rate: 74 bpm

Recorded on 05:15 PM, Mar 04, 2024

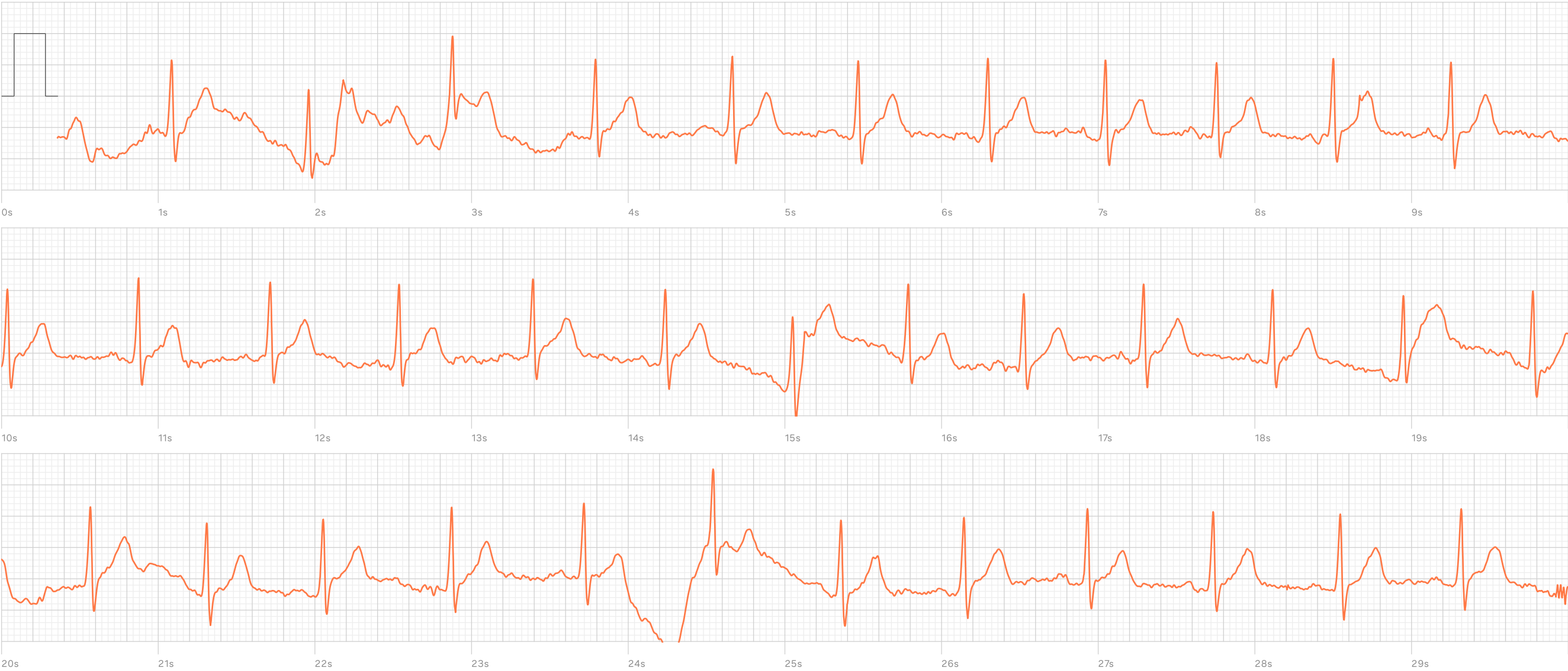

Reported symptoms:

- None