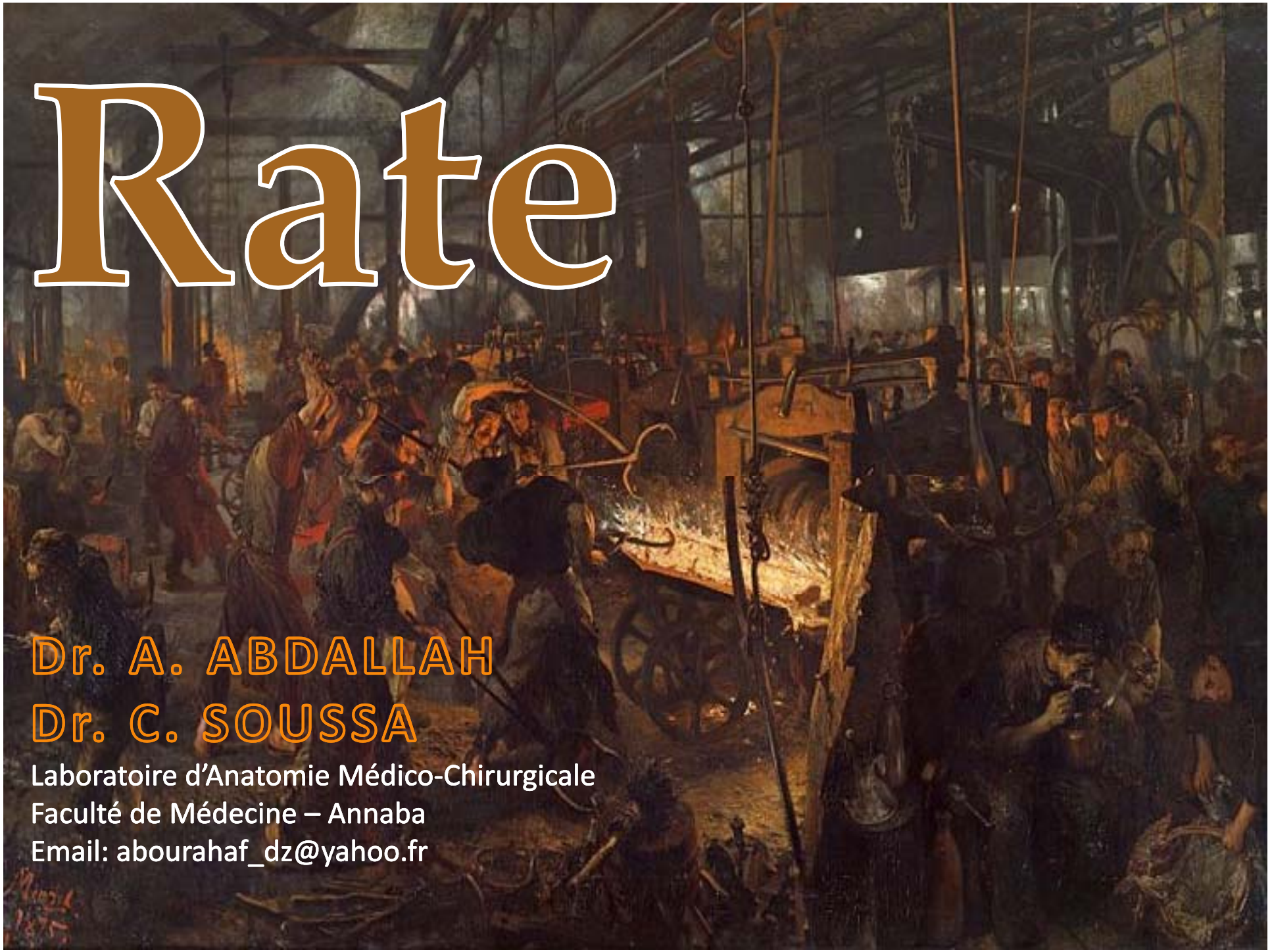
Rate



Dr. A. ABDALLAH

Dr. C. SOUSSA

Laboratoire d'Anatomie Médico-Chirurgicale

Faculté de Médecine – Annaba

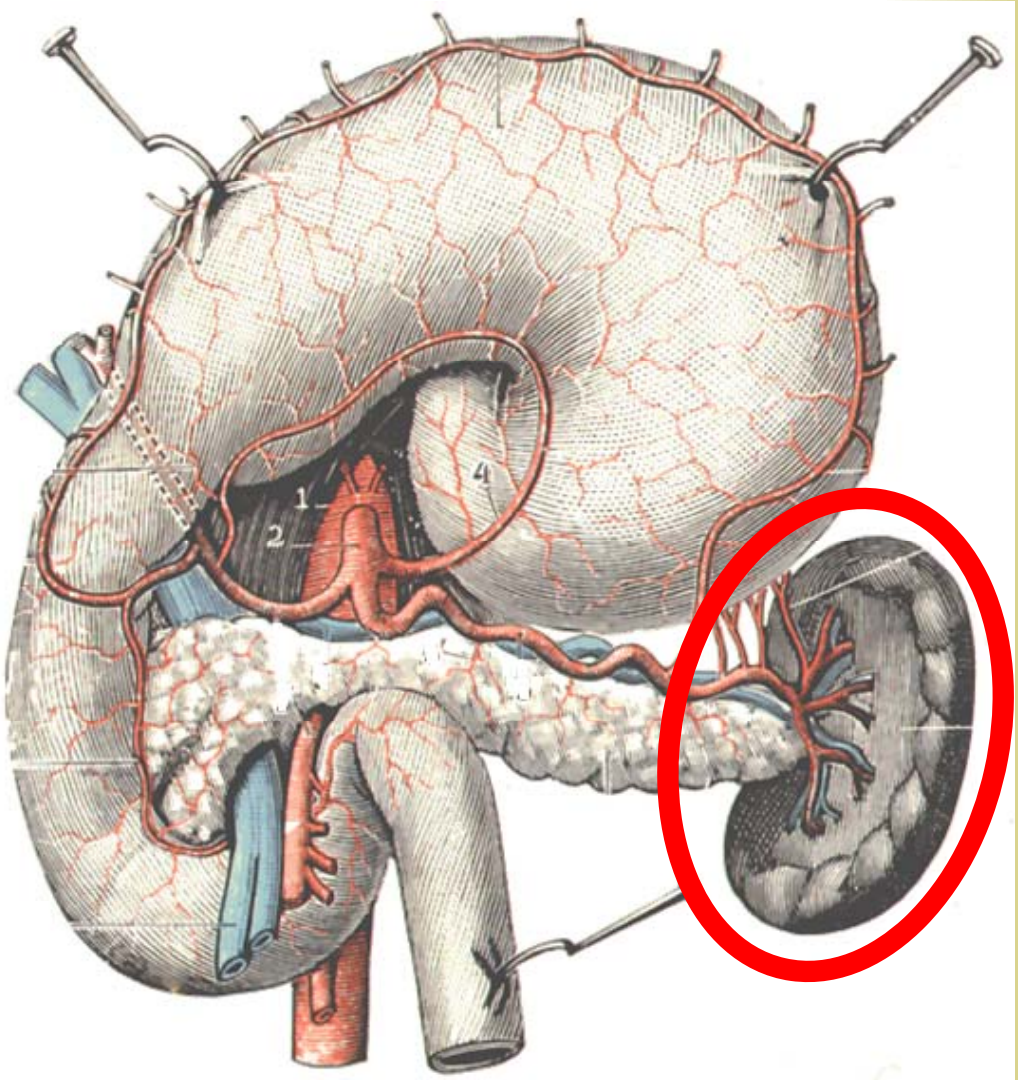
Email: abourahaf_dz@yahoo.fr

La rate… une usine de fer



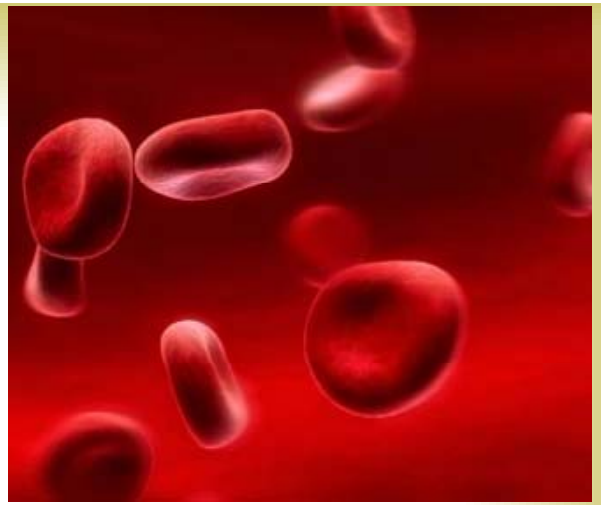
Définition

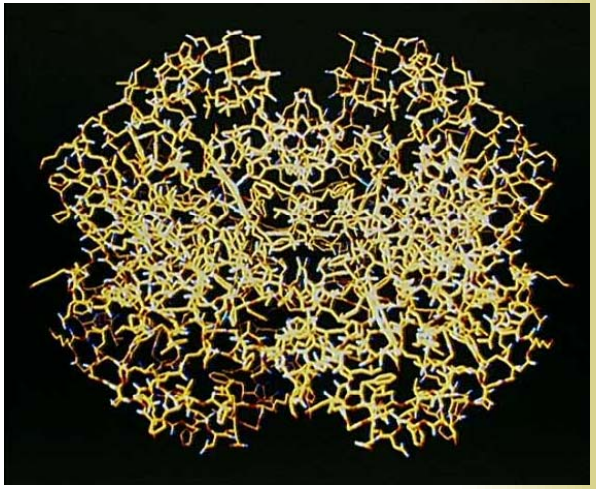
- = **organe lymphoïde**
- En connexion avec: **système porte**

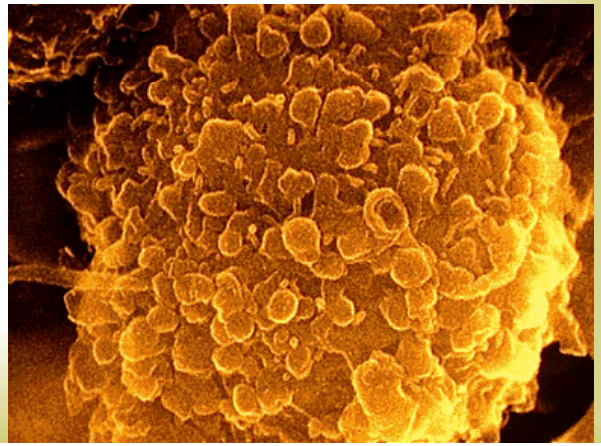


Rôles

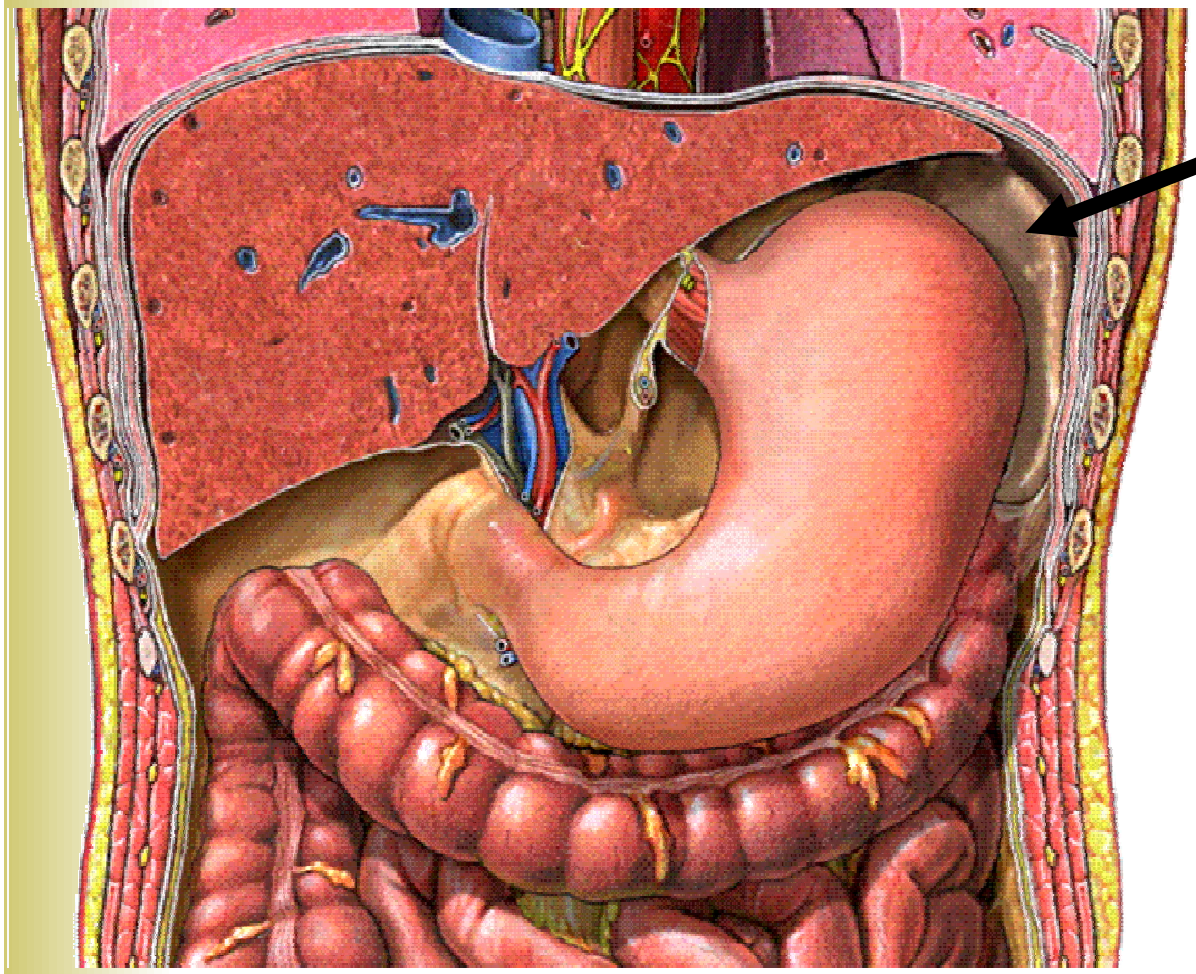
- Détruit les hématies
- Fabrique l'hémoglobine
- Produit les lymphocytes





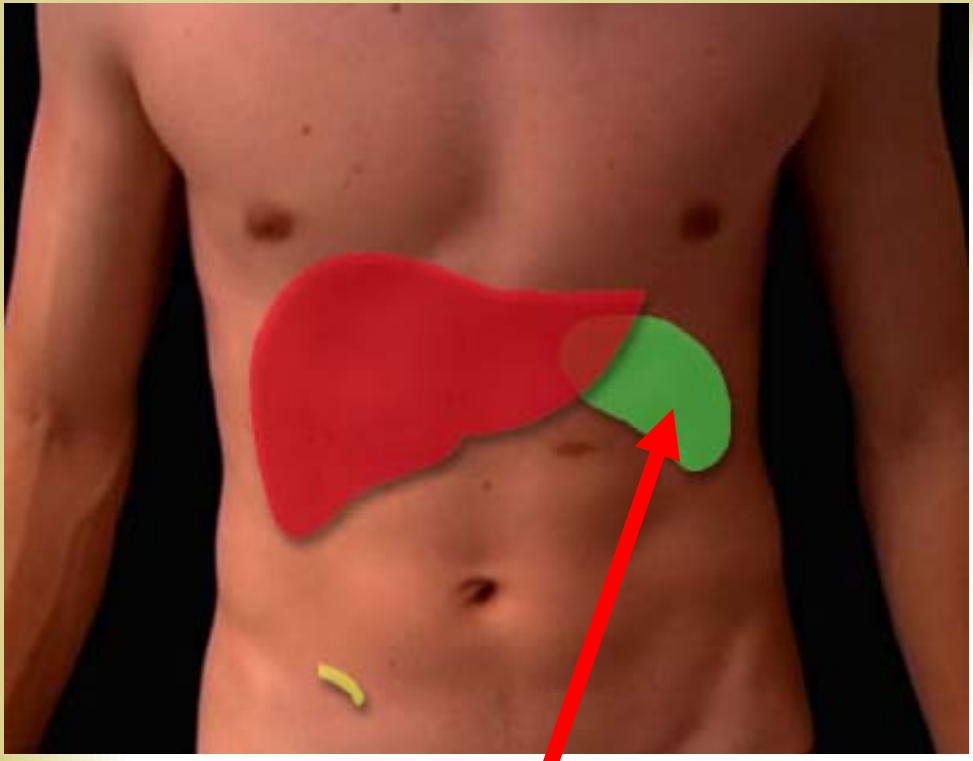


Situation



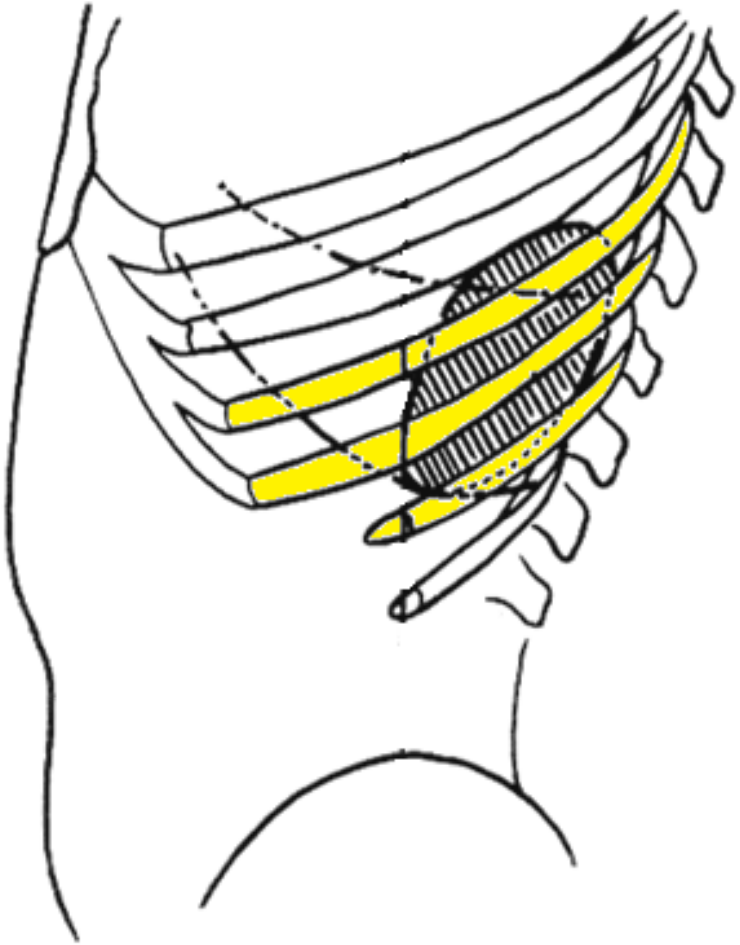
- Organe **thoraco-abdominal**
- **Sous-phrénique gauche**
- **Sus-mésocolique**

Projection

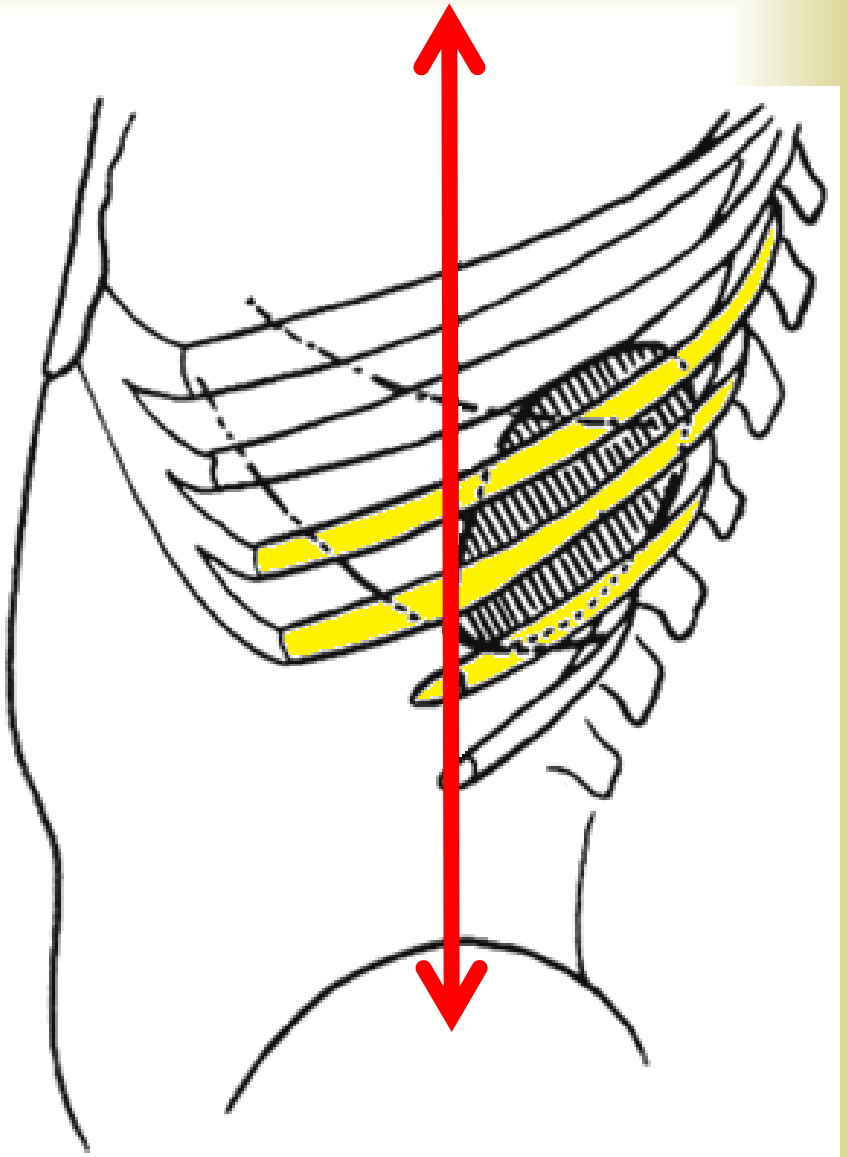


Hypochondre gauche

9, 10, 11èmes côtes

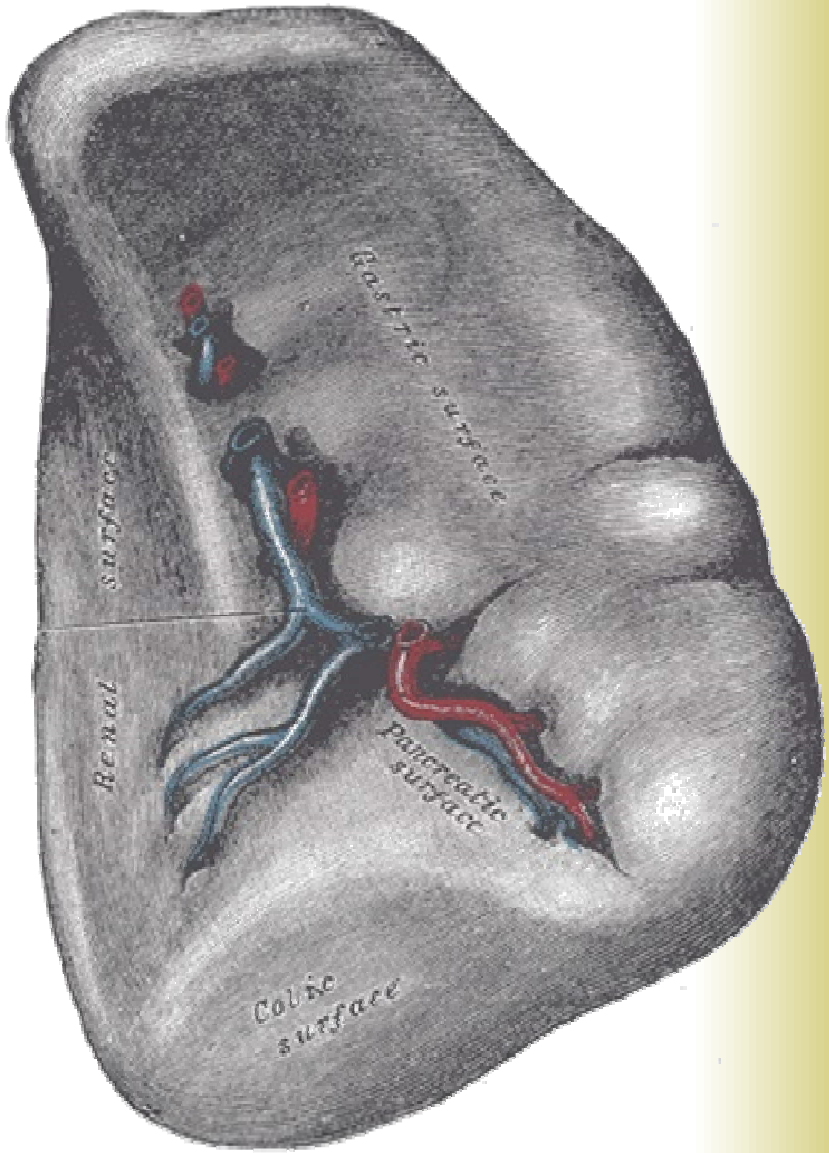



Ligne axillaire médiane
Inspiration



Autres paramètres

- **Forme:**
  ovoïde, en **grain de café**
- **Couleur:**
  rouge violacée
- **Consistance:**
  ferme mais **très friable**
- **Surface:**
  lisse et **encapsulée**
- **Hauteur** = **12 cm**
- **Poids** = **200 g**

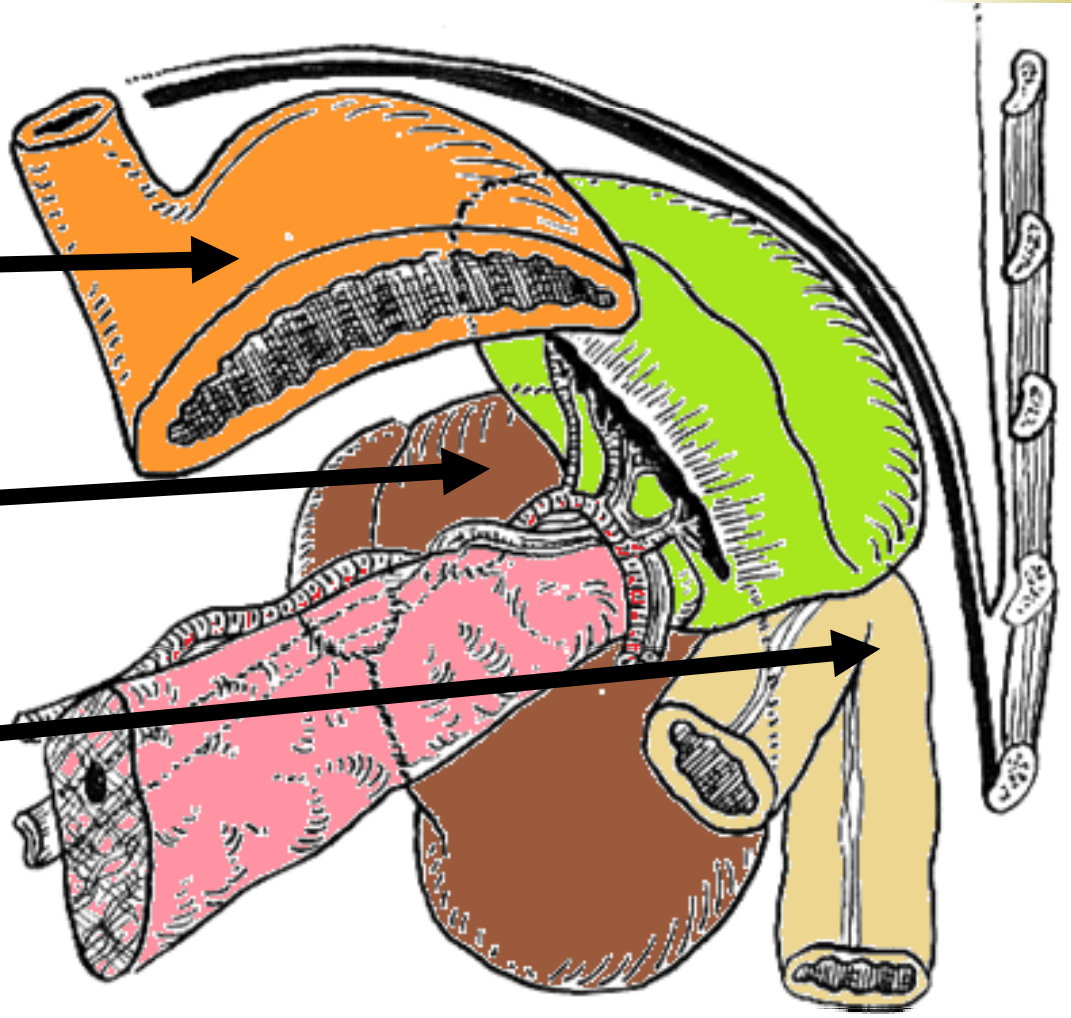


Intérêt pratique

- **La fragilité de la rate** explique la fréquence de ses **lésions traumatiques**

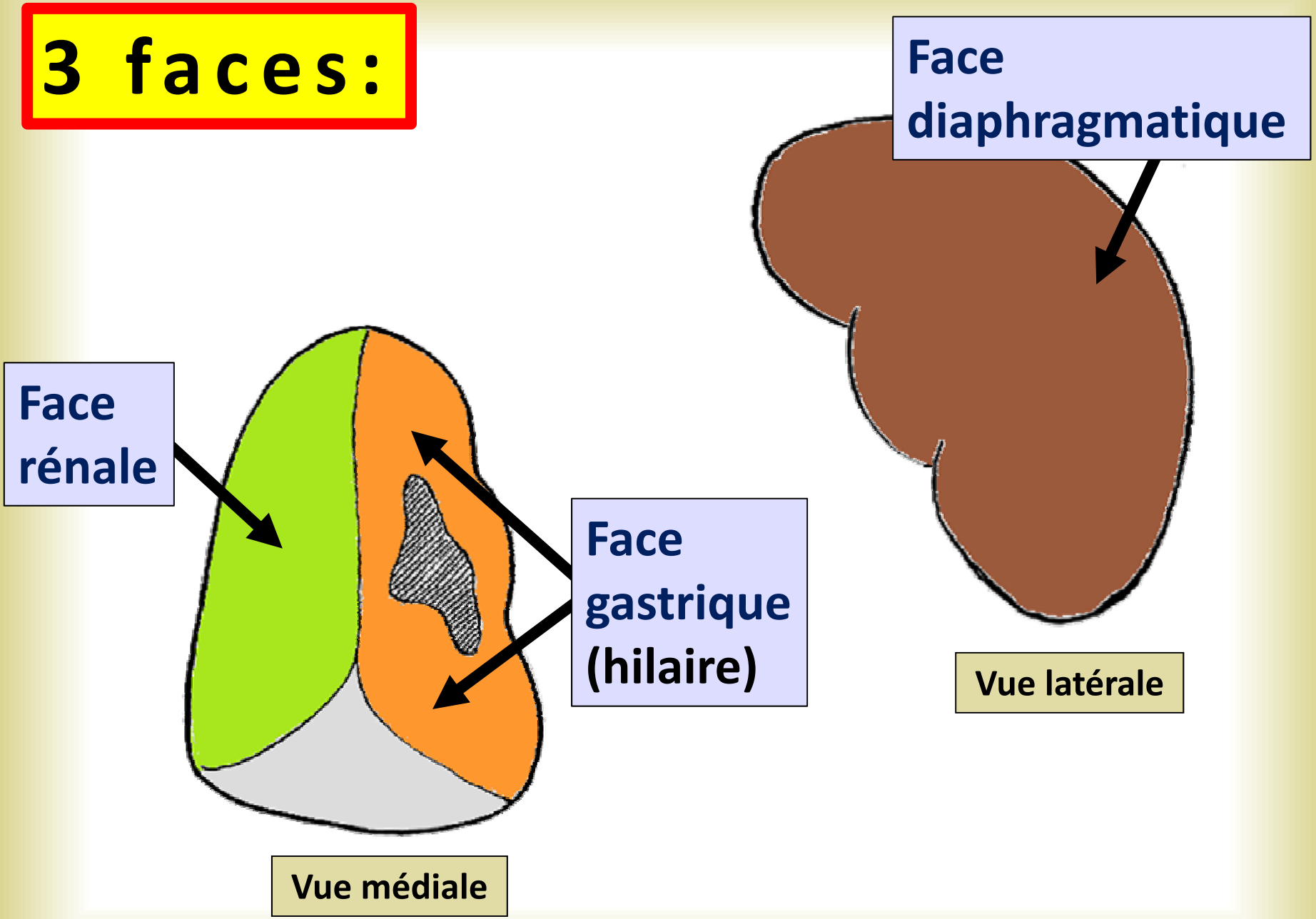
Rapports

- **En avant**
  et **en dedans**:
  estomac
- **En arrière**:
  rein gauche
- **En bas**:
  angle colique gauche

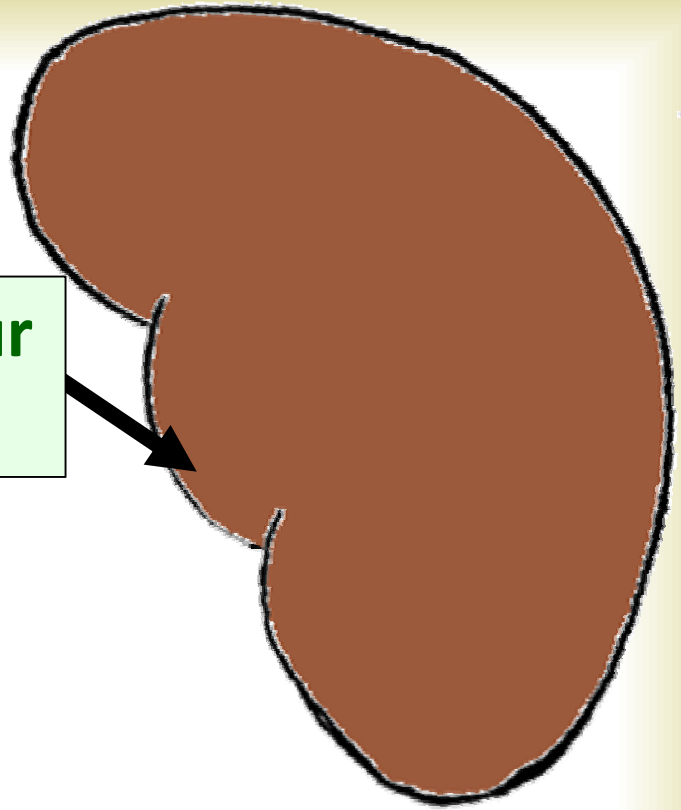


Description

3 faces:

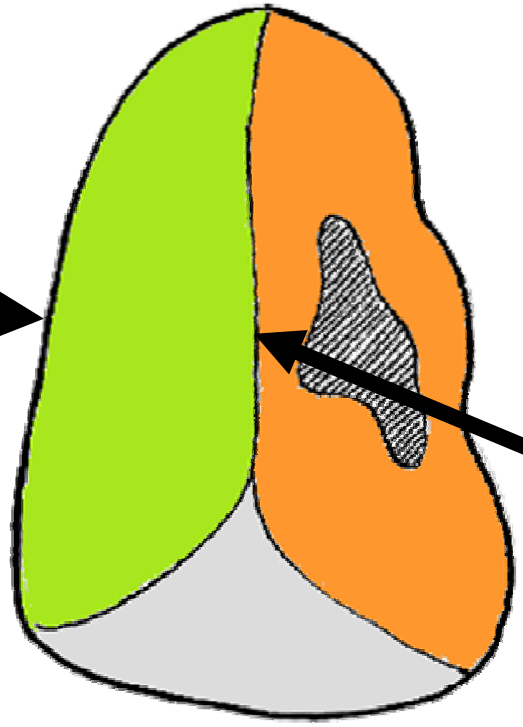

Face diaphragmatique
Face rénale
Face gastrique (hilaire)
Vue latérale
Vue médiale

3 bords:



Bord antérieur
(crénelé)

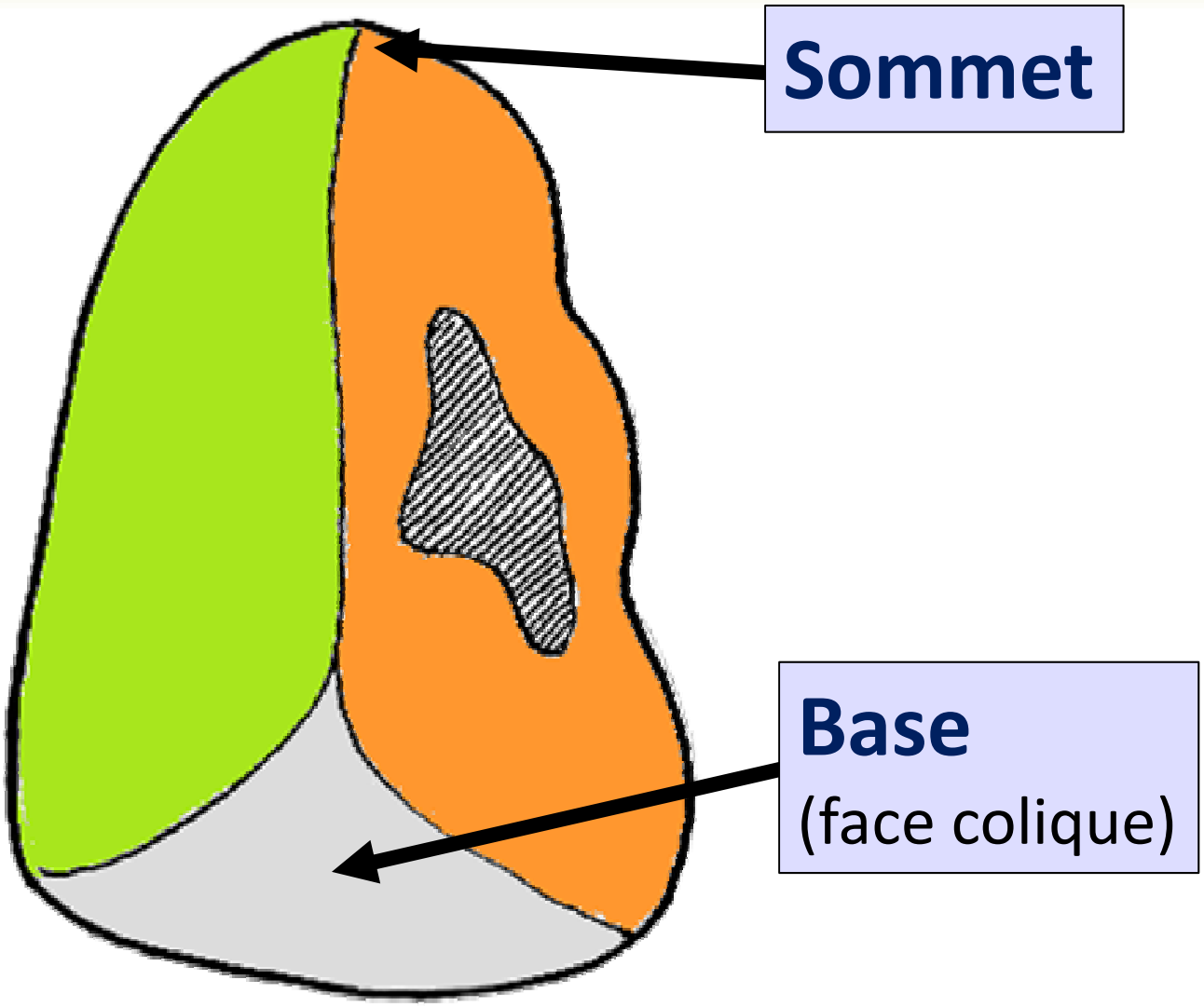
Vue latérale



Bord postérieur

Bord médial

Vue médiale

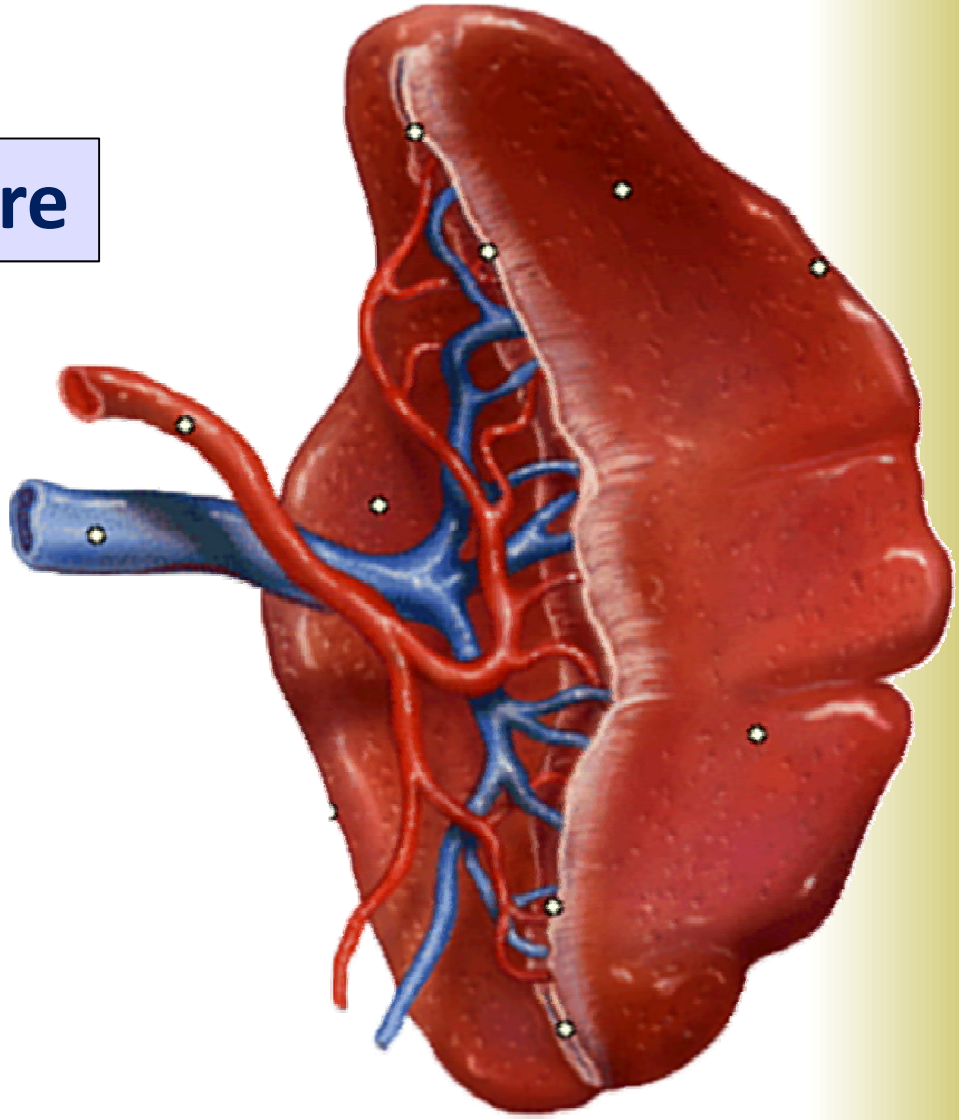

Sommet
Base
(face colique)

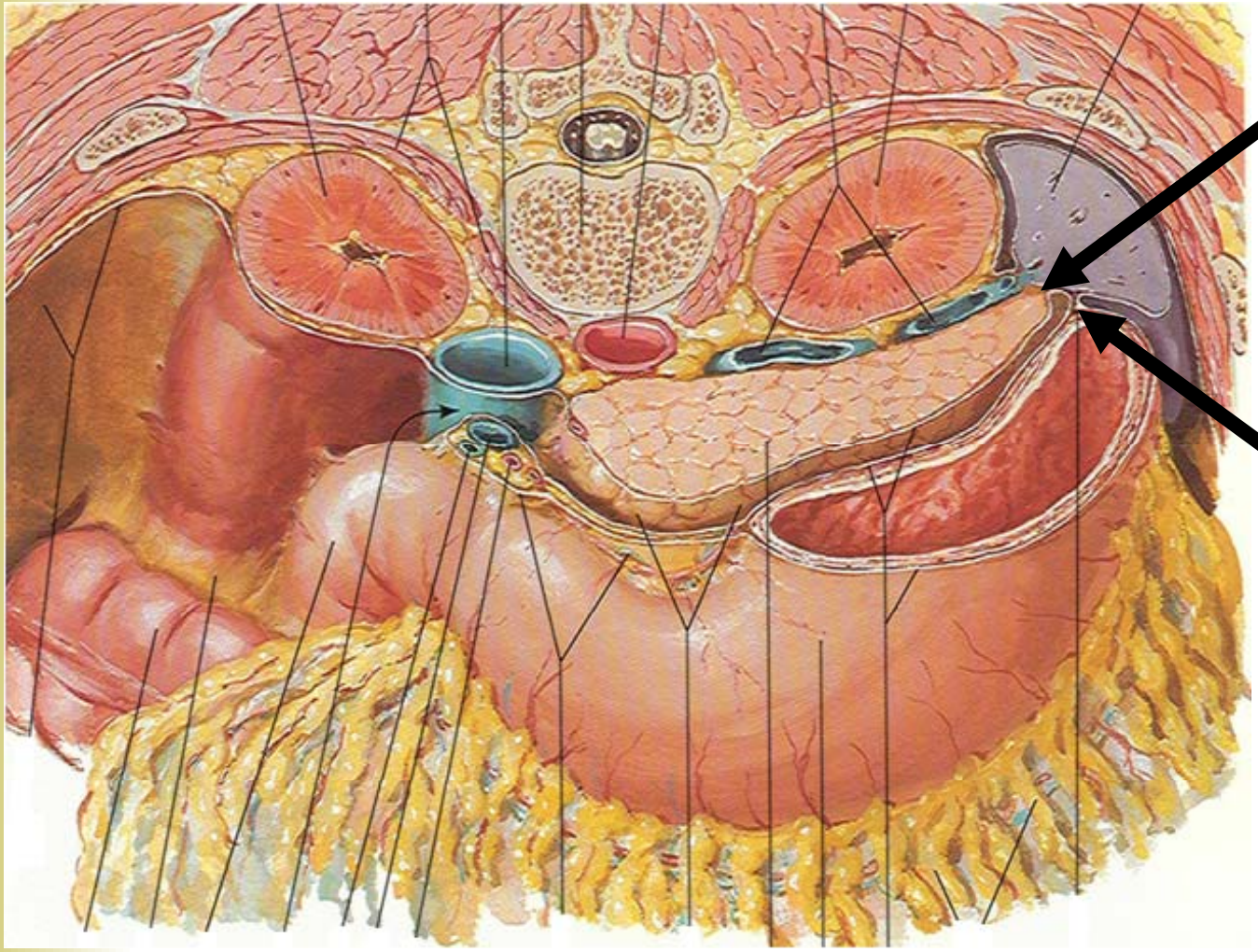
Moyens de fixité

La rate est péritonisée et mobile

fixée par:

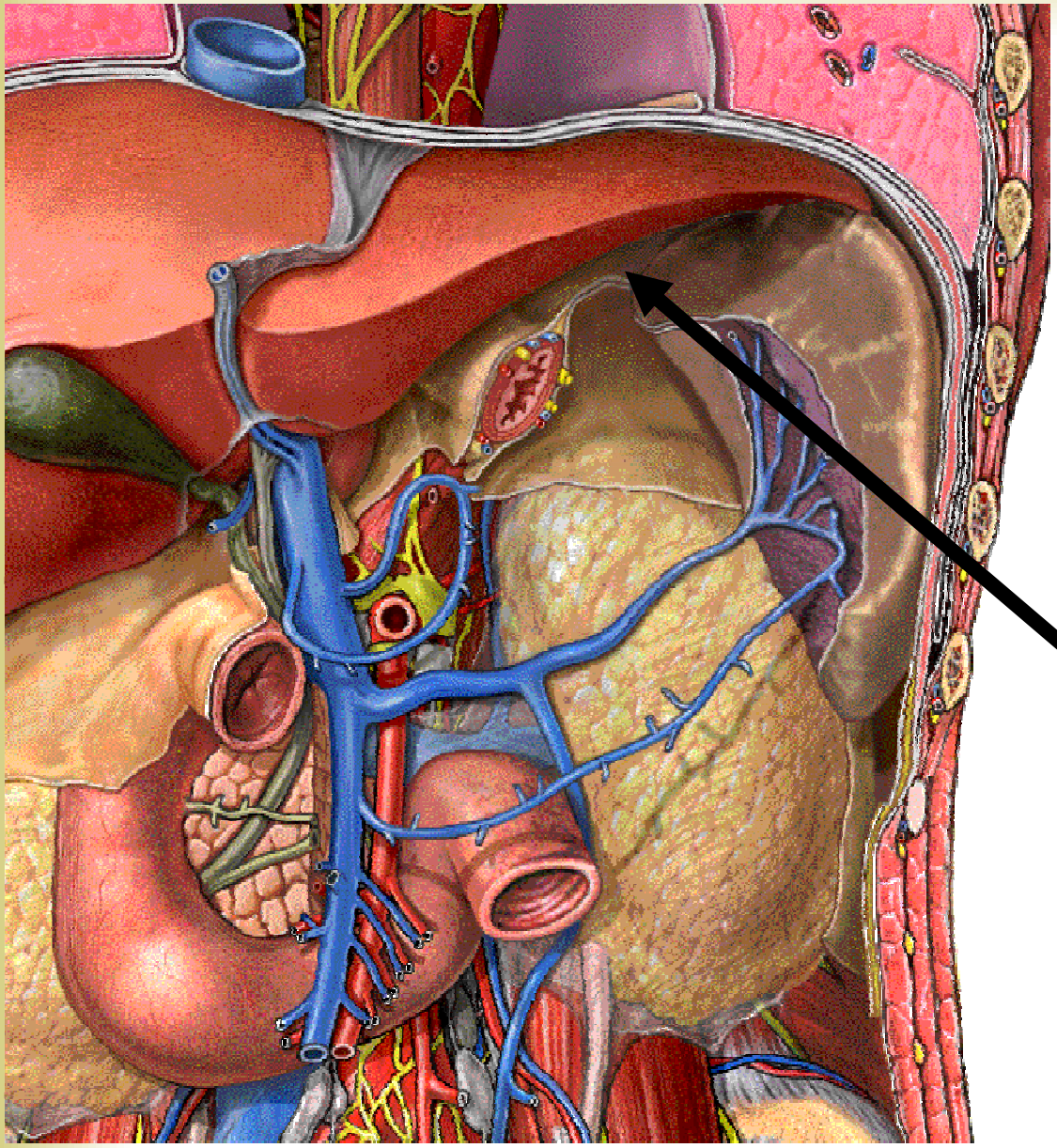
Son **pédicule vasculaire**





Épiploon pancréatico-splénique

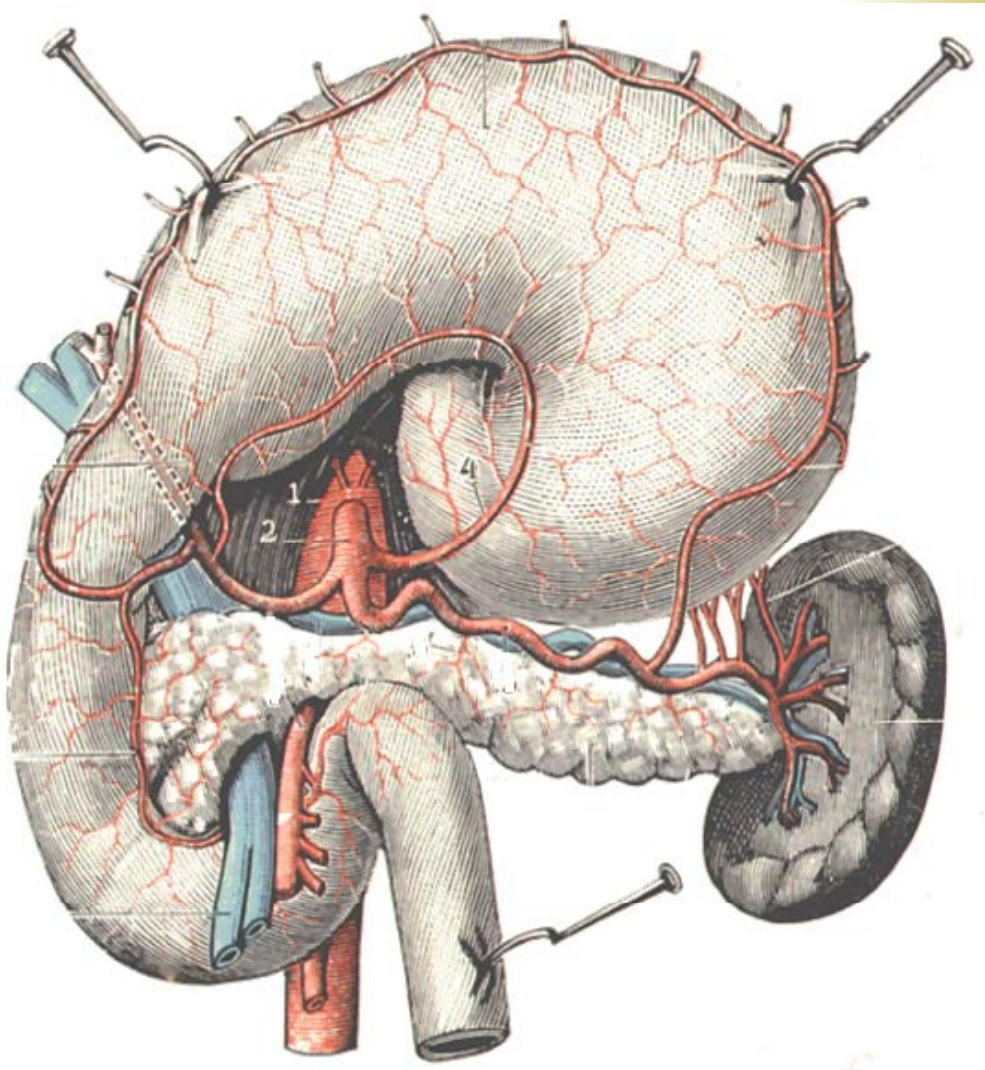
Épiploon gastro-splénique



Ligament phréno-splénique

Vascularisation & innervation

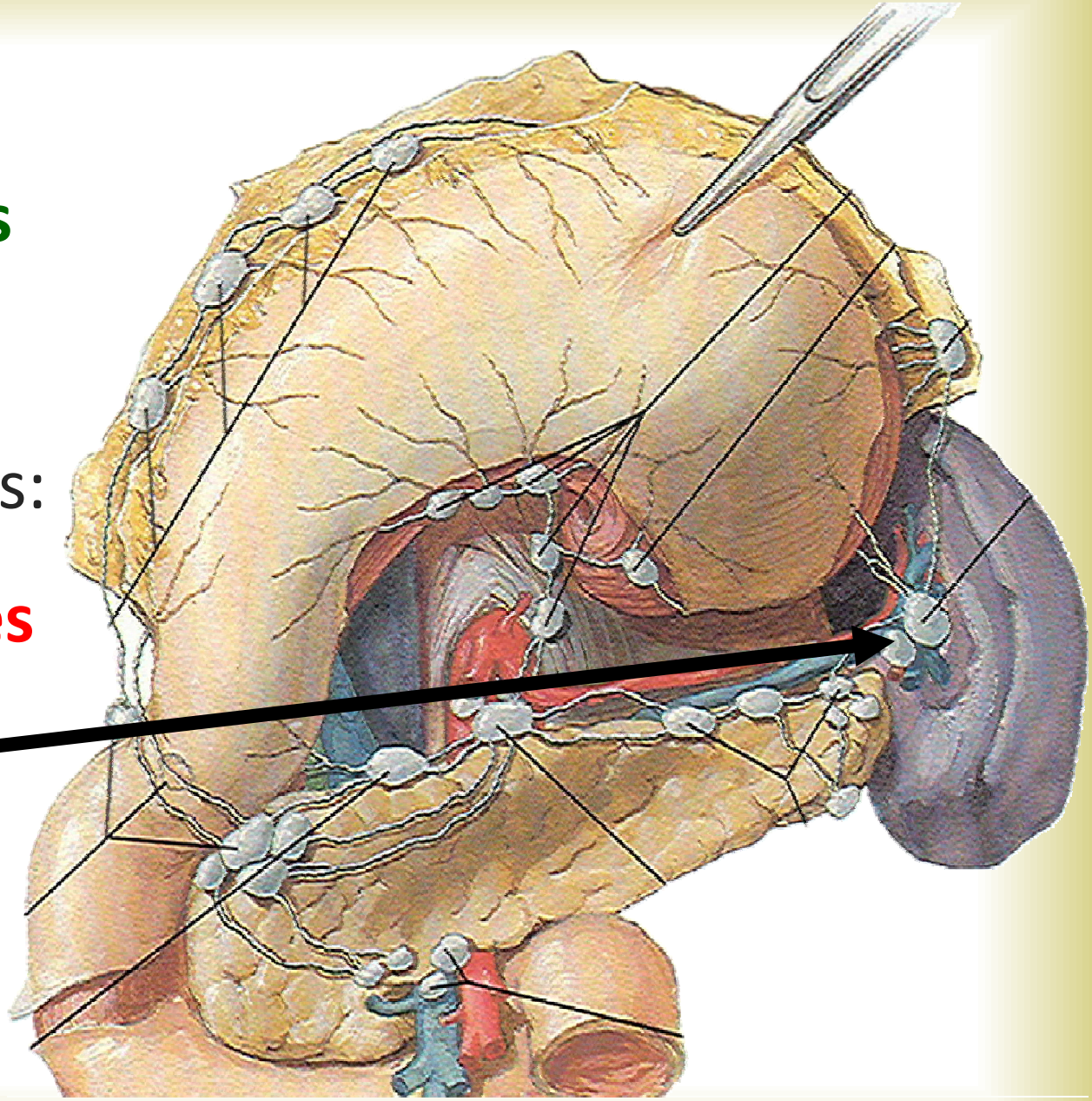
- **Artère splénique**
  (br: **tronc cœliaque**)
- **Veine splénique**
  (se draine dans: **veine porte**)



- **Lymphatiques spléniques**

se jettent dans:

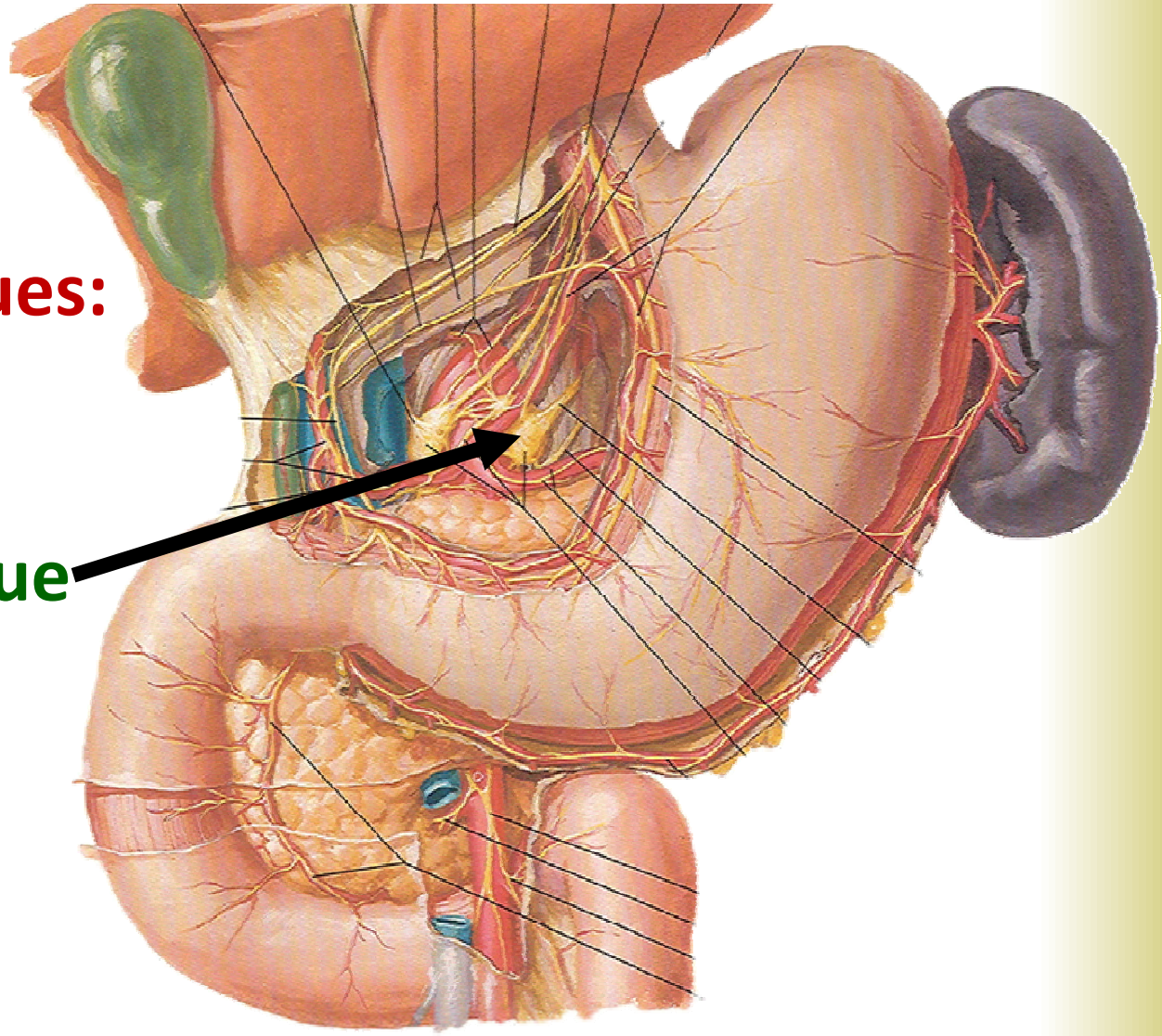
nœuds hilaires de la rate

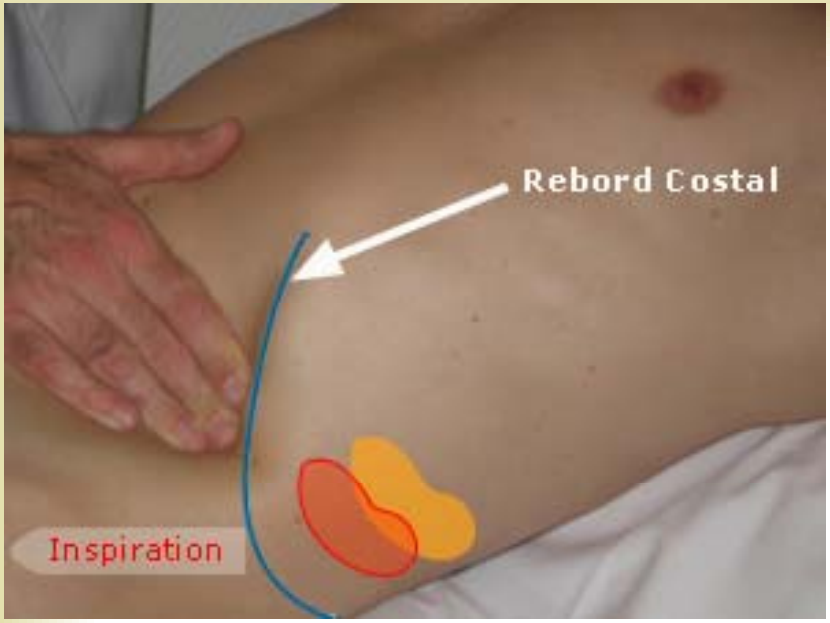


- **Nerfs spléniques:**

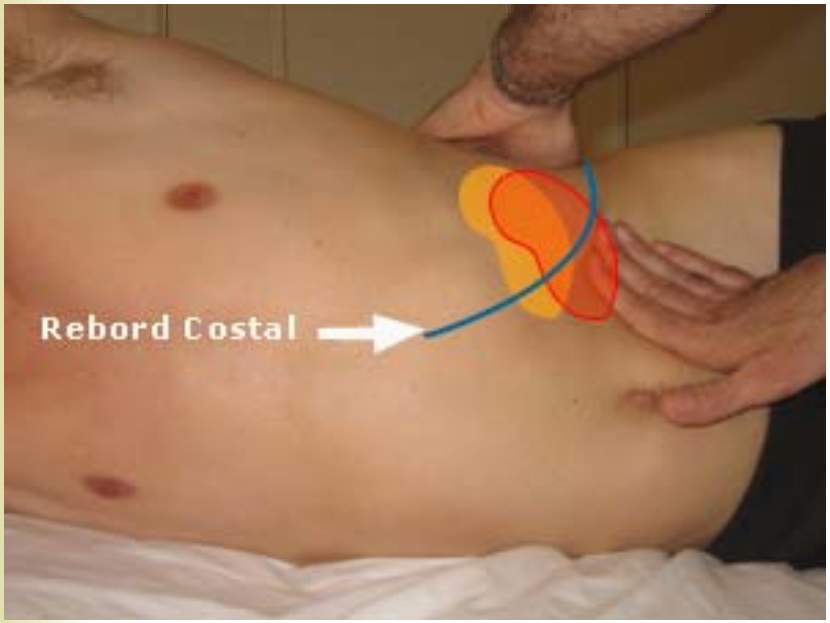
  viennent du

  plexus cœliaque





Palpation d'une rate normale



Palpation d'une splénomégalie

Système porte



Dr. A. ABDALLAH
Dr. C. SOUSSA
Laboratoire d'Anatomie Médico-Chirurgicale
Faculté de Médecine – Annaba
Email: abourahaf_dz@yahoo.fr