57163 ⇧ DATALINE.. 57163 ⇧ DATALINE.. 57163 ⇧ DATALINE.. 57163 ⇧ DATALINE.. 57163 ⇧ DATA

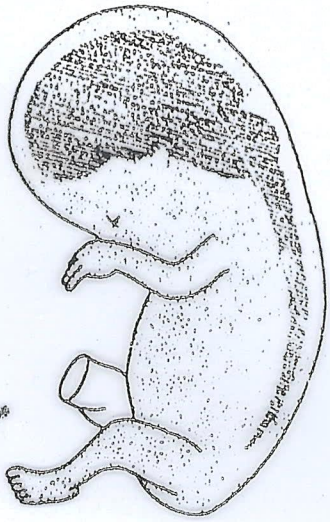


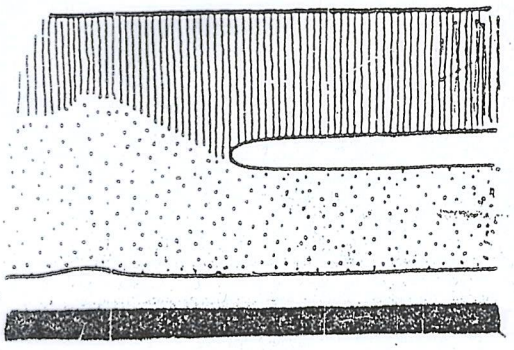
William J. Larsen, Ph. D.
1942 — 2000
Chercheur en biologie du développement et enseignant par excellence,
auteur d'*Embryologie humaine* et d'*Anatomie humaine* (sous presse),
amoureux du Sud-Ouest, humoriste et narrateur par excellence,
fameux cuisinier, penseur avisé, personnalité fascinante
et généreuse — un homme vraiment unique et exceptionnel.

Children's Hospital and University of Cincinati College of Medicine, Cincinnati, Ohio . USA

ECTOBLASTE

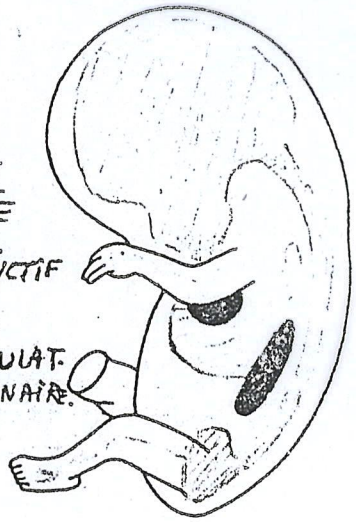
- TISSU NERVEUX
- EPIDERME





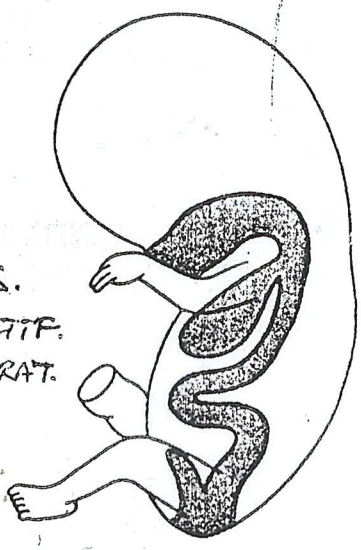
MESOBLASTE

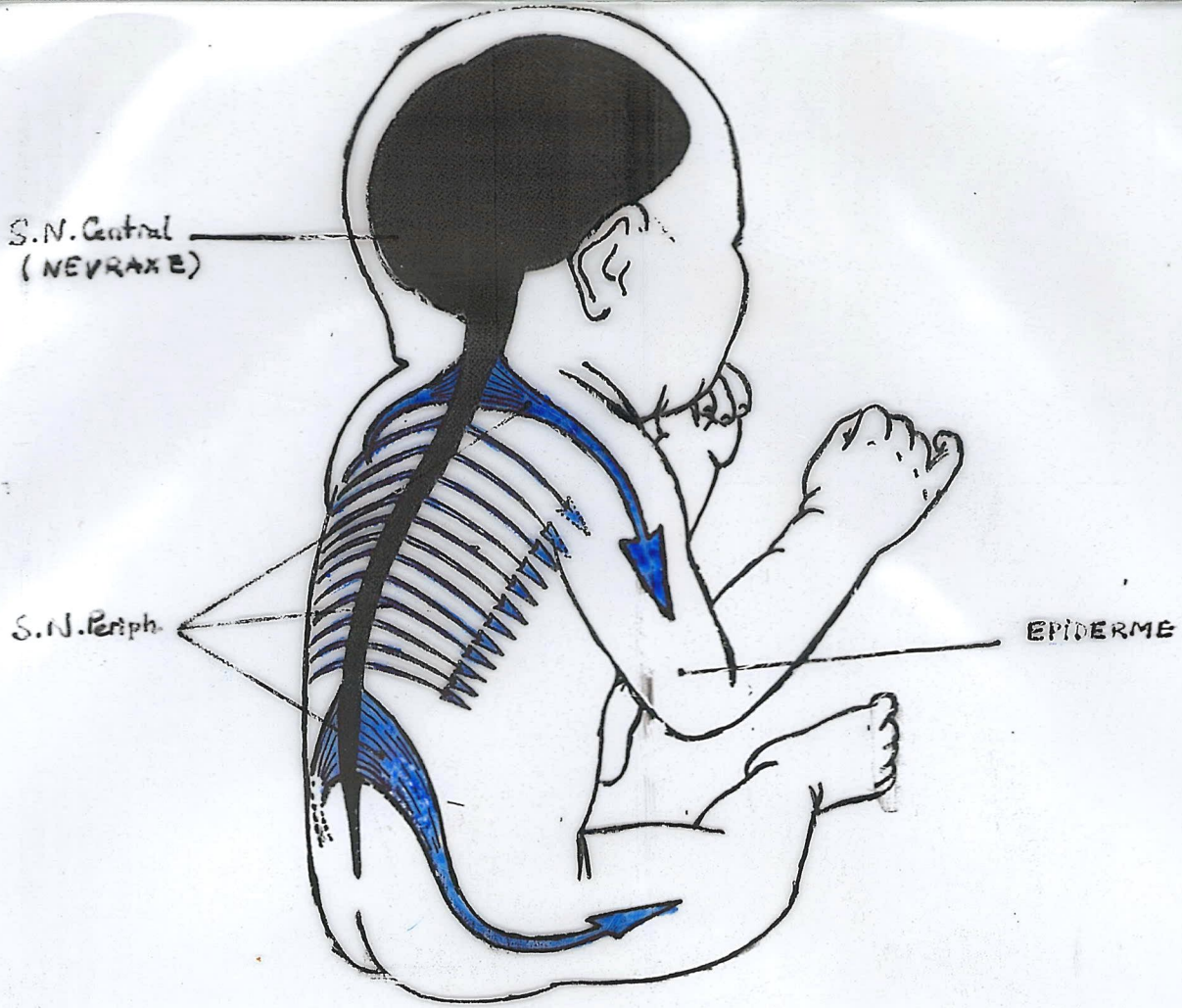
- SQUELETTE
- MUSCLES
- T. CONJONCTIF
- APP. CIRCULAT.
- APP. URINAIRE.

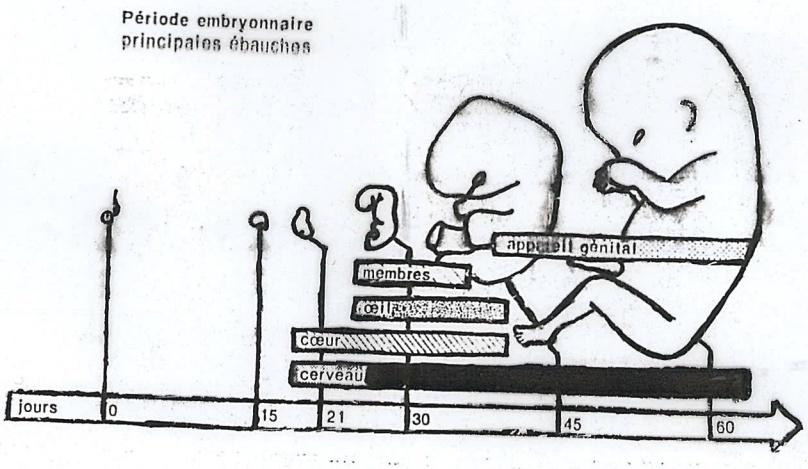


ENTOBLASTE

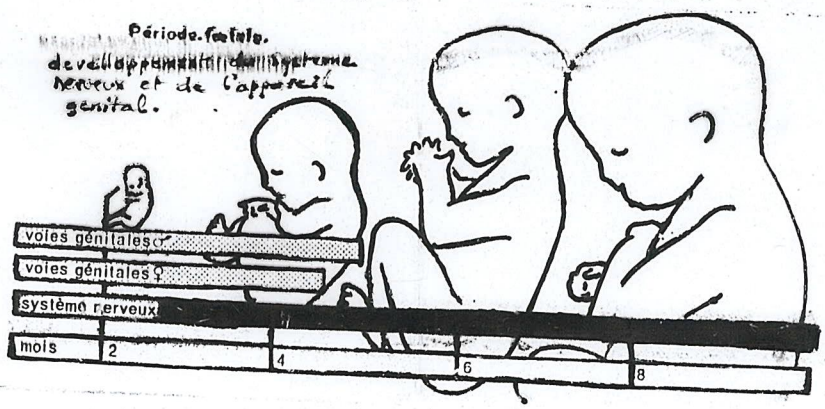
- GLANDES DIGESTIVES.
- EPITHELIUM DIGESTIF.
- EPITHELIUM RESPIRAT.



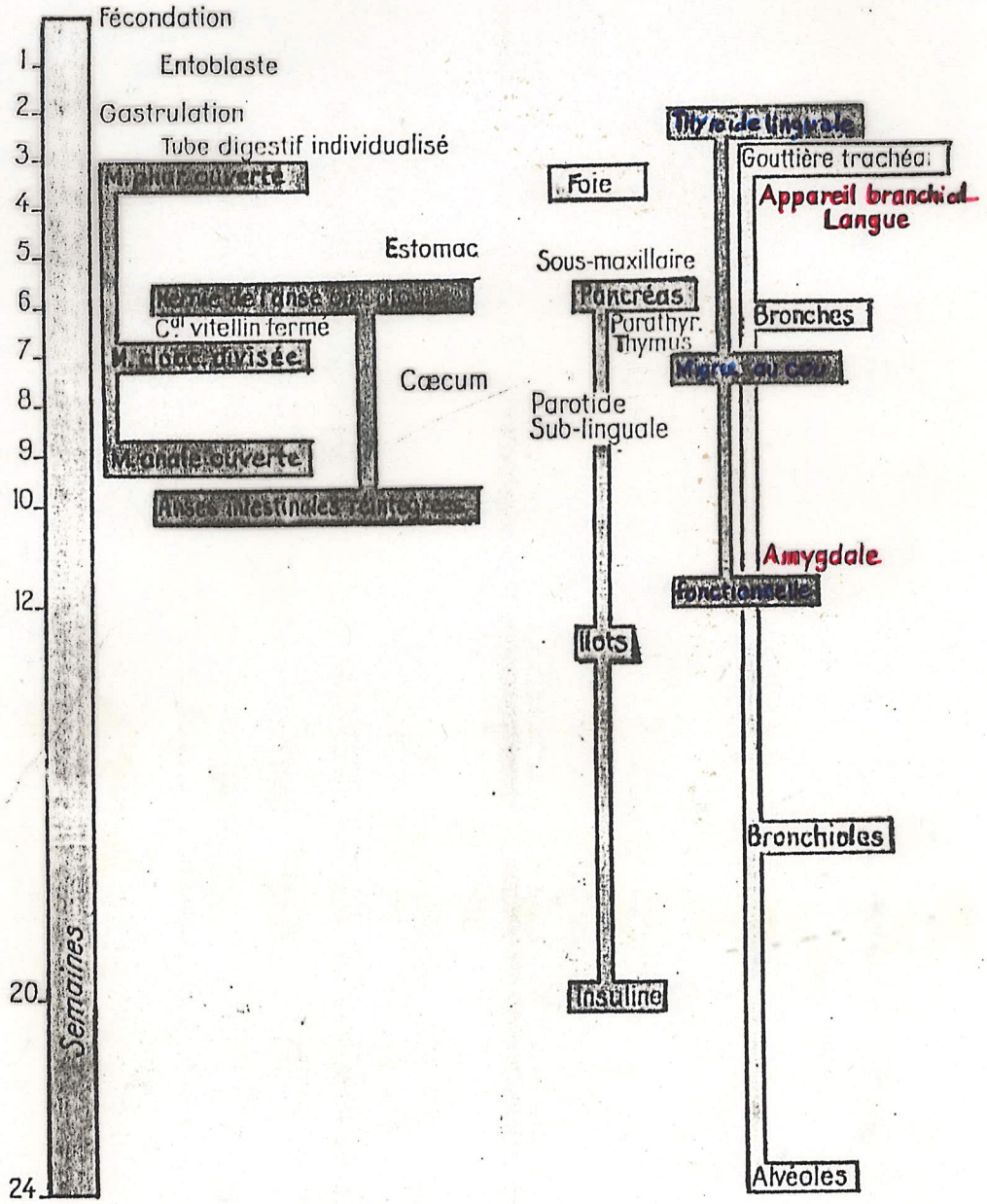




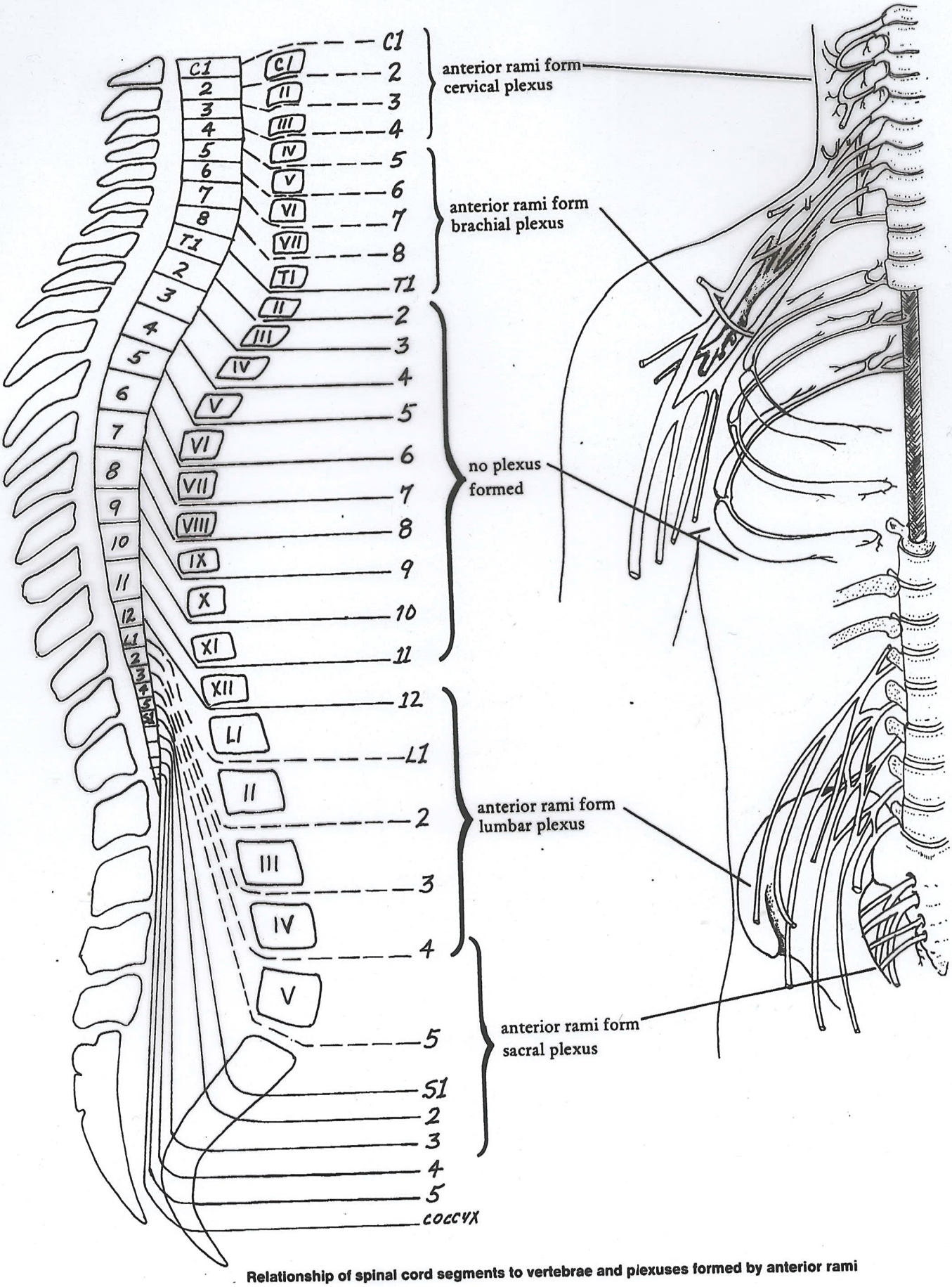
(d'après HAEGEL 1974)



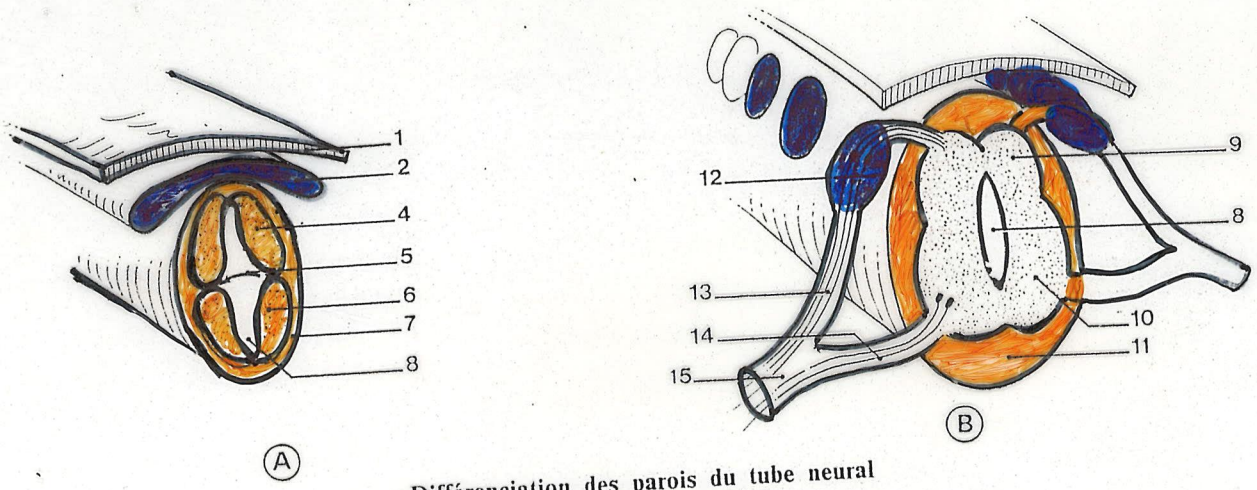
EMBRYOLOGIE - Principales étapes du développement.



DATALINE 57163 ⇧ DATALINE 57163 ⇧ DATALINE 57163 ⇧ DATALINE 57163 ⇧ DATALINE 57163

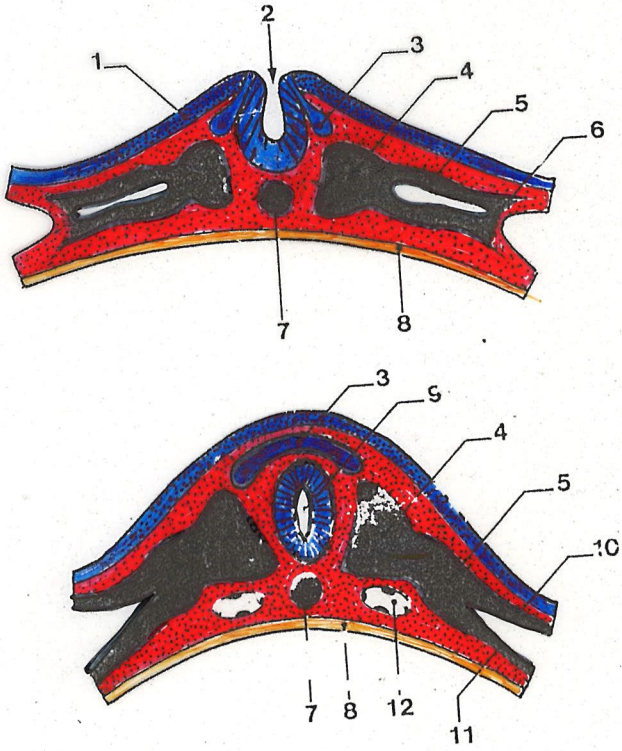


Relationship of spinal cord segments to vertebrae and plexuses formed by anterior rami



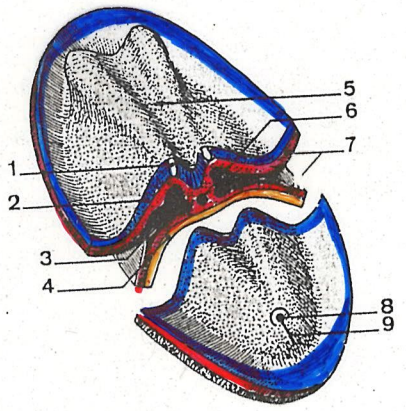
Différenciation des parois du tube neural
A : à 23 j ; B : à 25 j.

1 - ectoderme
2 - crête neurale
3 - sillon neural
4 - couche palliale
5 - sillon limitant
6 - couche épendymaire
7 - couche marginale
8 - canal neural
9 - lame dorsale
10 - lame ventrale
11 - substance blanche
12 - ganglion spinal
13 - racine dorsale
14 - n. spinal
15 - racine ventrale



Formation du canal neural
(coupe transversale de la plaque neurale)

1 - ectoderme
2 - sillon neural
3 - crête neurale
4 - mésoderme para-axial
5 - neuroderme intermédiaire
6 - mésoderme latéral
7 - notochorde
8 - endoderme
9 - canal neural
10 - mésoderme somatique
11 - mésoderme splanchnique
12 - aorte primitive

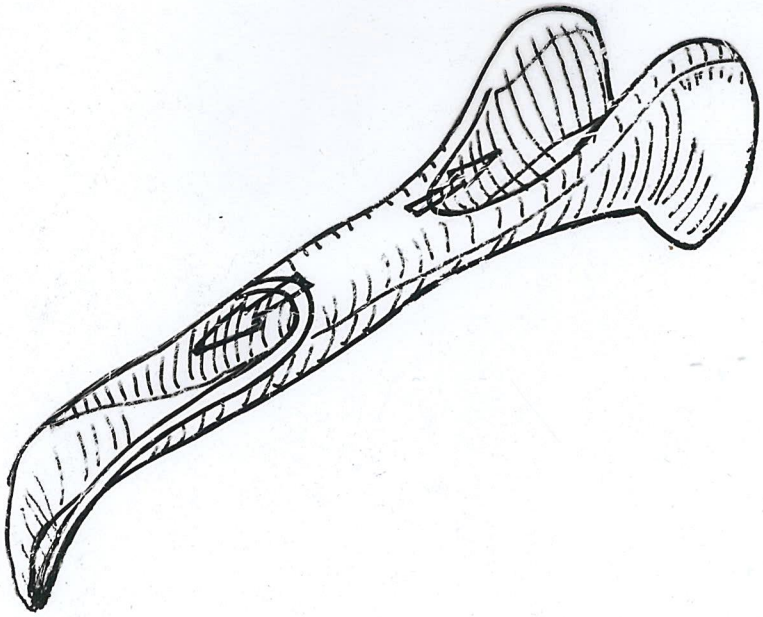


Disque embryonnaire à la fin de la 3e semaine
(coupe transversale)

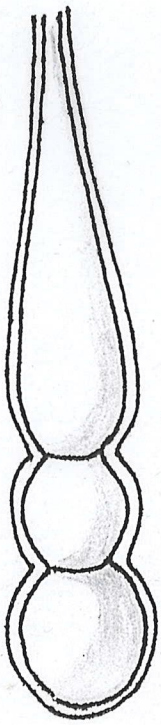
1 - crête neurale
2 - ectoblaste
3 - mésoblaste intra-embryonnaire
4 - endoblaste
5 - sillon neural
6 - notochorde
7 - mésoblaste extra-embryonnaire
8 - nœud primitif
9 - ligne primitive

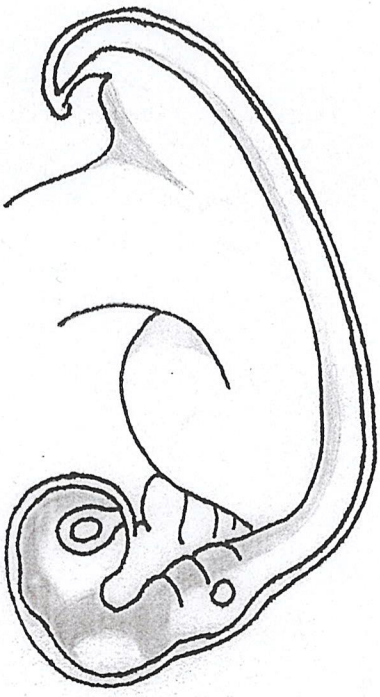
EMB. HUM.
(25ª J.)



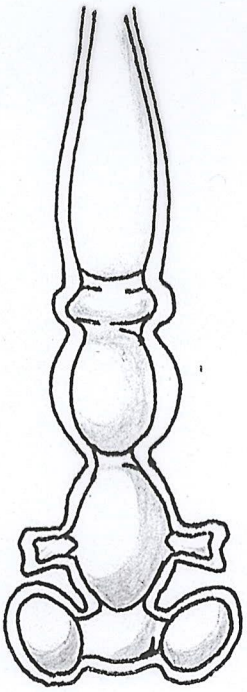


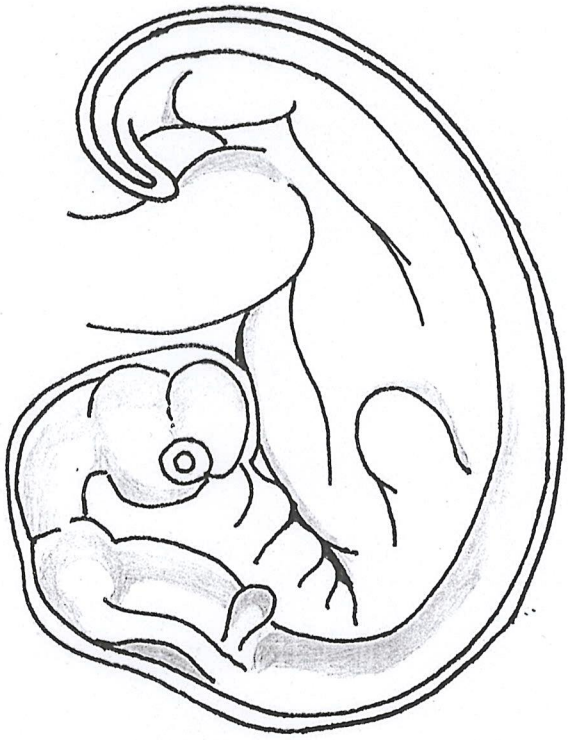
⇧ DATALINE.. 57163 ⇧ DATALINE.. 57163 ⇧ DATALINE.. 57163 ⇧ DATALINE.. 57163 ⇧ DATALINE.. 571



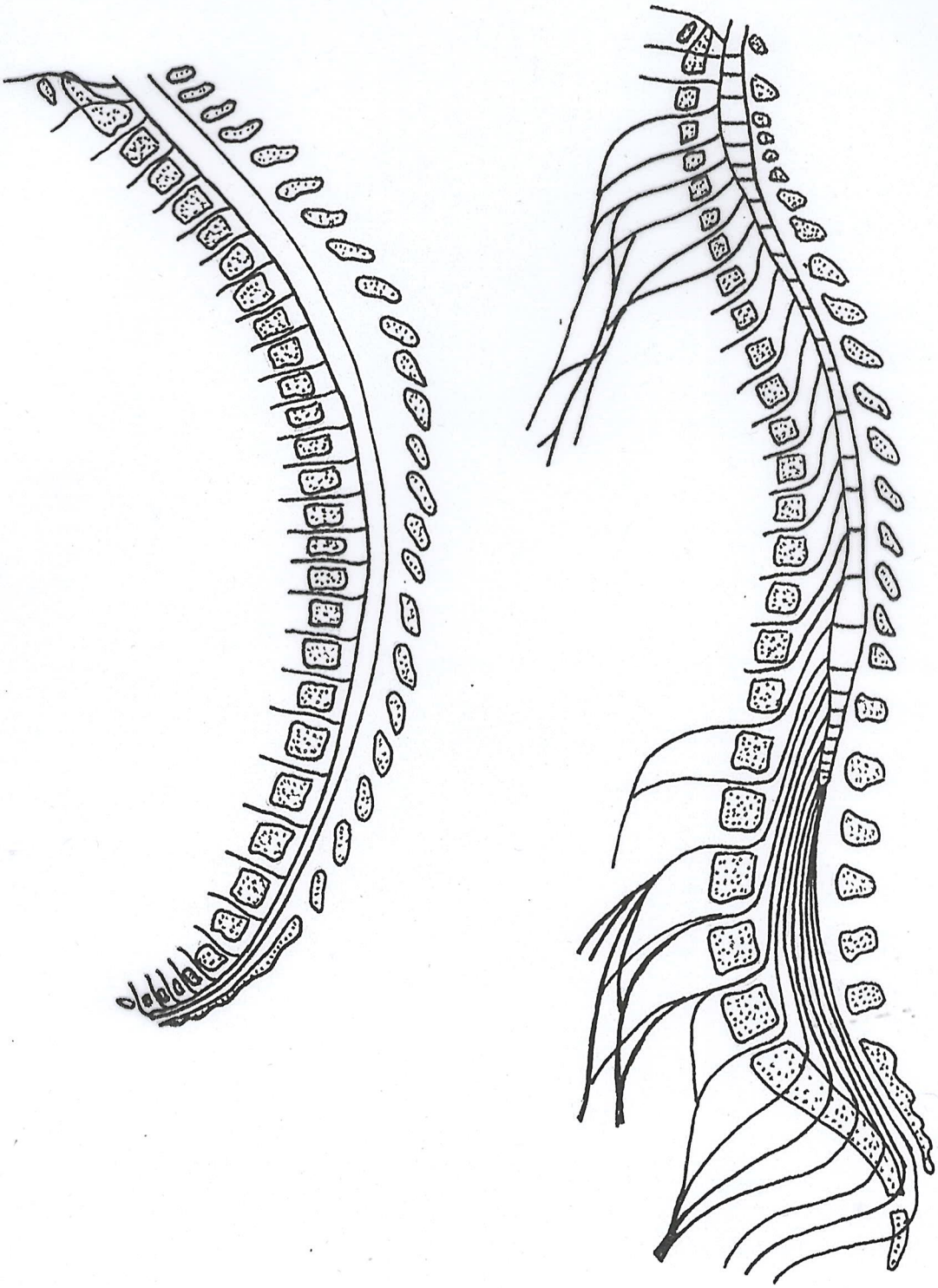


DATALINE 57163 ⇧ DATALINE 57163 ⇧ DATALINE 57163 ⇧ DATALINE 57163 ⇧ DATALINE 57163

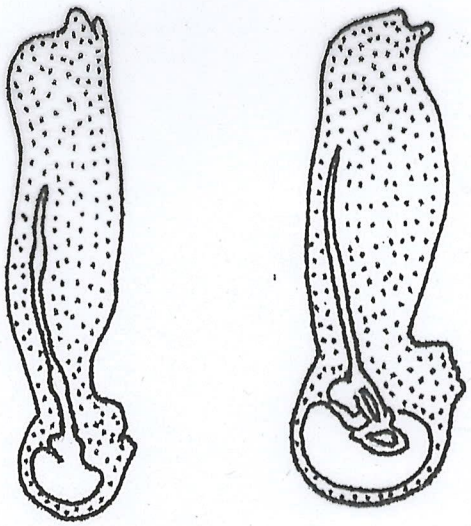


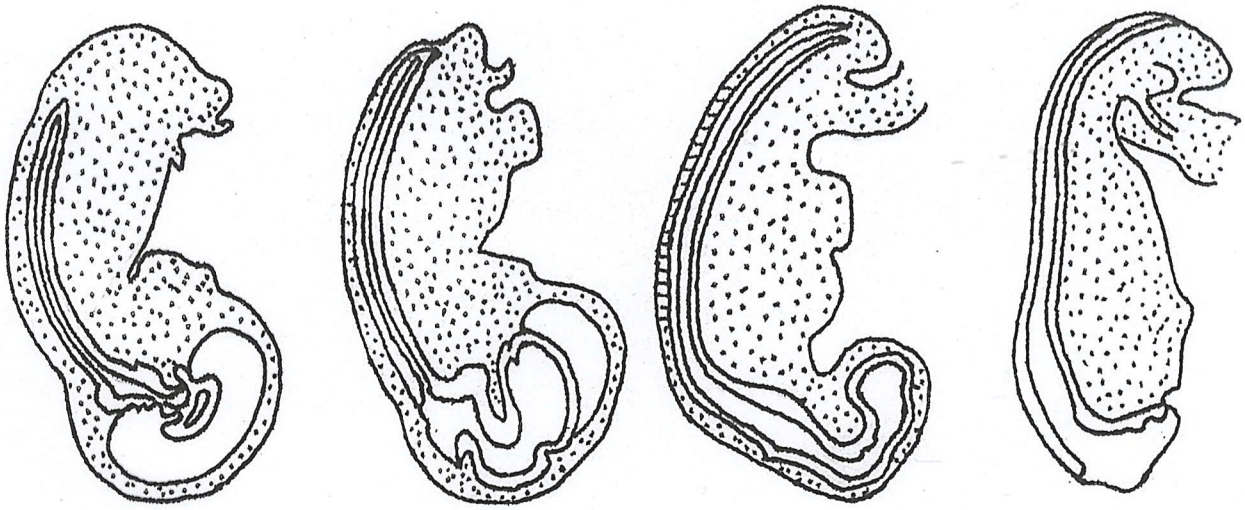


57163 ⇧ DATALINE.. 57163 ⇧ DATALINE.. 57163 ⇧ DATALINE.. 57163 ⇧ DATALINE.. 57163 ⇧ DATALI

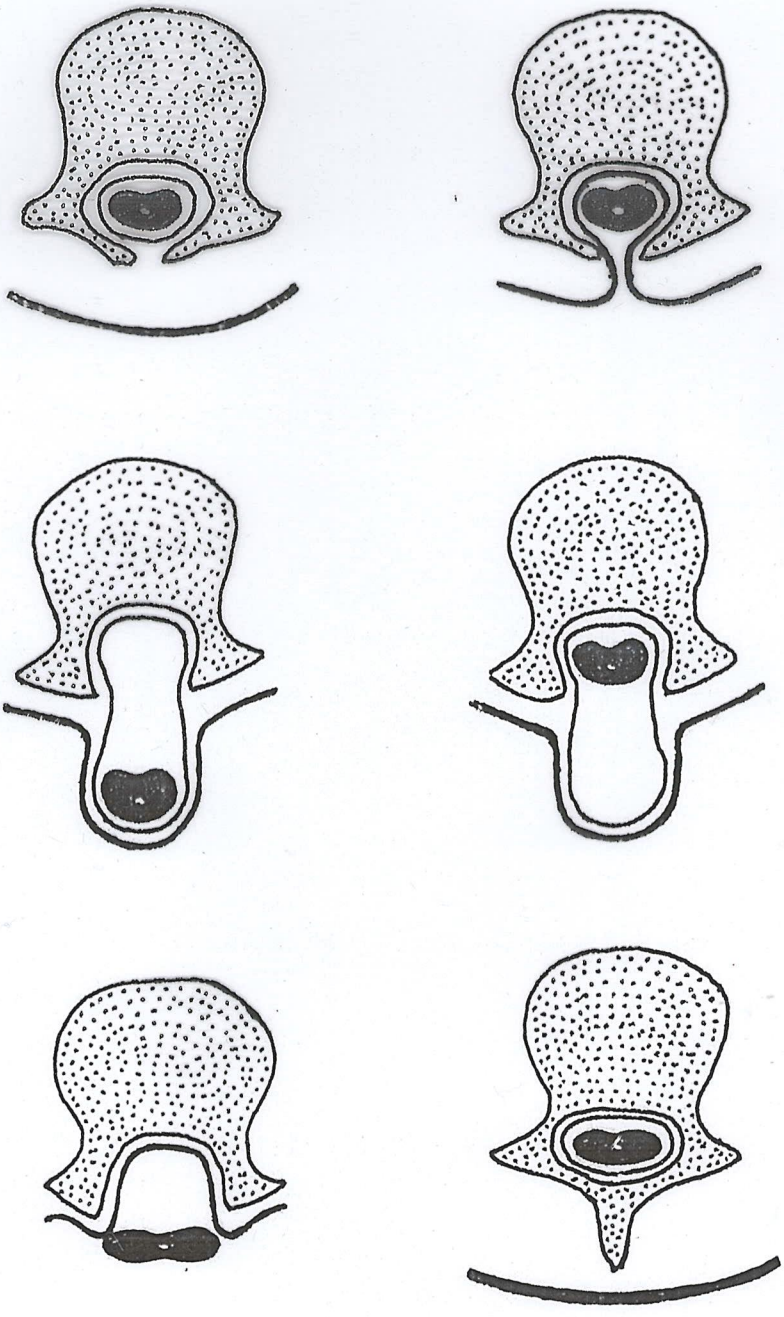


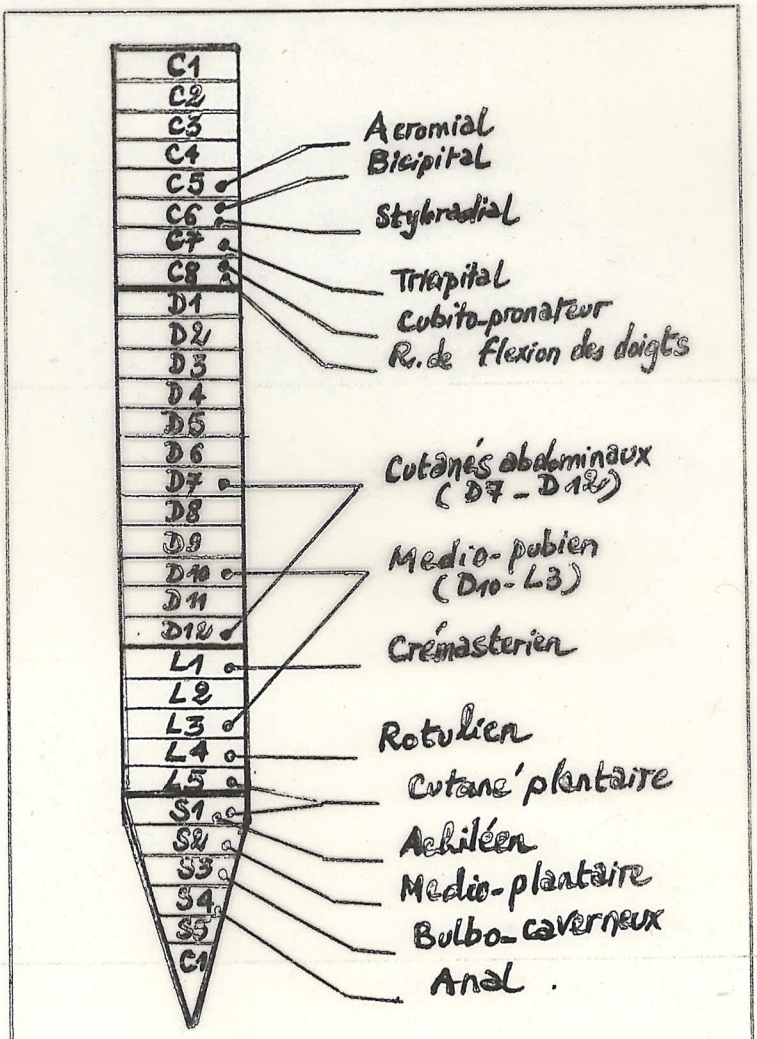
ALINE.. 57163 ⇧ DATALINE.. 57163 ⇧ DATALINE.. 57163 ⇧ DATALINE.. 57163 ⇧ DATALINE.. 57163 ⇧





63 ⇧ DATALINE.. 57163 ⇧ DATALINE.. 57163 ⇧ DATALINE.. 57163 ⇧ DATALINE.. 57163 ⇧ DATALINE..





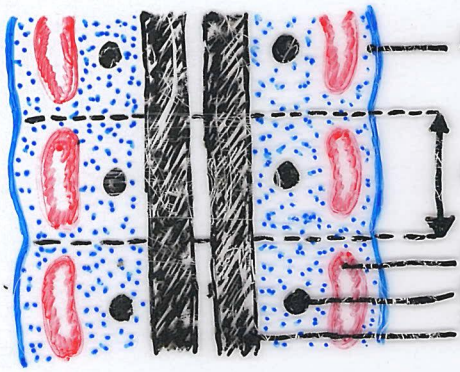
Métamerisation des principaux réflexes médullaires.

3 ⇧ DATALINE 57163 ⇧ DATALINE 57163 ⇧ DATALINE 57163 ⇧ DATALINE 57163 ⇧ DATALINE 5

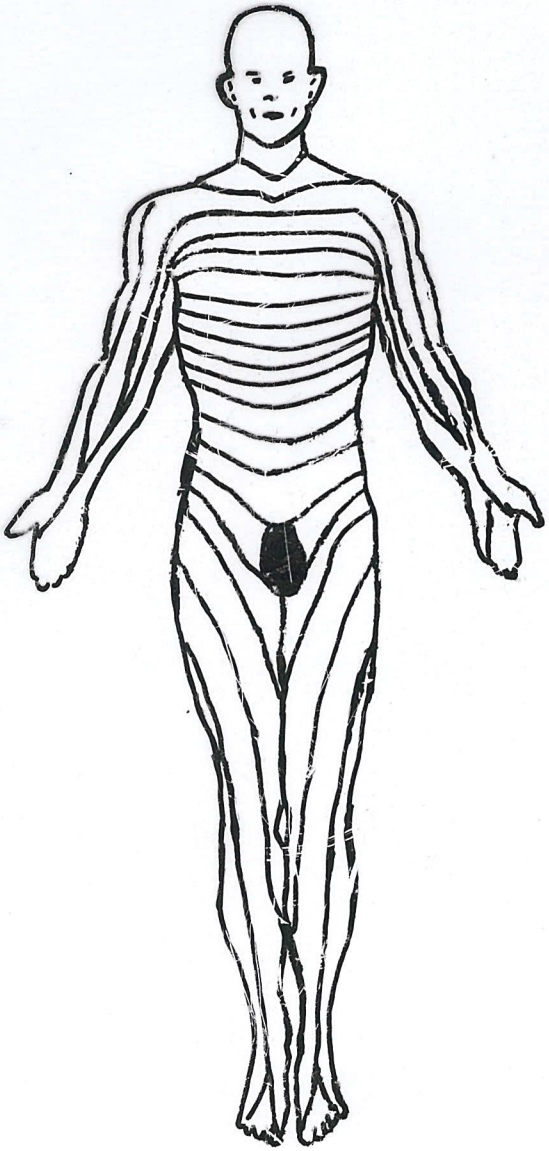
Spinal nerve plexuses

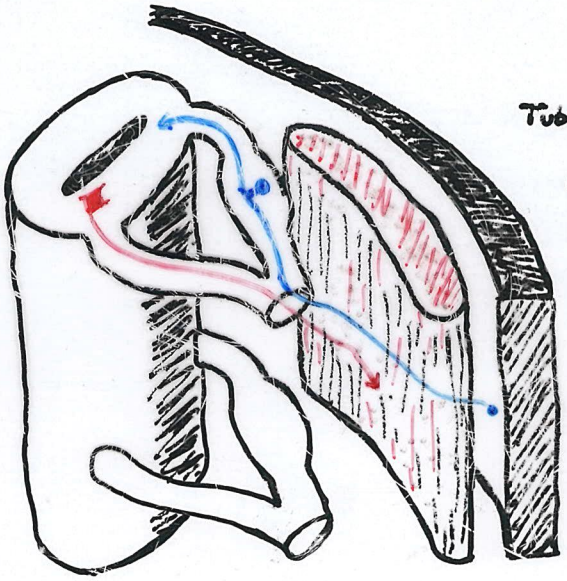
Name of Plexus	Spinal Nerves Involved		Main Nerves Derived From Plexus	
	Cat	Man	Cat	Man
Cervical	$C_1C_2C_3C_4$ (C_5)	$C_1C_2C_3C_4$	1. Nerves to certain head and neck regions 2. PHRENIC C_5C_6	1. Lesser occipital C_2C_3 2. Anterior cervical cutaneous C_2C_3 3. PHRENIC $C_3C_4C_5$
Brachial	(C_5)C_6C_7 C_8T_1	$C_5C_6C_7C_8$ T_1	1. AXILLARY C_7 2. RADIAL $C_7C_8(T_1)$ 3. MUSCULO-CUTANEOUS C_6C_7 4. MEDIAN $C_7C_8(T_1)$ 5. ULNAR T_1	1. Axillary $C_4C_5C_6$ 2. RADIAL C_5–T_1 3. Musculocutaneous C_5C_7 4. MEDIAN C_6–T_1 5. ULNAR C_7–T_1
Lumbar	$L_4L_5L_6L_7$	(T_{12})L_1 $L_2L_3L_4$	1. FEMORAL L_5L_6 a. SAPHENOUS 2. Obturator L_6L_7 3. Lateral femoral cutaneous L_4L_5	1. Obturator L_2–L_4 2. FEMORAL L_1–L_4 a. SAPHENOUS 3. Lateral femoral cutaneous L_2L_3
Lumbosacral				
Sacral	L_6L_7S $S_1S_2S_3$	(L_4)L_5 $S_1S_2S_3$	1. SCIATIC (ischiatic) $L_6L_7S_1$ a. TIBIAL b. COMMON PERONEAL 1) Superficial 2) Deep	1. SCIATIC (ischiatic) L_4–S_3 a. TIBIAL L_4–S_3 b. COMMON PERONEAL L_4S_2

ORGANISATION METAMERIQUE



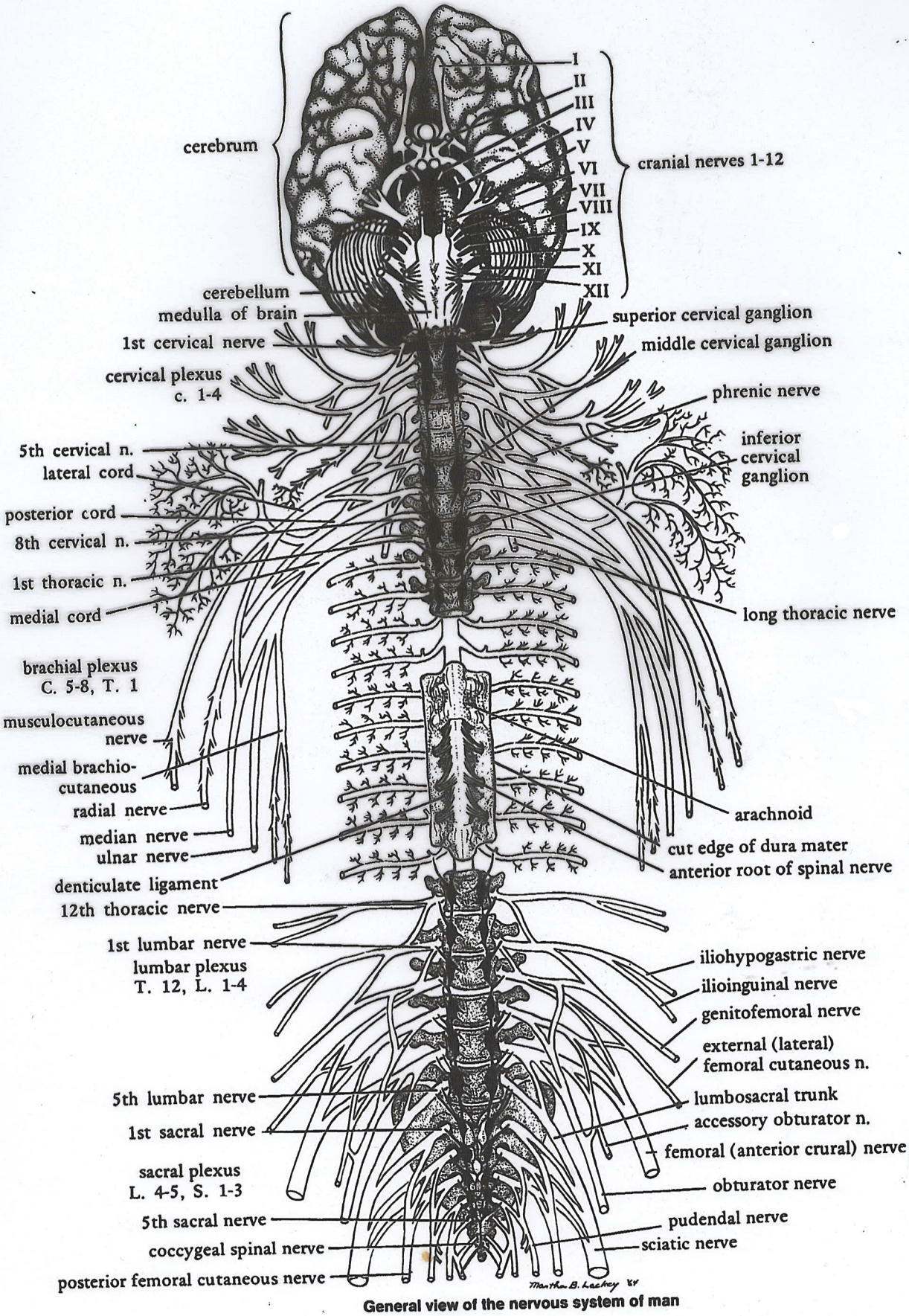
Le métamère anatomique





Le métamère fonctionnel

7163 ⇧ DATALINE 57163 ⇧ DATALINE 57163 ⇧ DATALINE 57163 ⇧ DATALINE 57163 ⇧ DATALIN



General view of the nervous system of man