Compound Class II Cavity Preparation for Resin Composite — Reference Pictures

Year 3 Preclinical Conservative Dentistry · Cairo University · Week 3 demonstration / Week 4 practical (teeth 36 & 16)



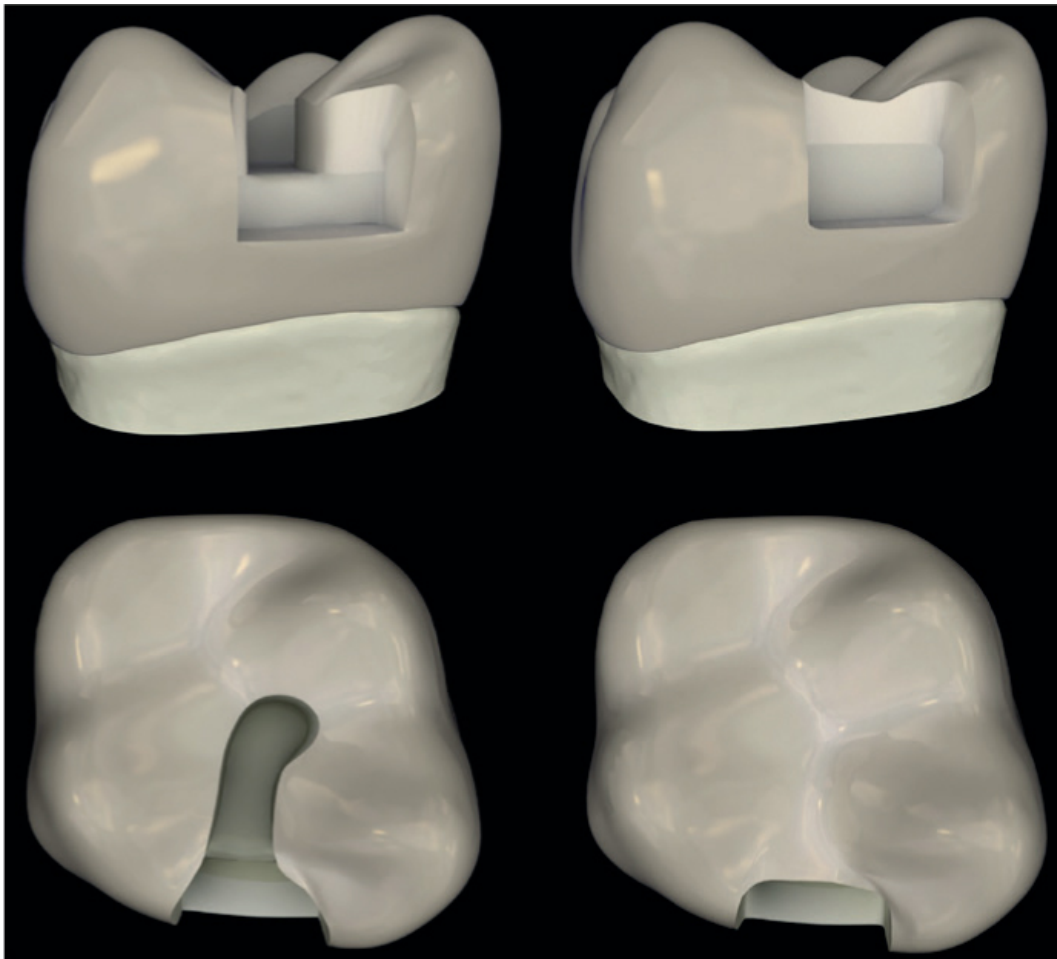

1. Class II for composite — proximal and occlusal views. Left: compound preparation (proximal box + occlusal extension following the central groove). Right: proximal box only (slot), when the occlusal surface is sound.



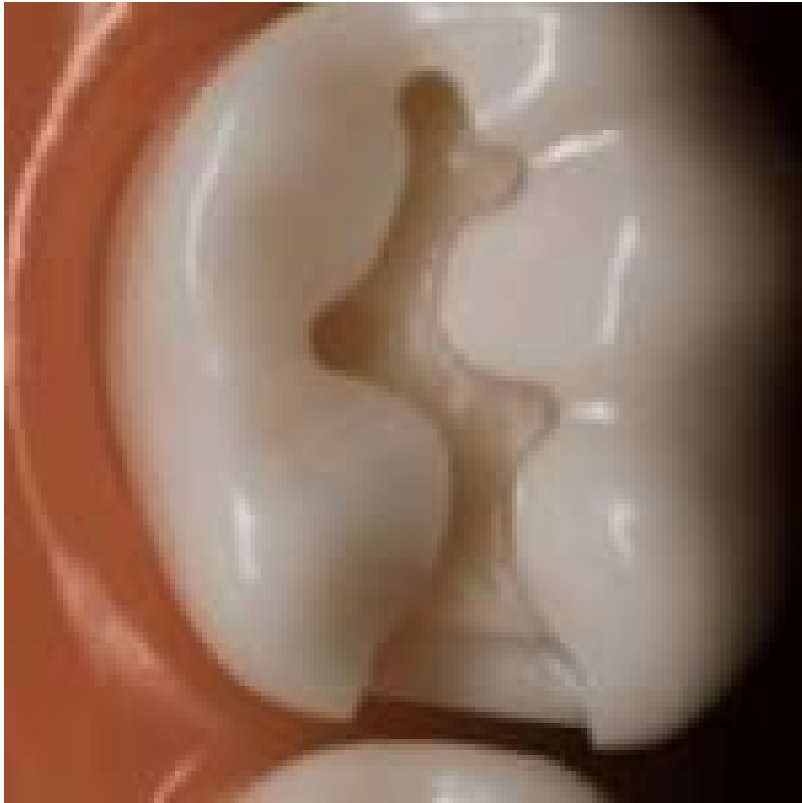

2. Occlusal outline on a typodont molar. Extension follows the central and buccal/lingual grooves with smooth curves; width not more than $\frac{1}{4}$ of the intercusp distance.



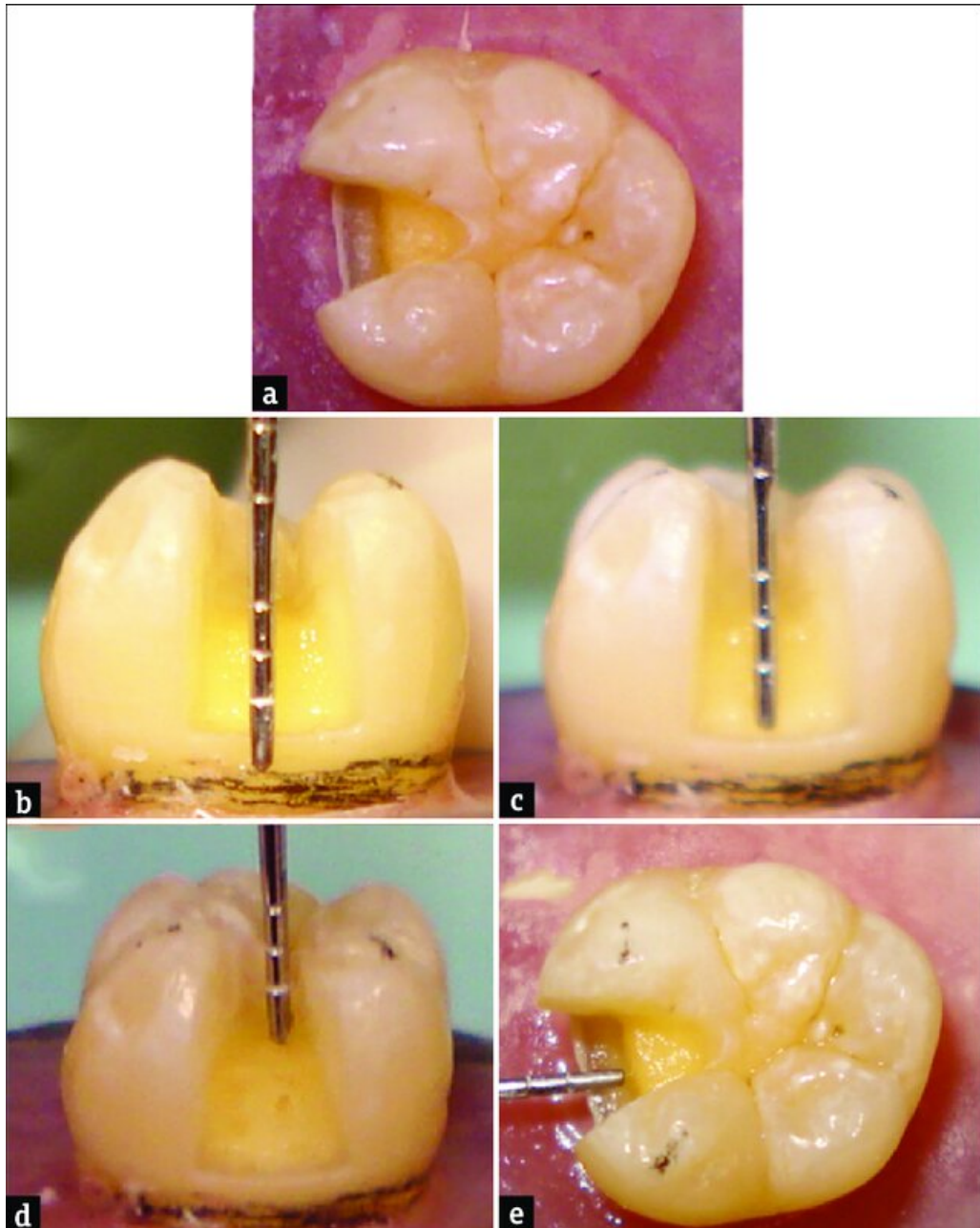

3. Checking the proximal box with a periodontal probe. (a) occlusal view of the box; (b–d) depth of the box and axial wall from the proximal side, probe parallel to the long axis; (e) gingival floor and axial wall clearance.



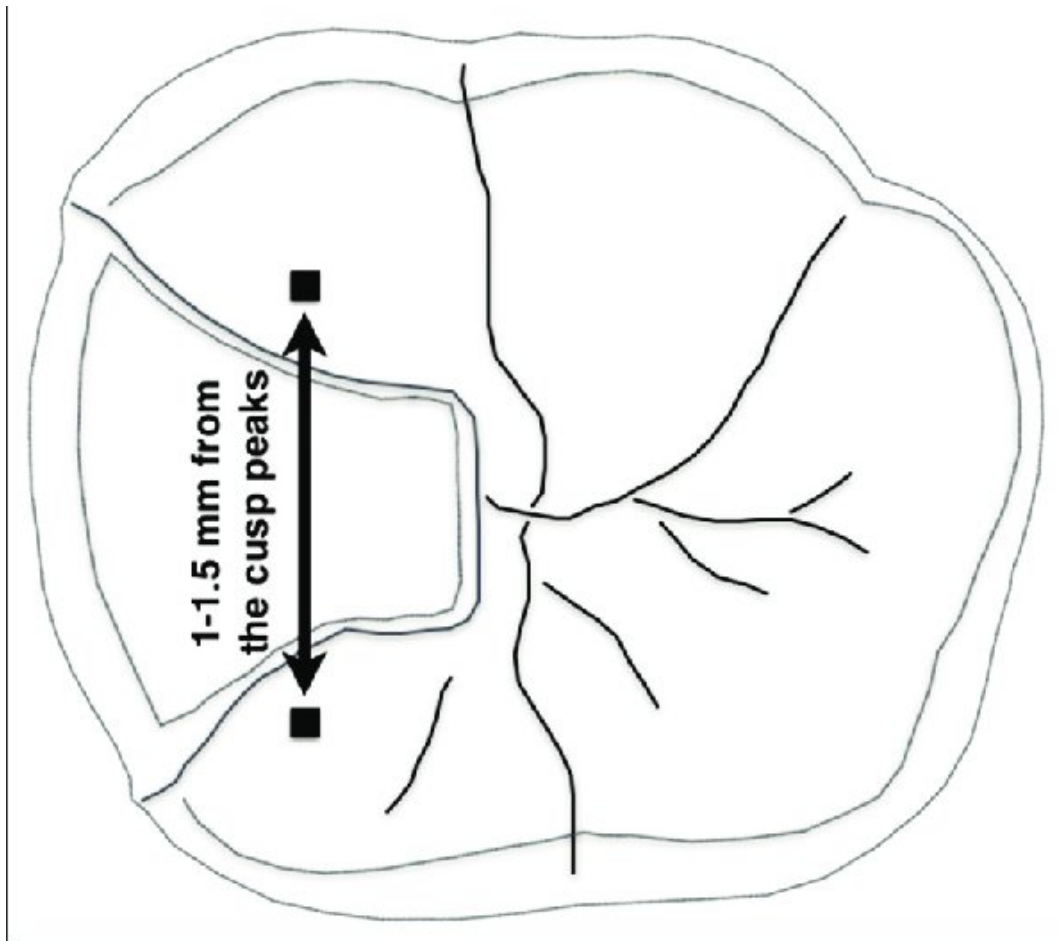

4. Bucco-lingual extent of the proximal box: the box walls end 1–1.5 mm from the cusp peaks.