



Ai Dent™

Upgrade to AI Dentistry

Analyzed X ray image

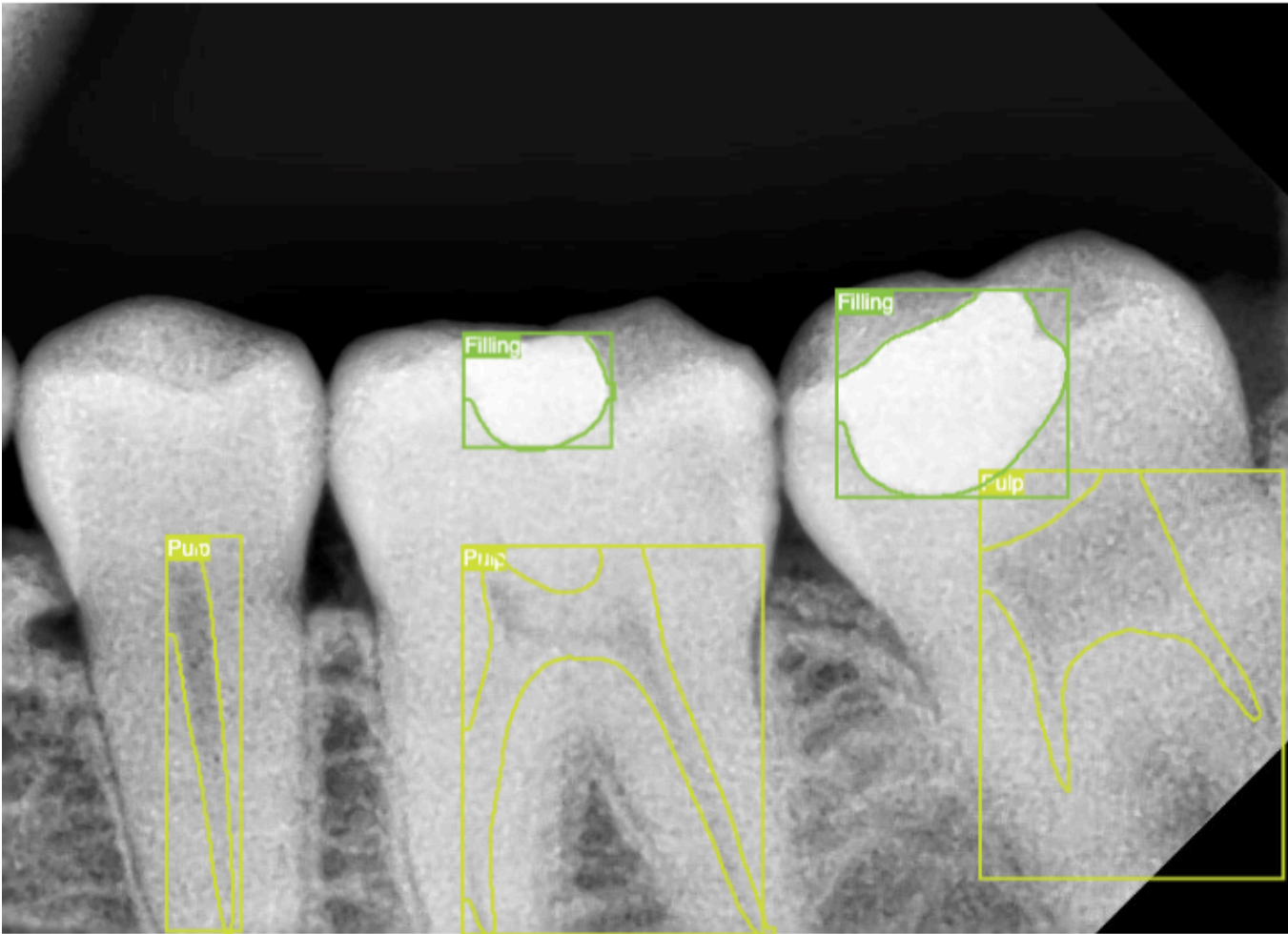

Filling

Dentist's Ai Dent™ email ID: c.jishnu@gmail.com

Region of Interest:

Date of X-Ray:

Findings	Interpretation	Treatment recommendation	Additional information	Video link
Filling	Caries approaching involving the pulp	NA	A filling is used to treat a small hole in a tooth.To repair a cavity,a dentist removes the decayed tooth tissue and then fills the space with a filling material.	<a href="https://youtu.be/DJY3JU_OEQM">https://youtu.be/DJY3JU_OEQM</a>
Filling 2	Caries approaching involving the pulp	NA	A filling is used to treat a small hole in a tooth.To repair a cavity,a dentist removes the decayed tooth tissue and then fills the space with a filling material.	<a href="https://youtu.be/DJY3JU_OEQM">https://youtu.be/DJY3JU_OEQM</a>

Comments:

Attending Dentist:

Signature:

Disclaimer:

*This report is generated by AI software and serves as a guide for dental professionals in interpreting radiographic findings of dental caries using the ICCMS staging system. It should be used in conjunction with clinical examination and patient history for accurate diagnosis and treatment planning*

*Clinical correlation is essential.*

