

PATIENT: MR. Kupusamy - M - 240602668

1: Pure tone audiometry - 07-06-2024 13:23 - User

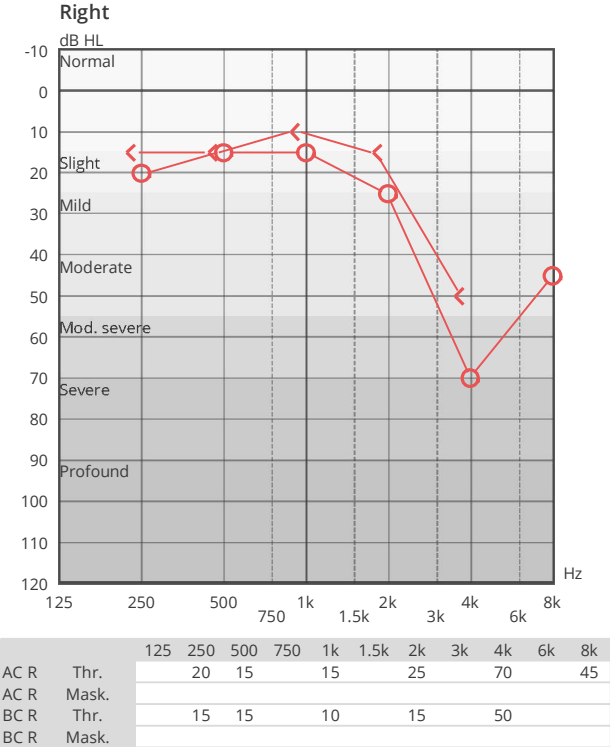

	R	L	BIL
AC	○	×	⊗
AC Mask.	△	□	△
UCL	U	U	
BC	<	>	
BC Mask.	[	]	
FF	◀	▶	↘
FF Mask.	S	S	S
FF Aided	A	A	A

Pure tones average		
	R	L
AC	18.3	55
BC	13.3	28.3
Freq. [Hz]: 500, 1k, 2k		

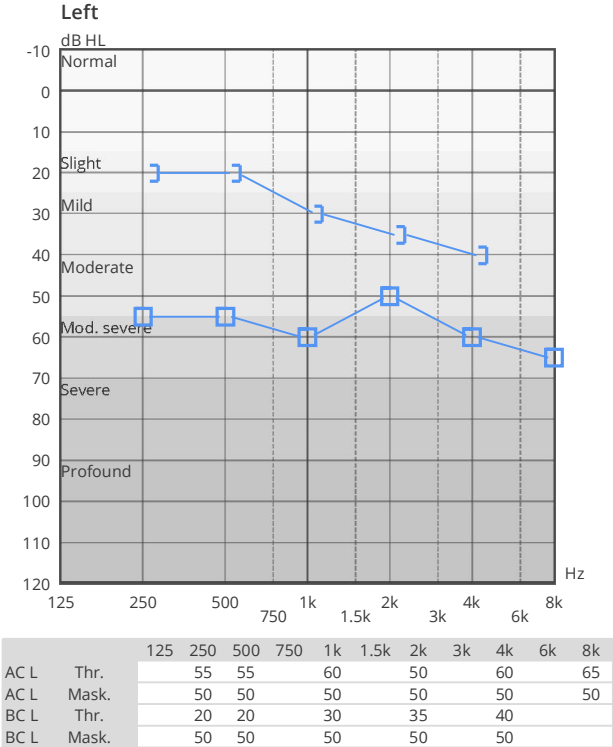

2: Session data - 07-06-2024 13:23 - User

GENERAL INFO      DIAGNOSIS

RIGHT EAR: Minimal High Frequency Solping Sensory Neural Hearing Loss,With Dip At 4KHZ.  
LEFT EAR: Moderate Mixed Hearing Loss.