case 9199: Found, Dice 0.68
(2.9 mL tumour)



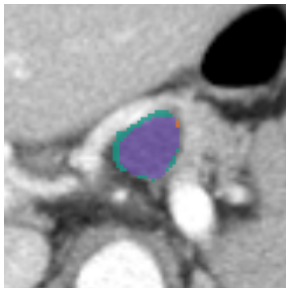

case 9010: Missed small tumour
(0.496 mL)



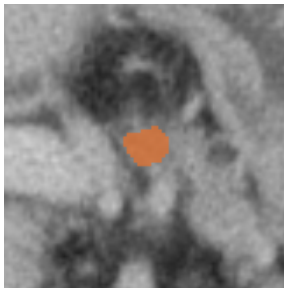

case 9487: False tumour, tumour-free
(0.35 mL predicted)



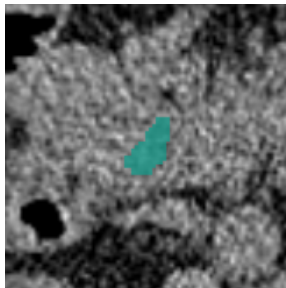

Grey: CT, abdomen window (L 40 / W 400 HU)



Agreement (TP)



Missed: under-segmented (FN)



Added: over-segmented (FP)