

JOINT INSPECTOR!



Your mission: Identify and classify key human joints. Can you name the type, sub-type, and movement allowed?



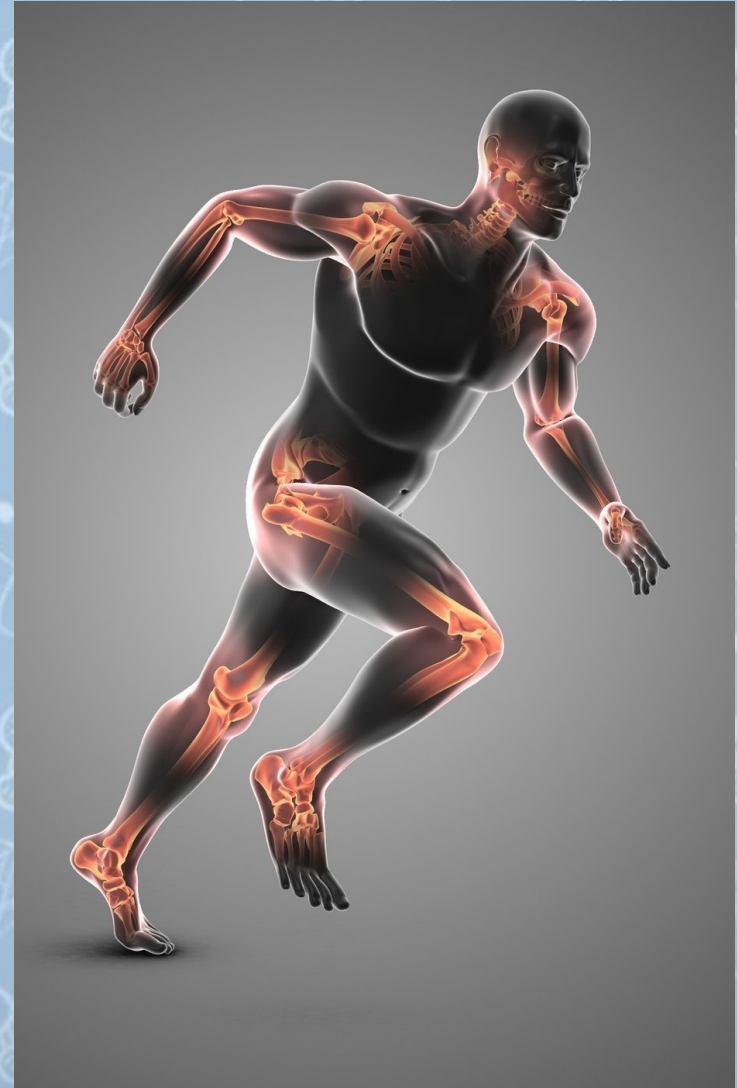

REVIEW: TYPES OF JOINTS



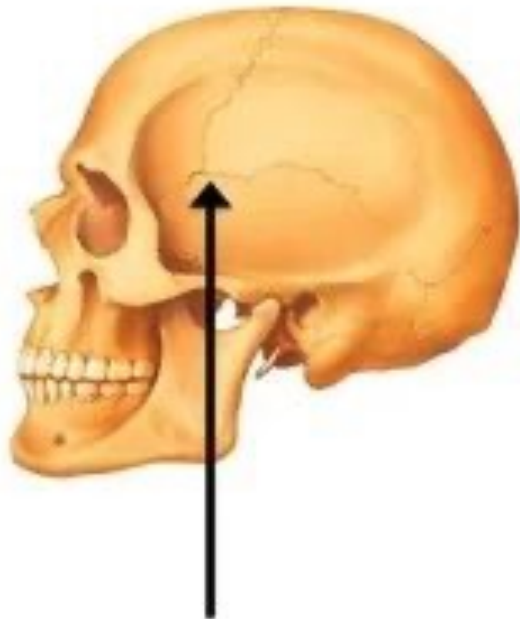

Fibrous joint

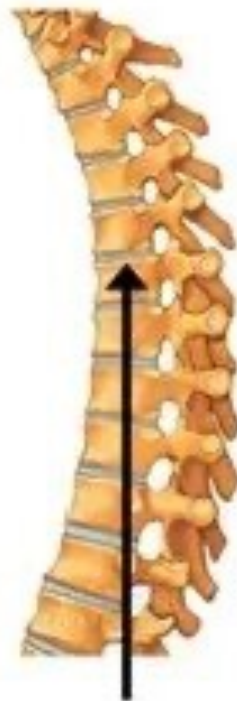

Cartilaginous joint



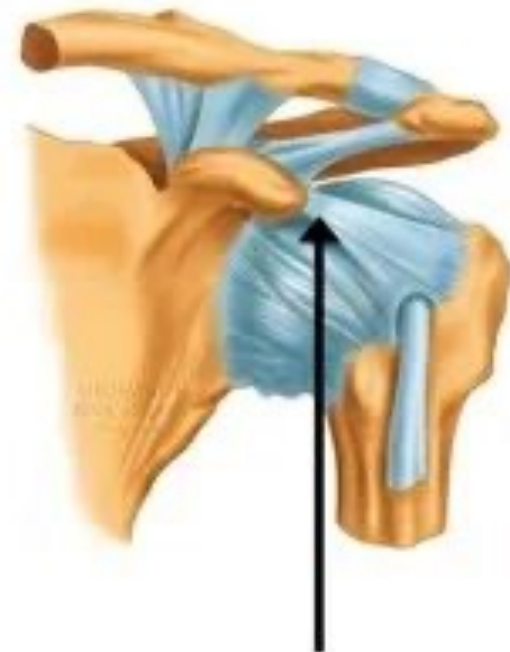

Synovial joint

REVIEW: TYPES OF MOVEMENTS



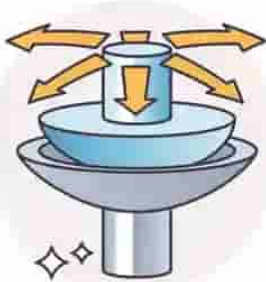

ELLIPSOID JOINT



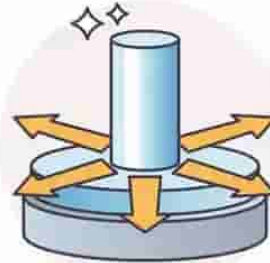

PLANE JOINT



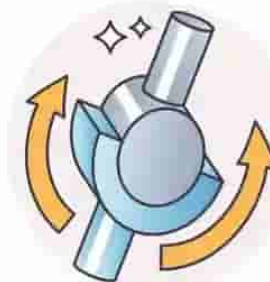

HINGE JOINT



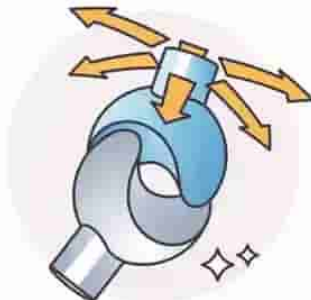

SADDLE JOINT



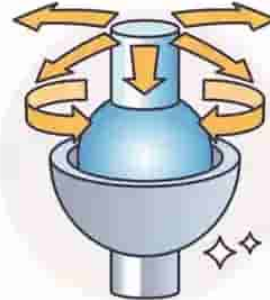

BALL AND SOCKET JOINT



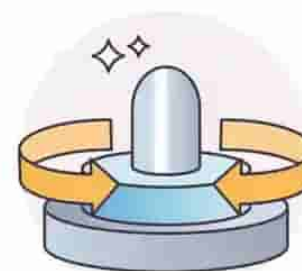

PIVOT JOINT

The Shoulder Joint

Q1. Main Type?

- A. Fibrous
- B. Cartilaginous
- ✓ C. Synovial

Q2. Sub-Type?

- A. Hinge
- ✓ B. Ball-and-Socket
- C. Pivot

Q3. Movement Allowed?

- A. Only forward/backward
- ✓ B. Circular in all directions
- C. No movement



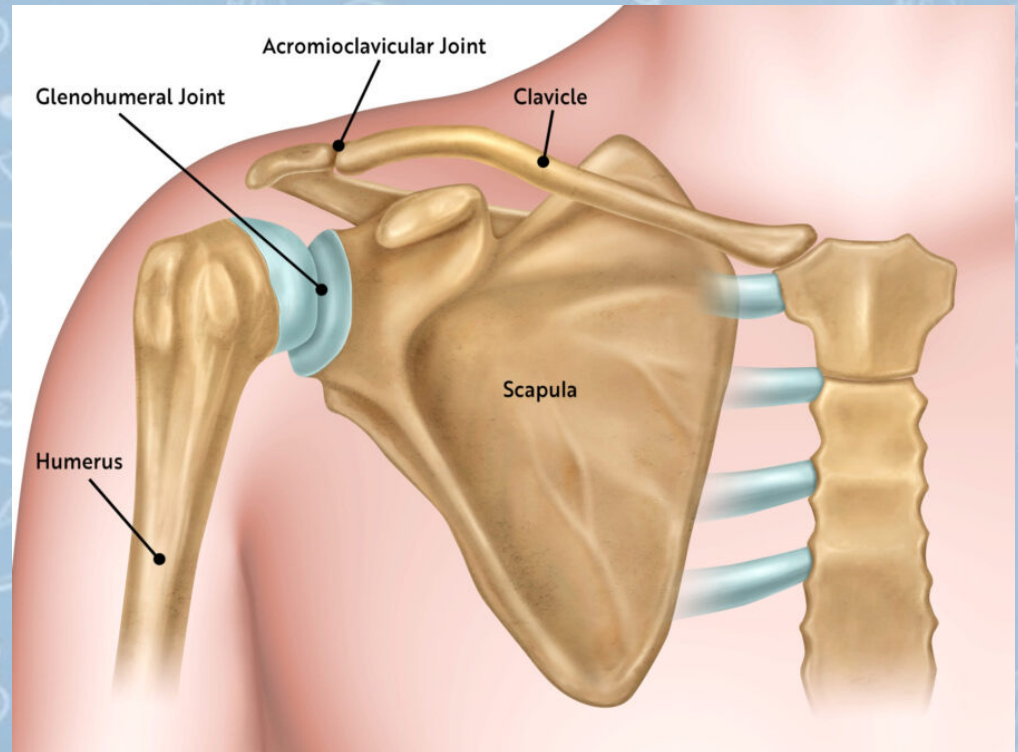

The Skull Joints



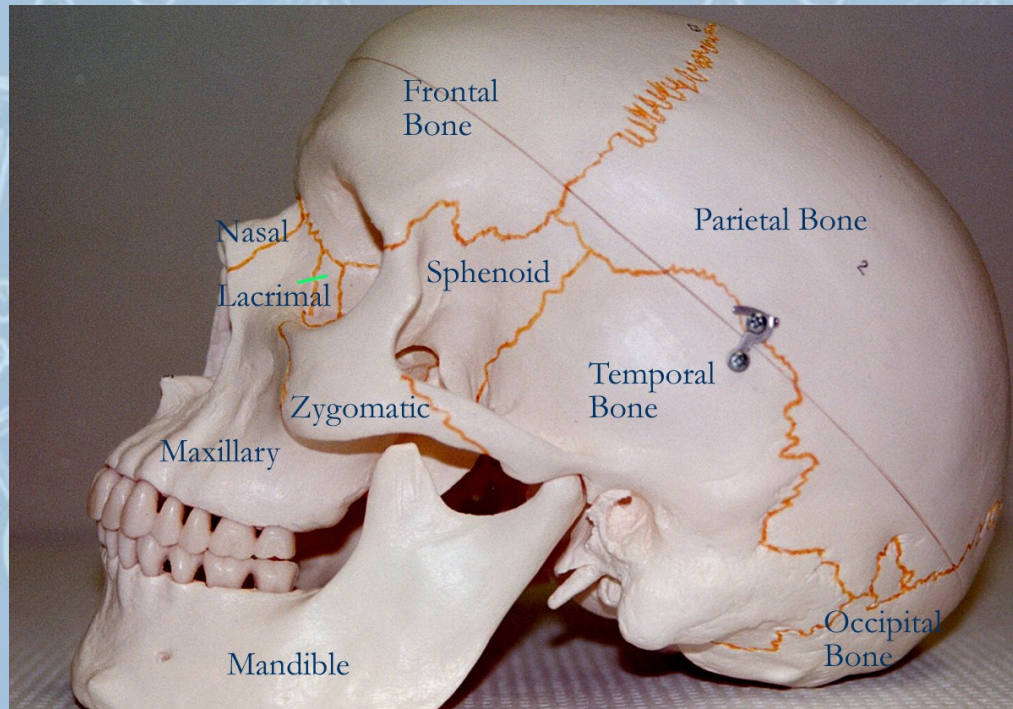

Q1. Main Type?

- ✓ A. Fibrous
- B. Cartilaginous
- C. Synovial

Q2. Sub-Type?

- ✓ A. Fixed (Suture)
- B. Hinge
- C. Saddle

Q3. Movement Allowed?

- ✓ A. No movement
- B. Slight movement
- C. Rotation

The Elbow Joint

Q1. Main Type?

- A. Fibrous
- B. Cartilaginous
- ✓ C. Synovial

Q2. Sub-Type?

- ✓ A. Hinge
- B. Pivot
- C. Ball-and-Socket

Q3. Movement Allowed?

- ✓ A. Forward/backward
- B. Rotation
- C. Slight bending only



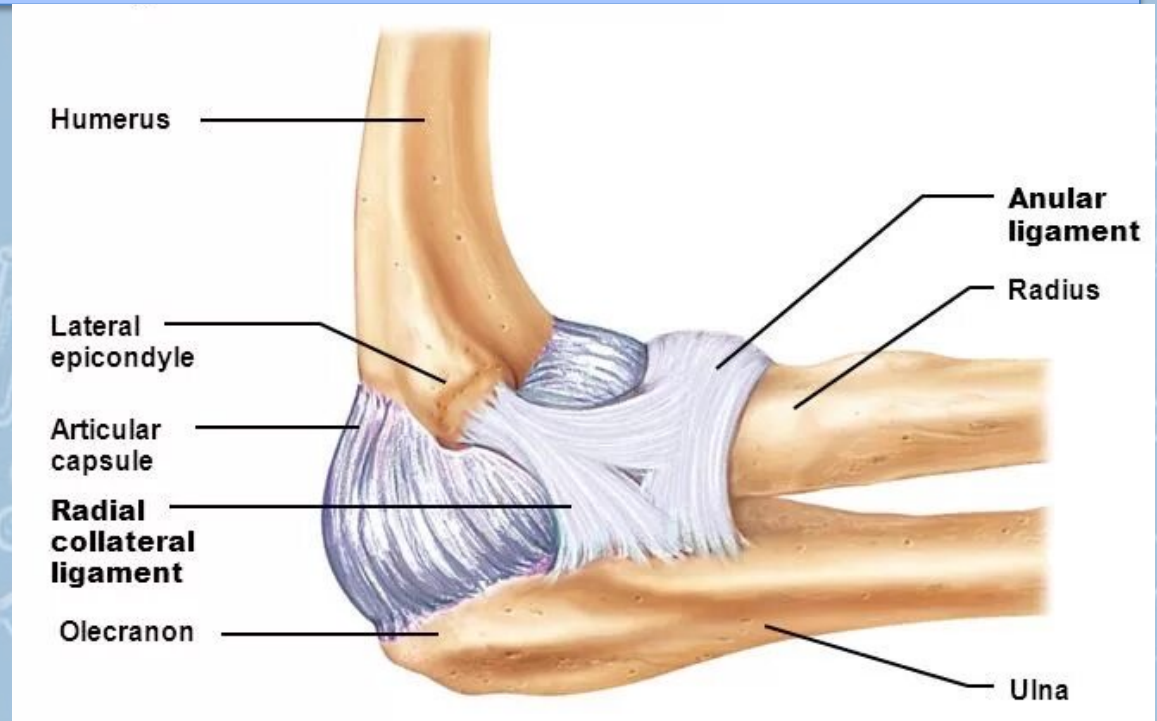

The Vertebrae (Spine)



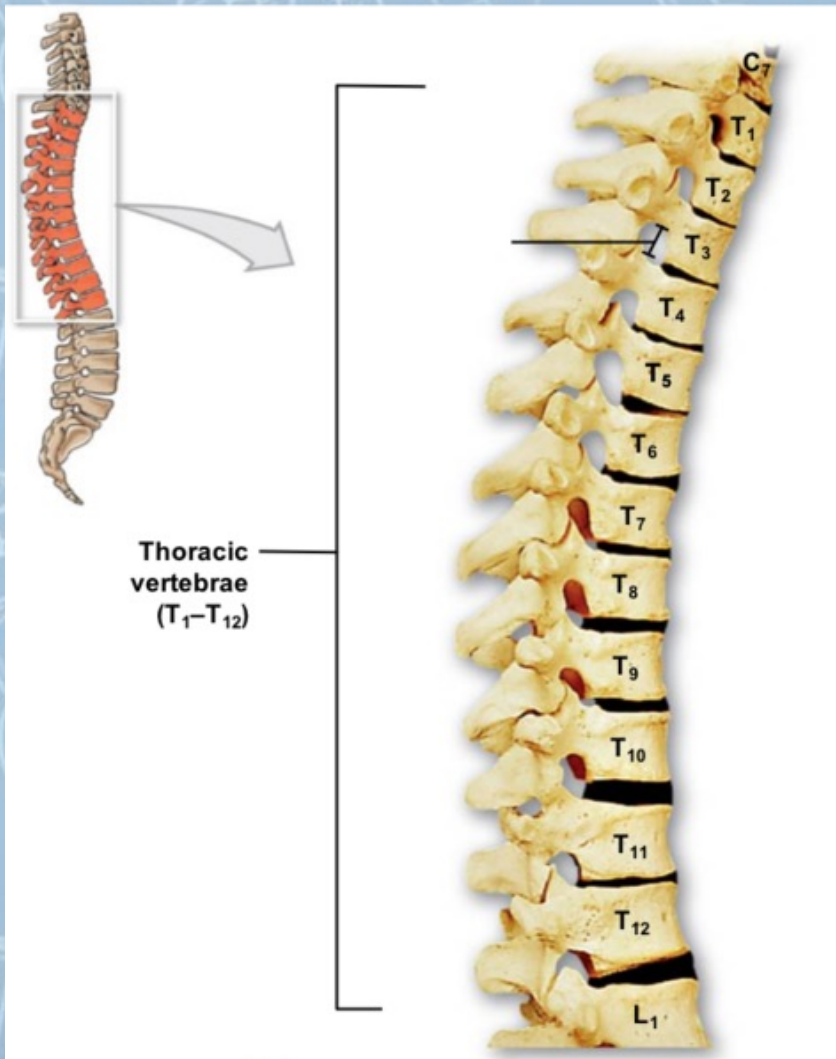

Q1. Main Type?

A. Fibrous

✓ B. Cartilaginous

C. Synovial

Q2. Sub-Type?

A. Pivot

✓ B. Slightly Movable (Amphiarthrosis)

C. Ball-and-Socket

Q3. Movement Allowed?

✓ A. Flexing/bending slightly

B. No movement

C. Full rotation

The Neck

Q1. Main Type?

A. Fibrous

B. Cartilaginous

✓ C. Synovial

Q2. Sub-Type?

✓ A. Pivot

B. Hinge

C. Ball-and-socket

Q3. Movement Allowed?

✓ A. Rotation

B. Back-and-forth

C. Circular



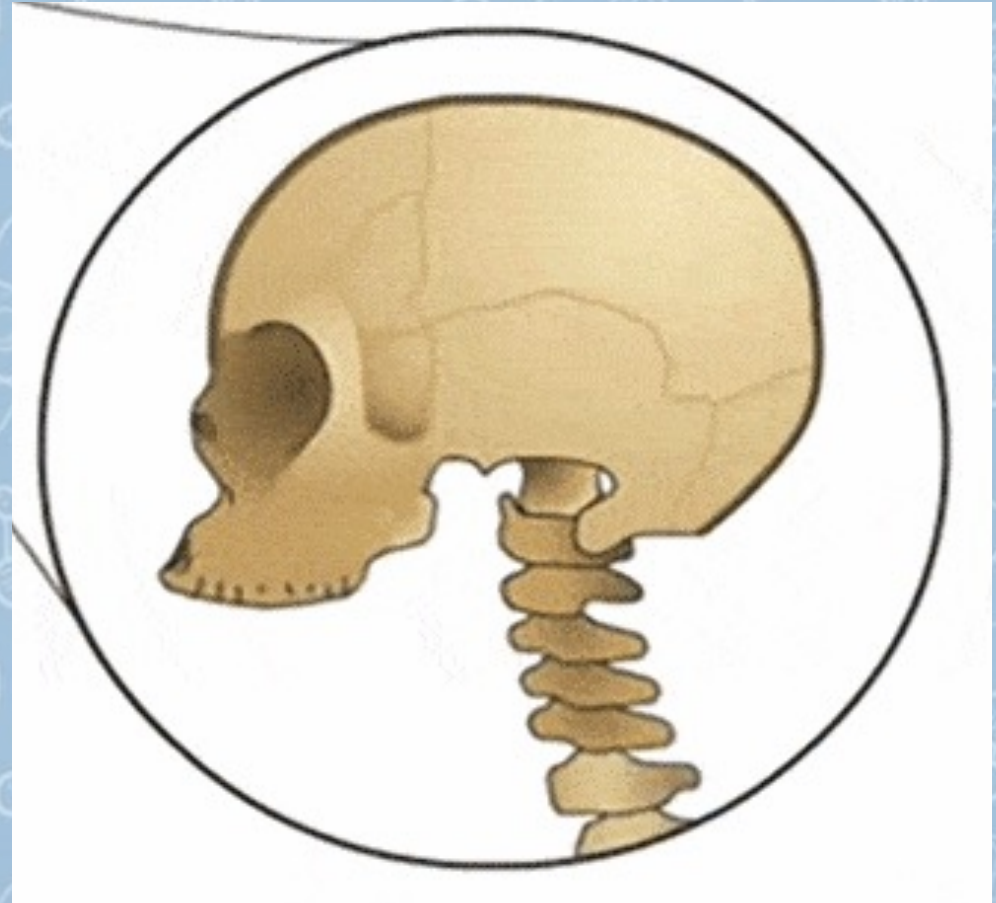

The Thumb Joint



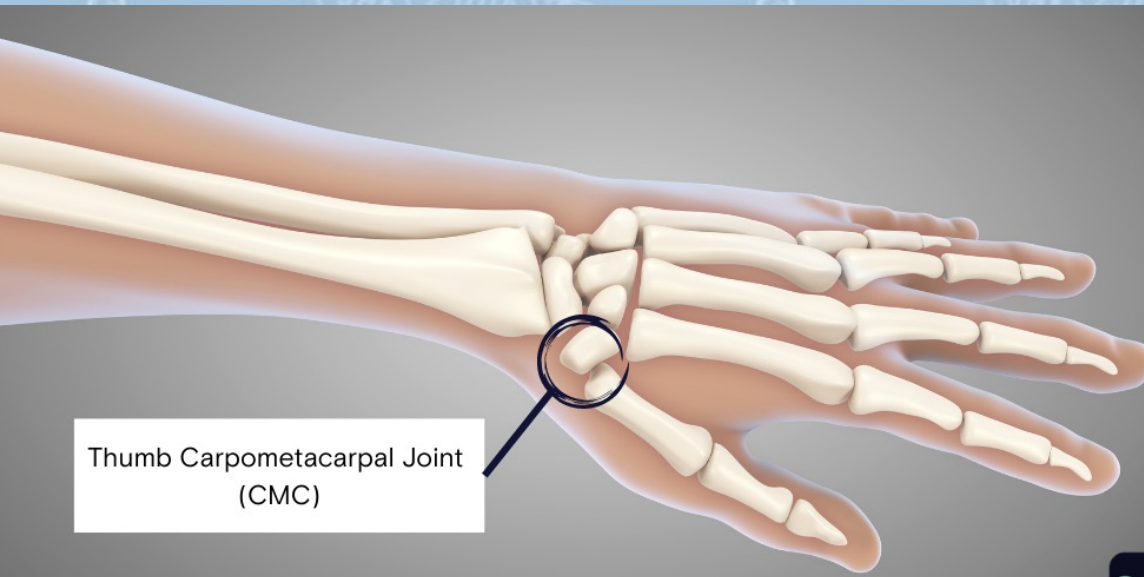

Thumb Carpometacarpal Joint
(CMC)

Q1. Main Type?

A. Fibrous

B. Cartilaginous

✓ C. Synovial

Q2. Sub-Type?

✓ A. Saddle

B. Hinge

C. Ball-and-Socket

Q3. Movement Allowed?

A. Forward/backward

✓ B. Sideways and circular

C. No movement

The Wrist Joint

Q1. Main Type?

- A. Fibrous
- B. Cartilaginous
- ✓ C. Synovial

Q2. Sub-Type?

- ✓ A. Condylloid (movement in two planes, but no rotation)
- B. Pivot
- C. Fixed

✓ Q3. Movement Allowed?

- A. Forward/backward and side-to-side
- B. Rotation
- C. None



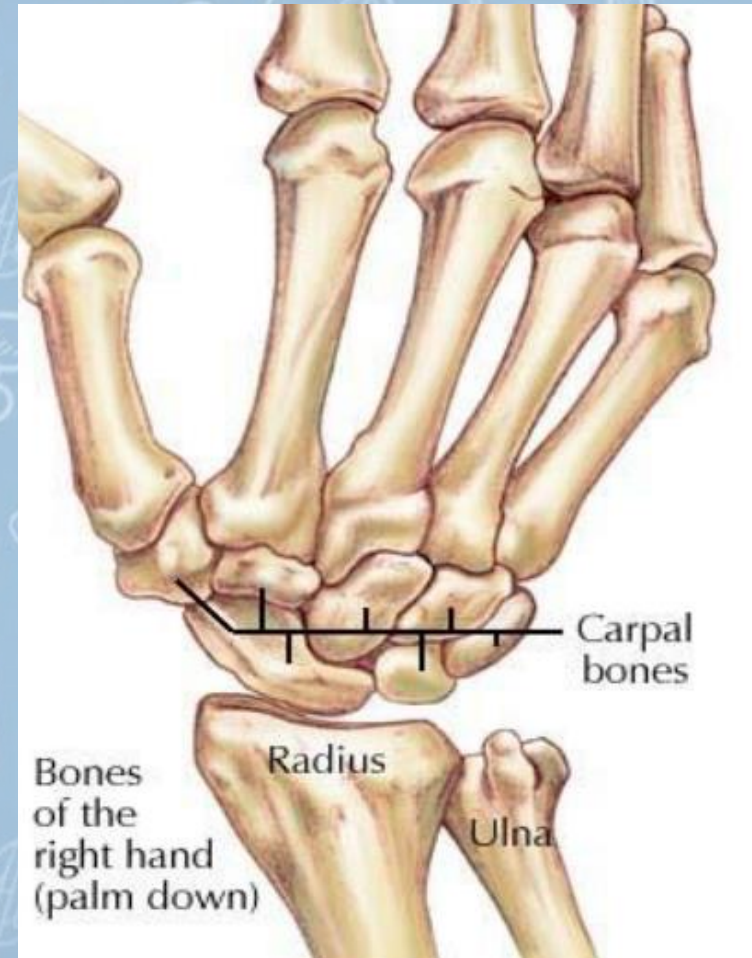

The Hip Joint



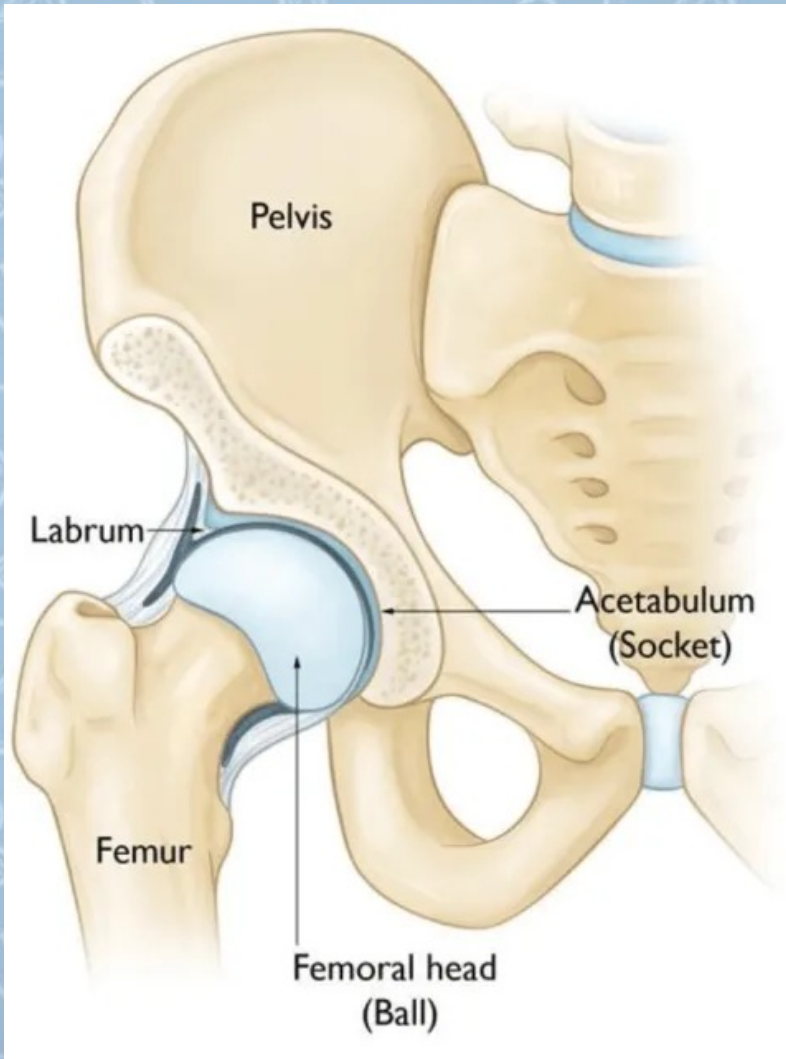

Q1. Main Type?

- A. Fibrous
- B. Cartilaginous
- ✓ C. Synovial

Q2. Sub-Type?

- ✓ A. Ball-and-Socket
- B. Hinge
- C. Pivot

Q3. Movement Allowed?

- A. Back-and-forth only
- ✓ B. Rotation
- C. None

The Knee Joint

Q1. Main Type?

- A. Fibrous
- B. Cartilaginous
- ✓ C. Synovial

Q2. Sub-Type?

- ✓ A. Hinge
- B. Saddle
- C. Pivot

Q3. Movement Allowed?

- ✓ A. Forward/backward only
- B. Circular
- C. Rotation



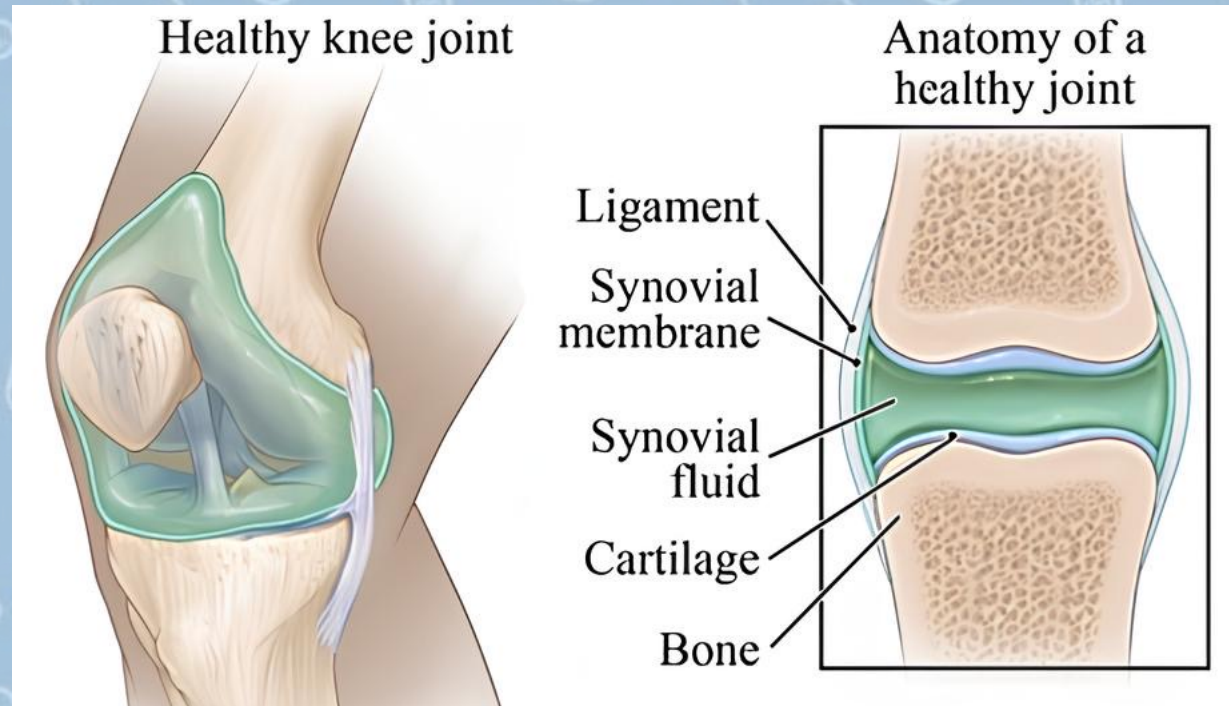

The Ankle Joint



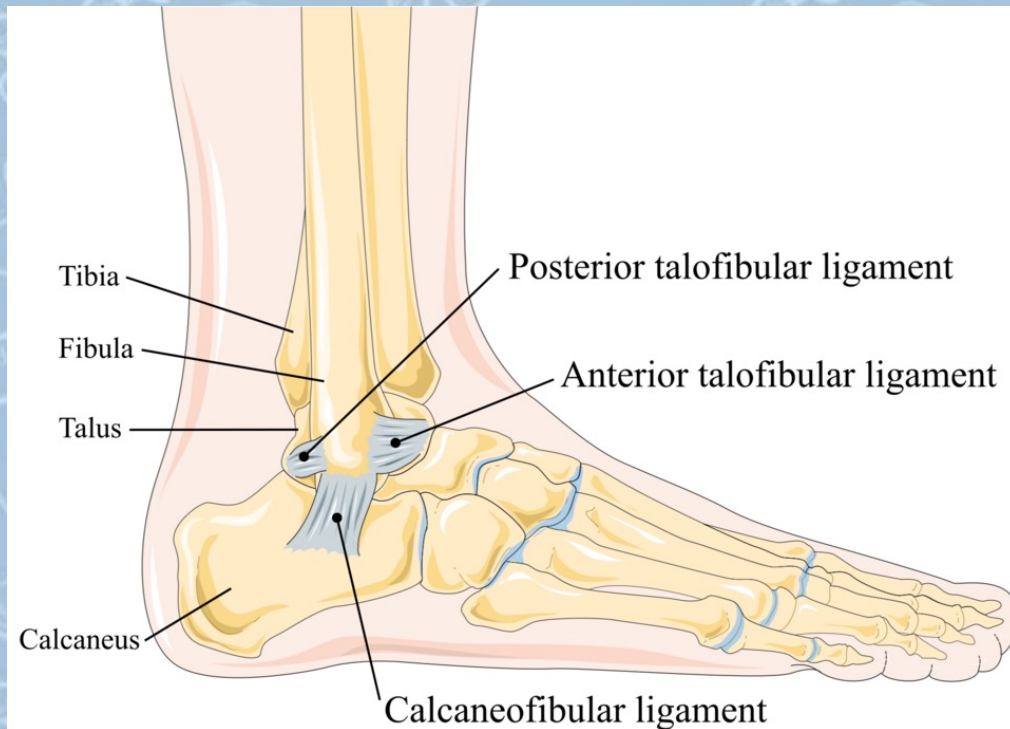

Q1. Main Type?

A. Fibrous

B. Cartilaginous

✓ C. Synovial

Q2. Sub-Type?

✓ A. Hinge

B. Pivot

C. Saddle

Q3. Movement Allowed?

✓ A. Up-and-down flexion

B. Full rotation

C. None

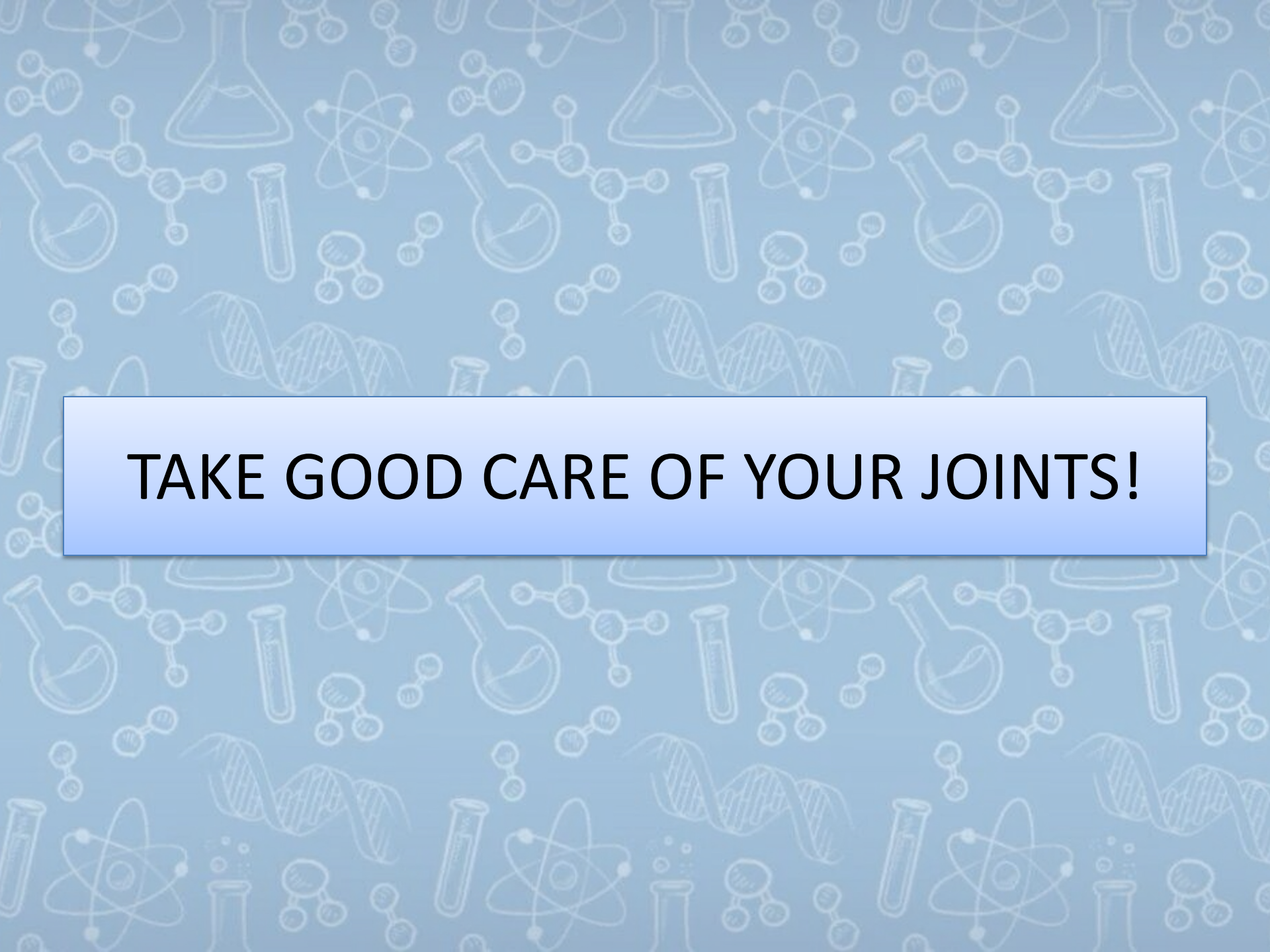

The background is a light blue surface covered with a repeating pattern of white line-art icons. These icons include various pieces of laboratory glassware such as Erlenmeyer flasks, round-bottom flasks, and test tubes, some containing liquid. Interspersed among the glassware are stylized representations of DNA double helices and atomic models with a central nucleus and orbiting electrons.

TAKE GOOD CARE OF YOUR JOINTS!