



All Regions







Systems


Anatomy Search


Dissect


Multi-Select


Annotate


History


Save View

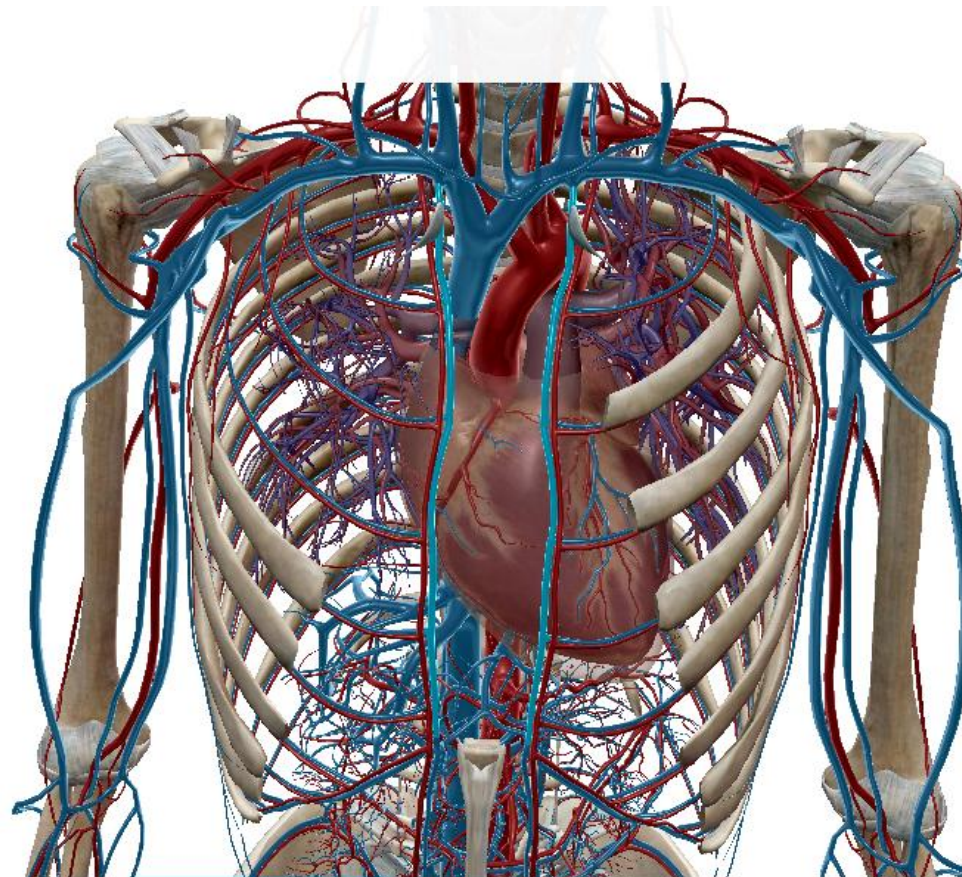

<|> Selected Structure



Internal thoracic (mammary), L

Vena thoracica interna



Add Tag

Clear All Tags

Fade

Hide

Select Others

Options

Download Image



Download Image