

Thorax





Systems










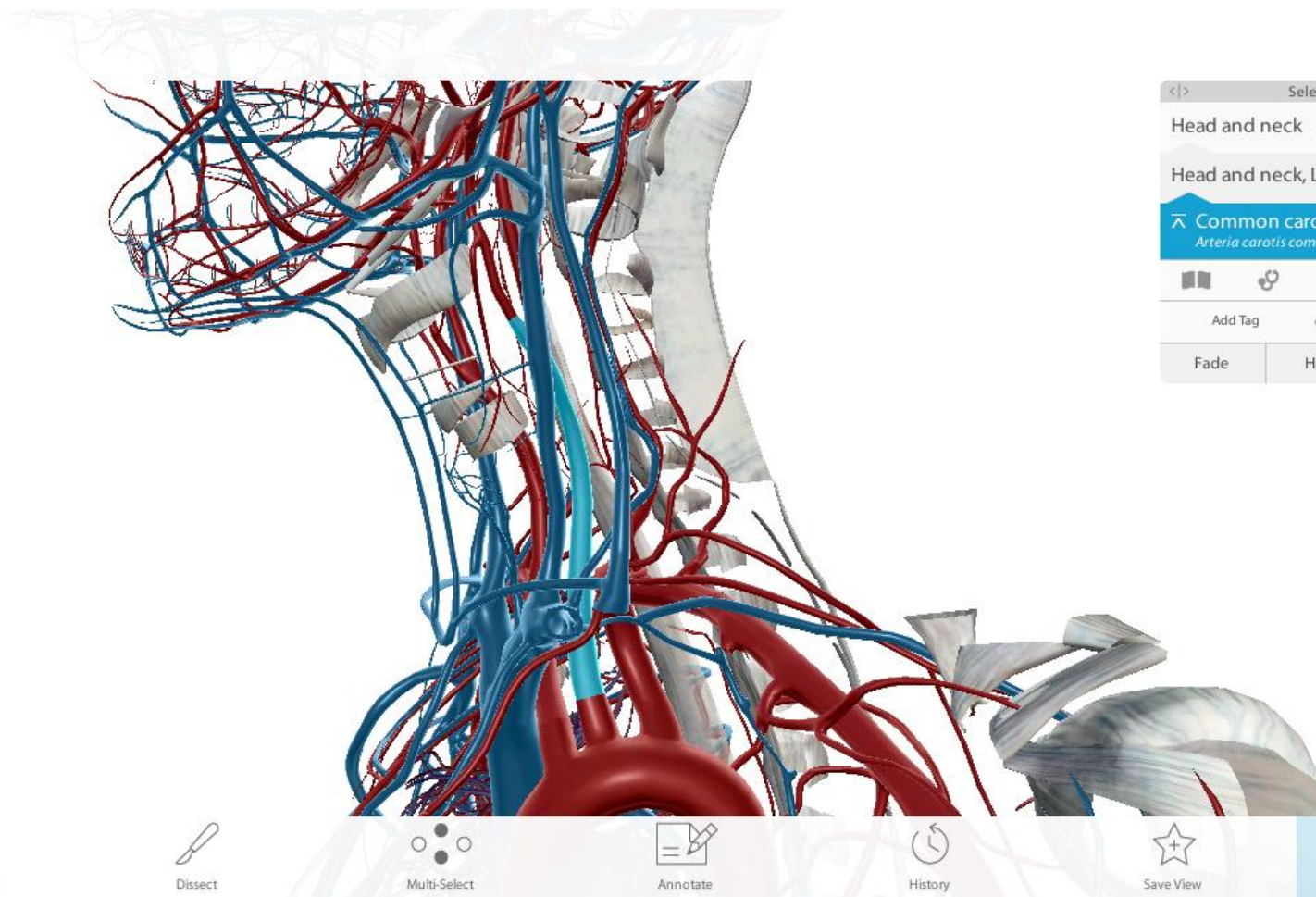

Selected Structure


Head and neck

Head and neck, L


Common carotid, L
Arteria carotis communis



Add Tag 

Clear All Tags 

Fade Hide Select Others

Options 

Download Image

Anatomy Search

Dissect

Multi-Select

Annotate

History

Save View

Download Image