

Selected Structure

Coronary vessels

Veins

Coronary sinus
Sinus coronarius

Fade

Hide

Select Others

Options



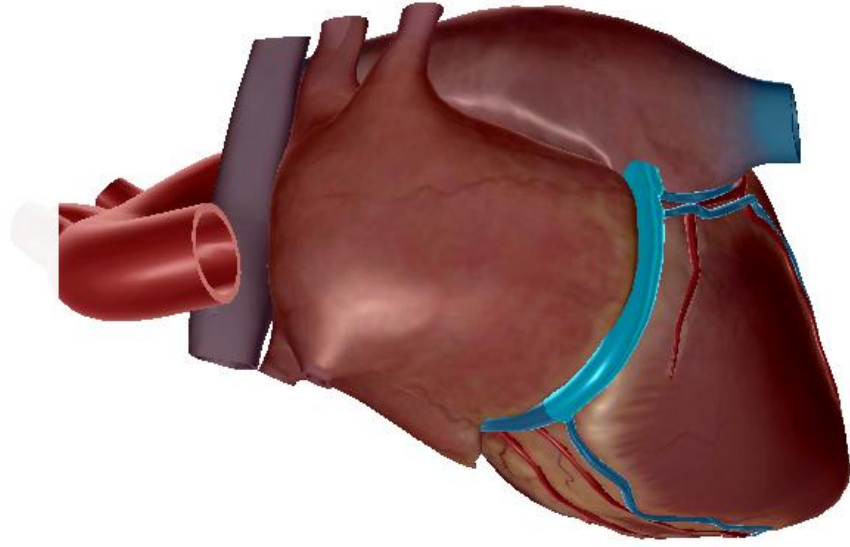

Systems



Anatomy Search



Dissect



Multi-Select



Annotate



History



Save View

Download Image



Download Image