



<>

Selected Structure

Coronary vessels

Veins

Middle cardiac (posterior interventricular) vein  
*Vena cardiaca media (vena interventricularis posterior)*



Clear All Tags

Fade



Select Others

Options



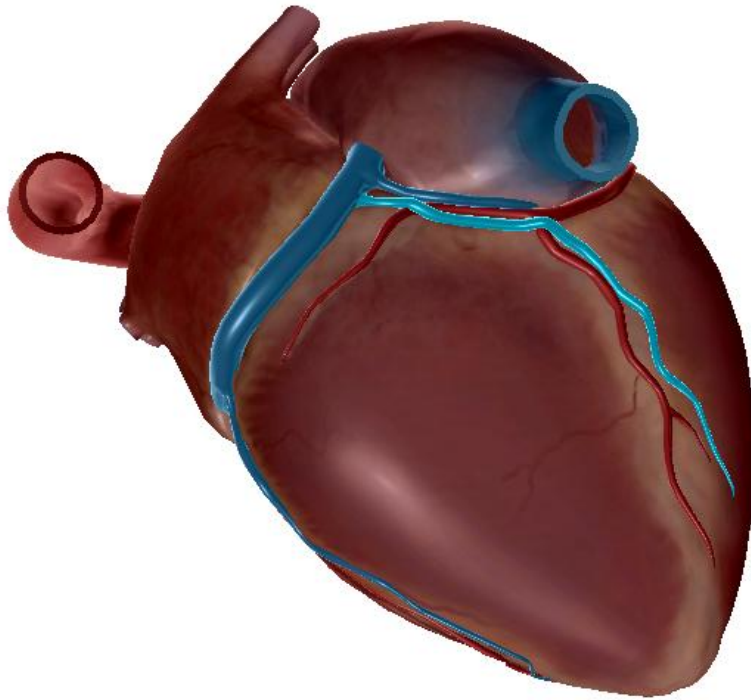

Systems



Anatomy Search



Dissect



Multi-Select



Annotate



History



Save View

Download Image



Download Image