Clinical Case Studies

Case A: Borderline Mild



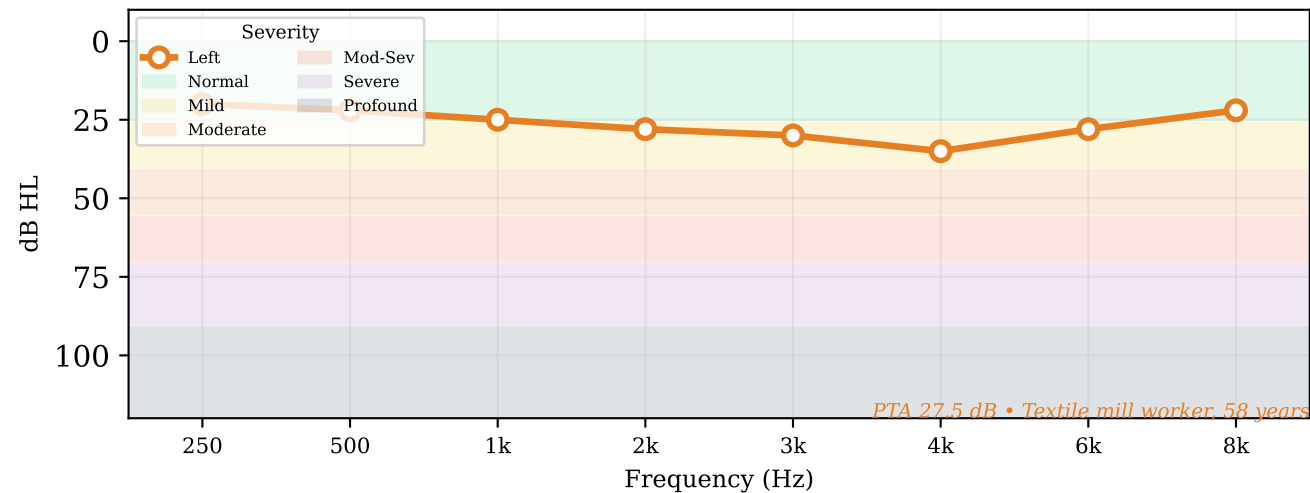

Fuzzy Classification



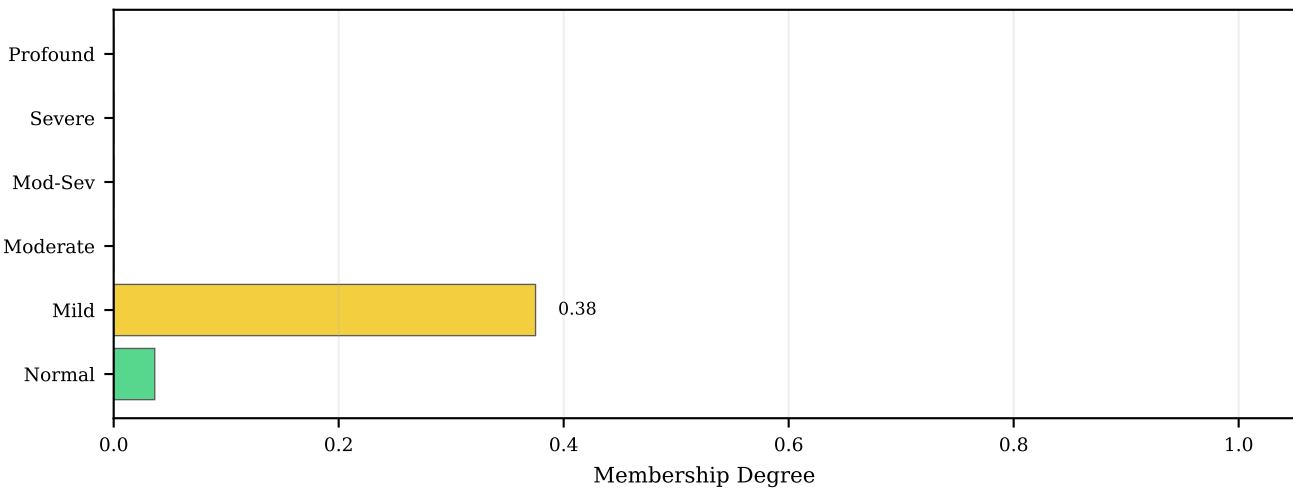

Case B: Noise Notch



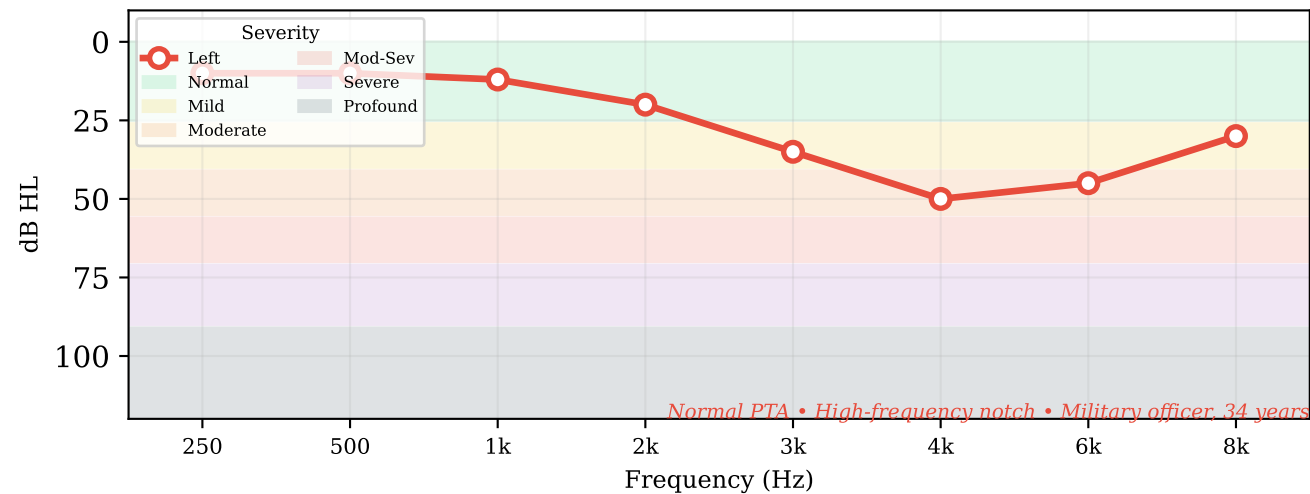

Fuzzy Classification



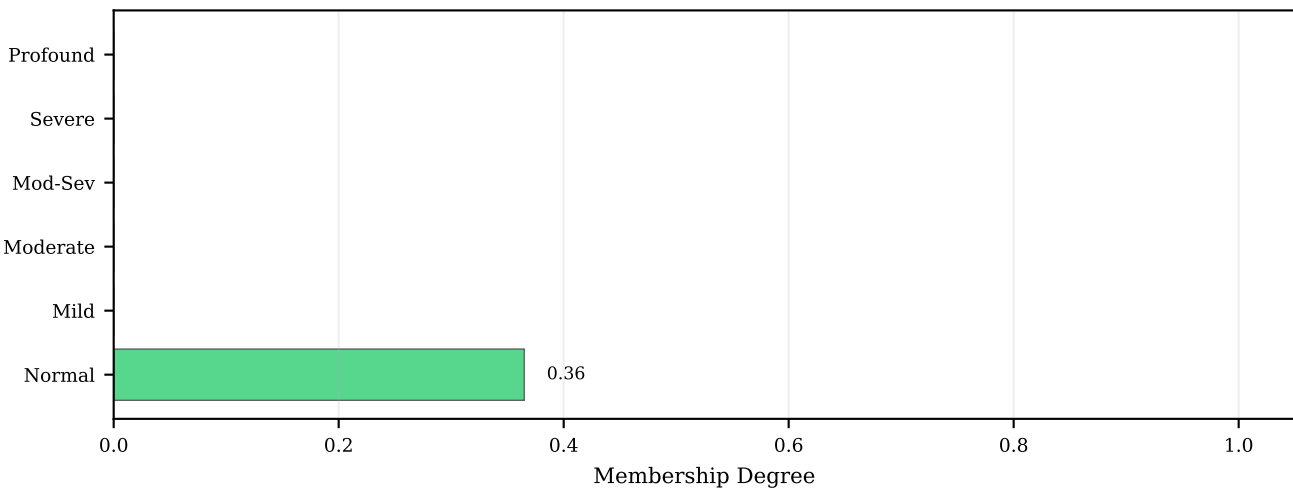

Case C: Presbycusis



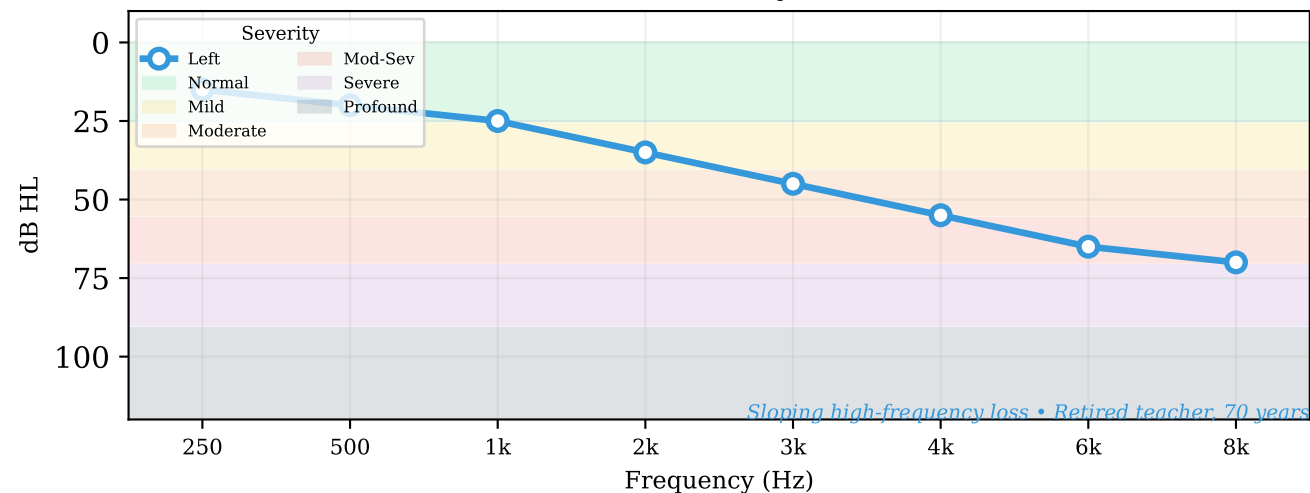

Fuzzy Classification



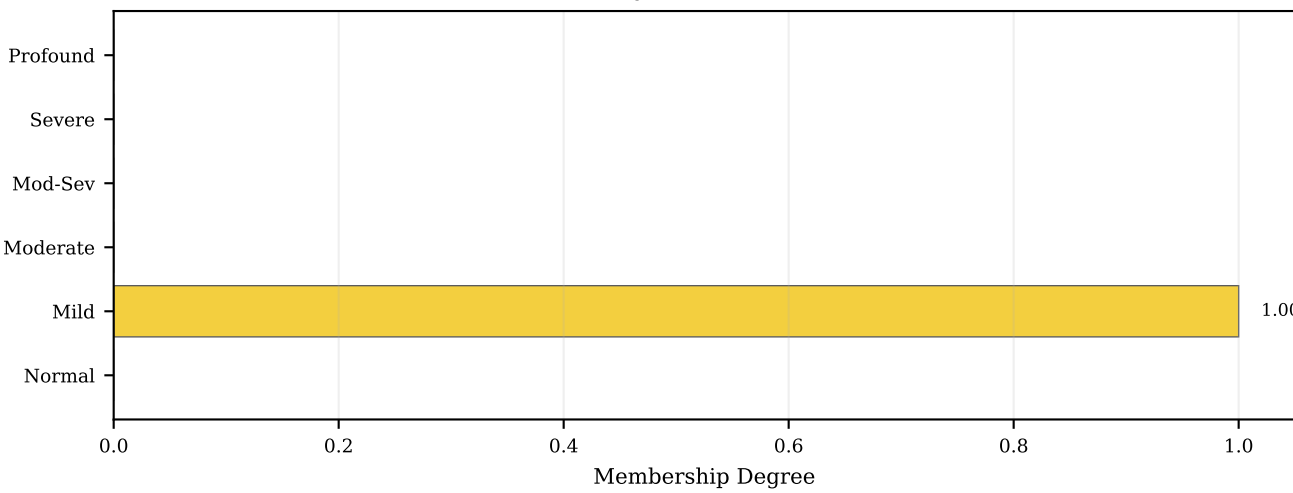

Case D: Asymmetric Loss



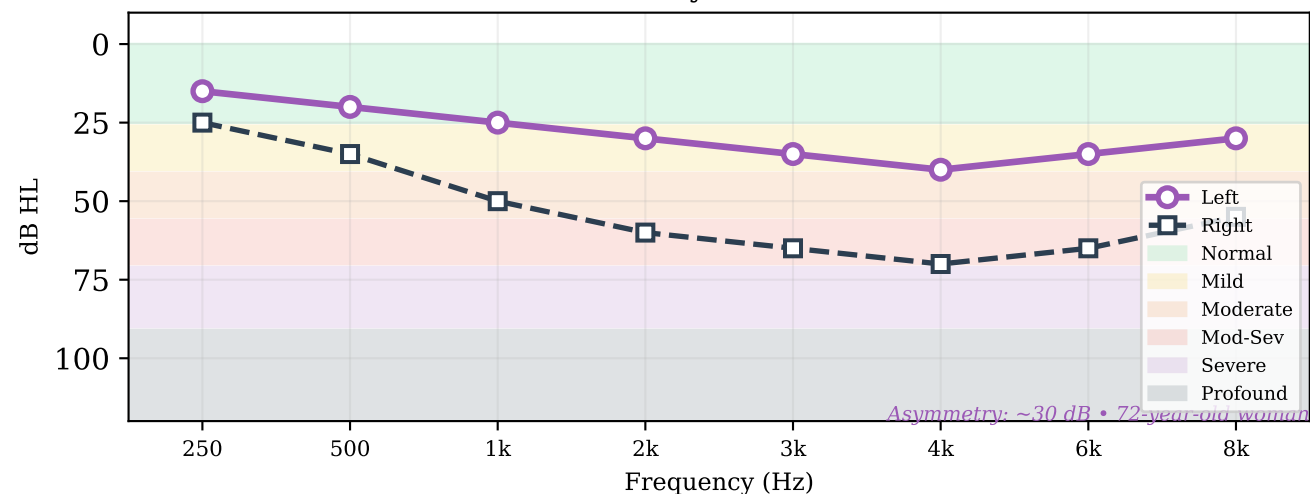

Fuzzy Classification

