



FACS MEDICAL IMAGING REPORT

Ultrasound Analysis

Report Date:	August 10, 2025 at 08:16 PM
Patient ID:	TG_5953855664
Report ID:	RPT_20250810_201604
Analysis Type:	FPC - Fetal plane classification

CLINICAL INFORMATION

Ultrasound View:	CRL
Anatomical Category:	Head
Analysis Method:	Feature extraction

ULTRASOUND IMAGE



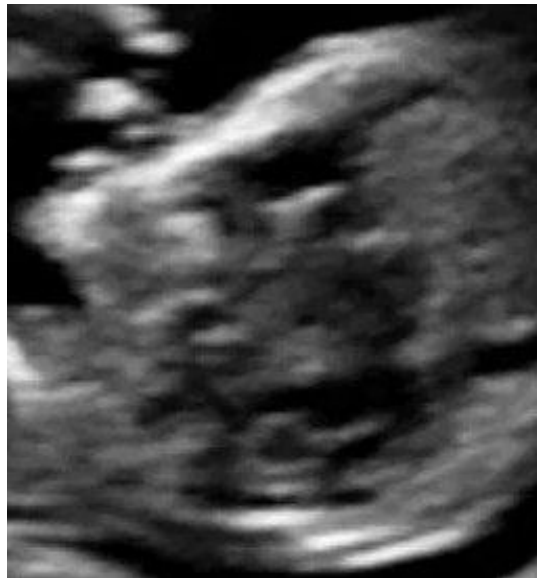

ANALYSIS RESULTS

Parameter	Value
Confidence Level	98.91%
Reconstruction Error	0.01092
Analysis Status	■ Normal structure

DIAGNOSIS

Healthy structure detected. Annotation is correct OR model partially detects healthy area. THIS IS NOT PROFESSIONAL MEDICAL ADVICE. LIAISE WITH AN EXPERT