



FACS MEDICAL IMAGING REPORT

Ultrasound Analysis

Report Date:	August 10, 2025 at 08:28 PM
Patient ID:	TG_5953855664
Report ID:	RPT_20250810_202854
Analysis Type:	FPC - Fetal plane classification

CLINICAL INFORMATION

Ultrasound View:	CRL
Anatomical Category:	Head
Analysis Method:	Feature extraction

ULTRASOUND IMAGE



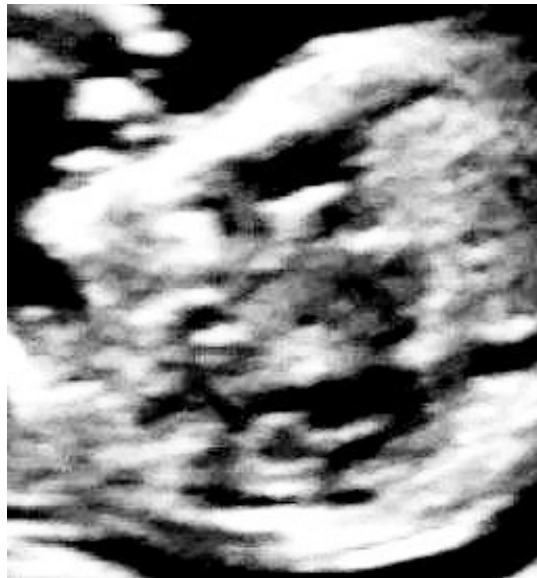

ANALYSIS RESULTS

Parameter	Value
Confidence Level	97.46%
Reconstruction Error	0.02537
Analysis Status	■ Anomaly detected

DIAGNOSIS

My analysis concludes there could be an anomaly in the structure, but either the structure is not well annotated or the image could be distorted, small, unclear or bad hence the uncertainty. THIS IS NOT PROFESSIONAL MEDICAL ADVICE. LIAISE WITH AN EXPERT