

# Chest X-RAY Report

## Patient informationX

ID	Name	Birth date	Gender
1234567	PATIENT_0025	24/11/2021	M

## Study Information

Name	Date
RADIOGRAFÍA DE TÓRAX (P.A. O A.P. Y LATERAL, DECÚBITO LATERAL, OBLICUAS O LATERAL) CON BARIO	01/01/01

## Evaluation description

This report was automatically generated by IMEX AI services.  
At least one pathology pattern was identified in this study. The heatmap overlaid on the image represented the area with the AI considered to do the automatic evaluation.

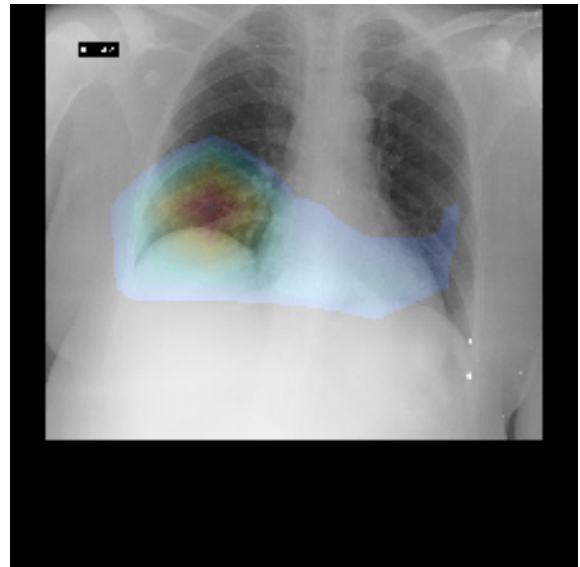

## Computer Assisted Diagnosis (CAD)

No Findings: 80.9 %  
Infiltration: 10.7 %  
Atelectasis: 5.7 %

