

ADVANCED AI MEDICAL INTELLIGENCE PLATFORM

Clinical Radiology Report & Diagnostic Interpretation | Generated: 2026-07-22 13:48:28

Patient ID:	P-PNE-304	Patient Name:	Sarah Connor
Age / Gender:	61 yrs / Female	Scan Modality:	Chest X-Ray PA View
Scan ID:	SCAN-26AE92E4	Risk Stratification:	Low Risk

PRIMARY AI DIAGNOSIS: NORMAL | Model Confidence: 46.12%

Visual Evidence & Explainable AI (Grad-CAM)



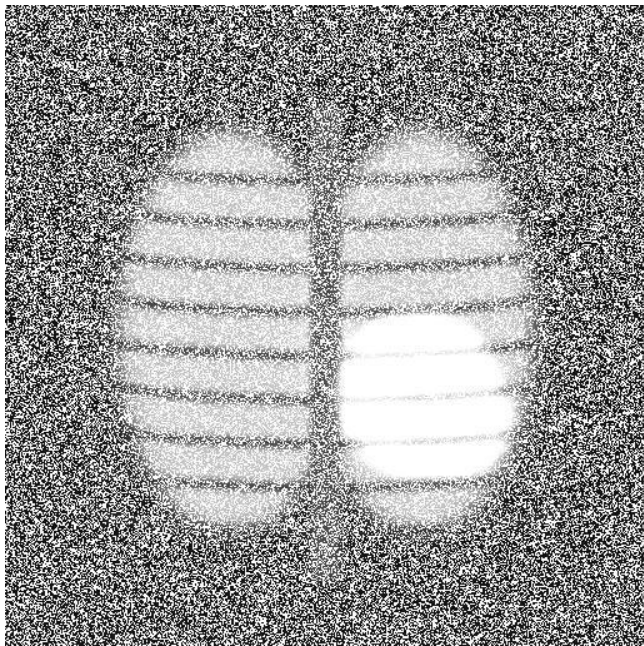

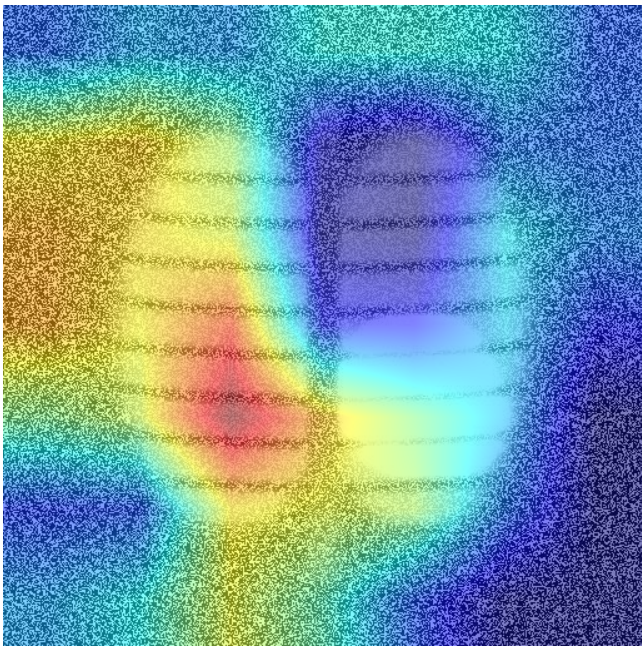

Left: Original Chest X-Ray | Right: Grad-CAM Feature Attribution Heatmap (Red/Warm indicates focal diagnostic triggers)

Detailed Radiological Findings & Clinical Impression

RADIOLOGY EVALUATION REPORT (AI-ASSISTED)

PATIENT ID: P-PNE-304 | AGE: 61 | MODALITY: Chest X-Ray PA View

1. CLINICAL IMPRESSION:

Primary Finding: NORMAL
AI Diagnostic Confidence: 46.12%
Risk Stratification: Low Risk

2. RADIOLOGICAL FINDINGS:

Both lung fields are clear without focal pulmonary consolidation, interstitial thickening, or pleural effusion. Cardiomedial silhouette is within normal limits for age.

3. EXPLAINABLE AI (Grad-CAM) INTERPRETATION:

Grad-CAM feature attribution shows diffuse uniform background response (coverage 34.69%) without localized pathologic hotspots.

4. RECOMMENDED CLINICAL PLAN:

No active pulmonary disease detected. Routine clinical follow-up as indicated.

=====

DISCLAIMER: This diagnostic report is synthesized by the AI Medical Intelligence Platform for preliminary screening and decision support. Final diagnostic verification must be conducted by a licensed medical practitioner.

MEDICAL DISCLAIMER: This automated medical intelligence report is generated by a Deep Learning and Explainable AI pipeline designed for clinical decision support. This document does not constitute a final medical diagnosis and must be reviewed by a qualified healthcare professional.